

NCCN Clinical Practice Guidelines in Oncology (NCCN Guidelines®)

Neuroendocrine and Adrenal Tumors

Version 2.2022 — December 21, 2022

NCCN.org

NCCN Guidelines for Patients® available at www.nccn.org/patients





NCCN Guidelines Version 2.2022 Neuroendocrine and Adrenal Tumors

NCCN Guidelines Index Table of Contents Discussion

Emily Bergsland, MD/Chair † UCSF Helen Diller Family Comprehensive Cancer Center

*Whitney S. Goldner, MD/Vice Chair ð Fred & Pamela Buffett Cancer Center

AI B. Benson, III, MD † Robert H. Lurie Comprehensive Cancer Center of Northwestern University

Lawrence S. Blaszkowsky, MD ‡ Massachusetts General Hospital Cancer Center

Pamela Brock, MS Δ Ohio State University Comprehensive Cancer Center - James Cancer Hospital and Solove Research Institute

Jennifer Chan, MD † Dana-Farber/Brigham and Women's Cancer Center

Deyali Chatterjee, MD ≠ The University of Texas MD Anderson Cancer Center

Satya Das MD, MSCI † Vanderbilt-Ingram Cancer Center

Paxton V. Dickson, MD ¶ St. Jude Children's Research Hospital/ The University of Tennessee Health Science Center

Apar Kishor P. Ganti, MD † Fred & Pamela Buffett Cancer Center

Paul Fanta, MD ‡ † UC San Diego Moores Cancer Center

Thomas Giordano, MD, PhD ≠ University of Michigan Rogel Cancer Center

NCCN Guidelines Panel Disclosures

Thorvardur R. Halfdanarson, MD ‡ Þ † Mayo Clinic Cancer Center

Christopher L. Hallemeier, MD § Mayo Clinic Cancer Center

Daniel Halperin, MD † The University of Texas MD Anderson Cancer Center

Jin He, MD, PhD ¶ The Sidney Kimmel Comprehensive Cancer Center at Johns Hopkins

Anthony Heaney, MD, PhD ð UCLA Jonsson Comprehensive Cancer Center

Paul R. Helft, MD † Indiana University Melvin and Bren Simon Comprehensive Cancer Center

Shruti Jolly, MD § University of Michigan Rogel Cancer Center

Fouad Kandeel, MD, PhD ð City of Hope National Medical Center

Arash Kardan, MD φ Case Comprehensive Cancer Center/ University Hospitals Seidman Cancer Center and Cleveland Clinic Taussig Cancer Institute

Syed M. Kazmi, MD † UT Southwestern Simmons Comprehensinve Cancer Center

Sajid A. Khan, MD ¶ Yale Cancer Center/Smilow Cancer Hospital

Moshim Kukar, MD ¶ Roswell Park Comprehensive Cancer Center

Boris W. Kuvshinoff, II, MD, MBA ¶ Roswell Park Comprehensive Cancer Center



Bahar Laderian, MD Þ †

Case Comprehensive Cancer Center/ University Hospitals Seidman Cancer Center and Cleveland Clinic Taussig Cancer Institute

Christopher Lieu, MD † University of Colorado Cancer Center

Kimberly Miller, RN ¥ Fred & Pamela Buffett Cancer Center

Robert Ramirez, DO † Vanderbilt-Ingram Cancer Center

Diane Reidy, MD † Memorial Sloan Kettering Cancer Center

J. Bart Rose, MD ¶ O'Neal Comprehensive Cancer Center at UAB

Fatma Sen, MD, MSc φ φ UC Davis Comprehensive Cancer Center

*Manisha H. Shah, MD † The Ohio State University Comprehensive Cancer Center - James Cancer Hospital and Solove Research Institute

Shagufta Shaheen, MD † Stanford Cancer Institute

Heloisa P. Soares, MD, PhD † Huntsman Cancer Institute at the University of Utah

Michael C. Soulen, MD ∩ Abramson Cancer Center at the University of Pennsylvania Jonathan R. Strosberg, MD † Moffitt Cancer Center

Craig R. Sussman, MD ð Þ Vanderbilt-Ingram Cancer Center

Nikolaos A. Trikalinos, MD ‡ † Siteman Cancer Center at Barnes-Jewish Hospital and Washington University School of Medicine

Nataliya V. Uboha, MD, PhD † University of Wisconsin Carbone Cancer Center

Namrata Vijayvergia, MD † Fox Chase Cancer Center

Terence Wong, MD, PhD $\phi \phi$ Duke Cancer Institute

David B. Zhen, MD † Fred Hutchinson Cancer Research Center/Seattle Cancer Care Alliance

<u>NCCN</u> Cindy Hochstetler, PhD Beth McCullough, RN, BS

 ∆ Cancer genetics Diagnostic radiology Diagnostic radiology Endocrinology Hematology/Hematology oncology Internal medicine ∩ Interventional radiology Medical oncology 	 ♦ Nuclear medicine ≠ Pathology ¥ Patient advocacy § Radiotherapy/Radiation oncology ¶ Surgery/Surgical oncology * Discussion section committee member

Version 2.2022, 12/21/22 © 2022 National Comprehensive Cancer Network® (NCCN®), All rights reserved. NCCN Guidelines® and this illustration may not be reproduced in any form without the express written permission of NCCN.

National NCCN Cancer Network[®]

Comprehensive NCCN Guidelines Version 2.2022 Neuroendocrine and Adrenal Tumors

NCCN Guidelines Index **Table of Contents** Discussion

NCCN Neuroendocrine Tumors Panel Members Summary of the Guidelines Updates

Clinical Presentations and Diagnosis (CP-1) Neuroendocrine Tumors of the Gastrointestinal Tract (Well-Differentiated Grade 1/2), Lung, and Thymus (NET-1) Neuroendocrine Tumors of the Pancreas (Well-Differentiated Grade 1/2) (PanNET-1) Neuroendocrine Tumors of Unknown Primary (NUP-1) Well-Differentiated, Grade 3 Neuroendocrine Tumors (WDG3-1) Extrapulmonary Poorly Differentiated Neuroendocrine Carcinoma/Large or Small Cell Carcinoma/Mixed Neuroendocrine-Non-Neuroendocrine Neoplasm (PDNEC-1) Adrenal Gland Tumors (AGT-1) Pheochromocytoma/Paraganglioma (PHEO-1) Multiple Endocrine Neoplasia, Type 1 (MEN1-1) Multiple Endocrine Neoplasia, Type 2 (MEN2-1)

Principles of Pathology for Diagnosis and Reporting of Neuroendocrine Tumors (NE-A) Principles of Imaging (NE-B) Principles of Biochemical Testing (NE-C) Surgical Principles for Management of Neuroendocrine Tumors (NE-D) Principles of Hereditary Cancer Risk Assessment and Genetic Counseling (NE-E) Principles of Systemic Anti-Tumor Therapy (NE-F) Principles of Peptide Receptor Radionuclide Therapy (PRRT) with 177Lu-dotatate (NE-G) Principles of Liver-Directed Therapy for Neuroendocrine Tumor Metastases (NE-H) Principles of Hormone Control (NE-I) Staging (ST-1)

Clinical Trials: NCCN believes that the best management for any patient with cancer is in a clinical trial. Participation in clinical trials is especially encouraged.

Find an NCCN Member Institution: https://www.nccn.org/home/memberinstitutions.

NCCN Categories of Evidence and Consensus: All recommendations are category 2A unless otherwise indicated.

See NCCN Categories of Evidence and Consensus.

NCCN Categories of Preference: All recommendations are considered appropriate.

See NCCN Categories of Preference.

The NCCN Guidelines[®] are a statement of evidence and consensus of the authors regarding their views of currently accepted approaches to treatment. Any clinician seeking to apply or consult the NCCN Guidelines is expected to use independent medical judgment in the context of individual clinical circumstances to determine any patient's care or treatment. The National Comprehensive Cancer Network® (NCCN®) makes no representations or warranties of any kind regarding their content, use or application and disclaims any responsibility for their application or use in any way. The NCCN Guidelines are copyrighted by National Comprehensive Cancer Network[®]. All rights reserved. The NCCN Guidelines and the illustrations herein may not be reproduced in any form without the express written permission of NCCN. ©2022.

NCCN Guidelines Version 2.2022 Comprehensive Neuroendocrine and Adrenal Tumors

Updates in Version 2.2022 of the NCCN Guidelines for Neuroendocrine and Adrenal Tumors from Version 1.2022 include:

PDNEC-1

NCCN

- Evaluation, As appropriate, fourth bullet revised: Consider MSI, MMR, and TMB testing molecular profiling of tumor tissue.
- Treatment:
- Following Locoregional, unresectable, second column added after first column for treatment: If progression: Chemotherapy, Immunotherapy, Targeted Therapy.
- Following Metastatic, second column revised: If progression, consider nivolumab + ipilimumab (category 2B): Chemotherapy, Immunotherapy, Targeted Therapy.

PDNEC-1A

 New footnote added: Tumor/somatic molecular profiling should be considered for patients with locoregional unresectable/metastatic disease who are candidates for anti-cancer therapy to identify actionable alterations. Consider specifically testing for potentially actionable somatic findings including, but not limited to: NTRK fusions, RET fusions, BRAF V600E mutations, MSI-H, MMR deficiency, and TMB-H. Testing on tumor tissue is preferred; however, cell-free DNA testing can be considered if tumor tissue testing is not feasible. (Also page NE-F 5 of 9)

NE-A 1 of 5

• Required information, new bullet added: Differentiation.

NE-F 5 of 9

- Locoregional unresectable/metastatic disease: Systemic therapy
- New headers added:
 - ◊ Chemotherapy
 - ◊ Immunotherapy
 - ♦ Targeted Therapy

National

Cancer

Network[®]

- New options added:
 - Dabrafenib + trametinib (if BRAF V600E mutation-positive).
- Entrectinib (if NTRK gene fusion-positive).
- Larotrectinib (if NTRK gene fusion-positive).
- Selpercatinib (if RET gene fusion-positive).
- New footnotes added:
- There are no comparative data to define optimal treatment after first-line systemic therapy.
- Dabrafenib + trametinib can be considered for patients with BRAF V600E mutation-positive tumors that have progressed following prior treatment and have no satisfactory alternative treatment options.
- > Entrectinib and larotrectinib can be considered for patients with NTRK gene fusion-positive tumors without a known aguired resistance mutation, that are metastic or where surgical resection is likely to result in severe morbididty, and that have no satisfactory alternative treatments or that have progressed following treatment.
- > Selpercatinib can be considered for patients with RET gene fusion-positive tumors that have progressed on or following prior systemic treatment or who have no satisfactory alternative treatment options.

National Comprehensive Cancer Network® NCCN Guidelines Version 2.2022 Neuroendocrine and Adrenal Tumors

NCCN Guidelines Index Table of Contents Discussion

Updates in Version 2.2022 of the NCCN Guidelines for Neuroendocrine and Adrenal Tumors from Version 1.2022 include:

<u>NE-F 9 of 9</u>

NCCN

- New references added:
- Salama AKS, Li S, Macrae ER, et al. Dabrafenib and trametinib in patients with tumors with BRAF^{V600E} mutations: Results of the NCI-MATCH trial Subprotocol H. J Clin Oncol 2020;38:3895-3904.
- Sigal DS, Bhangoo MS, Hermel JA, et al. Comprehensive genomic profiling identifies novel NTRK fusions in neuroendocrine tumors. Oncotarget 2018;9:35809-35812.
- Doebele RC, Drilon A, Paz-Ares L, et al. Entrectinib in patients with advanced or metastatic NTRK fusion-positive solid tumours: Integrated analysis of three phase 1-2 trials. Lancet Oncol 2020;21:271-282.
- Drilon A, Laetsch TW, Kummar S, et al. Efficacy of larotrectinib in TRK fusion positive cancers in adults and children. N Engl J Med 2018;378:731-739.
- Subbiah V, Wolf J, Konda B, et al. Tumour-agnostic efficacy and safety of selpercatinib in patients with RET fusion-positive solid tumours other than lung or thyroid tumours (LIBRETTO-001): A phase 1/2, open-label, basket trial. Lancet Oncol 2022;23:1261-1273.

Updates in Version 1.2022 of the NCCN Guidelines for Neuroendocrine and Adrenal Tumors from Version 4.2021 include:

Global

- SSR revised to SSTR.
- Option revised, in most instances: octreotide LAR
- Section header revised: Extrapulmonary Poorly Differentiated Neuroendocrine Carcinoma/Large or Small Cell Carcinoma/Mixed Neuroendocrine-Non-Neuroendocrine Neoplasm.
- Hyperaldosteronism revised to: Primary aldosteronism.
- Cushing syndrome revised to: Hypercortisolemia.
- Section header revised: Principle's of Genetic Hereditary Cancer Risk Assessment and Genetic Counseling: Hereditary Endocrine Neoplasias (NE-E)

<u>Neuroendocrine Tumors of the Gastrointestinal Tract (Well-Differentiated Grade 1/2, Lung and Thymus)</u> NET-3

- Second column, second pathway revised: Tumor >2 cm or Any tumor size with incomplete resection or positive nodes/margins.
- Footnotes removed:
- → See Surgical Principles for Management of Neuroendocrine Tumors (NE-D). (Also page NET-4)
- → Some institutions will consider more aggressive treatments for 1- to 2-cm tumors with poor prognostic features. See Discussion for details.
- Footnote g revised: See Staging (ST-6). Patients with tumors <2 cm that do not invade beyond the mesoappendix can be considered for observation, after patient-physician discussion. Heller D, et al. J Am Coll Surg 2019;228:839-851. Some institutions will consider more aggressive treatments for 1- to 2-cm tumors with poor prognostic features. See Discussion for details. NET-5
- Primary Treatment/Surveillance, bottom of page, option revised: Radical resection Partial or total gastrectomy (based on tumor location) with regional lymphadenectomy (preferred) ...

Continued UPDATES

NCCN National Compreh Cancer Network®

Comprehensive Cancer Network® NCCN Guidelines Version 2.2022 Neuroendocrine and Adrenal Tumors NCCN Guidelines Index Table of Contents Discussion

Updates in Version 1.2022 of the NCCN Guidelines for Neuroendocrine and Adrenal Tumors from Version 4.2021 include:

NET-5A

- New footnote r added: For symptom and/or tumor control, octreotide LAR 20–30 mg IM or lanreotide 120 mg SC every 4 weeks. For added symptom control, octreotide 100–250 mcg SC TID can be considered. (Also pages NET-9, NET-10, and NET-11A)
- Footnote removed: See Principles of Systemic Anti-Tumor Therapy (NE-F). (Also page NET-6)

<u>NET-6</u>

- Evaluation, Locoregional disease (Stage IIIA/B) pathway, option revised: Locally uUnresectable.
- Bottom branch option revised: Primary Treatment of Non-Metastatic Disease option revised: See Management of Locoregional Advanced Unresectable Disease (NET-10).
- Footnote v revised: Cytotoxic chemotherapy options include are: cisplatin + etoposide or carboplatin + etoposide.

<u>NET-7</u>

- Fourth option following Evaluation revised: Metastatic disease (Stage IV) or Multiple lung nodules or tumorlets and evidence of diffuse idiopathic pulmonary neuroendocrine cell hyperplasia (DIPNECH).
- Primary Therapy, bottom of page, last option revised: See Metastatic Disease (NET-11).
- Footnote y revised: Cytotoxic chemotherapy options include are: cisplatin + etoposide, carboplatin + etoposide, or temozolomide ...
- New footnote z added: See Discussion.

<u>NET-8</u>

- Surveillance, 12 wk–12 mo post-resection, third bullet revised: Abdominal ± pelvic multiphasic CT or MRI as clinically indicated. <u>NET-9</u>
- Treatment, option following Resect primary + metastases removed: Refer to surveillance for appropriate primary disease sites (See NET-1 through NET-5).
- New arrow to pathway: Abdominal/pelvic multiphasic CT or MRI every 12 wk-12 mo...
- Last column, second option revised: PRRT with 177Lu-dotatate (if SSTR-positive imaging and progression on octreotide LAR or lanreotide) (category 1 for progressive mid-gut tumors).
- Footnotes revised:
- Footnote gg: Resection of a small asymptomatic (relatively stable) primary in the presence of unresectable metastatic disease is not indicated. However, taking a careful history is recommended as surgery may be an option for asymptomatic patients with previous, intermittent obstructions Resection should be considered to reduce future obstruction, mesenteric ischemia, bleeding or perforation.
- Footnote jj: If clinically significant disease progression, treatment with octreotide LAR or lanreotide should be discontinued for nonfunctional tumors and continued in patients with functional tumors; those these regimens may be used in combination with any of the subsequent options ... (Also pages NET-10, NET-11A, and NET-12)

<u>NET-10</u>

• Subsequent Therapy, options revised: ... Consider changing to alternate primary if progression on first-line therapy (see options from primary therapy based on tumor grade) ...

NCCN NCCN Network[®]

NCCN Guidelines Version 2.2022 Neuroendocrine and Adrenal Tumors

NCCN Guidelines Index Table of Contents Discussion

Updates in Version 1.2022 of the NCCN Guidelines for Neuroendocrine and Adrenal Tumors from Version 4.2021 include:

<u>NET-11</u>

- Header revised: Management of Distant Metastases (Bronchopulmonary or Thymus) OR Multiple Lung Nodules or Tumorlets and Evidence OF DIPNECH.
- Header revised: TREATMENT PRIMARY THERAPY
- Last column, middle option revised: If progression on first-line therapy, Consider changing to alternate first-line therapy if progression on first-line therapy.

<u>NET-11A</u>

• Footnote pp revised: Cisplatin + etoposide, carboplatin + etoposide, or temozolomide ± capecitabine Gcan be considered for intermediategrade/atypical tumors with Ki-67 proliferative index and mitotic index in the higher end of the defined spectrum.

<u>NET-12</u>

- Surveillance, first bullet revised: Echocardiogram every 2-3 1-3 y or as clinically indicated.
- Footnote rr revised: For symptom control, octreotide 150 100–250 mcg SC TID or octreotide LAR 20–30 mg IM or lanreotide 120 mg SC every 4 weeks. Dose and frequency may be further increased for symptom control as needed. Therapeutic levels of octreotide would not be expected to be reached for 10–14 days after LAR injection. Short-acting octreotide can be added to octreotide LAR or lanreotide for rapid relief of symptoms or for breakthrough symptoms. For details on the administration of short-acting and/or long-acting octreotide with 177Ludotatate, see NE-G.
- Footnote tt revised: Safety and eEffectiveness of everolimus in the treatment of patients with carcinoid syndrome have has not been established.

Neuroendocrine Tumors of the Pancreas (Well-Differentiated Grade 1/2)

PanNET-2A

- Footnote removed: See Principles of Systemic Anti-Tumor Therapy (NE-F). (Also pages PanNET-4 and PanNET-5)
- New footnote n added: For symptom and/or tumor control, octreotide LAR 20–30 mg IM or lanreotide 120 mg SC every 4 weeks. For added symptom control, octreotide 100–250 mcg SC TID can be considered. (Also pages PanNET-4 and PanNET-5)
 PanNET-3
- Footnote p revised: SSTR-based imaging only if treatment with octreotide LAR or lanreotide is planned. Octreotide LAR or lanreotide can be considered but only if tumor expresses SSTRs should only be given if tumor demonstrates SSTRs. In the absence of SSTRs, octreotide LAR or lanreotide can profoundly worsen hypoglycemia. (See Discussion for details).

PanNET-4

 Management of Primary Non-Metastatic Disease, option following Distal revised: Distal pancreatectomy + peripancreatic lymphadenectomy dissection + splenectomy. (Also page PanNET-5)

PanNET-6

- Surveillance, 12 wk-12 mo post-resection:
- > Third bullet revised: Abdominal multiphasic CT or MRI and chest CT (± contrast) as clinically indicated.
- ▶ New bullet added: Chest CT (± contrast) as clinically indicated.

PanNET-7

• Last column, fifth option revised: PRRT with 177Lu-dotatate (if SS7R-positive imaging and progression on octreotide LAR or lanreotide).

NCCN NCCN NCCN Network[®]

NCCN Guidelines Version 2.2022
 Neuroendocrine and Adrenal Tumors

NCCN Guidelines Index Table of Contents Discussion

Updates in Version 1.2022 of the NCCN Guidelines for Neuroendocrine and Adrenal Tumors from Version 4.2021 include:

PanNET-7A

 Footnote bb revised: If clinically significant disease progression, treatment with octreotide LAR or lanreotide should be discontinued for non-functional tumors and continued in patients with functional tumors; those these regimens may be used in combination with any of the subsequent options. For details on the administration of octreotide LAR or lanreotide with 177Lu-dotatate, see NE-G.
 Neuroendocrine Tumors of Unknown Primary

NUP-1

- Following Primary not discovered pathway, new option added: Well-differentiated Grade 3.
- New options added: See Management of Well-Differentiated Grade 3 Locoregional Disease (WDG3-2) and Locally Advanced/Metastatic Disease: Favorable biology (WDG3-3) or Locally Advanced/Metastatic disease: Unfavorable biology (WDG3-4).

Neuroendocrine Tumors, Well-Differentiated Grade 3

WDG3-1

- Evaluation, Recommended, third bullet revised: SSTR-PET/CT or SSTR-PET/MRI (in patients with tumors Ki ≤55%).
- Footnote f revised: There are limitations in terms of the data for what the appropriate cutoff should be, as well as variability/heterogeneity of Ki-67 in a given tumor and over time in serial biopsies. The clinical course *can be heterogeneous and treatment considerations need to account for both pathologic and clinical features* and histopathologic workup combined should dictate therapy, not solely Ki-67. (Also pages WDG3-2, WDG3-3A, and WDG3-4)

<u>WDG3-2</u>

- New footnote g added: See Principles of Systemic Anti-Tumor Therapy (NE-F 4 of 9). (Also pages WDG3-3A and WDG3-4)
- Footnote h revised: Temozolomide ± capecitabine Mmay have more activity in tumors arising in pancreas compared to GI NETs. (Also page WDG3-3A and WDG3-4)

WDG3-3

- Treatment
- Following Resectable pathway, option revised: Resection of primary + metastatic sites, if feasible, with acceptable risk and toxicity profile.
- Following Clinically significant tumor burden or evidence of disease progression pathway:
 - ♦ Third option revised: PRRT with 177Lu-dotatate (if SSTR-positive).

◊ Sixth option revised: Pembrolizumab (if MSI-H, dMMR, or for TMB-H tumors ([≥10 mut/Mb]) (category 2B).

• Surveillance, second row, Every 12–24 weeks (depending on tumor biology), third bullet revised: Abdominal/pelvic MRI with contrast or Chest/aAbdominal/pelvic multiphasic CT.

WDG3-3A

- Footnote k revised: Pembrolizumab is an option can be considered for patients with mismatch repair-deficient (dMMR), microsatellite instability-high (MSI-H), or advanced tumor mutational burden-high (TMB-H) tumors (as determined by an FDA-approved test) that have progressed following prior treatment and have no satisfactory alternative treatment options. (Also page WDG3-4)
- New footnote m added: For symptom and/or tumor control, octreotide LAR 20–30 mg IM or lanreotide 120 mg SC every 4 weeks. For added symptom control, octreotide 100–250 mcg SC TID can be considered.

<u>WDG3-4</u>

- Treatment, Systemic therapy options, fourth bullet revised: Pembrolizumab (if MSI-H, dMMR, or for TMB-H tumors ([210 mut/Mb]).
- Surveillance, third bullet revised: Abdominal/pelvic MRI with contrast or chest/aAbdominal/pelvic multiphasic CT.

NCCN Guidelines Version 2.2022 Comprehensive Neuroendocrine and Adrenal Tumors

NCCN Guidelines Index **Table of Contents** Discussion

Updates in Version 1.2022 of the NCCN Guidelines for Neuroendocrine and Adrenal Tumors from Version 4.2021 include:

Extrapulmonary Poorly Differentiated Neuroendocrine Carcinoma/Large or Small Cell Carcinoma/Mixed Neuroendocrine-Non-Neuroendocrine Neoplasm

PDNEC-1

NCCN

• Tumor Type, Extrapulmonary:

National

Cancer

Network[®]

- Second bullet revised: Large or small cell carcinoma (other than lung).
- Third bullet revised: Unknown primary (poorly differentiated) Mixed neuroendocrine-non-neuroendocrine neoplasm.
- Treatment, following Resectable pathway, bullet removed: RT alone.
- New footnote c added: Poorly differentiated neuroendocrine carcinomas are often associated with non-neuroendocrine components such as adeno or squamous cell carcinoma. Management of these tumors is controversial. Often, chemotherapy regimens for non-neuroendocrine components may be considered.
- Footnote e revised: Pembrolizumab can be considered for patients with mismatch repair-deficient (dMMR), microsatellite instability-high-(MSI-H), or advanced tumor mutational burden-high (TMB-H (≥10 mut/Mb) tumors (as determined by an FDA-approved test) that have progressed following prior treatment and have no satisfactory alternative treatment options.

Adrenal Gland Tumors

AGT-1

- Evaluation:
- Following Morphologic evaluation pathway, Adrenal protocol:
 - ◊ First bullet revised: Non-contrast CT with and without contrast (if HU < +10, no further imaging).
 - New sub-bullet added: If > +10 HU, proceed with contrast CT with washout.
 - ♦ Second bullet revised: MRI with or and without contrast to determine size, heterogeneity, lipid content (MRI), contrast washout (CT), and margin characteristics.
- Following Functional evaluation pathway, Biochemical workup (See NE-C) for:
 - ♦ Bullet removed: Suspected adrenocortical carcinoma (ACC).
 - ♦ New bullet added: Androgen excess.
- Footnote removed: See Principles of Imaging (NE-B).
- Footnote e revised: For benign-appearing lesions, refer to the Endocrine Society's Clinical Practice Guidelines for the Treatment of Cushing's Syndrome (Nieman LK, et al. J Clin Endocrinol Metab 2015:100:2807-2831 Fleseriu M, et al. Lancet Diabetes Endocrinol 2021;9:847-875). (Also page AGT-3)
- New footnote f added: ACC can oftentimes secrete multiple hormones.

AGT-2

- Additional Evaluation:
- Option following Rule out pheochromocytoma pathway revised: Consider image-guided needle biopsy if clinical suspicion of pheochromocytoma is low, metanephrines ± catecholamines are normal, and the results will impact management.
- > Primary aldosteronism pathway, suspect benign, option following Surgical candidate revised: Consider adrenal vein sampling for aldosterone and cortisol.

NCCN Guidelines Version 2.2022 Comprehensive Neuroendocrine and Adrenal Tumors

Updates in Version 1.2022 of the NCCN Guidelines for Neuroendocrine and Adrenal Tumors from Version 4.2021 include:

AGT-3

NCCN

- Top option following Hypercortisolemia pathway revised: Tumor <4 cm and benign-appearing lesion. AGT-5
- Treatment, following Locoregional unresectable or Metastatic disease pathway, fourth bullet revised: Consider systemic therapy preferably in clinical trial (See Principles of Systemic Anti-Tumor Therapy for Locoregional Unresectable or Metastatic Adrenocortical Tumors Carcinoma [AGT-A NE-F 6 of 9]).
- Footnote w revised: Monitor mitotane blood levels. Some institutions recommend target levels of 14–20 mcg/mL if tolerated. Steady-state levels may be reached several months after initiation of mitotane. Life-long hydrocortisone ± fludrocortisone replacement may be usually is required with mitotane.

Paraganglioma/Pheochromocytoma

National

Cancer

Network[®]

PHEO-1

- Evaluation, As appropriate, if metastatic or multifocal disease suspected, fifth bullet revised: MIBG scan with SPECT/CT.
- Footnote f revised: Both catecholamines and metanephrines/normetanephrines can produce represent false-positive results (see NE-C).
- Footnote I revised: MIBG scans are less sensitive than FDG-PET and 68Ga-DOTATATE for metastatic and multifocal paragangliomas/ pheochromocytomas. SPECT/CT imaging of involved sites is recommended. Obtain MIBG scan if considering treatment with I131-MIBG. PHEO-2
- Page header added to top left of page: Medical Preparation For Treatment
- Primary Treatment:
- Following Locally unresectable pathway, options revised:
 - ♦ Observe, if asymptomatic or slow-growing, low-volume disease or For secreting tumors € continue medical therapy alpha blockade forsecreting tumors, and:
 - New bullets added:
 - Clinical trial (preferred) or
 - SSAs (octreotide LAR or lanreotide) or
 - Sunitinib 37.5 mg once daily or
 - Sixth bullet revised: If SSR-positive imaging: cConsider PRRT with 177Lu-dotatate, or octreotide or lanreotide (if symptomatic) (if SSTR-positive).
- Following Distant metastases pathway, options revised:
 - Observe, if asymptomatic or slow-growing, low-volume disease or For secreting tumors Continue medical therapy alpha blockade forsecreting tumors, and:
 - New bullets added:
 - SSAs (octreotide LAR or lanreotide) or
 - Sunitinib 37.5 mg once daily or
 - First bullet revised: Clinical trial, (preferred) or
 - Sixth bullet revised: If SSR-positive PET imaging: cConsider PRRT with 177Lu-dotatate (if SSTR-positive) or.

NCCN Guidelines Version 2.2022 Comprehensive Neuroendocrine and Adrenal Tumors

NCCN Guidelines Index **Table of Contents** Discussion

Updates in Version 1.2022 of the NCCN Guidelines for Neuroendocrine and Adrenal Tumors from Version 4.2021 include:

PHEO-2A

NCCN

National

Cancer

Network[®]

- New footnote r added: See Principles of Systemic Anti-Tumor Therapy (NE-F 7 of 9).
- Footnote s revised: For symptom control, octreotide 150–250 mcg SC TID or octreotide LAR 20–30 mg IM or lanreotide 90–120 mg SC every 4 weeks. Dose and frequency may be further increased for symptom control as needed. Therapeutic levels of octreotide would not be expected to be reached for 10-14 days after LAR injection. Short-acting octreotide can be added to octreotide LAR for rapid relief of symptoms or for breakthrough symptoms. For details on the administration of short-acting and/or long-acting octreotide with 177Lu-dotatate, see NE-G. For symptom and/or tumor control, octreotide LAR 20–30 mg IM or lanreotide 120 mg SC every 4 weeks. For added symptom control, octreotide 100–250 mcg SC TID can be considered.
- New footnote t added: SSAs may be used for indolent, low-volume, progressing disease for antiproliferative effect and/or antisecretory effect. Data about anti-proliferative effects are limited.

PHEO-3

- Following Locally unresectable disease or Distant metastases pathway, options under Consider imaging:
- Third sub-bullet added: MIBG with SPECT/CT (if previous MIBG-positive or concern for disease progression) prior to considering radionuclide therapy or
- Fourth sub-bullet revised: FDG-PET/CT for bone-dominant disease or
- > Fifth sub-bullet revised: SSTR-PET/CT or SSTR-PET/MRI (if previous SSTR-positive or concern for disease progression) prior to considering radionuclide therapy

Multiple Endocrine Neoplasia, Type 1

MEN1-2

• Fourth pathway revised: Bronchial/Thymic NETs.

MEN1-A

• Footnote 4 revised: Niederle B, Selberherr A, Bartsch D, et al. Multiple Endocrine Neoplasia Type 1 (MEN1) and the Pancreas - Diagnosis and Treatment of Functioning and Non-Functioning Pancreatic and Duodenal Neuroendocrine Neoplasia within the MEN1 Syndrome - An International Consensus Statement [published online ahead of print September 24, 2020]. Neuroendocrinology 2020-2021;111:609-630. Multiple Endocrine Neoplasia, Type 2

MEN2-1

- Clinical Evaluation, Pheochromocytoma, bullet added: Plasma free or 24-hour urine fractionated metanephrines and normetanephrines ± serum or 24-hour urine catecholamines.
- Treatment, top pathway revised: See NCCN Guidelines for Medullary Thyroid Carcinoma.
- Sureillance, following Parathyroidectomy, option revised: See NCCN Guidelines for Medullary Thyroid Carcinoma.
- New footnotes added:
- Footnote f: See Principles of Pathology for Diagnosis and Reporting of Neuroendocrine Tumors (NE-A).
- Footnote g: See Principles of Biochemical Testing (NE-C).
- Footnote h: Consider medical alert ID for hormonally secreting pheochromocytomas in situ or metastatic disease.
- > Footnote i: Review concurrent medication(s) for those that may interfere with plasma metanephrines evaluation. Elevations that are 3 times above the upper limit of normal are diagnostic.
- Footnote j: Both catecholamines and metanephrines/normetanephrines can represent false-positive results (see NE-C).

NCCN Guidelines Version 2.2022 Comprehensive **Neuroendocrine and Adrenal Tumors**

NCCN Guidelines Index **Table of Contents** Discussion

Updates in Version 1.2022 of the NCCN Guidelines for Neuroendocrine and Adrenal Tumors from Version 4.2021 include:

NE-A 1 of 5

NCCN

National

Cancer

Network[®]

• Optional Information, fifth bullet revised: Background pathology of organ (ie, PanIN, enterochromaffin-like [ECL] cell hyperplasia). **NE-A 2 of 5**

• Footnote c revised: In most mixed neuroendocrine-non-neuroendocrine neoplasms (MINENs or MiNENs), both the neuroendocrine and nonneuroendocrine components are poorly differentiated, and the neuroendocrine component has proliferation indexes in the same range as other NECs, but this conceptual category allows for the possibility that one or both components may be well differentiated; when feasible, each component should therefore be graded separately.

NE-B

 Anatomic Imaging, second bullet revised: The liver is a common metastatic site for NET, and these metastatic lesions are often hypervascular. Therefore, multiphasic imaging of the liver with contrast enhancement (arterial and portal venous phase) should be performed whenever possible. Following arterial-phase imaging of the liver, imaging of the abdomen and pelvis can be performed in the portal-venous phase of enhancement ...

NE-C 1 of 4

- First bullet revised: Some NETs can secrete specific neuroendocrine hormones. Hormonal workup should be guided by the presence of symptoms of the excess hormone. Screening for hormones in asymptomatic individuals with asymptomatic disease is not routinely required.
- Second bullet revised: Proton pump inhibitors (PPIs), other drugs, some medical conditions, and certain foods are known to cause false elevations in serum gastrin and chromogranin A. To confirm diagnosis, serum gastrin should ideally be checked when fasting and off PPI for >1 week. However, PPI should be continued in patients with overt clinical symptoms of gastrinoma and/or risks of complications.
- Significant changes made to table.

NE-C 2 of 4

- Pheochromocytoma/Paraganglioma, Testing:
- > First bullet revised: Plasma free or 24-hour urine fractionated metanephrines and normetanephrines ± serum or 24-hour urine catecholamines.
- Second bullet revised: Gervical paragangliomas: cConsider serum and urine catecholamines or methoxytyramine (the metabolite of dopamine).
- Primary aldosteronism, Testing, first bullet revised: Screening: Suppressed renin/renin activity in association with an elevated plasma aldosterone level (> 15 10 ng/dL).

NE-C 3 of 4

- Footnotes revised:
- Footnote b: For additional information on biochemical testing for Cushing syndrome hypercortisolemia, refer to the Endocrine Society's Clinical Practice Guidelines for the Treatment of Cushing's Syndrome: Nieman LK, Biller BMK, Findling JW, et al. Treatment of Cushing's Syndrome: An Endocrine Society Clinical Practice Guideline. J Clin Endocrinol Metab 2015:100:2807-2831. Fleseriu M. Auchus R. Bancos I. et al. Consensus on diagnosis and management of Cushing's disease: a guideline update. Lancet Diabetes Endocrinol. 2021;9:847-875.
- > Footnote e: 24-hour urine for aldosterone, sodium and potassium should be considered for definitive diagnosis Oral or intravenous salt loading and measurement of urine or plasma aldosterone to test for adequate suppression.

NCCN Guidelines Version 2.2022 Comprehensive Neuroendocrine and Adrenal Tumors

NCCN Guidelines Index **Table of Contents** Discussion

Updates in Version 1.2022 of the NCCN Guidelines for Neuroendocrine and Adrenal Tumors from Version 4.2021 include:

NE-C 4 of 4

NCCN

• Reference 7 was updated.

National

Cancer

Network[®]

NE-D

- Second bullet, new sub-bullet added: Assess implications of pancreatoduodenectomy (Whipple procedure) in metastatic disease. In this setting, such surgery is usually not curative and impacts liver-directed therapy long-term.
- New bullet added: In the setting of metastatic disease, resection of small bowel NET (primary tumor and mesenteric lymph nodes) should be performed when symptoms arise from the primary tumor. In asymptomatic cases, resection should be considered to reduce future obstruction, mesenteric ischemia, bleeding, or perforation,
- Sixth bullet revised: Cytoreductive surgery of >90% of resectable, for distant metastatic disease (typically but not exclusively hepatic) is routinely recommended in patients in whom >90% of disease can be safely resected by surgery with or without ablation (if primary tumorresected) may provide symptomatic relief, prevent future symptoms, and improve progression-free survival for patients with functioning tumors. This strategy is particularly appropriate for patients with relatively indolent metastatic small bowel NETs, and less appropriate for patients in whom rapid progression of disease is expected after surgery ...
- Ninth bullet revised: Octreotide therapy should be administered considered parenterally prior to induction of anesthesia in patients with functional NETs carcinoid syndrome to prevent carcinoid crisis.

NE-E 1 of 8

• Link added to bottom of page: See NCCN Guidelines for Genetic/Familial High-Risk Assessment: Breast, Ovarian, and Pancreatic (EVAL-A, EVAL-B).

NE-E 3 of 8

- Option 4 revised: Criteria Recommend for Genetic Risk Evaluation and Genetic Testing for Hereditary Endocrine Neoplasia Syndromes. Endocrine neoplasia manifestations or medical conditions associated with specific hereditary syndromes and clinical manifestations are outlined in this table: See Tumor Associations of Hereditary Endocrine Neoplasia Syndromes (NE-E 4 of 8).
- Bullet removed: Recommend evaluation in a patient with any of the following.
- Fist bullet revised: Adrenal Adrenocortical carcinoma (ACC). See Hereditary Cancer Predisposition Syndromes Associated with Adrenocortical Carcinoma (NE-E 6 of 8).
- Sixth bullet revised: Clinical suspicion for MEN2 due to the presence of medullary thyroid cancer or other combination of MEN2- related features. See Overview of Hereditary Endocrine Neoplasia Syndromes (NE-E 4 of 7).
- New option 5 added: Consider Genetic Risk Evaluation and Genetic Testing:

▶ New bullets added:

- ♦ In a patient with duodenal/pancreatic neuroendocrine tumor at any age.
- ♦ Genetic testing may be a consideration for patients with other combinations of tumors or cancers in the patient and/or their family members.
- Footnote removed: Genetic testing may be a consideration for patients with other combinations of tumors or cancers in the patient and/or their family members.

NCCN Guidelines Version 2.2022 Comprehensive **Neuroendocrine and Adrenal Tumors**

NCCN Guidelines Index **Table of Contents** Discussion

Updates in Version 1.2022 of the NCCN Guidelines for Neuroendocrine and Adrenal Tumors from Version 4.2021 include:

NE-E 4 of 8

NCCN

National

Cancer

Network[®]

- Table heading revised: Overview Tumor Associations of Hereditary Endocrine Neoplasia Syndromes. (Also page NE-E 5 of 8)
- Multiple endocrine neoplasia type 2 (RET), Surveillance, second link revised: NCCN Guidelines for Thyroid Cancer Carcinoma (MEDU-4 and MEDU-5).
- Footnotes moved to new reference page NE-E 8 of 8:
- Thakker RV, Newey PJ, Walls GV, et al. Clinical practice guidelines for multiple endocrine neoplasia type 1 (MEN1). J Clin Endocrinol Metab 2012;97:2990-3011. (Also page NE-E 5 of 8)
- > Wells SA Jr, Asa SL, Dralle H, et al. Revised American Thyroid Association guidelines for the management of medullary thyroid carcinoma. Thyroid 2015;25:567-610. (Also page NE-E 7 of 8)

NE-E 5 of 8

- Footnotes moved to new reference page NE-E 8 of 8:
- Miller DT, Freedenberg F, Schorry E, et al. Health supervision for children with neurofibromatosis type 1. Pediatrics 2019;143:e20190660. (Also page NE-E 7 of 8)
- > The VHL Alliance. The VHL Handbook: What you need to know about VHL. 6th ed. 2020. (Also page NE-E 7 of 8)

NE-E7 of 8

- First heading revised: Paraganglioma/Pheochromocytoma (PCC/PGL)-specific Screening Recommendations for Patients with Confirmed Germline Hereditary Syndromes.
- Hereditary (PGL/PCC) syndrome:
 - ♦ First bullet revised: Surveillance starting at 6–8 10 years for patients with SDHB mutations and 10–15 years for patients with all other SDHx mutations:
 - Third sub-bullet revised: Cross-sectional imaging of skull base to pelvis every 2-3 years ...
 - Sub-bullet added: Since SDH genes have variability in their tumor penetrance and risk for malignancy, consideration can be given to modified screening intervals, especially for less penetrant genes such as SDHA.
- > von Hippel Lindau syndrome (VHL), third bullet revised: Abdominal MRI (preferred) or CT with and without IV contrast every 2–3 years starting at age 15 years.
- Footnotes moved to new reference page NE-E 8 of 8:
- Redman SP, Erez A, Druker H, et al. Von Hippel Lindau and Hereditary Pheochromocytoma/Paraganglioma Syndromes: Clinical Features, Genetics, and Surveillance Recommendations in Childhood. Clin Cancer Res 2017;23:e68-e75.
- > Muth A, Crona J, Gimm O, et al. Genetic testing and surveillance guidelines in hereditary pheochromocytoma and paraganglioma. J Intern Med 2019;285:187-204.
- Tufton N, Sahdev A, Akker SA. Radiological Surveillance Screening in Asymptomatic Succinate Dehydrogenase Mutation Carriers. J Endocr Soc 2017;1:897-907.
- Neumann HPH, Young WF Jr, Eng C. Pheochromocytoma and Paraganglioma. N Engl J Med 2019;381:552-565.
- Footnotes revised:
- Footnote f: Patients with SDHD, SDHAF2, and MAX patients are most at risk if the pathogenic variant was paternally inherited ...
- > Footnote g: Available data suggest that patients with SDHAF2 patients mutations are primarily at risk for head and neck tumors and patients with MAX patients mutations are primarily at risk for adrenal tumors ...

NCCN NCCN Network[®]

NCCN Guidelines Version 2.2022
 Neuroendocrine and Adrenal Tumors

NCCN Guidelines Index Table of Contents Discussion

Updates in Version 1.2022 of the NCCN Guidelines for Neuroendocrine and Adrenal Tumors from Version 4.2021 include:

NE-E 8 of 8

• New reference 9 added: Amar L, Pacak K, Steichen O, et al. International consensus on initial screening and follow-up of asymptomatic SDHx mutation carriers. Nat Rev Endocrinol 2021;17:435-444.

<u>NE-F 1 of 9</u>

- Header revised: Principles of Systemic Anti-Tumor Therapy: Recurrent, Locoregionally Advanced, and/or Distant Metastatic Neuroendocrine Tumors of the Gastrointestinal Tract (Well-Differentiated Grade 1/2), Lung, and Thymus.
- First bullet revised: Systemic therapy may not be appropriate for every patient with *recurrent*, locoregionally advanced, *and/or distant* metastatic disease. Consider multidisciplinary discussion to determine the best choice of treatment, including: observation for patients with stable disease with mild tumor burden, hepatic regional liver-directed therapy for patients with liver-predominant metastases, cytoreductive surgery, or systemic therapy, which may be appropriate considerations.
- Neuroendocrine Tumors of the Gastrointestinal Tract (Well-Differentiated Grade 1/2) table:
- > First colum revised: Recurrent, Locoregional Advanced Disease, and/or Distant Metastases (if progression on octreotide LAR or lanreotide)
- Preferred Regimens, second bullet revised: PRRT with 177Lu-dotatate (if SS7R-positive imaging and progression on octreotide LAR/ lanreotide) (category 1 for progressive mid-gut tumors).
- Useful in Certain Circumstances, under consider (listed in alphabetical order), sub-bullet revised: Cytotoxic chemotherapy, if no other options feasible (all category 3): Anticancer agents such as 5-fluorouracil (5-FU), capecitabine, dacarbazine, oxaliplatin, streptozocin, and temozolomide can be used in patients with progressive *disease* metastases for whom there are no other treatment options. (See Discussion for details.)
- Footnotes revised:
- Footnote a: For symptom control, octreotide 150–250 mcg SC TID or octreotide LAR 20–30 mg IM or lanreotide 120 mg SC every 4 weeks. Dose and frequency may be further increased for symptom control as needed. Therapeutic levels of octreotide would not be expected to be reached for 10–14 days after LAR injection. Short-acting octreotide can be added to octreotide LAR for rapid relief of symptoms or for breakthrough symptoms. For symptom and/or tumor control, octreotide LAR 20–30 mg IM or lanreotide 120 mg SC every 4 weeks. For added symptom control, octreotide 100–250 mcg SC TID can be considered.
- Footnote c: If clinically significant disease progression, treatment with octreotide LAR or lanreotide should be discontinued for nonfunctional tumors and continued in patients with functional tumors; these regimens and may be used in combination with any of the systemic therapy subsequent options ... (Also page NE-F 2 of 9)
- Footnote d: Safety and eEffectiveness of everolimus in the treatment of patients with carcinoid syndrome have has not been established. (Also page NE-F 2 of 9)

NCCN Guidelines Version 2.2022 Comprehensive Neuroendocrine and Adrenal Tumors

Updates in Version 1.2022 of the NCCN Guidelines for Neuroendocrine and Adrenal Tumors from Version 4.2021 include:

NE-F 2 of 9

NCCN

National

Cancer

Network[®]

- Header revised: Principles of Systemic Anti-Tumor Therapy: Locoregionally Advanced and/or Recurrent and/or Distant Metastatic Neuroendocrine Tumors of the Gastrointestinal Tract (Well-Differentiated Grade 1/2), Lung, and Thymus.
- First bullet revised: Systemic therapy may not be appropriate for every patient with locoregionally advanced or recurrent and/or distant metastatic disease. Consider multidisciplinary discussion to determine the best choice of treatment, including: observation for patients with stable disease with mild tumor burden, hepatic regional liver-directed therapy for patients with liver-predominant metastases, cytoreductive surgery, or systemic therapy, which may be appropriate considerations.
- Fifth bullet revised: For management of hormone related symptoms for GI tumors, see NET-9. For management of carcinoid syndrome, see NET-12.
- Bronchopulmonary/Thymus Neuroendocrine Tumors table:
- First column of table revised: Recurrent and/or Distant Metastases (clinically significant tumor burden and low grade/progression/ intermediate grade [atypical carcinoid] or symptomatic).
- Useful in Certain Circumstances, first bullet revised: PRRT with 177Lu-dotatate (if SS7R-positive imaging and progression on octreotide) LAR or lanreotide.
- Footnote a added: For symptom and/or tumor control, octreotide LAR 20–30 mg IM or lanreotide 120 mg SQ every 4 weeks. For added symptom control, octreotide 100-250 mcg SC TID can be considered. (Also pages NE-F 3 of 9, NE-F 4 of 9, and NE-F 7 of 9)
- Footnote removed: Chemoradiation is thought to have most efficacy for tumors with atypical histology or tumors with higher mitotic and proliferative indices (eg, Ki-67). There are limited data on the efficacy of chemoradiation for unresectable IIIA or IIIB low-grade lung neuroendocrine tumors; however, some panel members consider chemoradiation in this situation.
- Footnote f revised: Cisplatin + etoposide, carboplatin + etoposide, or temozolomide ± capecitabine & can be considered for intermediategrade/atypical tumors with Ki-67 proliferative index and mitotic index in the higher end of the defined spectrum. **NE-F 3 of 9**
- Header revised: Principles of Systemic Anti-Tumor Therapy: Recurrent, Locoregionally Advanced and/or Distant Metastatic Pancreatic Neuroendocrine Tumors (Well-Differentiated Grade 1/2).
- First bullet revised: Systemic therapy may not be appropriate for every patient with recurrent, locoregionally advanced, and/or distant metastatic disease. Consider multidisciplinary discussion to determine the best choice of treatment, including: observation for patients with stable disease with mild tumor burden, hepatic regional liver-directed therapy for patients with liver-predominant metastases, cytoreductive surgery, or systemic therapy, which may be appropriate considerations.
- Pancreatic Neuroendocrine Tumors (Well-Differentiated Grade 1/2) table:
- First column revised: Recurrent, Locoregional Advanced Disease, and/or Distant Metastases
- Preferred Regimens:
 - ♦ Second bullet revised: Octreotide LAR or lanreotide (if SSTR-positive imaging).
- ♦ Fifth bullet revised: PRRT with 177Lu-dotatate (if SS7R positive imaging and progression on octreotide LAR or lanreotide).
- Footnote c added: If clinically significant disease progression, treatment with octreotide LAR or lanreotide should be discontinued for nonfunctional tumors and continued in patients with functional tumors; these regimens may be used in combination with any of the subsequent options. For details on the administration of octreotide LAR or lanreotide with 177Lu-dotatate, see NE-G.

NCCN Guidelines Version 2.2022 Comprehensive Neuroendocrine and Adrenal Tumors

Updates in Version 1.2022 of the NCCN Guidelines for Neuroendocrine and Adrenal Tumors from Version 4.2021 include:

NE-F 4 of 9

NCCN

National

Cancer

Network[®]

- New Principles of Systemic Anti-Tumor Therapy: Well-Differentiated, Grade 3 Neuroendocrine Tumors page added. NE-F 5 of 9
- Page heading revised: Principles of Systemic Anti-Tumor Therapy: Extrapulmonary Poorly Differentiated Neuroendocrine Carcinoma/Large or Small Cell (Extrapulmonary) Carcinoma/Mixed Neuroendocrine-Non-Neuroendocrine Neoplasm.
- Table heading revised: Extrapulmonary Poorly Differentiated Neuroendocrine Carcinoma/Large or Small Cell (Extrapulmonary) Carcinoma/ Mixed Neuroendocrine-Non-Neuroendocrine Neoplasm.
- > Second column, last bullet added: Capecitabine (when etoposide + platinum is not feasible).
- Last column, last bullet revised: Pembrolizumab (if MSI-H, dMMR, or TMB-H tumors [≥10 mut/Mb]).

NE-F 6 of 9

- Page heading revised: Principles of Systemic Anti-Tumor Therapy: for Locoregional Unresectable/Metastatic Adrenocortical Carcinoma. (Formally page AGT-A)
- Table heading added: Locoregional Unresectable/Metastatic Adrenocortical Carcinoma.
- Footnote I revised: Monitor mitotane blood levels. Some institutions recommend target levels of 14–20 mcg/mL if tolerated. Steady-state levels may be reached several months after initiation of mitotane. Life-long hydrocortisone ± fludrocortisone replacement may be usually is required with mitotane.

NE-F 7 of 9

• New Principles of Systemic Anti-Tumor Therapy: Paraganglioma/Pheochromocytoma page added.

NE-F 8 of 9

• References updated.

NE-G1 of 3

• Preparing Eligible Patients for 177Lu-dotatate, first bullet revised: Do not administer long-acting SSAs (eg, octreotide LAR, lanreotide, octreotide) for 4-6 weeks 4 weeks prior to each 177Lu-dotatate treatment.

NE-G 2 of 3

- Second bullet revised: Aggressive antiemetic prophylaxis is recommended for patients when commercial amino acid solutions are used with PRRT with a 5-HT3 receptor antagonist with or without an NK1 receptor blocker. See NCCN Guidelines for Antiemesis.
- Timing of SSAs (Octreotide or Lanreotide) in Relation to 177Lu-dotate, third bullet revised: There are theoretical concerns regarding the competition between SSAs and 177Lu-dotatate for SS7R binding. Therefore, the following actions are is recommended.
- First sub-bullet revised: Do not administer long-acting SSAs for 4-6 weeks 4 weeks prior to each 177Lu-dotatate treatment.

National Comprehensive Cancer Network® NCCN Guidelines Version 2.2022 Neuroendocrine and Adrenal Tumors

NCCN Guidelines Index Table of Contents Discussion

Updates in Version 1.2022 of the NCCN Guidelines for Neuroendocrine and Adrenal Tumors from Version 4.2021 include:

<u>NE-H 2 of 3</u>

NCCN

- Ablative Therapy changed from category 2B to category 2A.
- Second bullet added: Stereotactic body radiation therapy (SBRT)/stereotactic ablative radiotherapy (SABR) (≤5 fractions) and hypofractionated RT (6–20 fractions) using stereotactic or intensity-modulated RT/volumetric modulated arc therapy techniques with image-guided RT can be considered for oligometastatic disease at multiple sites, including (but not limited to) liver, adrenal, bone (including spine), lung, mediastinum, head and neck, and lymph nodes. An ablative dose is delivered to the tumor while respecting the surrounding organ and adjacent normal tissue constraints. Generally, if this is possible in 5 or fewer fractions, SBRT/SABR techniques are used, while hypofractionated RT is used for larger lesions or lesions next to large vessels, large airways or hollow viscous organs at risk of complications. Motion management and image-guided RT techniques are strongly recommended to maintain RT precision and reduce the risk of toxicity.

<u>NE-I 1 of 2</u>

- Symptom Management:
- CS-diarrhea and flushing:
 - Second sub-bullet revised: Telotristat ethyl 250 mg TID is can be considered specifically recommended for patients with refractory diarrhea secondary to CS (usually with proven elevated serotonin or 5-HIAA), in combination with long-acting SSA ...
 - Fourth sub-bullet revised: Short-acting octreotide, given subcutaneously, administered at doses of 150 100–250 mcg every 8 hours as needed, can be prescribed to patients with suboptimal control of flushing and/or diarrhea.
 - Fifth sub-bullet revised: Serotonin antagonists such as ondansetron can improve refractory CS diarrhea in patients with refractory symptoms patients.
- Carcinoid heart disease (CHD), sub-bullet revised: CHD should be monitored by a cardiologist with expertise in the disease as the echocardiographic diagnosis of CHD can be challenging. Valve replacement (typically tricuspid and pulmonary) is indicated for patients with symptomatic disease patients.

<u>NE-I 2 of 2</u>

- VIP, Management, third bullet revised: Corticosteroids can be effective in patients with SSR SSTR-refractory patients disease.
- New footnote a added: Short-acting octreotide can be added to octreotide LAR or lanreotide for rapid relief of symptoms or for breakthrough symptoms.

Comprehensive NCCN Guidelines Version 2.2022 Neuroendocrine and Adrenal Tumors

NCCN Guidelines Index **Table of Contents** Discussion

CLINICAL PRESENTATIONS AND DIAGNOSIS^a

Neuroendocrine Tumors of the Gastrointestinal Tract (Well-Differentiated

Grade 1/2)^b, Lung, and Thymus

National

Cancer

Network[®]

Clinical presentations:

NCCN

- Jejunal, ileal, colon (See NET-1)
- Duodenal (See NET-2)
- Appendix (See NET-3)
- Rectal (See NET-4)
- Gastric (See NET-5)
- Thymus (See NET-6)
- Bronchopulmonary NET (See NET-7)
- · Locoregional advanced disease and/or distant metastases of the GI tract (See NET-9)
- Locoregional unresectable bronchopulmonary/thymic neuroendocrine tumors (NET) (See NET-10)
- Distant metastatic bronchopulmonary/thymic NET (See NET-11)
- Carcinoid syndrome (See NET-12)

Neuroendocrine Tumors of the Pancreas (Well-Differentiated Grade 1/2)^b Clinical presentations:

- Nonfunctioning pancreatic tumors (See PanNET-1)
- Gastrinoma (See PanNET-2)
- Insulinoma (See PanNET-3)
- Glucagonoma (See PanNET-4)
- VIPoma (See PanNET-5)
- Locoregional unresectable disease and/or distant metastases (See PanNET-7)

Neuroendocrine Tumors of Unknown Primary (Well-Differentiated Grade 1/2) (See NUP-1)^b

Well-Differentiated, Grade 3 Neuroendocrine Tumors (See WDG3-1)

Extrapulmonary Poorly Differentiated Neuroendocrine Carcinoma/Large or Small Cell Carcinoma/Mixed Neuroendocrine-Non-Neuroendocrine Neoplasm (See PDNEC-1)

Adrenal Gland Tumors (See AGT-1)^c

Pheochromocytoma/Paraganglioma (See PHEO-1)

Multiple Endocrine Neoplasia, Type 1 (See MEN1-1)

- Parathyroid
- Pancreatic neuroendocrine tumors (PanNETs)
- Pituitary tumor
- Bronchial/thymic

Multiple Endocrine Neoplasia, Type 2 (See MEN2-1)

- Medullary thyroid carcinoma (Also see NCCN **Guidelines for Thyroid Carcinoma**
- Parathyroid
- Pheochromocvtoma

Merkel Cell Carcinoma (See NCCN Guidelines for Merkel **Cell Carcinoma**)

^a See Principles of Pathology for Diagnosis and Reporting of Neuroendocrine Tumors (NE-A).

^b For well-differentiated grade 3 NET, see WDG3-1. For poorly differentiated/large or small cell carcinomas, see PDNEC-1. ^c Includes adrenal cortical tumors and incidentalomas.

Note: All recommendations are category 2A unless otherwise indicated. Clinical Trials: NCCN believes that the best management of any patient with cancer is in a clinical trial. Participation in clinical trials is especially encouraged.

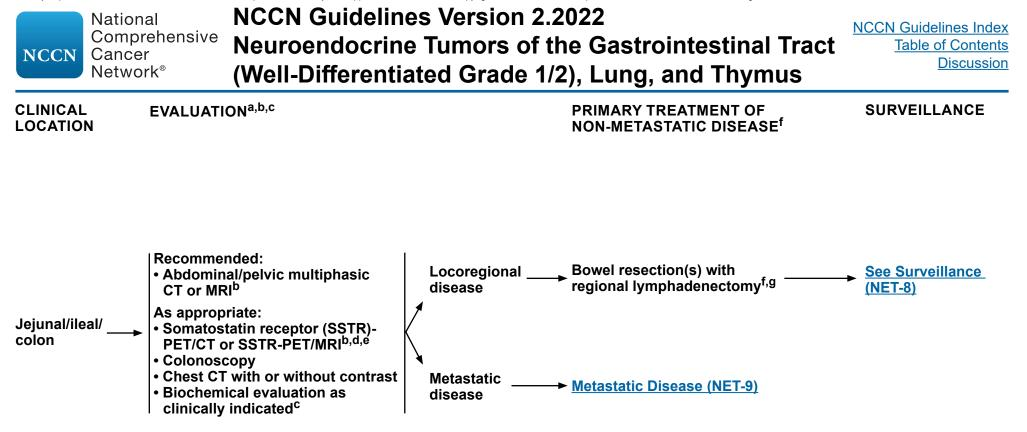

^a See Principles of Pathology for Diagnosis and Reporting of Neuroendocrine Tumors (NE-A).

^b See Principles of Imaging (NE-B).

^c <u>See Principles of Biochemical Testing (NE-C).</u>

^d PET/CT or PET/MRI of skull base to mid-thigh with IV contrast when possible. Data are limited on the optimal timing of scans following administration of somatostatin analogs (SSAs).

^e SSTR PET tracers include: 68Ga-DOTATATE, 64Cu-DOTATATE, and 68Ga-DOTATOC.

f See Surgical Principles for Management of Neuroendocrine Tumors (NE-D).

^g Should include:

- Manual palpation of the entire bowel, as synchronous tumors may be present.
- Assess for proximity to or involvement of the superior mesenteric artery and vein.

Note: All recommendations are category 2A unless otherwise indicated.

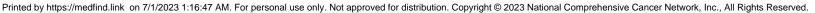

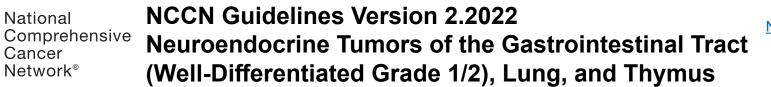

NCCN Guidelines Index Table of Contents Discussion

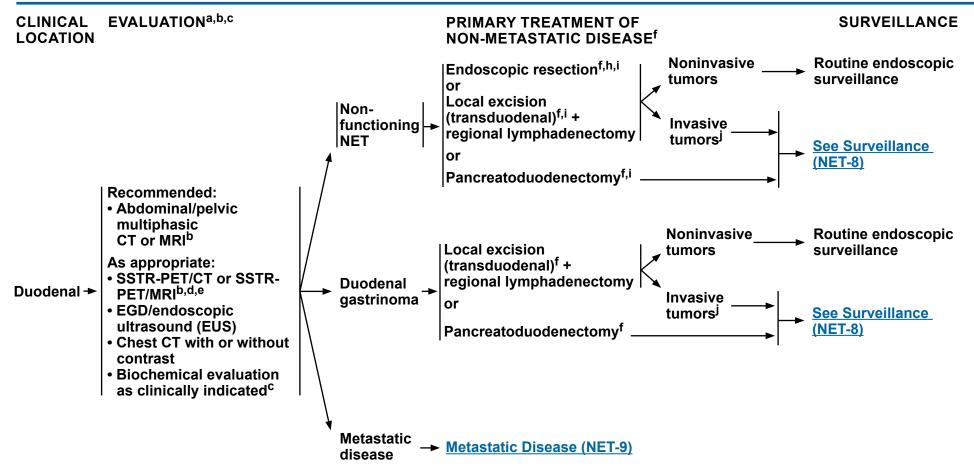

^a See Principles of Pathology for Diagnosis and Reporting of Neuroendocrine Tumors (NE-A).

^b See Principles of Imaging (NE-B).

NCCN

^c See Principles of Biochemical Testing (NE-C).

^d PET/CT or PET/MRI of skull base to mid-thigh with IV contrast when possible. Data are limited on the optimal timing of scans following administration of SSAs.

^e SSTR PET tracers include: 68Ga-DOTATATE, 64Cu-DOTATATE, and 68Ga-DOTATOC. ^f See Surgical Principles for Management of Neuroendocrine Tumors (NE-D). ^h If endoscopic resection performed, follow-up EGD as appropriate.
 ⁱ For non-ampullary tumors, endoscopic or local excision is preferred. Pancreaticoduodenectomy should be considered for ampullary tumors not amenable to endoscopic or local excision.
 ^j Invasion into muscle (see Staging, ST-2).

Note: All recommendations are category 2A unless otherwise indicated.

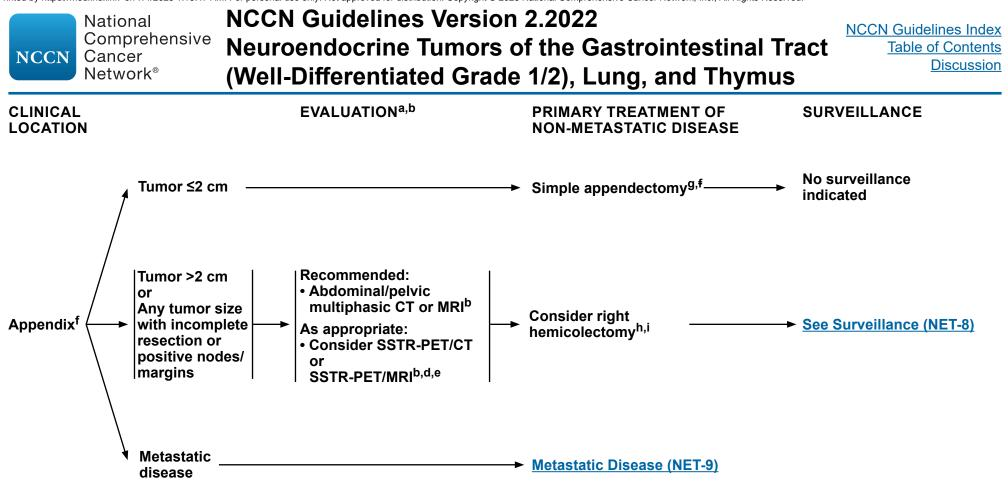

^a See Principles of Pathology for Diagnosis and Reporting of Neuroendocrine Tumors (NE-A).

^b See Principles of Imaging (NE-B).

^d PET/CT or PET/MRI of skull base to mid-thigh with IV contrast when possible. Data are limited on the optimal timing of scans following administration of SSAs.

^e SSTR PET tracers include: 68Ga-DOTATATĚ, 64Cu-DOTATATE, and 68Ga-DOTATOC.

^f Some appendiceal neuroendocrine tumors will have mixed histology, including elements of adenocarcinoma. Such tumors should be managed according to colon cancer guidelines. <u>See NCCN Guidelines for Colon Cancer</u>.

⁹ See Staging (ST-6). Patients with tumors <2 cm that do not invade beyond the mesoappendix can be considered for observation, after patient-physician discussion. Heller D, et al. J Am Coll Surg 2019;228:839-851. Some institutions will consider more aggressive treatments for 1- to 2-cm tumors with poor prognostic features. See Discussion for details.

^h Greater than 12 lymph nodes should be retrieved.

ⁱ Data are limited on survival benefit from right hemicolectomy.

Note: All recommendations are category 2A unless otherwise indicated.

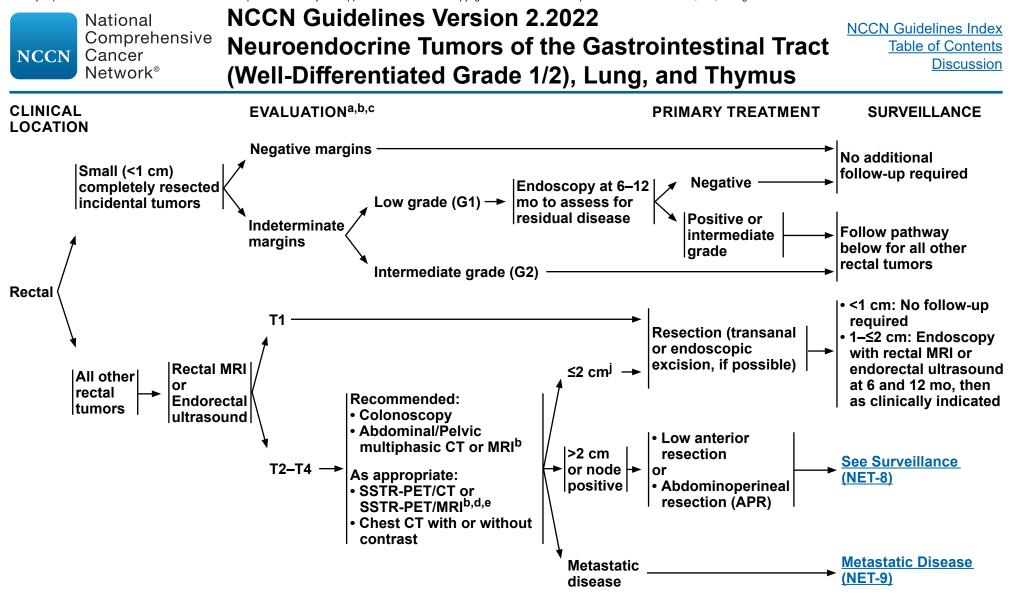

^a See Principles of Pathology for Diagnosis and Reporting of Neuroendocrine Tumors (NE-A).

^b <u>See Principles of Imaging (NE-B).</u>

^c See Principles of Biochemical Testing (NE-C).

^d PET/CT or PET/MRI of skull base to mid-thigh with IV contrast when possible. Data are limited on the optimal timing of scans following administration of SSAs. ^e SSTR PET tracers include: 68Ga-DOTATATE, 64Cu-DOTATATE, and 68Ga-DOTATOC.

^j For 1- to 2-cm tumors, consider examination under anesthesia (EUA) and/or EUS with radical resection if muscularis propria invasion or node positive.

Note: All recommendations are category 2A unless otherwise indicated.

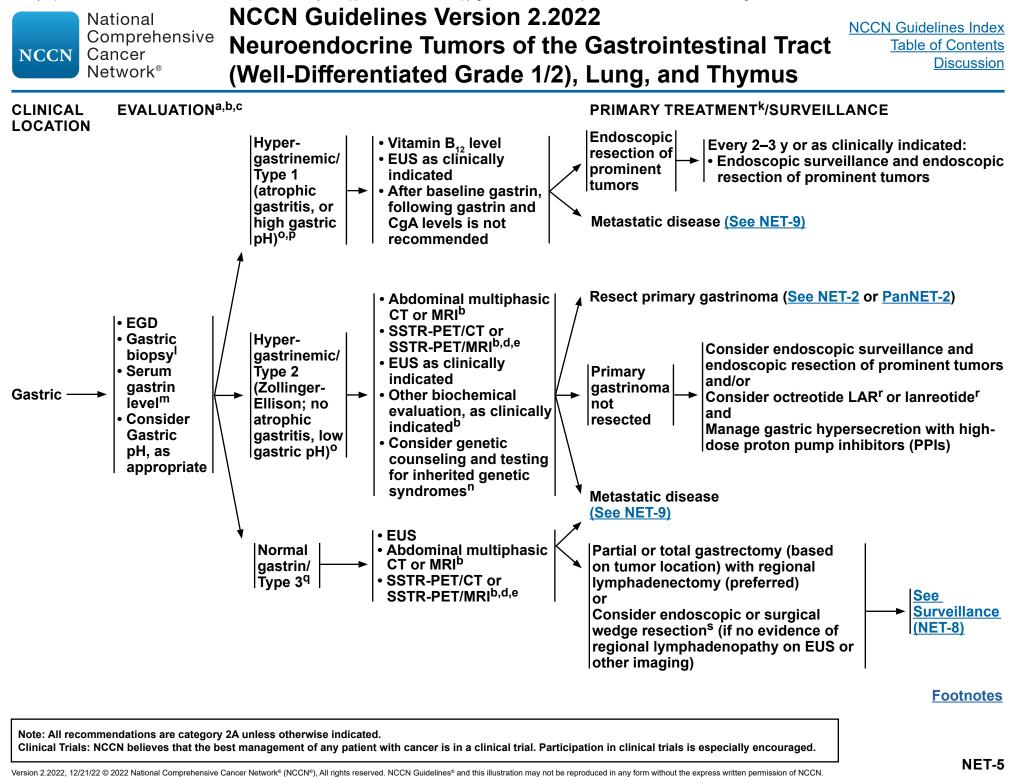

National Comprehensive Cancer Network®

NCCN Guidelines Version 2.2022 Neuroendocrine Tumors of the Gastrointestinal Tract (Well-Differentiated Grade 1/2), Lung, and Thymus

NCCN Guidelines Index Table of Contents Discussion

FOOTNOTES

- ^a See Principles of Pathology for Diagnosis and Reporting of Neuroendocrine Tumors (NE-A).
- ^b <u>See Principles of Imaging (NE-B).</u>
- ^c See Principles of Biochemical Testing (NE-C).
- ^d PET/CT or PET/MRI of skull base to mid-thigh with IV contrast when possible. Data are limited on the optimal timing of scans following administration of SSAs.
- ^e SSTR PET tracers include: 68Ga-DOTATATE, 64Cu-DOTATATE, and 68Ga-DOTATOC.
- k See Surgical Principles for Management of Neuroendocrine Tumors (NE-D).
- ¹ May need multiple biopsies throughout the entire stomach.
- ^m Serum gastrin can be falsely elevated with PPI use. To confirm diagnosis, it should ideally be checked when fasting and off PPI for >1 week. However, PPI should be continued in patients with overt clinical symptoms of gastrinoma and/or risks of complications.
- ⁿ See Principles of Hereditary Cancer Risk Assessment and Genetic Counseling (NE-E).
- ^o Elevated gastrin levels are usually suggestive of type 1 or type 2 tumors.
- ^p For rare, >2 cm, type 1 gastric tumors, workup should include multiphasic CT or MRI of the abdomen. For metastatic disease, see <u>NET-11</u>.
- ^q Type 3 gastric neuroendocrine tumors are sporadic and unifocal.
- ^r For symptom and/or tumor control, octreotide LAR 20–30 mg IM or lanreotide 120 mg SC every 4 weeks. For added symptom control, octreotide 100–250 mcg SC TID can be considered.
- ^s Endoscopic resection should be reserved for small (<1 cm), superficial, low-grade tumors.

Note: All recommendations are category 2A unless otherwise indicated. Clinical Trials: NCCN believes that the best management of any patient with cancer is in a clinical trial. Participation in clinical trials is especially encouraged.

National Comprehensive Cancer Network® NCCN Guidelines Version 2.2022 Neuroendocrine Tumors of the Gastrointestinal Tract (Well-Differentiated Grade 1/2), Lung, and Thymus

NCCN Guidelines Index Table of Contents Discussion

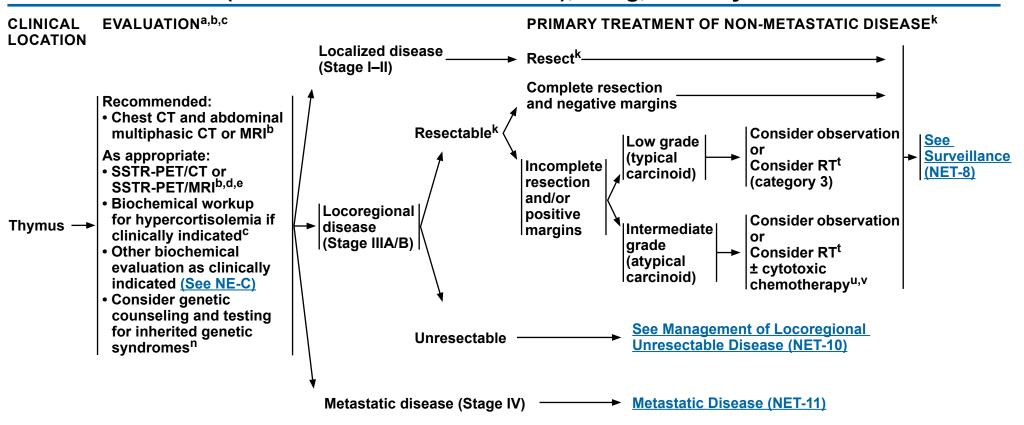

^a See Principles of Pathology for Diagnosis and Reporting of Neuroendocrine Tumors (NE-A).

NCCN

^c See Principles of Biochemical Testing (NE-C).

d PET/CT or PET/MRI of skull base to mid-thigh with IV contrast when possible. Data are limited on the optimal timing of scans following administration of SSAs.

- ^e SSTR PET tracers include: 68Ga-DOTATATĚ, 64Cu-DOTATATE, and 68Ga-DOTATOC.
- k See Surgical Principles for Management of Neuroendocrine Tumors (NE-D).
- ⁿ See Principles of Hereditary Cancer Risk Assessment and Genetic Counseling (NE-E).
- ^t There is a gap issue and therapeutic challenge in managing patients who fall into this category due to a lack of data. However, the panel suggests use of these options in select cases or as needed.
- ^u Chemoradiation is thought to have most efficacy for tumors with atypical histology or tumors with higher mitotic and proliferative indices (eg, Ki-67).
- ^v Cytotoxic chemotherapy options are: cisplatin + etoposide or carboplatin + etoposide.

Note: All recommendations are category 2A unless otherwise indicated.

^b <u>See Principles of Imaging (NE-B).</u>

National

Cancer

Network[®]

NCCN

NCCN Guidelines Version 2.2022 Comprehensive Neuroendocrine Tumors of the Gastrointestinal Tract (Well-Differentiated Grade 1/2), Lung, and Thymus

NCCN Guidelines Index **Table of Contents** Discussion

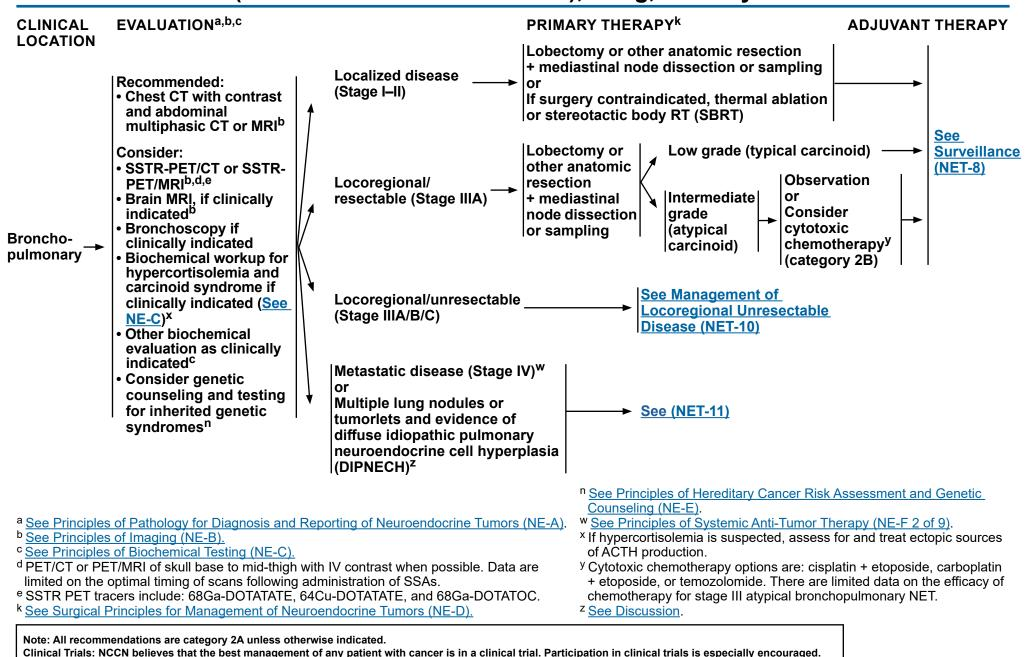

Version 2.2022, 12/21/22 © 2022 National Comprehensive Cancer Network® (NCCN®), All rights reserved. NCCN Guidelines® and this illustration may not be reproduced in any form without the express written permission of NCCN

NCCN Guidelines Version 2.2022 Comprehensive Neuroendocrine Tumors of the Gastrointestinal Tract (Well-Differentiated Grade 1/2), Lung, and Thymus

NCCN Guidelines Index **Table of Contents** Discussion

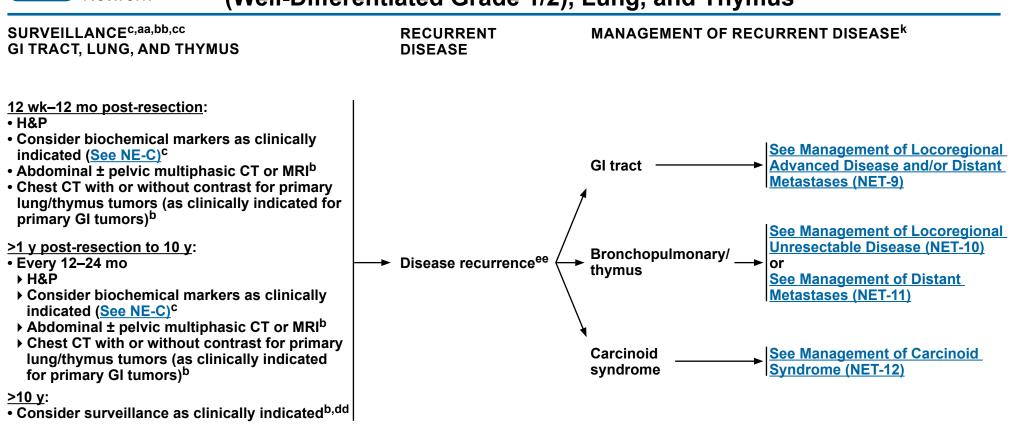

^b See Principles of Imaging (NE-B).

National

Cancer

Network[®]

NCCN

^c See Principles of Biochemical Testing (NE-C).

k See Surgical Principles for Management of Neuroendocrine Tumors (NE-D).

^{aa} Earlier, if symptoms. If initial scans are negative, the frequency of follow-up scans may decrease. For high-grade tumors, more frequent surveillance may be appropriate.

^{bb} SSTR-based imaging and FDG-PET/CT scan are not recommended for routine surveillance.

^{cc} See NCCN Guidelines for Survivorship.

dd Singh S, et al. JAMA Oncol 2018;4:1597-1604.

ee In select cases, resection may be considered.

Note: All recommendations are category 2A unless otherwise indicated.

NCCN Guidelines Version 2.2022 Comprehensive **Neuroendocrine Tumors of the Gastrointestinal Tract** (Well-Differentiated Grade 1/2), Lung, and Thymus

MANAGEMENT OF LOCOREGIONAL ADVANCED DISEASE AND/OR DISTANT METASTASES GASTROINTESTINAL TRACT

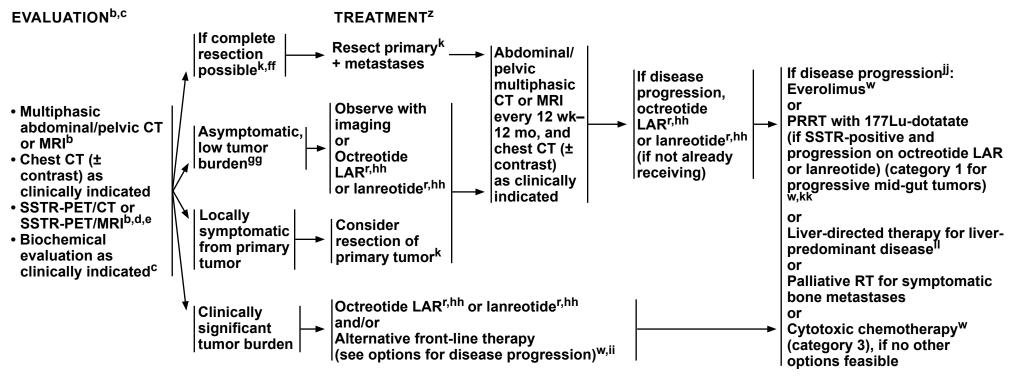

^b See Principles of Imaging (NE-B).

National

Cancer

Network[®]

NCCN

^c See Principles of Biochemical Testing (NE-C).

- ^d PET/CT or PET/MRI of skull base to mid-thigh with IV contrast when possible. Data are limited on the optimal timing of scans following administration of SSAs.
- ^e SSTR PET tracers include: 68Ga-DOTATATE, 64Cu-DOTATATE, and 68Ga-DOTATOC.
- ^k See Surgical Principles for Management of Neuroendocrine Tumors (NE-D).
- ^r For symptom and/or tumor control, octreotide LAR 20–30 mg IM or lanreotide 120 mg SC every 4 weeks. For added symptom control, octreotide 100-250 mcg SC TID can be considered.
- ^w See Principles of Systemic Anti-Tumor Therapy (NE-F).

- ^{ff} Noncurative debulking surgery might be considered in select cases.
- ⁹⁹ Resection should be considered to reduce future obstruction, mesenteric ischemia, bleeding, or perforation.
- h^h Treatment with octreotide LAR or lanreotide will likely only benefit those patients who are SSTRpositive.
- ⁱⁱ In select cases, it may be appropriate to proceed to front-line systemic therapy or liver-directed therapy prior to or concurrently with octreotide LAR or lanreotide.
- ^{jj} If clinically significant disease progression, treatment with octreotide LAR or lanreotide should be discontinued for non-functional tumors and continued in patients with functional tumors; these regimens may be used in combination with any of the subsequent options. For details on the administration of octreotide LAR or lanreotide with 177Lu-dotatate, see NE-G.
- kk See Principles of Peptide Receptor Radionuclide Therapy (PRRT) with 177Lu-dotatate (NE-G). See Principles of Liver-Directed Therapy for Neuroendocrine Tumor Metastases (NE-H).

Note: All recommendations are category 2A unless otherwise indicated.

NCCN Guidelines Version 2.2022 Comprehensive **Neuroendocrine Tumors of the Gastrointestinal Tract** (Well-Differentiated Grade 1/2), Lung, and Thymus

NCCN Guidelines Index **Table of Contents** Discussion

MANAGEMENT OF LOCOREGIONAL UNRESECTABLE DISEASE BRONCHOPULMONARY OR THYMUS

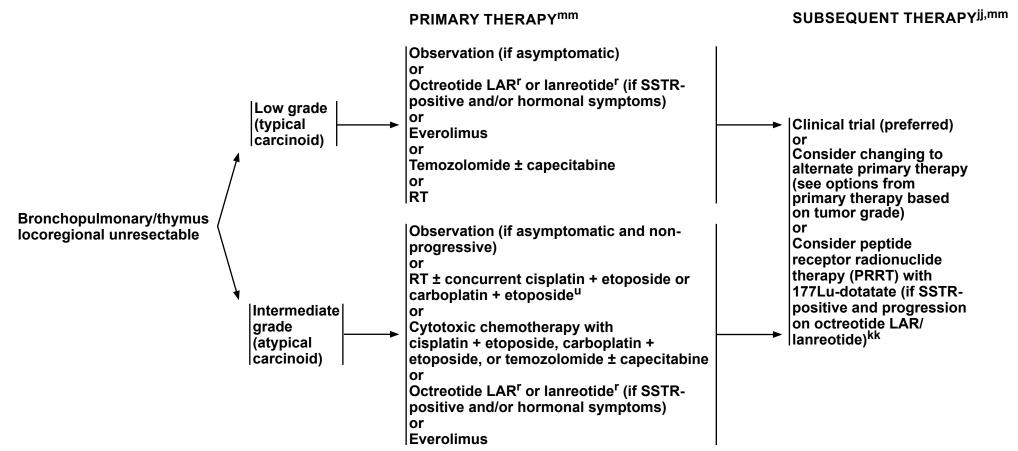

^r For symptom and/or tumor control, octreotide LAR 20–30 mg IM or lanreotide 120 mg SC every 4 weeks. For added symptom control, octreotide 100–250 mcg SC TID can be considered.

^u Chemoradiation is thought to have most efficacy for tumors with atypical histology or tumors with higher mitotic and proliferative indices (eg, Ki-67).

^{jj} If clinically significant disease progression, treatment with octreotide LAR or lanreotide should be discontinued for non-functional tumors and continued in patients with functional tumors; these regimens may be used in combination with any of the subsequent options. For details on the administration of octreotide LAR or lanreotide with 177Lu-dotatate. see NE-G.

kk See Principles of Peptide Receptor Radionuclide Therapy (PRRT) with 177Lu-dotatate (NE-G).

^{mm} For symptom control, consider addition of focal therapy (ie, endobronchial therapy debulking, ablation).

Note: All recommendations are category 2A unless otherwise indicated.

National

Cancer

Network[®]

NCCN



NCCN Guidelines Version 2.2022 Neuroendocrine Tumors of the Gastrointestinal Tract (Well-Differentiated Grade 1/2), Lung, and Thymus

MANAGEMENT OF DISTANT METASTASES^W (BRONCHOPULMONARY OR THYMUS) OR MULTIPLE LUNG NODULES OR TUMORLETS AND

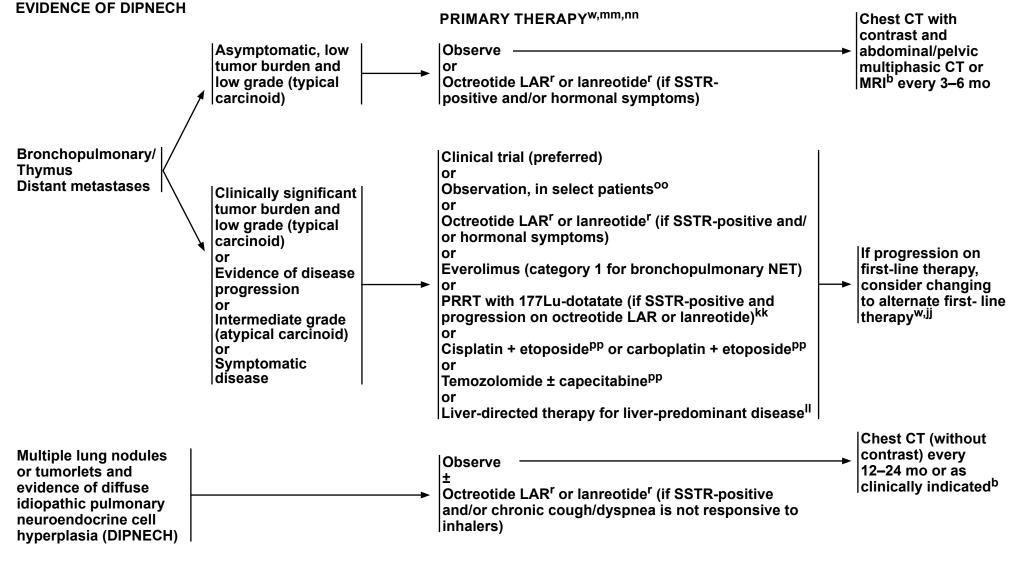

<u>Footnotes</u>

Note: All recommendations are category 2A unless otherwise indicated.

National Comprehensive Cancer Network[®]

NCCN Guidelines Version 2.2022 Neuroendocrine Tumors of the Gastrointestinal Tract (Well-Differentiated Grade 1/2), Lung, and Thymus

NCCN Guidelines Index Table of Contents Discussion

FOOTNOTES

^b See Principles of Imaging (NE-B).

^r For symptom and/or tumor control, octreotide LAR 20–30 mg IM or lanreotide 120 mg SC every 4 weeks. For added symptom control, octreotide 100–250 mcg SC TID can be considered.

^w See Principles of Systemic Anti-Tumor Therapy (NE-F 2 of 9).

^{jj} If clinically significant disease progression, treatment with octreotide LAR or lanreotide should be discontinued for non-functional tumors and continued in patients with functional tumors; these regimens may be used in combination with any of the subsequent options. For details on the administration of octreotide LAR or lanreotide with 177Lu-dotatate, <u>see NE-G</u>.

kk See Principles of Peptide Receptor Radionuclide Therapy (PRRT) with 177Lu-dotatate (NE-G).

See Principles of Liver-Directed Therapy for Neuroendocrine Tumor Metastases (NE-H).

^{mm} For symptom control, consider addition of focal therapy (ie, endobronchial therapy debulking, ablation).

ⁿⁿ Neuroendocrine tumors are highly heterogeneous and all elements need to be considered (eg, burden of disease, symptoms, histopathology, rate of growth) when determining the best course of treatment.

^{oo} Observation can be considered if asymptomatic or for tumors on the lower end of the spectrum.

^{pp} Cisplatin + etoposide, carboplatin + etoposide, or temozolomide ± capecitabine can be considered for intermediate-grade/atypical tumors with Ki-67 proliferative index and mitotic index in the higher end of the defined spectrum.

Note: All recommendations are category 2A unless otherwise indicated. Clinical Trials: NCCN believes that the best management of any patient with cancer is in a clinical trial. Participation in clinical trials is especially encouraged.

NCCN Guidelines Version 2.2022 Comprehensive Neuroendocrine Tumors of the Gastrointestinal Tract (Well-Differentiated Grade 1/2), Lung, and Thymus

NCCN Guidelines Index **Table of Contents** Discussion

CARCINOID SYNDROME^{qq}

National

Cancer

Network[®]

NCCN

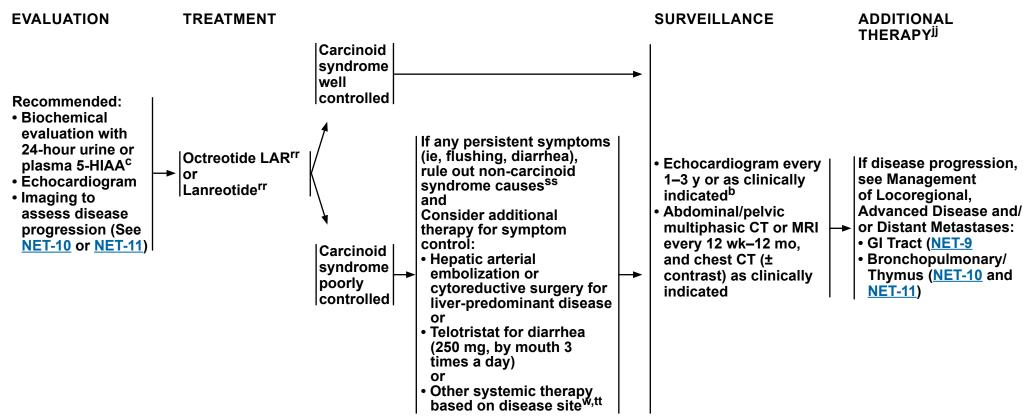

^b See Principles of Imaging (NE-B).

- ^c See Principles of Biochemical Testing (NE-C).
- ^w See Principles of Systemic Anti-Tumor Therapy (NE-F).
- ^{jj} If clinically significant disease progression, treatment with octreotide LAR or lanreotide should be discontinued for non-functional tumors and continued in patients with functional tumors; these regimens may be used in combination with any of the subsequent options. For details on the administration of octreotide LAR or lanreotide with 177Lu-dotatate, see NE-G. qq See Principles of Hormone Control (NE-I).

rr For symptom control, octreotide 100-250 mcg SC TID or octreotide LAR 20-30 mg IM or lanreotide 120 mg SC every 4 weeks. Dose and frequency may be further increased for symptom control as needed. Therapeutic levels of octreotide would not be expected to be reached for 10-14 days after LAR injection. Short-acting octreotide can be added to octreotide LAR or lanreotide for rapid relief of symptoms or for breakthrough symptoms.

ss Evaluate for pancreatic exocrine deficiency and bile acid diarrhea.

^{tt} Effectiveness of everolimus in the treatment of patients with carcinoid syndrome has not been established.

Note: All recommendations are category 2A unless otherwise indicated.

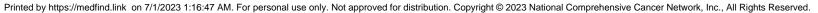

NCCN Guidelines Version 2.2022 Comprehensive **Neuroendocrine Tumors of the Pancreas Network**[®] (Well-Differentiated Grade 1/2)

NCCN Guidelines Index **Table of Contents** Discussion

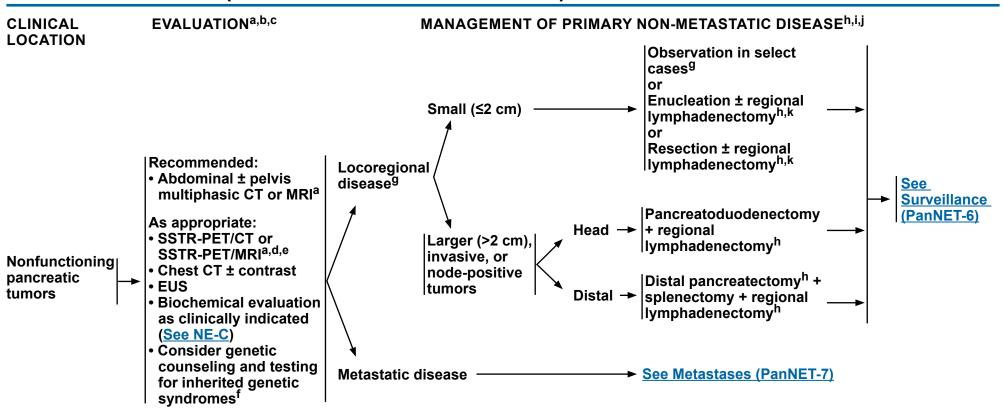

^a See Principles of Imaging (NE-B).

National

Cancer

NCCN

^b See Principles of Pathology for Diagnosis and Reporting of Neuroendocrine Tumors (NE-A).

^c See Principles of Biochemical Testing (NE-C).

^d SSTR PET tracers include: 68Ga-DOTATATE, 64Cu-DOTATATE, and 68Ga-DOTATOC.

^e PET/CT or PET/MRI of skull base to mid-thigh with IV contrast when possible. Data are limited on the optimal timing of scans following administration of SSAs.

^f See Principles of Hereditary Cancer Risk Assessment and Genetic Counseling (NE-E).

⁹ Observation can be considered for small (<2 cm), low-grade, incidentally discovered, non-functional tumors. Decision based on estimated surgical risk, site of tumor, and patient comorbidities. (Sadot E, et al. Ann Surg Oncol 2016;23:1361-70.) Follow surveillance recommendations on PanNET-6.

^h See Surgical Principles for Management of Neuroendocrine Tumors (NE-D).

ⁱ Preoperative trivalent vaccine (ie, pneumococcus, haemophilus influenzae b, meningococcal group C), if considering surgery with possible splenectomy.

^j As appropriate, central pancreatectomy or spleen-preserving surgery should be considered.

^k Neuroendocrine tumors of the pancreas that are 1–2 cm have a small, but real risk of lymph node metastases. Therefore, lymph node resection should be considered.

Note: All recommendations are category 2A unless otherwise indicated.

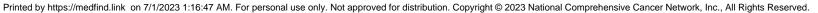

NCCN Guidelines Version 2.2022 Comprehensive **Neuroendocrine Tumors of the Pancreas** (Well-Differentiated Grade 1/2)

NCCN Guidelines Index **Table of Contents** Discussion

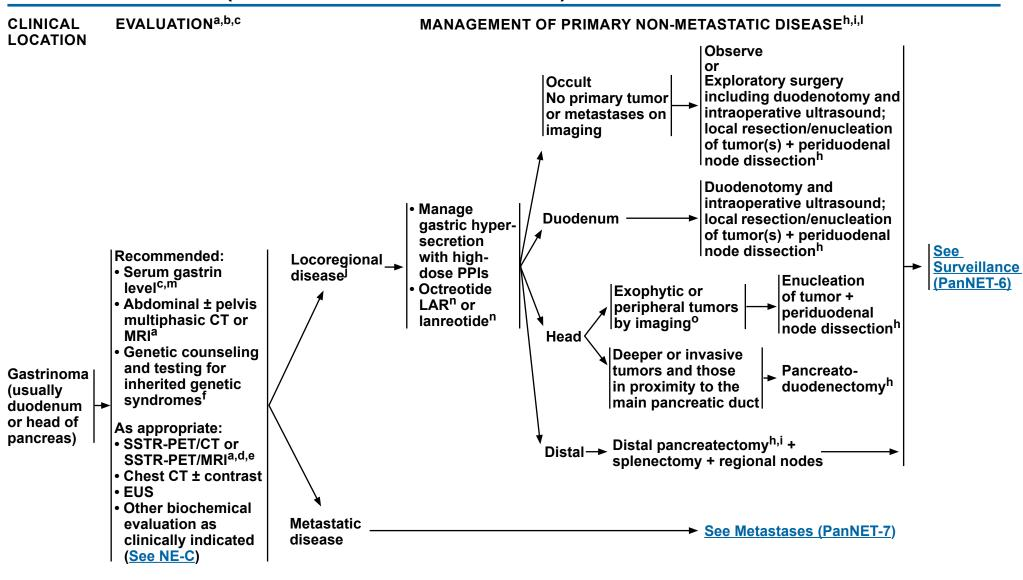

Footnotes

Note: All recommendations are category 2A unless otherwise indicated.

National

Cancer

Network[®]

NCCN

National Comprehensive Cancer Network®

NCCN Guidelines Version 2.2022 Neuroendocrine Tumors of the Pancreas (Well-Differentiated Grade 1/2)

NCCN Guidelines Index Table of Contents Discussion

FOOTNOTES

^a See Principles of Imaging (NE-B).

^b See Principles of Pathology for Diagnosis and Reporting of Neuroendocrine Tumors (NE-A).

^c See Principles of Biochemical Testing (NE-C).

^d SSTR PET tracers include: 68Ga-DOTATATE, 64Cu-DOTATATE, and 68Ga-DOTATOC.

^e PET/CT or PET/MRI of skull base to mid-thigh with IV contrast when possible. Data are limited on the optimal timing of scans following administration of SSAs. ^f See Principles of Hereditary Cancer Risk Assessment and Genetic Counseling (NE-E).

^h See Surgical Principles for Management of Neuroendocrine Tumors (NE-D).

Preoperative trivalent vaccine (ie, pneumococcus, haemophilus influenzae b, meningococcal group C), if considering surgery with possible splenectomy.

See Principles of Hormone Control (NE-I).

^m Serum gastrin can be falsely elevated with PPI use. To confirm diagnosis, it should ideally be checked when fasting and off PPI for >1 week. However, PPI should be continued in patients with overt clinical symptoms of gastrinoma and/or risks of complications.

ⁿ For symptom and/or tumor control, octreotide LAR 20–30 mg IM or lanreotide 120 mg SC every 4 weeks. For added symptom control, octreotide 100–250 mcg SC TID can be considered.

^o Not adjacent to the main pancreatic duct.

Note: All recommendations are category 2A unless otherwise indicated. Clinical Trials: NCCN believes that the best management of any patient with cancer is in a clinical trial. Participation in clinical trials is especially encouraged.

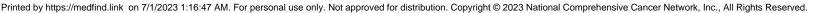

NCCN Guidelines Version 2.2022 Comprehensive Neuroendocrine Tumors of the Pancreas (Well-Differentiated Grade 1/2)

NCCN Guidelines Index **Table of Contents** Discussion

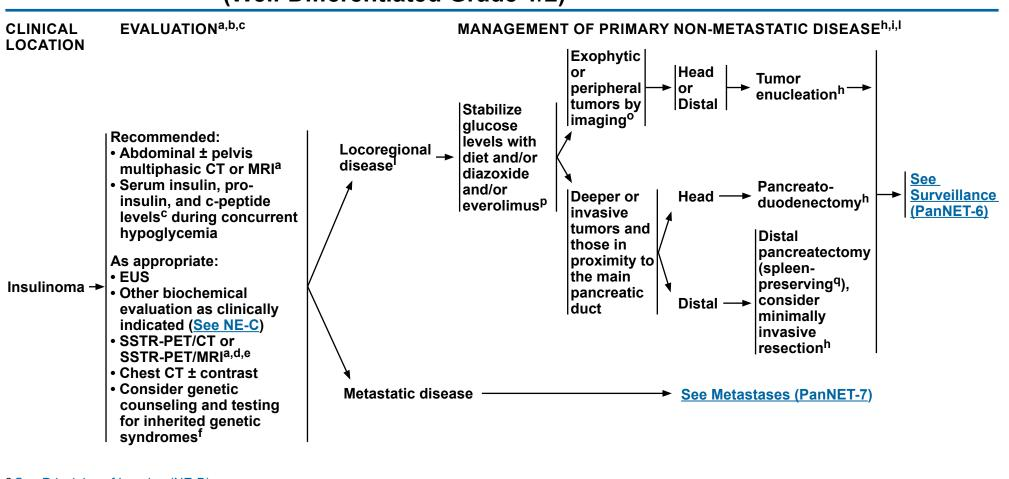

^a See Principles of Imaging (NE-B).

National

Cancer

Network[®]

NCCN

^b See Principles of Pathology for Diagnosis and Reporting of Neuroendocrine Tumors (NE-A).

- ^c See Principles of Biochemical Testing (NE-C).
- ^d SSTR PET tracers include: 68Ga-DOTATATE, 64Cu-DOTATATE, and 68Ga-DOTATOC.
- e PET/CT or PET/MRI of skull base to mid-thigh with IV contrast when possible. Data are limited on the optimal timing of scans following administration of SSAs.
- ^f See Principles of Hereditary Cancer Risk Assessment and Genetic Counseling (NE-E). ^h See Surgical Principles for Management of Neuroendocrine Tumors (NE-D).

¹ Preoperative trivalent vaccine (ie, pneumococcus, haemophilus influenzae b, meningococcal group C), if considering surgery with possible splenectomy. See Principles of Hormone Control (NE-I).

- ^o Not adjacent to the main pancreatic duct.
- ^p Octreotide LAR or lanreotide can be considered but only if tumor expresses SSTRs. In the absence of SSTRs, octreotide LAR or lanreotide can profoundly worsen hypoglycemia. (See Discussion for details).
- ^q Splenectomy should be performed for larger tumors involving splenic vessels.

Note: All recommendations are category 2A unless otherwise indicated.

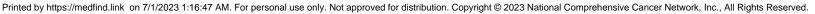

NCCN Guidelines Version 2.2022 National Comprehensive **Neuroendocrine Tumors of the Pancreas Network**[®] (Well-Differentiated Grade 1/2)

NCCN Guidelines Index **Table of Contents** Discussion

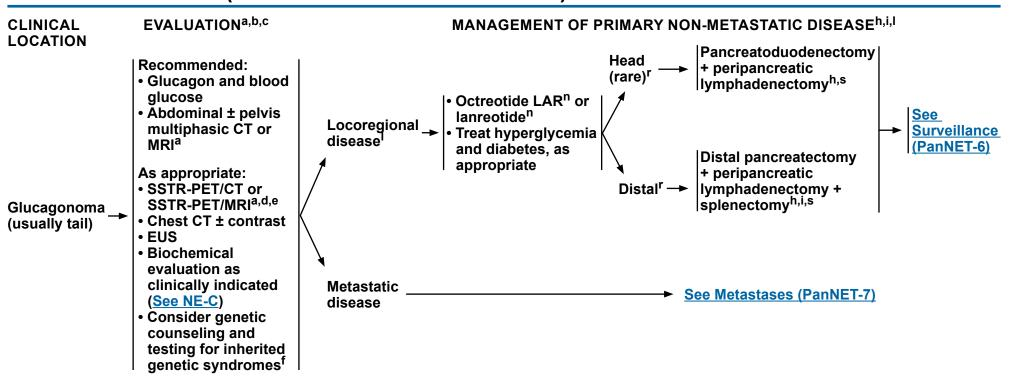

^a See Principles of Imaging (NE-B).

Cancer

NCCN

^b See Principles of Pathology for Diagnosis and Reporting of Neuroendocrine Tumors (NE-A).

^c See Principles of Biochemical Testing (NE-C).

^d SSTR PET tracers include: 68Ga-DOTATATE, 64Cu-DOTATATE, and 68Ga-DOTATOC.

^e PET/CT or PET/MRI of skull base to mid-thigh with IV contrast when possible. Data are limited on the optimal timing of scans following administration of SSAs.

^f See Principles of Hereditary Cancer Risk Assessment and Genetic Counseling (NE-E).

^h See Surgical Principles for Management of Neuroendocrine Tumors (NE-D).

ⁱ Preoperative trivalent vaccine (ie, pneumococcus, haemophilus influenzae b, meningococcal group C), if considering surgery with possible splenectomy. See Principles of Hormone Control (NE-I).

ⁿ For symptom and/or tumor control, octreotide LAR 20–30 mg IM or lanreotide 120 mg SC every 4 weeks. For added symptom control, octreotide 100–250 mcg SC TID can be considered.

^r Small (<2 cm), peripheral glucagonomas are rare; enucleation/local excision + peripancreatic lymph dissection may be considered.

^s Hypercoagulable state has been described. Perioperative anticoagulation can be considered.

Note: All recommendations are category 2A unless otherwise indicated.

NCCN Guidelines Version 2.2022 Comprehensive Neuroendocrine Tumors of the Pancreas (Well-Differentiated Grade 1/2)

NCCN Guidelines Index **Table of Contents** Discussion

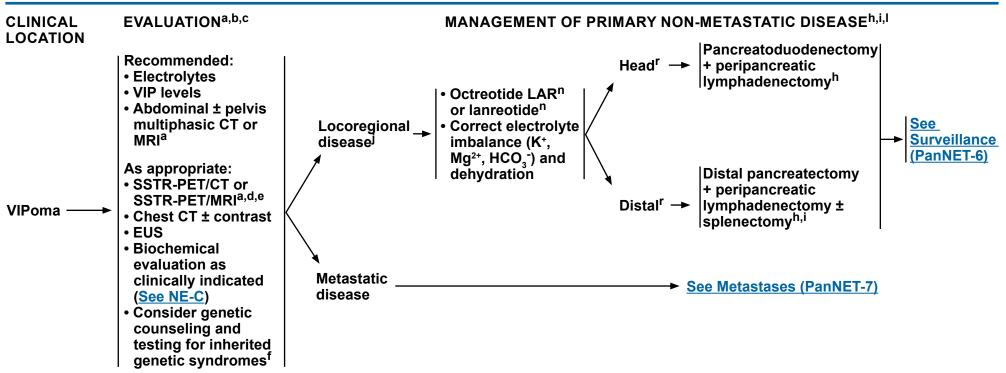

^a See Principles of Imaging (NE-B).

National

Cancer

Network[®]

NCCN

- ^b See Principles of Pathology for Diagnosis and Reporting of Neuroendocrine Tumors (NE-A).
- ^c See Principles of Biochemical Testing (NE-C).
- ^d SSTR PET tracers include: 68Ga-DOTATATE, 64Cu-DOTATATE, and 68Ga-DOTATOC.
- ^e PET/CT or PET/MRI of skull base to mid-thigh with IV contrast when possible. Data are limited on the optimal timing of scans following administration of SSAs.
- ^f See Principles of Hereditary Cancer Risk Assessment and Genetic Counseling (NE-E).
- ^h See Surgical Principles for Management of Neuroendocrine Tumors (NE-D).
- ⁱ Preoperative trivalent vaccine (ie, pneumococcus, haemophilus influenzae b, meningococcal group C), if considering surgery with possible splenectomy. See Principles of Hormone Control (NE-I).
- ⁿ For symptom and/or tumor control, octreotide LAR 20–30 mg IM or lanreotide 120 mg SC every 4 weeks. For added symptom control, octreotide 100–250 mcg SC TID can be considered.
- ^r Small (<2 cm), peripheral VIPomas are rare; enucleation/local excision + peripancreatic lymph dissection may be considered.

Note: All recommendations are category 2A unless otherwise indicated.

NCCN Guidelines Version 2.2022 National **NCCN** Guidelines Index Comprehensive Neuroendocrine Tumors of the Pancreas **Table of Contents** Cancer NCCN Discussion **Network**[®] (Well-Differentiated Grade 1/2) SURVEILLANCE^{t,u,v,w} RECURRENT DISEASE MANAGEMENT OF RECURRENT DISEASE^h 12 wk-12 mo post-resection: • H&P Consider biochemical markers as clinically indicated^c Abdominal multiphasic^a CT or MRI Chest CT (± contrast) as clinically indicated >1 y post-resection to a maximum of 10 y: <u>See Management of Locoregional Advanced Disease</u> and/or Distant Metastases (PanNET-7) • Every 6–12 mo Disease recurrence^y ► H&P Consider biochemical markers as clinically indicated^c Abdominal multiphasic^a CT or MRI Chest CT (± contrast) as clinically indicated

<u>>10 y</u>:

Consider surveillance as clinically indicated^x

^a See Principles of Imaging (NE-B).

- ^c See Principles of Biochemical Testing (NE-C).
- h See Surgical Principles for Management of Neuroendocrine Tumors (NE-D).
- ^t Earlier, if symptoms.
- ^u SSTR-based imaging and FDG-PET/CT scan are not recommended for routine surveillance.
- ^v Surveillance recommendations also apply to cases where observation has been chosen.
- ^w See NCCN Guidelines for Survivorship.
- ^x Singh S, et al. JAMA Oncol 2018;4:1597-1604.
- ^y In select cases, resection may be considered.

Note: All recommendations are category 2A unless otherwise indicated.

NCCN Guidelines Version 2.2022 Comprehensive **Neuroendocrine Tumors of the Pancreas** (Well-Differentiated Grade 1/2)

NCCN Guidelines Index **Table of Contents** Discussion

MANAGEMENT OF LOCOREGIONAL ADVANCED DISEASE AND/OR DISTANT METASTASES^h



NCCN

National

Cancer

Network[®]

TREATMENT

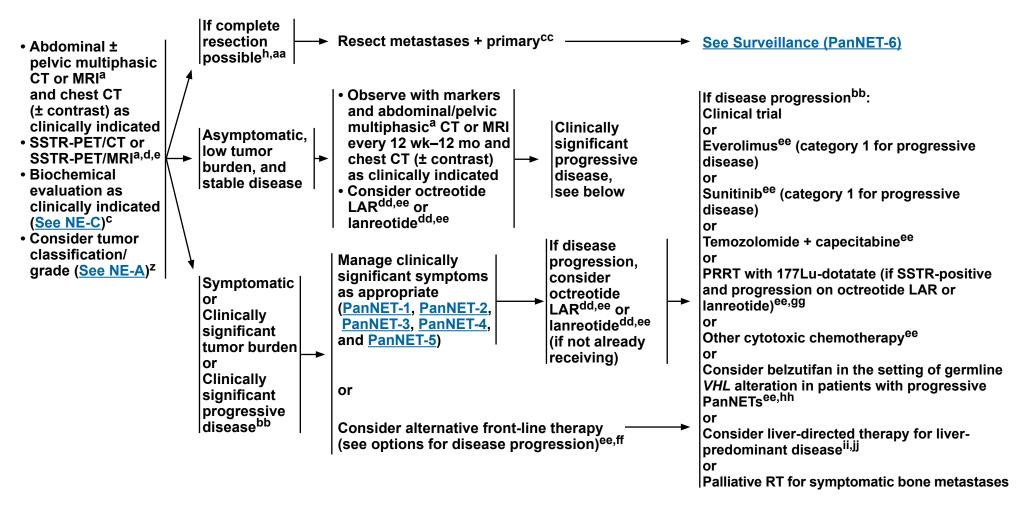

Footnotes

National Comprehensive Cancer Network®

NCCN Guidelines Version 2.2022 Neuroendocrine Tumors of the Pancreas (Well-Differentiated Grade 1/2)

NCCN Guidelines Index Table of Contents Discussion

FOOTNOTES

- ^a See Principles of Imaging (NE-B).
- ^c See Principles of Biochemical Testing (NE-C).
- ^d SSTR PET tracers include: 68Ga-DOTATATE, 64Cu-DOTATATE, and 68Ga-DOTATOC.
- ^e PET/CT or PET/MRI of skull base to mid-thigh with IV contrast when possible. Data are limited on the optimal timing of scans following administration of SSAs. ^h See Surgical Principles for Management of Neuroendocrine Tumors (NE-D).
- ^z There are limited data on management of well-differentiated G3 tumors. Treatment options will vary based on clinical judgment, but may include those options for poorly differentiated G3 tumors, or well-differentiated G1-2 tumors. <u>See Discussion</u>.
- aa Noncurative debulking surgery might be considered in select cases.
- ^{bb} If clinically significant disease progression, treatment with octreotide LAR or lanreotide should be discontinued for non-functional tumors and continued in patients with functional tumors; these regimens may be used in combination with any of the subsequent options. For details on the administration of octreotide LAR or lanreotide with 177Lu-dotatate, see NE-G.
- ^{cc} Staged or synchronous resection when possible. When performing staged pancreatoduodenectomy and liver resection, consider hepatectomy prior to pancreatic resection in order to reduce risk of perihepatic sepsis. De Jong MC, et al. Ann Surg 2010;252:142-148.
- ^{dd} For patients with insulinoma, octreotide LAR or lanreotide should be used only if SSTR-based imaging is positive. If used, they should be used with caution in patients with insulinoma as they may transiently worsen hypoglycemia (<u>See Discussion</u> for details).
- ee See Principles of Systemic Anti-Tumor Therapy (NE-F 3 of 9).
- ^{ff} In select cases, it may be appropriate to proceed to front-line systemic therapy or liver-directed therapy prior to or concurrently with octreotide LAR or lanreotide. ⁹⁹ See Principles of PRRT with 177Lu-dotatate (NE-G).
- ^{hh} The study excluded patients with prior systemic anticancer therapy, including anti-vascular endothelial growth factor therapy, patients needing immediate surgical intervention for tumor treatment, or patients with evidence of metastatic disease on screening imaging. Jonasch E, Donskov F, Iliopoulos O, et al. Belzutifan for renal cell carcinoma in von Hippel-Lindau disease. N Engl J Med 2021;385:2036-2046.
- ⁱⁱ After any prior biliary instrumentation, there are increased risks of infectious complications associated with liver-directed therapies.
- ^{JJ} See Principles of Liver-Directed Therapy for Neuroendocrine Tumor Metastases (NE-H).

Note: All recommendations are category 2A unless otherwise indicated.



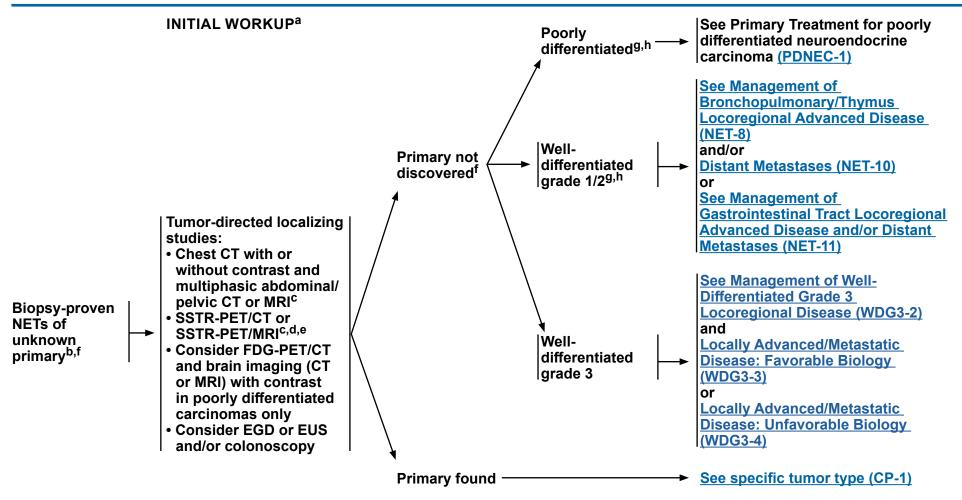

^a See Principles of Pathology for Diagnosis and Reporting of Neuroendocrine Tumors (NE-A).

^b Treat presumptively as gastroenteropancreatic (GEP) NETs if it is unknown primary.

^c <u>See Principles of Imaging (NE-B)</u>.

^d PET/CT or PET/MRI of skull base to mid-thigh with IV contrast when possible. Data are limited on the optimal timing of scans following administration of SSAs.

^e SSTR PET tracers include: 68Ga-DOTATATE, 64Cu-DOTATATE, and 68Ga-DOTATOC.

^f Consider small bowel primary tumor based on symptoms and associated radiologic findings.

⁹ Indicate well- or poorly differentiated. Klimstra DS, et al. Pancreas 2010;39:707-712.

h See Principles of Biochemical Testing (NE-C).

Note: All recommendations are category 2A unless otherwise indicated.

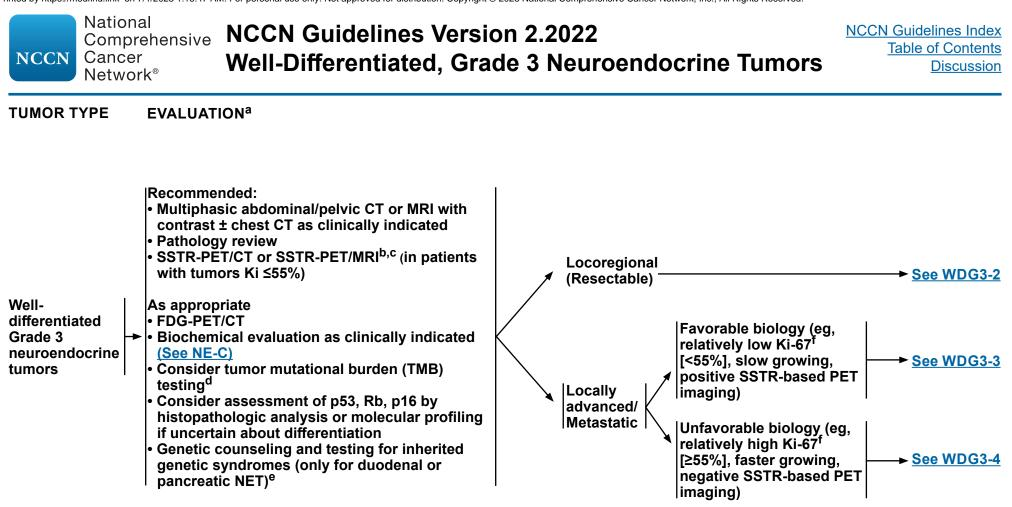

^a See Principles of Imaging (NE-B).

^b PET/CT or PET/MRI of skull base to mid-thigh with IV contrast when possible. Data are limited on the optimal timing of scans following administration of SSAs.

^c SSTR PET tracers include: 68Ga-DOTATATE, 64Cu-DOTATATE, and 68Ga-DOTATOC.

^d FDA-approved test recommended for determination of TMB.

e See Principles of Hereditary Cancer Risk Assessment and Genetic Counseling (NE-E).

^f There are limitations in terms of the data for what the appropriate cutoff should be, as well as variability/heterogeneity of Ki-67 in a given tumor and over time in serial biopsies. The clinical course can be heterogeneous and treatment considerations need to account for both pathologic and clinical features.

Note: All recommendations are category 2A unless otherwise indicated.

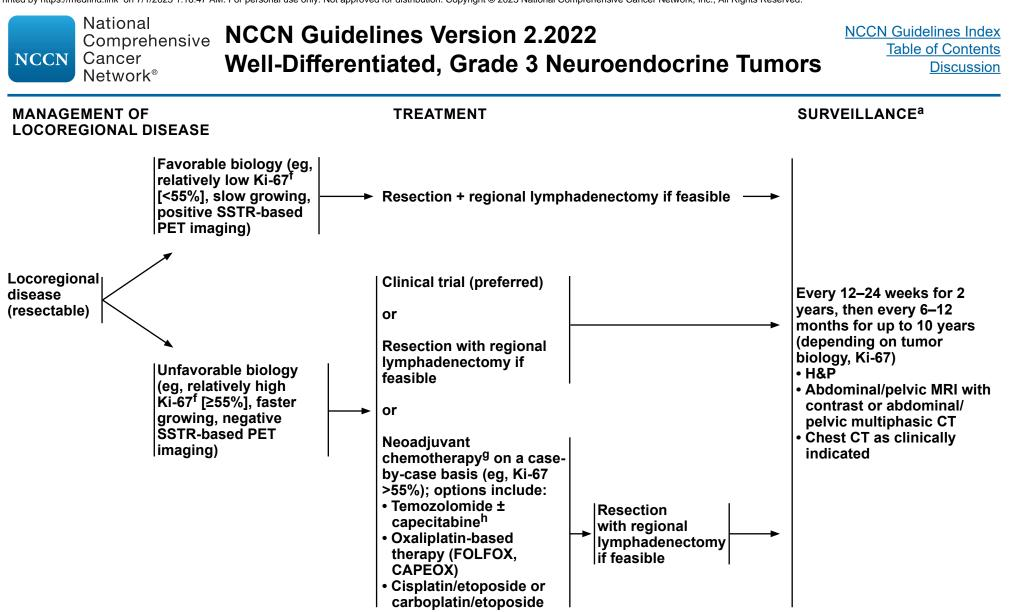

^a See Principles of Imaging (NE-B).

^f There are limitations in terms of the data for what the appropriate cutoff should be, as well as variability/heterogeneity of Ki-67 in a given tumor and over time in serial biopsies. The clinical course can be heterogeneous and treatment considerations need to account for both pathologic and clinical features.

⁹ See Principles of Systemic Anti-Tumor Therapy (NE-F 4 of 9).

^h Temozolomide ± capecitabine may have more activity in tumors arising in the pancreas compared to GI NETs.

Note: All recommendations are category 2A unless otherwise indicated.

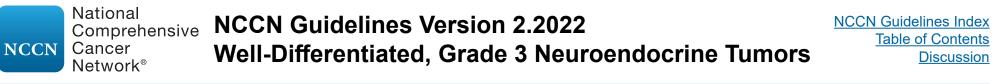

MANAGEMENT OF LOCALLY ADVANCED/METASTATIC DISEASE: FAVORABLE BIOLOGY

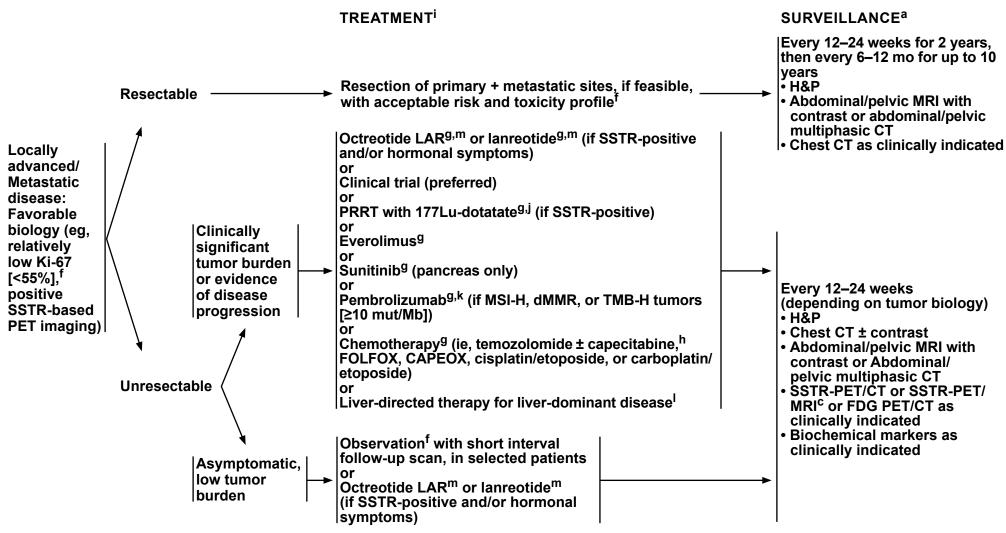

Footnotes

Note: All recommendations are category 2A unless otherwise indicated.

National Comprehensive Cancer Network[®]

ive NCCN Guidelines Version 2.2022 Well-Differentiated, Grade 3 Neuroendocrine Tumors

NCCN Guidelines Index Table of Contents Discussion

FOOTNOTES

^a See Principles of Imaging (NE-B).

^c SSTR PET tracers include: 68Ga-DOTATATE, 64Cu-DOTATATE, and 68Ga-DOTATOC.

^f There are limitations in terms of the data for what the appropriate cutoff should be, as well as variability/heterogeneity of Ki-67 in a given tumor and over time in serial biopsies. The clinical course can be heterogeneous and treatment considerations need to account for both pathologic and clinical features.

⁹ See Principles of Systemic Anti-Tumor Therapy (NE-F 4 of 9).

^h Temozolomide ± capecitabine may have more activity in tumors arising in the pancreas compared to GI NETs.

ⁱ Clinical trials are preferred due to a lack of data from prospective clinical trials to guide therapy.

Consider trial of SSA before PRRT. Preliminary data suggest reduced efficacy if high Ki-67 and/or FDG-PET avid. See Principles of PRRT with 177Lu-dotatate (NE-G).

^k Pembrolizumab can be considered for patients with mismatch repair-deficient (dMMR), microsatellite instability-high (MSI-H), or advanced tumor mutational burdenhigh (TMB-H) tumors (as determined by an FDA-approved test) that have progressed following prior treatment and have no satisfactory alternative treatment options. <u>See Principles of Liver-Directed Therapy for Neuroendocrine Tumor Metastases (NE-H)</u>.

^m For symptom and/or tumor control, octreotide LAR 20–30 mg IM or lanreotide 120 mg SC every 4 weeks. For added symptom control, octreotide 100–250 mcg SC TID can be considered.

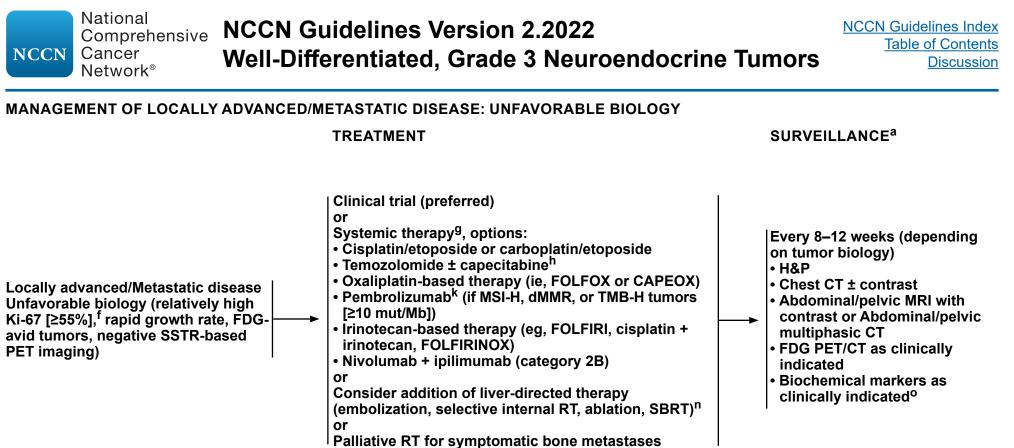

^a See Principles of Imaging (NE-B).

^f There are limitations in terms of the data for what the appropriate cutoff should be, as well as variability/heterogeneity of Ki-67 in a given tumor and over time in serial biopsies. The clinical course can be heterogeneous and treatment considerations need to account for both pathologic and clinical features.

⁹ See Principles of Systemic Anti-Tumor Therapy (NE-F 4 of 9).

^h Temozolomide ± capecitabine may have more activity in tumors arising in the pancreas compared to GI NETs.

^k Pembrolizumab can be considered for patients with mismatch repair-deficient (dMMR), microsatellite instability-high (MSI-H), or advanced tumor mutational burdenhigh (TMB-H) tumors (as determined by an FDA-approved test) that have progressed following prior treatment and have no satisfactory alternative treatment options.

ⁿ Consider liver-directed therapy in selected cases with residual liver-predominant disease after systemic therapy. See Principles of Liver-Directed Therapy for

Neuroendocrine Tumor Metastases (NE-H).

^o See Principle of Biochemical Testing (NE-C).

Note: All recommendations are category 2A unless otherwise indicated.

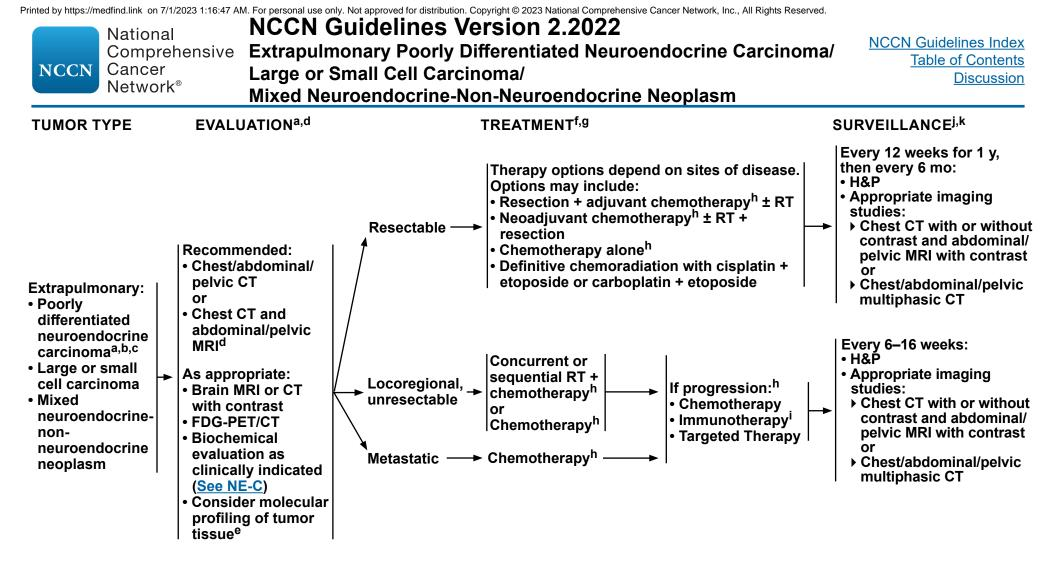

Footnotes

Note: All recommendations are category 2A unless otherwise indicated.

NCCN Ca	ational omprehensiv ancer etwork®
NCCN Ca	ancer

NCCN Guidelines Version 2.2022 /e Extrapulmonary Poorly Differentiated Neuroendocrine Carcinoma/ Large or Small Cell Carcinoma/ Mixed Neuroendocrine-Non-Neuroendocrine Neoplasm

NCCN Guidelines Index Table of Contents Discussion

FOOTNOTES

- ^a This page is for PDNEC and not high-grade NET. Not all high-grade (Ki-67 >20%) neuroendocrine neoplasms are poorly differentiated. See WDG3-1.
- ^b See Principles of Pathology for Diagnosis and Reporting of Neuroendocrine Tumors (NE-A).

- ^d Somatostatin scintigraphy with SPECT/CT is not part of the routine evaluation of poorly differentiated neuroendocrine carcinomas, but may be considered for morphologically well-differentiated tumors with higher proliferation index, as appropriate. <u>See Principles of Imaging (NE-B)</u>.
- ^e Tumor/somatic molecular profiling should be considered for patients with locoregional unresectable/metastatic disease who are candidates for anti-cancer therapy to identify actionable alterations. Consider specifically testing for potentially actionable somatic findings including, but not limited to: NTRK fusions, RET fusions, BRAF V600E mutations, MSI-H, MMR deficiency, and TMB-H. Testing on tumor tissue is preferred; however, cell-free DNA testing can be considered if tumor tissue testing is not feasible.
- ^f Combination of immune checkpoint inhibitors + chemotherapy is investigational for all patients with extrapulmonary poorly differentiated neuroendocrine carcinomas.
- ⁹ See Surgical Principles for Management of Neuroendocrine Tumors (NE-D).

^h See Principles of Systemic Anti-Tumor Therapy (NE-F 5 of 9).

Pembrolizumab can be considered for patients with dMMR, MSI-H, or advanced TMB-H (≥10 mut/Mb) tumors (as determined by an FDA-approved test) that have progressed following prior treatment and have no satisfactory alternative treatment options.

^jEarlier, if symptoms.

k See NCCN Guidelines for Survivorship.

^c Poorly differentiated neuroendocrine carcinomas are often associated with non-neuroendocrine components such as adeno or squamous cell carcinoma. Management of these tumors is controversial. Often, chemotherapy regimens for non-neuroendocrine components may be considered.

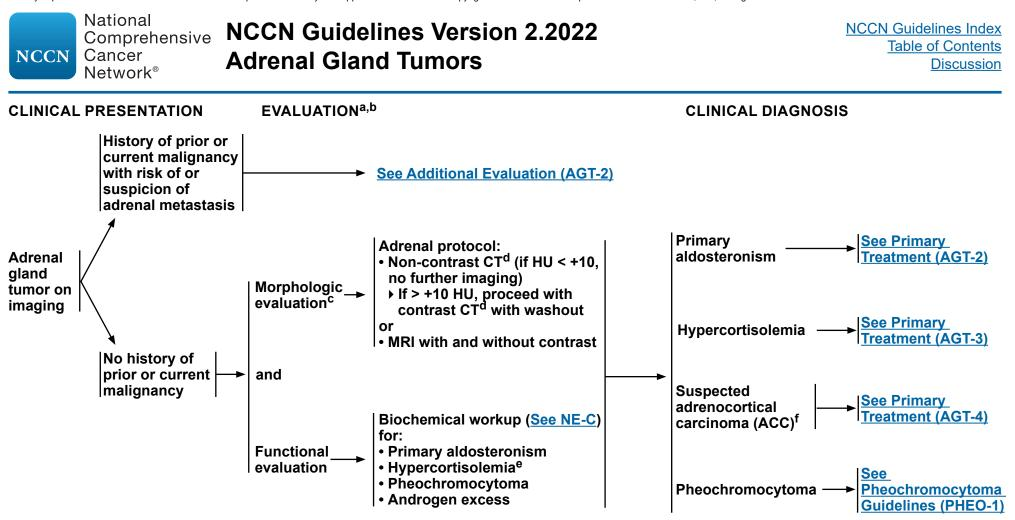

^a <u>See Principles of Pathology for Diagnosis and Reporting of</u> <u>Neuroendocrine Tumors (NE-A).</u>

^b <u>See Principles of Biochemical Testing (NE-C)</u>.

^c For benign-appearing lesions, refer to the following guidelines for the management of adrenal incidentalomas: Zeiger MA, et al. Endocrine practice: Official Journal of the American College of Endocrinology and the American Association of Clinical Endocrinologists 2009;15 Suppl 1:1-20; Fassnacht M, et al. Eur J Endocrinol 2016;175:G1-G34.

^e For benign-appearing lesions, refer to the Endocrine Society's Clinical Practice Guidelines for the Treatment of Cushing's Syndrome (Fleseriu M, et al. Lancet Diabetes Endocrinol 2021;9:847-875).

^f ACC can oftentimes secrete multiple hormones.

^d If unenhanced is < +10 HU, then the tumor is probably benign. If unenhanced is > +10 HU, then use enhanced and washout. If >60% absolute washout in 15 minutes, the tumor is likely to be benign; if <60%, the tumor is possibly malignant. (Caoili E, et al. Radiology 2002;222:629-633).

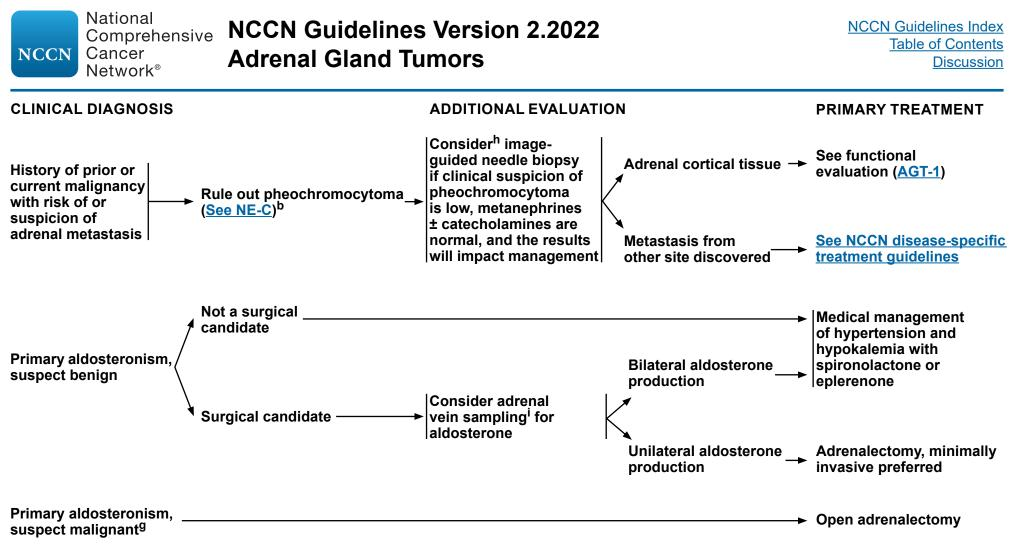

^b See Principles of Biochemical Testing (NE-C).

⁹ Suspect malignancies with irregular/inhomogeneous morphology, lipid-poor, do not wash-out, tumor >4 cm, or secretion of more than one hormone.

^h False negatives are possible; may consider proceeding directly to surgery in selected cases.

¹ Adrenal vein sampling can be considered for distinguishing single unilateral adenomas from bilateral hyperplasia. CT imaging is not always reliable. Some NCCN Member Institutions recommend sampling in all cases of primary aldosteronism. However, it may be reasonable to exclude adrenal vein sampling in patients <40 years. Cortisol measurement in the catheterization samples is used to confirm proper catheter placement.

Note: All recommendations are category 2A unless otherwise indicated.

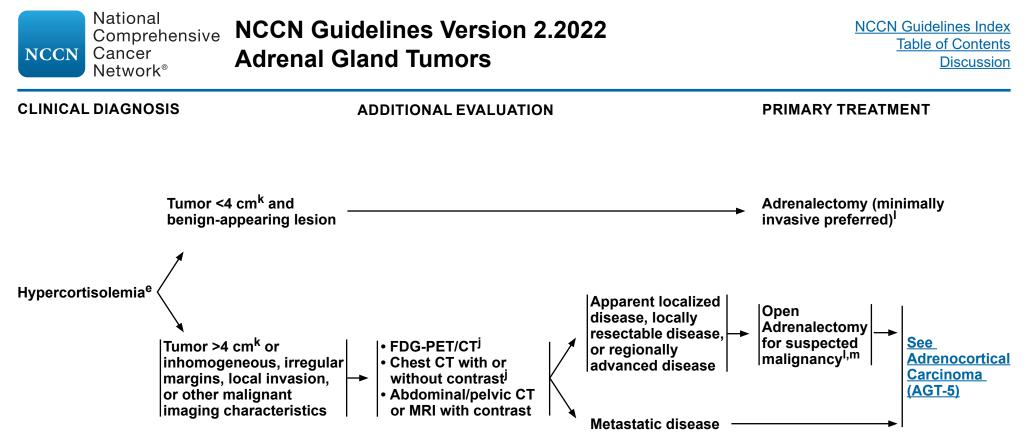

^e For benign-appearing lesions, refer to the Endocrine Society's Clinical Practice Guidelines for the Treatment of Cushing's Syndrome (Fleseriu M, et al. Lancet Diabetes Endocrinol 2021;9:847-875).

See Principles of Imaging (NE-B).

^k Some centers may use 6 cm as cutoff.

Perioperative management should include stress-dose steroids (eg, methylprednisolone or hydrocortisone).

^m May require removal of adjacent structures (ie, liver, kidney, pancreas, spleen, diaphragm) for complete resection.

Note: All recommendations are category 2A unless otherwise indicated.

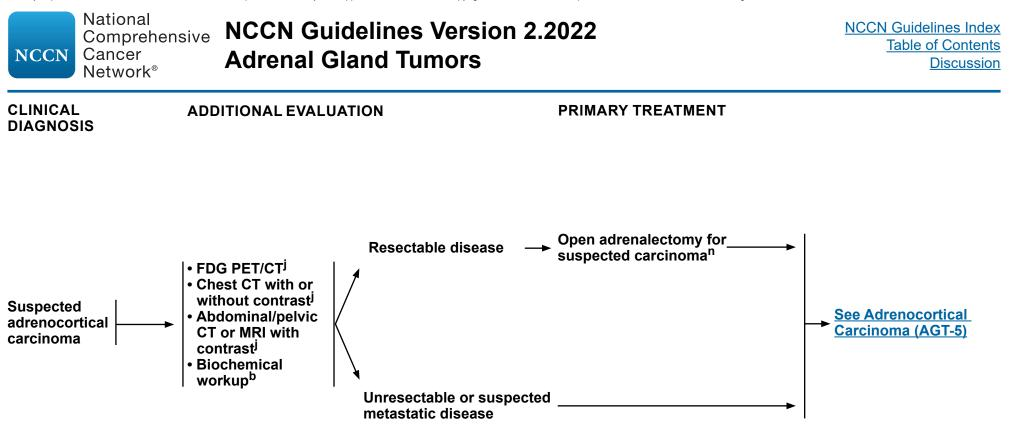

^b See Principles of Biochemical Testing (NE-C).

^j See Principles of Imaging (NE-B).

ⁿ If size is resectable by laparoscopy, may explore with a minimally invasive approach with planned conversion for evidence of local invasion. The decision for open versus minimally invasive surgery is based on tumor size and degree of concern regarding potential malignancy, and local surgical expertise.

Note: All recommendations are category 2A unless otherwise indicated.

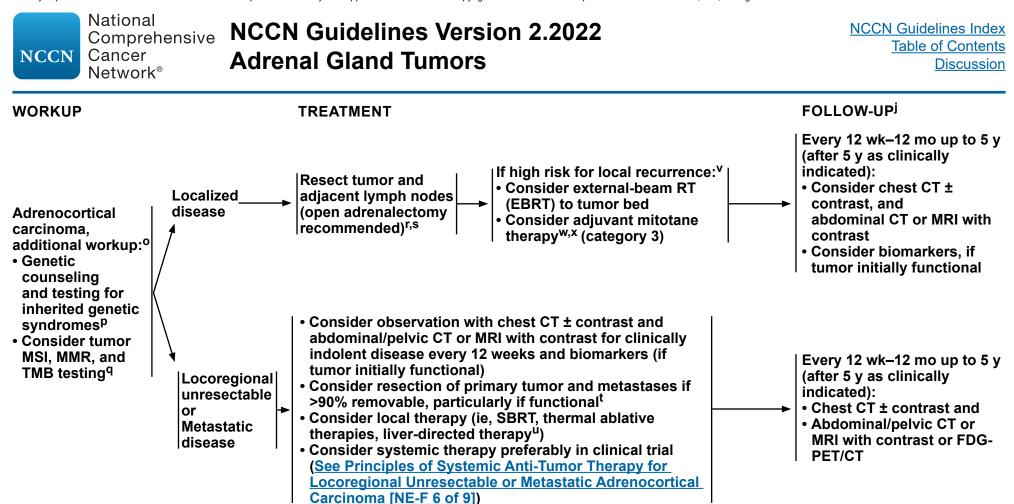

^j See Principles of Imaging (NE-B).

^o Staging workup, <u>see AGT-4</u>.

- P <u>See Principles of Hereditary Cancer Risk Assessment and Genetic</u> <u>Counseling (NE-E)</u>.
- ^q FDA-approved test recommended for determination of TMB.
- ^r May require removal of adjacent structures (ie, liver, kidney, pancreas, spleen, diaphragm) for complete resection.
- ^s It is important to achieve negative margins and avoid breaching the tumor capsule. There may be an increased risk for local recurrence and peritoneal spread when done with a minimally invasive approach.
- ^t If bulky disease, or <90% is removable, surgery can be reconsidered following response to systemic therapy.
- ^u See Principles of Liver-Directed Therapy for Neuroendocrine Tumor Metastases (NE-H).
- ^v High-risk local recurrence features include: positive margins, Ki-67 >10%, rupture of capsule, large size, and high grade.
- ^w Monitor mitotane blood levels. Some institutions recommend target levels of 14–20 mcg/ mL if tolerated. Steady-state levels may be reached several months after initiation of mitotane. Life-long hydrocortisone ± fludrocortisone replacement usually is required with mitotane.
- ^x Mitotane may have more benefit for control of hormone symptoms than control of tumor.

Note: All recommendations are category 2A unless otherwise indicated.

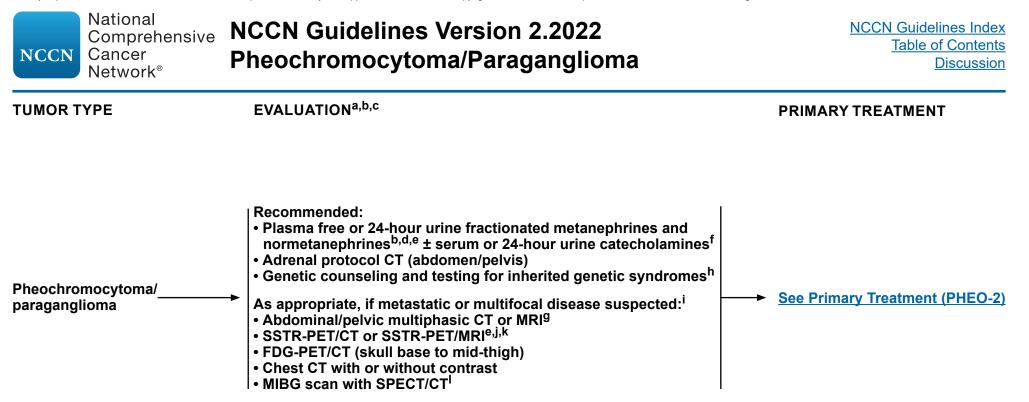

^a See Principles of Pathology for Diagnosis and Reporting of Neuroendocrine Tumors (NE-A).

- ^b See Principles of Biochemical Testing (NE-C).
- ^c Consider medical alert ID for hormonally secreting pheochromocytomas and paragangliomas in situ or metastatic disease.
- ^d Review concurrent medication(s) for those that may interfere with plasma metanephrines evaluation. Elevations that are 3 times above the upper limit of normal are diagnostic.
- ^e For cervical paraganglioma, consider measuring serum and/or 24-hour urine fractionated catecholamines (for dopamine).
- ^f Both catecholamines and metanephrines/normetanephrines can represent false-positive results (see NE-C).
- ⁹ See Principles of Imaging (NE-B).
- h See Principles of Hereditary Cancer Risk Assessment and Genetic Counseling (NE-E).
- Data on the role of functional imaging in pheochromocytoma/paraganglioma are evolving and the preferred method remains unclear.
- ^j PET/CT or PET/MRI of skull base to mid-thigh with IV contrast when possible.
- ^k SSTR PET tracers include: 68Ga-DOTATATE, 64Cu-DOTATATE, and 68Ga-DOTATOC.
- ¹MIBG scans are less sensitive than FDG-PET and 68Ga-DOTATATE for metastatic and multifocal paragangliomas/pheochromocytomas. SPECT/CT imaging of involved sites is recommended. Obtain MIBG scan if considering treatment with I131-MIBG.

Note: All recommendations are category 2A unless otherwise indicated.

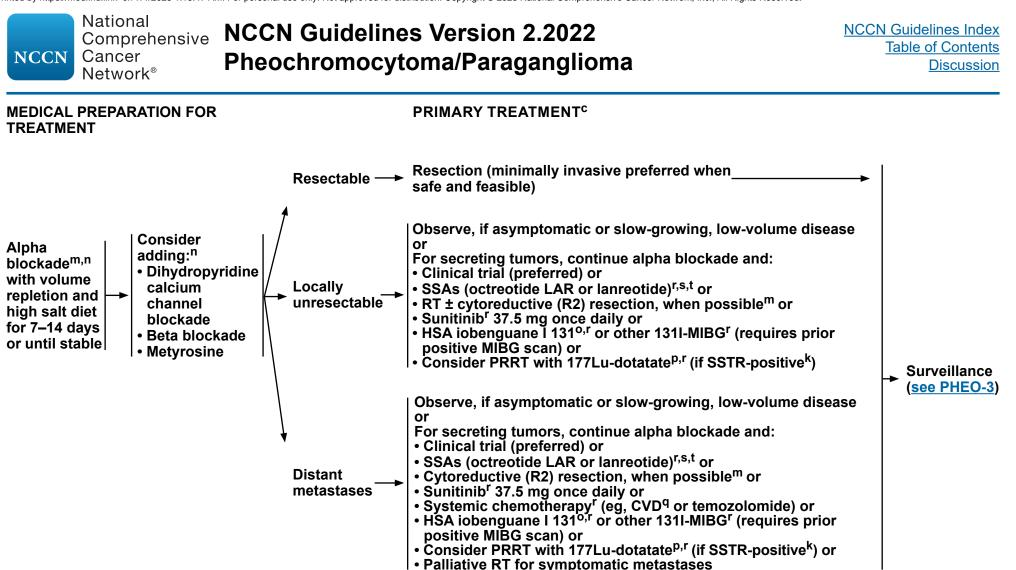

Footnotes

Note: All recommendations are category 2A unless otherwise indicated.

NCCN National Comprehensive Cancer Network[®]

/e NCCN Guidelines Version 2.2022 Pheochromocytoma/Paraganglioma

NCCN Guidelines Index Table of Contents Discussion

FOOTNOTES

- ^c Consider medical alert ID for hormonally secreting pheochromocytomas and paragangliomas in situ or metastatic disease.
- ^k SSTR PET tracers include: 68Ga-DOTÁTATE, 64Ču-DOTATATE, and 68Ga-DOTATOČ.
- ^m Alpha 1 selective receptor blockers include terazosin, doxazosin, and prazosin, and non-selective receptor blockers include phenoxybenzamine. Therapy for 7–14 days is recommended prior to surgical therapy. Nonselective alpha blockade phentolamine (IV) can be used intraoperatively.
- ⁿ Alpha blockade is first-line therapy for all hormonally secreting pheochromocytomas and paragangliomas. After alpha blockade, if additional blood pressure (bp) support is needed, the addition of dihydropyridine calcium channel blockers can be used. This is not recommended as monotherapy unless the patient cannot tolerate alpha blockade. Metyrosine can also be used in addition to alpha blockade to stabilize bp. Beta blockade can be added to alpha blockade for tachycardia. B1 selective blockers or nonselective beta blockers can be used. Combination beta/alpha blockers are not recommended.
- ^o HSA iobenguane I 131 is an FDA-approved option.
- ^p Data are limited on the use of PRRT with 177Lu-dotatate in this setting. See Principles of PRRT with 177Lu-dotatate (NE-G).
- ^q CVD = cyclophosphamide, vincristine, and dacarbazine.
- ^r See Principles of Systemic Anti-Tumor Therapy (NE-F 7 of 9).
- ^s For symptom and/or tumor control, octreotide LAR 20–30 mg IM or lanreotide 120 mg SC every 4 weeks. For added symptom control, octreotide 100–250 mcg SC TID can be considered.
- ^t SSAs may be used for indolent, low-volume, progressing disease for antiproliferative effect and/or antisecretory effect. Data about anti-proliferative effects are limited.

Ρ

	AM. For personal use only. Not approved for distribution. Copyright © 2023 National Comprehensive Cancer Network, Inc., All Rights Reserved.	
National Comprehensi NCCN Cancer	 NCCN Guidelines Version 2.2022 Pheochromocytoma/Paraganglioma NCCN Guidelines Index Table of Contents Discussion 	
Network [®]		
SURVEILLANCE ^u		
Resectable disease (post-resection)	 12 wk-12 mo post-resection:^V H&P, blood pressure, and markers^b Consider chest CT (± contrast) and abdominal/pelvic CT or MRI with contrast >1 y post-resection up to 10 y: H&P, blood pressure, and markers^b Years 1-3: every 6-12 mo^u Years 4+ up to 10 y: annually^u Consider chest CT (± contrast) and abdominal/pelvic CT or MRI with contrast >10 y: Consider surveillance as clinically indicated 	
Locally unresectable disea or Distant metastases	 ctable disease Chest CT (± contrast) and abdominal/pelvic MRI without contrast (if risk for hypertensive episode) or MIRC with SPECT/CT (if provious MIRC positive or concern for diagona programming) prior to 	

^b See Principles of Biochemical Testing (NE-C).
 ^j PET/CT or PET/MRI of skull base to mid-thigh with IV contrast when possible.
 ^k SSTR PET tracers include: 68Ga-DOTATATE, 64Cu-DOTATATE, and 68Ga-DOTATOC.

^u See NCCN Guidelines for Survivorship.

^v Earlier, if symptoms; less frequently if stable disease and no new symptoms.

Note: All recommendations are category 2A unless otherwise indicated.

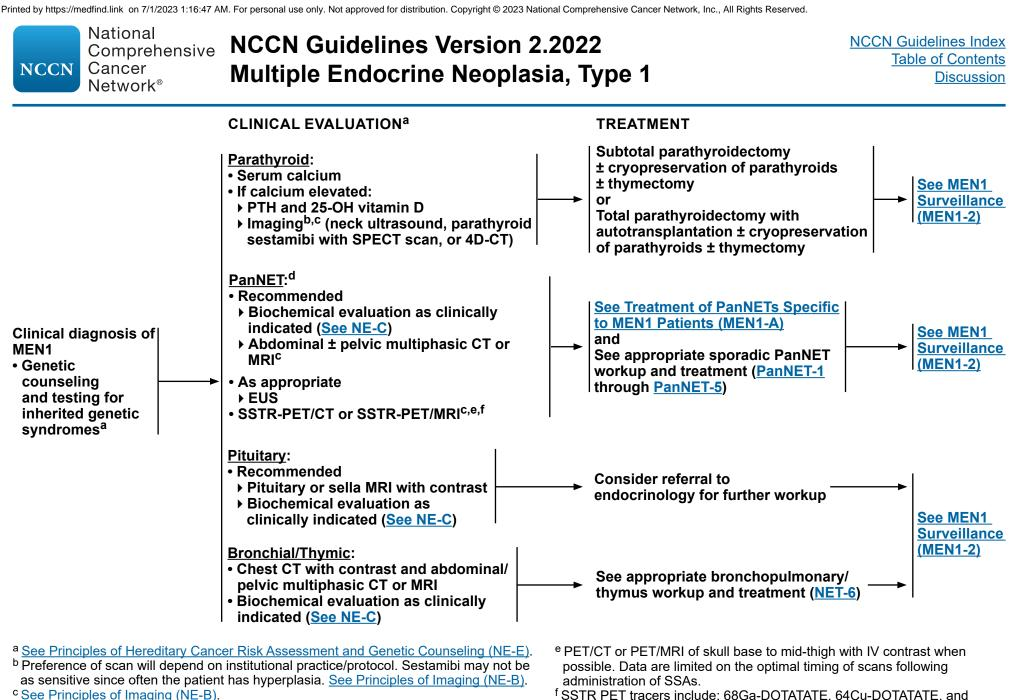

^d van Treijen MJC, et al. J Endocr Soc 2018;2:1067-1088.

^f SSTR PET tracers include: 68Ga-DOTATATE. 64Cu-DOTATATE. and 68Ga-DOTATOC.

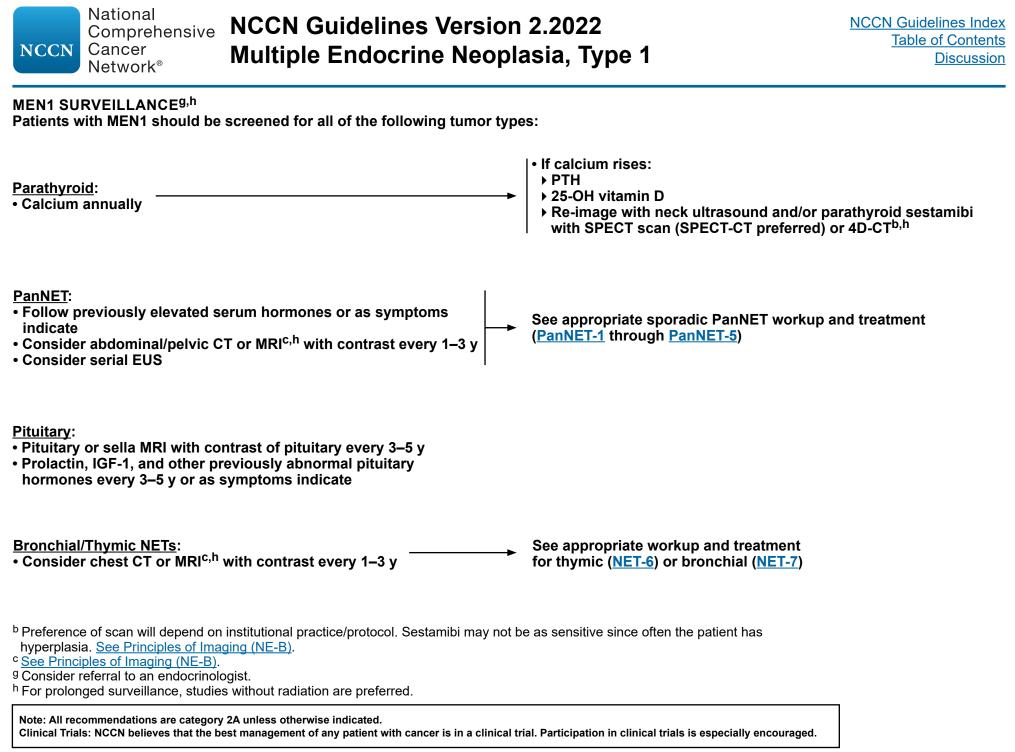

NCCN National Comprehensive Cancer Network[®] NCCN Guide Multiple Enc

NCCN Guidelines Version 2.2022 Multiple Endocrine Neoplasia, Type 1

TREATMENT OF PanNETs SPECIFIC TO MEN1 PATIENTS¹⁻⁴

- In general, surgical management of patients with MEN1 is similar to those with sporadic tumors. Refer to the relevant site-specific recommendations for PanNETs earlier in these guidelines. (See <u>PanNET-1</u> through <u>PanNET-5</u>)
- However, one notable exception is the multi-focality of pancreaticoduodenal NETs in patients with MEN1. The role of surgery remains controversial in patients with multifocal tumors.
- Decision to resect a pancreatic or duodenal NET in the setting of multifocal disease is complex. If surgery is performed to resect hormonally functional tumor(s), attempts should be made to preoperatively localize the site of the functional tumor. Surgical resection can be considered in the following scenarios:
- > Symptomatic functional tumors refractory to medical management
- Tumor larger than 2 cm in size
- > Tumor with relatively rapid rate of growth over 6–12 months
- Endoscopy with EUS is recommended prior to pancreatic surgery in order to preoperatively assess and localize tumors.
- MEN1-associated metastatic PanNETs are often slower growing than metastatic sporadic tumors. Observation can be considered for nonfunctioning indolent tumors.

- ¹ Yates CJ, Newey PJ, Thakker RV. Challenges and controversies in management of pancreatic neuroendocrine tumours in patients with MEN1. Lancet Diabetes Endocrinol 2015;3:895-905.
- ² Frost M, Lines KE, Thakker RV. Current and emerging therapies for PNETs in patients with or without MEN1. Nat Rev Endocrinol 2018;14:216-227.
- ³ Faggiano A, Modica R, Lo Calzo F, et al. Lanreotide therapy vs active surveillance in MEN1-related pancreatic neuroendocrine tumors < 2 centimeters. J Clin Endocrinol Metab 2020;105:dgz007.
- ⁴ Niederle B, Selberherr A, Bartsch D, et al. Multiple Endocrine Neoplasia Type 1 (MEN1) and the Pancreas Diagnosis and Treatment of Functioning and Non-Functioning Pancreatic and Duodenal Neuroendocrine Neoplasia within the MEN1 Syndrome - An International Consensus Statement. Neuroendocrinology 2021;111:609-630.

Note: All recommendations are category 2A unless otherwise indicated.

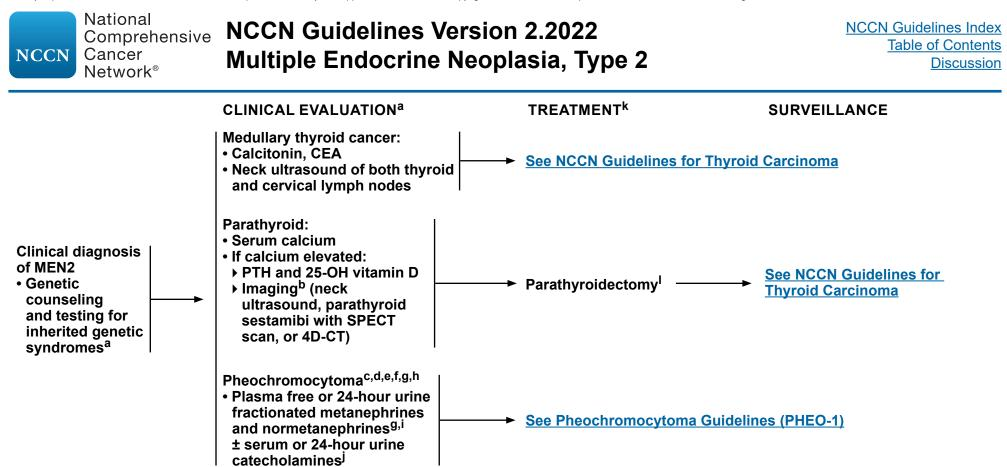

^a See Principles of Hereditary Cancer Risk Assessment and Genetic Counseling (NE-E).

^b Preference of scan will depend on institutional practice/protocol. Sestamibi scan may not be as sensitive as other imaging options since often the patient has hyperplasia. <u>See Principles of Imaging (NE-B)</u>.

^c Evaluation of pheochromocytoma should be done before the administration of any anesthetic or invasive procedure.

^d More likely to be multifocal.

^e For synchronous bilateral pheochromocytomas, a bilateral adrenalectomy is recommended.

^f See Principles of Pathology for Diagnosis and Reporting of Neuroendocrine Tumors (NE-A).

9 See Principles of Biochemical Testing (NE-C).

^h Consider medical alert ID for hormonally secreting pheochromocytomas in situ or metastatic disease.

ⁱ Review concurrent medication(s) for those that may interfere with plasma metanephrines evaluation. Elevations that are 3 times above the upper limit of normal are diagnostic.

^j Both catecholamines and metanephrines/normetanephrines can represent false-positive results (<u>see NE-C</u>).

^k For the treatment of synchronous tumors, surgical resection of pheochromocytoma should take priority over thyroidectomy for medullary thyroid cancer.

¹Subtotal parathyroidectomy is recommended when all the parathyroid glands are abnormal. Some thyroid surgeons recommend total parathyroidectomy with parathyroid autotransplantation, but others believe the risk of hypoparathyroidism (~6%) is too high to warrant this procedure.

Note: All recommendations are category 2A unless otherwise indicated.

NCCN Guidelines Version 2.2022 Comprehensive Neuroendocrine and Adrenal Tumors

NCCN Guidelines Index **Table of Contents** Discussion

PRINCIPLES OF PATHOLOGY FOR DIAGNOSIS AND REPORTING OF NEUROENDOCRINE TUMORS

Required Information:

Anatomic site of tumor

National

Cancer

Network[®]

Diagnosis

NCCN

- Differentiation
- Grade
- Mitotic rate and/or Ki-67
- Size of tumor
- Presence of multicentric disease
- Presence of vascular invasion
- Presence of perineural invasion
- Presence of other pathologic components (eq, non-neuroendocrine components)
- Lymph node metastases to include the number of positive nodes and total number of nodes examined
- Margin status (report as positive or negative)
- Assign TNM stage per the AJCC TNM system (See Staging)

Optional Information:

- Immunohistochemical staining for general neuroendocrine markers
- Presence of nonischemic tumor necrosis
- Presence of unusual histologic features (eg, oncocytic, clear cell, gland forming)
- Exact distance of tumor to margin(s) if less than 0.5 cm
- Background pathology of organ (ie, PanIN, enterochromaffin-like [ECL] cell hyperplasia)

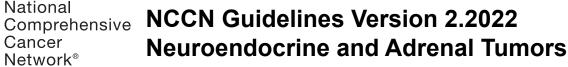

PRINCIPLES OF PATHOLOGY FOR DIAGNOSIS AND REPORTING OF NEUROENDOCRINE TUMORS

2019 WHO Classification and Grading Criteria for Neuroendocrine Neoplasms of the Gastrointestinal Tract and Hepatopancreatobiliary Organs

Terminology	Differentiation	Grade	Mitotic rate ^a (mitoses/2 mm ²)	Ki-67 index ^a (percent)
NET, G1	Well-differentiated	Low	<2	<3
NET, G2	Well-differentiated	Intermediate	2 to 20	3 to 20
NET, G3	Well-differentiated	High	>20	>20
Neuroendocrine carcinoma (NEC), small cell type (SCNEC)	Poorly differentiated	High ^b	>20	>20
NEC, large cell type (LCNEC)	Poorly differentiated	High ^b	>20	>20
Mixed neuroendocrine-non- neuroendocrine neoplasm	Well or poorly differentiated ^c	Variable ^c	Variable ^c	Variable ^c

Reprinted with permission from: WHO Classification of Tumours. Digestive System Tumours, 5th ed, Klimstra DS, Kloppel G, La Rosa S, Rindi G, the WHO Classification of Tumours Editorial Board (Ed), the WHO classification of neuroendocrine neoplasms of the digestive system, p.16, Copyright © 2019 International Agency for Research on Cancer.

^a Mitotic rates are to be expressed as the number of mitoses/2 mm² (equaling 10 high-power fields at 40× magnification and an ocular field diameter of 0.5 mm) as determined by counting in 50 fields of 0.2 mm² (ie, in a total area of 10 mm²); the Ki-67 proliferation index value is determined by counting at least 500 cells in the regions of highest labeling (hot spots), which are identified at scanning magnification; the final grade is based on whichever of the two proliferation indexes places the neoplasm in the higher grade category.

^b Poorly differentiated NECs are not formally graded but are considered high grade by definition.

^c In most mixed neuroendocrine-non-neuroendocrine neoplasms (MINENs or MiNENs), both the neuroendocrine and non-neuroendocrine components are poorly differentiated, and the neuroendocrine component has proliferation indexes in the same range as other NECs, but this conceptual category allows for the possibility that one or both components may be well differentiated; when feasible, each component should therefore be graded separately.

Note: All recommendations are category 2A unless otherwise indicated.

National

Cancer

Network[®]

NCCN

Comprehensive NCCN Guidelines Version 2.2022 **Neuroendocrine and Adrenal Tumors**

PRINCIPLES OF PATHOLOGY FOR DIAGNOSIS AND REPORTING OF NEUROENDOCRINE TUMORS

2015 WHO Criteria for the Diagnosis of Pulmonary NET

National

Cancer

Network[®]

NCCN

Tumor type	Criteria	
Typical carcinoid	Carcinoid morphology and <2 mitoses/2 mm ² (10 high-power fields), lacking necrosis and ≥ 0.5 cm	
Atypical carcinoid	Carcinoid morphology with 2 to 10 mitoses/2 mm ² (10 high-power fields) or necrosis (often punctuate)	
Large cell	Neuroendocrine morphology (organoid nesting, palisading, rosettes, trabeculae);	
neuroendocrine carcinoma	High mitotic rate ≥11/2 mm² (10 HPFs), median of 70/2 mm²;	
Carcinoma	Necrosis (often large zones);	
	Cytologic features of a NSCLC: large cell size, low nuclear to cytoplasmic ratio, vesicular or fine chromatin, and/or frequent nucleoli; some tumors have fine nuclear chromatin and lack nucleoli but qualify as non-small cell lung cancer because of large cell size and abundant cytoplasm; and	
	Positive immunohistochemical staining for one or more neuroendocrine markers (other than neuron-specific enolase) and/ or neuroendocrine granules by electron microscopy	
Small cell	Small size (generally less than the diameter of three resting lymphocytes);	
neuroendocrine carcinoma	Scant cytoplasm;	
Carcinoma	Nuclei: finely granular nuclear chromatin, absent or faint nucleoli;	
	High mitotic rate: ≥11 mitoses/2 mm² (10 high-power fields), median of 80/2 mm² (10 high-power fields); and	
Frequent necrosis, often in large zones		

Reprinted from Travis WD, Colby TV, Corrin B, et al. (1999) WHO Histological Classification of Tumours. Histological Typing of Lung and Pleural Tumours. 3rd ed. Berlin: Springer.

Note: All recommendations are category 2A unless otherwise indicated.

National Comprehensive Cancer Network®

e NCCN Guidelines Version 2.2022 Neuroendocrine and Adrenal Tumors NCCN Guidelines Index Table of Contents Discussion

PRINCIPLES OF PATHOLOGY FOR DIAGNOSIS AND REPORTING OF NEUROENDOCRINE TUMORS

Functional Status

• Functioning NETs should have the same pathologic diagnosis as the non-functioning NETs at the same anatomic site, since the functional status is based upon clinical symptoms and should not alter the pathologic diagnosis.

Immunohistochemistry and Other Ancillary Techniques

- Immunohistochemistry and other ancillary techniques may not be required to diagnose well-differentiated NETs when sufficient tumor material is available for histologic review.
- Specific markers that may be used to establish neuroendocrine differentiation include chromogranin A, synaptophysin, and others. In less well-differentiated tumors or tumors of unknown origin, it may be helpful (or required in the case of poorly differentiated neuroendocrine carcinomas) to utilize immunohistochemistry panels.
- Although not entirely specific, lung origin is favored by thyroid transcription factor 1 (TTF-1); intestinal origin by CDX2; and pancreatic NETs by IsI1 and PAX8.^{1,2}

Classification and Grade

- Many classification schemes have been proposed for NETs.³⁻¹¹ The most recent WHO classification system is suggested for GEP NETs and represents an attempt to unify European and American approaches.⁹ Multiple site-specific grading systems also exist.
- Therefore, the specific classification and grading scheme being utilized should be reported in parentheses after the diagnosis to avoid confusion with overlapping terminology and criteria used in other systems.
- The raw data used to derive the grade should be reported.
- Regardless of the system used, it is most important to realize that the term "neuroendocrine tumor" or "neuroendocrine carcinoma" without
 any further qualification as to grade is inadequate for prognostication and therapy and is inappropriate for pathology reporting.^{1,12}

Mitotic Rate

- Mitotic rate should be based on counting mitoses in the areas of highest mitotic density, and should be reported as the number of mitoses per 10 high-power field (HPF) or per 2 mm². Ten HPF is equivalent to 2 mm² on many microscopes, although the field size may vary slightly.^{4,5}
- Note that in cases where an accurate mitotic rate is precluded by inadequate tissue, such as in small biopsy samples including fine-needle aspiration (FNA), the Ki-67 index is the preferred method of establishing the proliferative rate.

Ki-67 Index

- Ki-67 index is reported as the percentage of positive tumor cells in the area of highest nuclear labeling. Although recommendations have been to count 2,000 tumor cells in order to determine the Ki-67 index, this is not practical in routine clinical practice. It is therefore currently acceptable to estimate the labeling index, despite the recognition that estimation is subject to limitations in reproducibility.¹²
- If both mitotic rate and Ki-67 index are used and these are discordant, it is currently recommended that the higher grade be used to assign classification.¹³
- The pathologist should report the actual parameters used to assign grade (ie, mitotic rate, proliferation index) so clinicians have the necessary information to make informed treatment decisions.
- Ki-67 immunohistochemistry should be analyzed and/or counted in the areas of highest activity referred to as "hot spots."

References

Note: All recommendations are category 2A unless otherwise indicated.

NCCN Guidelines Version 2.2022 Comprehensive Neuroendocrine and Adrenal Tumors

PRINCIPLES OF PATHOLOGY FOR DIAGNOSIS AND REPORTING OF NEUROENDOCRINE TUMORS REFERENCES

¹Klimstra DS, Modlin IR, Coppola D, et al. The pathologic classification of neuroendocrine tumors: a review of nomenclature, grading and staging systems. Pancreas 2010:39:707-712.

²Koo J. Mertens RB. Mirocha JM, et al. Value of Islet 1 and PAX8 in identifying metastatic neuroendocrine tumors of pancreatic origin. Modern Pathology 2012; 25:893-901.

³Travis WD, Brambilla E, Burke AP, et al. WHO Classification of Tumours of the Lung, Pleura, Thymus and Heart. IARC, Lyon; 2015.

⁴Rindi G, Kloppel G, Alhman H, et al. TNM staging of foregut (neuro)endocrine tumors: a consensus proposal including a grading system. Virchows Arch 2006;449:395-401.

- ⁵Washington MK, Tang LH, Berlin J, et al. Protocol for the examination of specimens from patients with neuroendocrine tumors (carcinoid tumors) of the colon and rectum. Arch Pathol Lab Med 2010:134:176-180.
- ⁶ Strosberg JR, Coppola D, Klimstra DS, et al. The NANETS consensus guidelines for the diagnosis and management of poorly differentiated (high-grade) extrapulmonary neuroendocrine carcinomas. Pancreas 2010;39,799-800.
- ⁷Boudreaux JP, Klimstra DS, Hassan MM et al. The NANETS consensus guideline for the diagnosis and management of neuroendocrine tumors: well-differentiated neuroendocrine tumors of the jejunum, ileum, appendix, and cecum. Pancreas 2010:39,753-766.
- ⁸Anthony LB, Strosberg JR, Klimstra DS et al. The NANETS consensus guidelines for the diagnosis and management of gastrointestinal neuroendocrine tumors (NETs): well-differentiated NETs of the distal colon and rectum. Pancreas 2010;39,767-774.
- ⁹Bosman F. Carneiro F. Hruban R. and Theise ND. WHO Classification of tumours of the digestive system. Lyon. France: IARC Press: 2010.
- ¹⁰ Oberg K and Castellano D. Current knowledge on diagnosis and staging of neuroendocrine tumors. Cancer Metastasis Rev 2011;30S:S3-S7.

¹¹ Lloyd RV, Osamaru RY, Klöppel G, et al. WHO Classification of Tumours of Endocrine Organs. IARC, Lyon, 2017.

¹² Klimstra DS, Modlin IR, Adsay NV, et al. Pathology reporting of neuroendocrine tumors: application of the Delphic consensus process to the development of a minimum pathology data set. Am J Surg Pathol 2010;34:300-313.

¹³ Rindi G, Bordi C, La Rosa S, et al. Gastroenteropancreatic (neuro)endocrine neoplasms: The histology report. Digestive and Liver Disease 2011;43S:S356-S360.

Note: All recommendations are category 2A unless otherwise indicated.

National

Cancer

Network[®]

NCCN

NCCN NCCN Network[®]

NCCN Guidelines Version 2.2022 Neuroendocrine and Adrenal Tumors

NCCN Guidelines Index Table of Contents Discussion

PRINCIPLES OF IMAGING

Anatomic Imaging

- Cross-sectional imaging should include the primary site of disease. Either CT or MRI is appropriate.
- The liver is a common metastatic site for NET, and these metastatic lesions are often hypervascular. Therefore, multiphasic imaging should be performed whenever possible. Following arterial-phase imaging of the liver, imaging of the abdomen and pelvis can be performed in the portal-venous phase of enhancement. Oral contrast may be helpful to delineate discrete lesions within the bowel.
- Without a known tumor or specific clinical concern, imaging of the chest is optional for GI NET and imaging of the brain is generally not required for well-differentiated NET.
- For metastatic well-differentiated NET, anatomic imaging should generally be performed every 12 weeks–12 months based on clinical or pathologic signs of aggressiveness.
- Consider MRI over CT to minimize radiation risk.
- MRI preferred for pregnant patients.

Functional Imaging^a

- Evaluation with SSTR imaging to assess receptor status and distant disease is appropriate. This is especially important for determining whether a patient may benefit from SSTR-directed therapy.
- SSTR-based imaging options include SSTR-PET/CT or SSTR-PET/MRI, or octreotide SPECT/CT (only if SSTR-PET is not available)
- ▶ Appropriate SSTR-PET tracers include 68Ga-DOTATATE, 68Ga-DOTATOC, or 64Cu-DOTATATE.
- SSTR-positive if uptake in measurable lesions is greater than liver.
- Whenever possible, SSTR-PET/CT should be performed in combination with contrast-enhanced CT or MRI (dual-phase hepatic CT or MRI imaging preferred) to minimize the total number of imaging studies. The contrast-enhanced CT or MRI is vital to identify lesions that are SSTRnegative as well as those that are SSTR-positive.

- Octreotide SPECT/CT is much less sensitive for defining SSTRpositive disease than SSTR-PET/CT, and typically cannot be done in combination with multiphase CT or MRI. Therefore, SSTR-PET/CT or SSTR-PET/MRI is preferred.
- In selected cases where high-grade NET or poorly differentiated neuroendocrine carcinoma is documented or suspected or where disease is growing rapidly, FDG-PET/CT may be useful to identify high-grade active disease.
- As with SSTR-PET/CT, combining FDG-PET with dual-phase liver CT or MRI is preferred.

Surveillance

• After potentially curative surgery, surveillance is recommended for at least 10 years for most patients. In certain cases, surveillance may be extended beyond 10 years based on risk factors such as age and risk of recurrence. However, data are limited on the optimal surveillance schedule beyond 10 years.

<u>Transthoracic Echocardiogram (ECHO)</u>^b to Assess for Carcinoid (NET-related) Heart Disease

• Echocardiogram (transthoracic echocardiography, TTE) is important for the evaluation of carcinoid heart disease and should include morphologic evaluation of the valves (especially tricuspid and pulmonic) and the right heart.

^a Data on the role of functional imaging in pheochromocytoma/paraganglioma is evolving and the preferred method remains unclear.
 ^b Castillo JC, Maib T, Zacks JS, Adams DH. Echocardiography in functional midgut neuroendocrine tumors: When and how often. Rev Endocr Metab Disord 2017;18:411-421.

	National
	Comprehen
NCCN	Cancer
	Network®

NCCN Guidelines Version 2.2022 Neuroendocrine and Adrenal Tumors

PRINCIPLES OF BIOCHEMICAL TESTING¹⁻¹⁰

- Some NETs can secrete specific neuroendocrine hormones. Hormonal workup should be guided by the presence of symptoms of the excess hormone. Screening for hormones in individuals with asymptomatic disease is not routinely required.
 PPIs, other drugs, some medical conditions, and certain foods are known to cause false elevations in serum gastrin and chromogranin A.
- PPIs, other drugs, some medical conditions, and certain foods are known to cause false elevations in serum gastrin and chromogranin A. To confirm diagnosis, serum gastrin should ideally be checked when fasting and off PPI for >1 week. However, PPI should be continued in patients with overt clinical symptoms of gastrinoma and/or risks of complications.
- If MEN2 is suspected, then patients should be evaluated for pheochromocytoma/paraganglioma prior to any procedures.⁹
- In select cases, chromogranin A may have prognostic value but treatment decisions are not based solely on changes in chromogranin.

Syndrome	Location	Clinical Symptoms	Testing
Carcinoid syndrome (NETs of Gastrointestinal Tract)	Primary tumors in small bowel and appendix; rarely in rectum	 Primary tumors in the GI tract usually are not associated with symptoms of hormone hypersecretion unless extensive metastasis. Symptoms of hormone secretion may include flushing, diarrhea, cardiac valvular fibrosis, and bronchoconstriction 	 24-hour urine or plasma 5-HIAA Foods to avoid for 48 hours prior to and during testing: avocados, bananas, cantaloupe, eggplant, pineapples, plums, tomatoes, hickory nuts/pecans, plantains, kiwi, dates, grapefruit, honeydew, or walnuts
Carcinoid syndrome (NETs of Lung and Thymus)	Primary tumors in lung or thymus	 Bronchial/thymic tumors may be associated with classic carcinoid syndrome as well as hypercortisolemia 	 24-hour urine or plasma 5-HIAA Foods to avoid for 48 hours prior to and during testing: avocados, bananas, cantaloupe, eggplant, pineapples, plums, tomatoes, hickory nuts/pecans, plantains, kiwi, dates, grapefruit, honeydew, or walnuts Test for hypercortisolemia (NE-C 2 of 4)
PPoma	Pancreas	Clinically silent	Serum pancreatic polypeptide (category 3)
Insulinoma	Pancreas	Hypoglycemia	 While hypoglycemic: Serum insulin Pro-insulin C-peptide See Workup for insulinoma (<u>PanNET-3</u>)
VIPoma	Most common in pancreas, rarely extra pancreatic	Severe watery diarrhea, hypokalemia	Serum VIP
Glucagonoma	Pancreas	Flushing, diarrhea, hyperglycemia, dermatitis, hypercoagulable state	Serum glucagon
Gastrinoma	Pancreas or duodenum	Gastric ulcers, duodenal ulcers, diarrhea	Serum gastrin ^a
Somatostatinoma	Pancreas or duodenum	Hyperglycemia, cholilithiasis, diarrhea/ steatorrhea	Serum somatostatin

Footnotes

Note: All recommendations are category 2A unless otherwise indicated.

Clinical Trials: NCCN believes that the best management of any patient with cancer is in a clinical trial. Participation in clinical trials is especially encouraged.

References NE-C 1 OF 4

National Comprehensive Cancer Network® NCCN Guidelines Version 2.2022 Neuroendocrine and Adrenal Tumors

NCCN

NCCN Guidelines Index Table of Contents Discussion

PRINCIPLES OF BIOCHEMICAL TESTING¹⁻¹⁰

Syndrome	Location	Symptoms	Testing
Pheochromocytoma/ Paraganglioma	Adrenal or extra-adrenal sympathetic or parasympathetic chain	Hypertension, tachycardia, sweating, syncope	 Plasma free or 24-hour urine fractionated metanephrines^c and normetanephrines ± serum or 24-hour urine catecholamines Consider serum and urine catecholamines or methoxytyramine (the metabolite of dopamine)^c
Pituitary Tumor	Pituitary (part of MEN1)	May be asymptomatic, depends on the hormone secreted	 Serum IGF-1 (category 2B) Serum prolactin LH/FSH Alpha subunits TSH (free T4) Screen for hypercortisolemia
Hypercortisolemia ^b	Adrenal, pituitary, or ectopic (often bronchial or thymic)	Central weight gain, striae, hypertension, hyperglycemia, depression, hirsutism	 Screen for hypercortisolemia with 1 of the following tests^d: 1 mg overnight dexamethasone suppression test 2–3 midnight salivary cortisols 24-hour urinary free cortisol Confirmatory testing if positive Plasma ACTH
Primary aldosteronism	Adrenal	Hypertension, hypokalemia	 Screening: Suppressed renin/renin activity in association with an elevated plasma aldosterone level (> 10 ng/dL)¹¹ Confirmatory testing if positive^e
Suspected or Confirmed Adrenocortical Carcinoma	Adrenal	Symptoms of hypercortisolemia or primary aldosteronism (see above) Androgen excess symptoms	 See workup above for hypercortisolemia or primary aldosteronism Testosterone DHEA-S

Footnotes

References

Note: All recommendations are category 2A unless otherwise indicated.

Clinical Trials: NCCN believes that the best management of any patient with cancer is in a clinical trial. Participation in clinical trials is especially encouraged.

Version 2.2022, 12/21/22 © 2022 National Comprehensive Cancer Network® (NCCN®), All rights reserved. NCCN Guidelines® and this illustration may not be reproduced in any form without the express written permission of NCCN.

Comprehensive NCCN Guidelines Version 2.2022 Neuroendocrine and Adrenal Tumors

PRINCIPLES OF BIOCHEMICAL TESTING FOOTNOTES

^a Basal. stimulated as indicated.

National

Cancer

Network[®]

NCCN

^b For additional information on biochemical testing for hypercortisolemia, refer to the Endocrine Society's Clinical Practice Guidelines for the Treatment of Cushing's Syndrome: Fleseriu M, Auchus R, Bancos I, et al. Consensus on diagnosis and management of Cushing's disease: a guideline update. Lancet Diabetes Endocrinol 2021:9:847-875.

^c Some drugs may interfere with testing results, including: acetaminophen, labetalol, sotalol, α-methyldopa, tricyclic antidepressants, buspirone, phenoxybenzamine, MAO inhibitors, sympathomimetics, cocaine, sulfasalazine, and levodopa (Lenders J, Duh QY, Eisenhofer G, et al. Guidelines on pheochromocytoma and paraganglioma. J Clin Endocrinol Metab June 2014;99:1915-1942).

^d Petrosal vein sampling can be considered to differentiate adrenal from pituitary and ectopic causes.

Note: All recommendations are category 2A unless otherwise indicated.

^e Oral or intravenous salt loading and measurement of urine or plasma aldosterone to test for adequate suppression.

Clinical Trials: NCCN believes that the best management of any patient with cancer is in a clinical trial. Participation in clinical trials is especially encouraged.

Version 2.2022, 12/21/22 © 2022 National Comprehensive Cancer Network® (NCCN®), All rights reserved. NCCN Guidelines® and this illustration may not be reproduced in any form without the express written permission of NCCN.

References

NE-C 3 OF 4

NCCN NCCN Network[®]

NCCN Guidelines Version 2.2022
 Neuroendocrine and Adrenal Tumors

NCCN Guidelines Index Table of Contents Discussion

PRINCIPLES OF BIOCHEMICAL TESTING REFERENCES

¹Kaltsas G, Androulakis, II, de Herder WW, Grossman AB. Paraneoplastic syndromes secondary to neuroendocrine tumours. Endocr Relat Cancer 2010;17:R173-193. ²Oberg K. Diagnostic work-up of gastroenteropancreatic neuroendocrine tumors. Clinics (Sao Paulo) 2012;67 Suppl 1:109-112.

³Van Der Horst-Schrivers AN, Osinga TE, Kema IP, et al. Dopamine excess in patients with head and neck paragangliomas. Anticancer Res 2010;30:5153-5158.

⁴Raines D, Chester M, Diebold AE, et al. A prospective evaluation of the effect of chronic proton pump inhibitor use on plasma biomarker levels in humans. Pancreas 2012;41:508-511.

⁵Lenders JW, Duh QY, Eisenhofer G, et al. Pheochromocytoma and paraganglioma: an endocrine society clinical practice guideline. J Clin Endocrinol Metab 2014;99:1915-1942.

⁶Cryer PE, Axelrod L, Grossman AB, et al. Evaluation and management of adult hypoglycemic disorders: an Endocrine Society Clinical Practice Guideline. J Clin Endocrinol Metab 2009;94:709-728.

⁷ Fleseriu M, Auchus R, Bancos I, et al. Consensus on diagnosis and management of Cushing's disease: a guideline update. Lancet Diabetes Endocrinol 2021;9:847-875.

⁸ Funder JW, Carey RM, Mantero F, et al. Case detection, diagnosis, and treatment of patients with primary aldosteronism: an endocrine society clinical practice guideline. J Clin Endocrinol Metab 2016;101:1889-1916.

⁹Thakker RV, Newey PJ, Walls GV, et al. Clinical practice guidelines for multiple endocrine neoplasia type 1 (MEN1). J Clin Endocrinol Metab 2012;97:2990-3011.

¹⁰ Modlin IM, Oberg K, Taylor A, et al. Neuroendocrine tumor biomarkers: current status and perspectives. Neuroendocrinology 2014;100:265-277.

¹¹ Young WF Jr. Diagnosis and treatment of primary aldosteronism: practical clinical perspectives. J Intern Med 2019;285:126-148.

NCCN Guidelines Version 2.2022 Comprehensive **Neuroendocrine and Adrenal Tumors**

NCCN Guidelines Index **Table of Contents** Discussion

SURGICAL PRINCIPLES FOR MANAGEMENT OF NEUROENDOCRINE TUMORS

 Standard oncologic surgery (eg, distal pancreatectomy/splenectomy or pancreaticoduodenectomy) is appropriate for most resectable, non-metastatic pancreatic NETs. However, there are additional considerations for the following circumstances:

National

Cancer

Network[®]

NCCN

- Tumor enucleation should be considered primarily for insulinomas, which are highly symptomatic (hypoglycemic) but rarely malignant. Peripheral insulinomas should be considered for enucleation/local resection or spleenpreserving distal pancreatectomy, when technically feasible.
- ▶ For patients with small (<2 cm) low-grade NETs, decisions on surgery versus active surveillance need to be individualized, based on tumor size/ characteristics and patient characteristics:
 - ♦ Tumors <1 cm have a lower malignant potential than tumors measuring 1–2 cm.
 - Other radiographic characteristics of small tumors (homogeneous, wellcircumscribed) may also correlate with benign behavior.
 - ◊ Patient characteristics such as age and comorbidities are important when determining whether surveillance is appropriate.
- Resection for larger (>2 cm) or malignant-appearing non-functional and functional PanNETs (ie, glucagonoma, VIPoma, somatostatinoma) should include total removal of the tumor with negative margins (including adjacent organs) and regional lymph nodes. Tumors of the head are generally treated with pancreatoduodenectomy (Whipple procedure); tumors of the body and tail are treated with distal pancreatectomy and splenectomy or spleen-preserving surgery. Generally surgery will include splenectomy, but with benign insulinoma spleen preservation should be considered.
- Assess implications of pancreatoduodenectomy (Whipple procedure) in metastatic disease. In this setting, such surgery is usually not curative and impacts liver-directed therapy long-term.
- Resection of gastrointestinal NETs should include adequate regional lymph node resection (including all palpable disease where feasible) and thorough exploration of synchronous primary tumors (15%-30% incidence).
- Resection of recurrent locoregional disease, isolated distant metastases, or a previously unresectable tumor that has regressed should be considered for selected patients with adequate performance status.

- In the setting of metastatic disease, resection of small bowel NET (primary tumor and mesenteric lymph nodes) should be performed when symptoms arise from the primary tumor. In asymptomatic cases, resection should be considered to reduce future obstruction, mesenteric ischemia, bleeding, or perforation.
- Cytoreductive surgery of >90% of metastatic disease may provide symptomatic relief, prevent future symptoms, and improve progression-free survival for patients with functioning tumors. This strategy is particularly appropriate for patients with relatively indolent metastatic small bowel NETs, and less appropriate for patients in whom rapid progression of disease is expected after surgery. Patients who are symptomatic from hormonal syndromes, such as carcinoid syndrome, typically derive palliation from cytoreductive surgery.
- · Cholecystectomy is recommended when performing surgery for advanced NETs in patients anticipated to receive long-term octreotide LAR therapy, as these patients are at higher risk of developing biliary symptoms and cholecystitis.
- Liver-directed therapies (eg, liver resection, thermal ablation, chemoembolization) for hepatic metastases from NETs following pancreatoduodenectomy are associated with increased risk for cholangitis and liver abscess.
- Octreotide therapy should be considered parenterally prior to induction of anesthesia in patients with carcinoid syndrome to prevent carcinoid crisis.
- All patients who might require splenectomy should receive preoperative trivalent vaccine (ie, pneumococcus, haemophilus influenzae b, meningococcal group C).
- For MEN1-related surgical principles, see MEN1-A.

Note: All recommendations are category 2A unless otherwise indicated.

Comprehensive NCCN Guidelines Version 2.2022 Neuroendocrine and Adrenal Tumors

NCCN Guidelines Index **Table of Contents** Discussion

PRINCIPLES OF HEREDITARY CANCER RISK ASSESSMENT AND GENETIC COUNSELING

- The decision to offer genetic testing involves three related stages:
- 1) Pre-test counseling prior to ordering testing;
- 2) Consideration of the most appropriate testing strategy; and
- 3) Testing result disclosure and post-test counseling.
- It is recommended that a genetic counselor, medical geneticist, endocrinologist, oncologist, surgeon, oncology nurse, or other health professional with expertise and experience in cancer genetics be involved at each stage whenever possible. Clinicians without direct referral access to the appropriate expertise should be aware of the telehealth genetic counseling options available. These resources can be found through the National Society of Genetic Counselors (NSGC) "Find a Genetic Counselor" tool (www.nsgc.org).

1) Pre-Test Counseling:

National

Cancer

Network[®]

NCCN

- Pre-test counseling includes the following elements:
- Evaluation of patient's knowledge, needs/concerns, and goals for familial risk assessment.
- Detailed family history (including cancers/tumors and age at diagnosis, as well as clinical symptoms that can indicate an underlying endocrine neoplasia) in first-, second-, and third-degree family members on each side of the family.
- Detailed past medical history and review of systems, including:
 - Occumentation of prior genetic testing results for patients and their family members; and
 - ♦ Personal cancer/tumor history including age of diagnosis and treatment.
- > Focused physical examination (conducted by qualified clinician) when indicated.
- Generation of differential diagnosis and educating the patient on inheritance pattern, penetrance, variable expressivity, and the possibility of genetic heterogeneity.
- > Discussion of possible genetic testing result outcomes, including positive (pathogenic or likely pathogenic), negative, and variants of unknown significance.
- Discussion of the clinical implications of testing results to the patient.
- > Discussion of the clinical implications of testing results to potentially affected family members and their available options for pursuing risk assessment, testing, and management.
- ➤ Cost of genetic testing.
- Current legislation regarding genetic discrimination and the privacy of genetic information.

See NCCN Guidelines for Genetic/Familial High-Risk Assessment: Breast, Ovarian, and Pancreatic (EVAL-A, EVAL-B)

References

Note: All recommendations are category 2A unless otherwise indicated.

National Comprehensive Cancer Network® NCCN Guidelines Version 2.2022 Neuroendocrine and Adrenal Tumors

NCCN Guidelines Index Table of Contents Discussion

PRINCIPLES OF HEREDITARY CANCER RISK ASSESSMENT AND GENETIC COUNSELING

2) Considerations When Determining the Most Appropriate Testing Strategy:

NCCN

- The introduction of multigene testing for hereditary cancer/ tumor predisposition syndromes has rapidly altered the clinical approach to genetic testing of at-risk patients and their families.
- Given the possible overlap in clinical presentation amongst hereditary endocrine neoplasias, multigene panel testing may be more efficient and cost-effective in many situations.
- As commercially available tests differ in the specific genes analyzed, variant classification, and other factors (eg, methods of DNA/RNA analysis or option to reflex from a narrow to a larger panel; provision of financial assistance for cascade testing of relatives), it is important to consider the indication for testing and the expertise of the laboratory when choosing the specific laboratory and test panel.
- The interpretation of genetic testing remains subjective and complex. The interpretations can differ based on interlaboratory classification rules, access to unique case-level data, and other evidence. Additionally, variants may need to be reconsidered and reclassified as additional data emerge in the field.
- Genetic testing performed to identify somatic mutations arising in malignant cells is often not designed to detect germline variants and may thus be inadequate for evaluation of an underlying hereditary endocrine neoplasia syndrome.
- Testing for unaffected family members when no affected member is available should be considered. Significant limitations of interpreting test results should be discussed.

3) Post-Test Counseling Includes the Following Elements:

- Discussion of results and implications for patient and/or family members
- Interpretation of results in context of personal and family history
- Likely pathogenic variants are usually clinically managed similarly to pathogenic variants, while patients with variants of unknown significance (VUS) and likely benign variants should be managed based on the cancers/tumors in the family
- For patients with positive results:
- Discussion of recommended medical management
- Discussion of the importance of notifying family members and offering materials/resources for information and testing at-risk family members
- For many hereditary endocrine neoplasia syndromes, testing of children is indicated since screening interventions often start in childhood or adolescence
- Discussion of available resources such as high-risk clinics, disease-specific support groups, and research studies
- For patients of reproductive age, advise about options for prenatal diagnosis and assisted reproduction, including pre-implantation genetic diagnosis
- Consider carrier status implications of certain autosomal recessive disorders
- For patients with negative results:
- Discussion of possible etiologies for their personal/family history including sporadic, multifactorial, or unidentified hereditary factors
- For patients with a clinical diagnosis of an endocrine neoplasia condition (such as MEN1) and negative genetic testing, consider following the related surveillance recommendations for patient and first-degree family members

References

Note: All recommendations are category 2A unless otherwise indicated.

	National
	Compreh
NCCN	Cancer
	Network

NCCN Guidelines Version 2.2022
 Neuroendocrine and Adrenal Tumors

NCCN Guidelines Index Table of Contents Discussion

PRINCIPLES OF HEREDITARY CANCER RISK ASSESSMENT AND GENETIC COUNSELING

4) Recommend Genetic Risk Evaluation and Genetic Testing for Hereditary Endocrine Neoplasia Syndromes. Endocrine neoplasia	
manifestations or medical conditions associated with specific hereditary syndromes and clinical manifestations are outlined in this table: S	эе
Tumor Associations of Hereditary Endocrine Neoplasia Syndromes (NE-E 4 of 8).	

Adrenocortical carcinoma. See Hereditary Cancer Predisposition Syndromes Associated with Adrenocortical Carcinoma (NE-E 6 of 8).

- Paraganglioma (PGL)/pheochromocytoma (PCC)
- Gastrinoma (duodenal/pancreatic or type 2 gastric NET)
- Multifocal pancreatic neuroendocrine tumors
- Parathyroid adenoma or primary hyperparathyroidism before age 30, multiple parathyroid adenomas, multigland hyperplasia (without obvious secondary causes), or recurrent primary hyperparathyroidism
- Clinical suspicion for MEN2 due to the presence of medullary thyroid cancer or other combination of MEN2-related features.
- A mutation identified on tumor genomic testing that has clinical implications if also identified in the germline (eg, tumor analysis shows mutation in *BRCA1/2* or mismatch repair gene)
- · Close blood relative with a known pathogenic variant/likely pathogenic variant in a cancer susceptibility gene
- A first-degree relative meeting one of the above criteria but not available for testing
- Recommend evaluation in a patient with clinical suspicion for MEN1 due to 2 or more of the following, or 1 AND a family history of 1 or more of the following:
- Primary hyperparathyroidism
- Duodenal/pancreatic neuroendocrine tumor
- Pituitary adenoma
- Foregut carcinoid (bronchial, thymic, or gastric)
- 5) Consider Genetic Risk Evaluation and Genetic Testing:
- In a patient with duodenal/pancreatic neuroendocrine tumor at any age^a
- Genetic testing may be a consideration for patients with other combinations of tumors or cancers in the patient and/or their family members.

^a Studies of unselected patients with pancreatic neuroendocrine tumors have identified germline variants in 16%–17% of cases. However, these studies involved relatively small cohorts of patients. (Raj N, et al. JCO Precis Oncol 2018;2018:PO.17.00267; Scarpa A, et al. Nature 2017;543:65-71).

References

NCCN Guidelines Version 2.2022 Comprehensive Neuroendocrine and Adrenal Tumors

PRINCIPLES OF HEREDITARY CANCER RISK ASSESSMENT AND GENETIC COUNSELING

Tumor Associations of Hereditary Endocrine Neoplasia Syndromes

National

Cancer

Network[®]

NCCN

Syndrome (Gene) ^b	Endocrine Neoplasia Manifestations	Other Manifestations	Surveillance
Hereditary paraganglioma/ pheochromocytoma syndrome (<i>MAX</i> , <i>SDHA</i> , <i>SDHAF2</i> , <i>SDHB</i> , <i>SDHC</i> , <i>SDHD</i> , or <i>TMEM127</i>)	Paraganglioma ^b Pheochromocytoma ^b	GIST (<i>SDHx</i>) Renal cell cancer (<i>SDHx</i>)	<u>See NE-E (7 of 8)</u> <u>NCCN Guidelines for Kidney</u> <u>Cancer (HRCC-B)</u>
Multiple endocrine neoplasia type 1 (<i>MEN1</i>) ^{c,1}	Parathyroid adenoma/hyperplasia (>95%) Pancreatic (functioning) or duodenal neuroendocrine tumors (20%–80%) • Gastrinoma 20%–61% • Insulinoma 7%–31% • Glucagonoma 1%–5% • VIPoma/somatostatinoma <2% Pituitary adenomas (30%–40%) Gastric carcinoids (7%–35%) Bronchial/thymic carcinoids (<8%) Adrenal adenomas (27%–36%)	Angiofibromas Collagenomas Lipomas Meningiomas	See MEN1-2 ¹ and MEN1-A ¹
Multiple endocrine neoplasia type 2 (<i>RET</i>) ^d	Medullary thyroid cancer (≤98%) Pheochromocytoma (≤50%) Parathyroid adenoma/hyperplasia (≤25% MEN2A, rare in MEN2B)	 MEN2A: Cutaneous lichens amyloidosis Hirschsprung disease MEN2B: Intestinal ganglioneuromas Mucosal neuromas Marfanoid habitus 	See MEN2-1 and NE-E (7 of 8) ² NCCN Guidelines for Thyroid Carcinoma (MEDU-4 and MEDU-5)

Note: This resource is not intended to be an exhaustive list of hereditary endocrine neoplasias. Specific scenarios may warrant consideration of less common conditions such as Carney complex, Carney triad, Currarino syndrome, or polycythemia-paraganglioma-somatostatinoma syndrome.

^b Penetrance estimates and tumor locations vary significantly by gene. For patients with pathogenic variants in the SDHD, SDAHF2, and possibly MAX genes, tumor risks are mostly a concern when the variant is paternally inherited.

^c 10% of cases have de novo MEN1 mutations.

References

Note: All recommendations are category 2A unless otherwise indicated.

Clinical Trials: NCCN believes that the best management of any patient with cancer is in a clinical trial. Participation in clinical trials is especially encouraged.

NE-E 4 OF 8

^d 50% of cases have de novo RET mutations; therefore, even if a family history is not suggestive of a hereditary syndrome, genetic testing for RET mutations should still be performed on the affected individual.

Comprehensive NCCN Guidelines Version 2.2022 Neuroendocrine and Adrenal Tumors

NCCN Guidelines Index **Table of Contents** Discussion

PRINCIPLES OF HEREDITARY CANCER RISK ASSESSMENT AND GENETIC COUNSELING

Tumor Associations of Hereditary Endocrine Neoplasia Syndromes

National

Cancer

Network[®]

NCCN

Syndrome (Gene)	Endocrine Neoplasia Manifestations	Other Manifestations	Surveillance
Multiple endocrine neoplasia type 4 <i>(CDKN1B)</i> ^e	Parathyroid adenoma/hyperplasia Pituitary adenomas Pancreatic or duodenal neuroendocrine tumors Papillary thyroid cancer	Meningiomas	Not available ¹
Neurofibromatosis type 1 <i>(NF1)</i>	Pheochromocytoma (3%) Pancreatic neuroendocrine tumors (rare)	Neurofibromas Skin lesions (CAL and freckling) Lisch nodules Gliomas GIST	NCCN Guidelines for Genetic/Familial High-Risk Assessment: Breast, Ovarian, and Pancreatic AAP Health Supervision Guidelines ³
Tuberous sclerosis complex (TSC1 and TSC2)	Pituitary adenomas (rare) Parathyroid adenoma/hyperplasia (rare) Pancreatic neuroendocrine tumors (rare)	Skin lesions CNS tumors/cancers Renal angiomyolipomas Clear cell renal cancer Cardiac rhabdomyomas Lymphangioleiomyomatosis	NCCN Guidelines for Kidney Cancer (HRCC-B)
von Hippel Lindau syndrome (VHL)	Pheochromocytoma (10%–20%) Paraganglioma (10%–20%) Pancreatic neuroendocrine tumors (5%–17%)	Hemangioblastomas (retinal or CNS) Clear cell renal cancer Endolymphatic sac tumors Cystadenomas	See NE-E (7 of 8) and PanNET-6 VHLA Handbook ⁴ <u>NCCN Guidelines for Kidney</u> <u>Cancer (HRCC-B)</u>

Note: This resource is not intended to be an exhaustive list of hereditary endocrine neoplasias. Specific scenarios may warrant consideration of less common conditions such as Carney complex, Carney triad, Currarino syndrome, or polycythemia-paraganglioma-somatostatinoma syndrome.

^e MEN4 is a newly described endocrine neoplasia. Therefore, penetrance estimates and surveillance guidelines are not available. Given the clinical overlap with MEN1, consideration can be given to following MEN1-related surveillance recommendations in patients with MEN4.

References

Note: All recommendations are category 2A unless otherwise indicated. Clinical Trials: NCCN believes that the best management of any patient with cancer is in a clinical trial. Participation in clinical trials is especially encouraged.

NE-E 5 OF 8

Comprehensive NCCN Guidelines Version 2.2022 **Neuroendocrine and Adrenal Tumors**

PRINCIPLES OF HEREDITARY CANCER RISK ASSESSMENT AND GENETIC COUNSELING

Hereditary Cancer Predisposition Syndromes Associated with Adrenocortical Carcinoma

National

Cancer

Network[®]

NCCN

Syndrome (Gene)	Other Cancer/Tumor Associations	Surveillance Recommendations
Li-Fraumeni syndrome (<i>TP53</i>)	Sarcoma, brain cancer, breast cancer, leukemia	NCCN Guidelines for Genetic/Familial High-Risk Assessment: Breast, Ovarian, and Pancreatic
Lynch syndrome (<i>MLH1, EPCAM/MSH2, MSH6, PMS2</i>)	Colon, endometrial, gastric, ovarian, and other cancers	NCCN Guidelines for Genetic/Familial High-Risk Assessment: Breast, Ovarian, and Pancreatic NCCN Guidelines for Genetic/Familial High-Risk Assessment: Colorectal
Multiple endocrine neoplasia type 1 (<i>MEN1</i>)	Parathyroid adenoma/hyperplasia, duodenal/ pancreatic neuroendocrine tumors, pituitary adenomas, bronchial/thymic carcinoids	See MEN1-2 and MEN1-A
Familial adenomatous polyposis (APC)	Colon polyposis/cancer, duodenal/periampullary polyposis/cancer, thyroid cancer	NCCN Guidelines for Genetic/Familial High-Risk Assessment: Colorectal

References

National Cancer NCCN **Network**[®]

Comprehensive NCCN Guidelines Version 2.2022 Neuroendocrine and Adrenal Tumors

NCCN Guidelines Index **Table of Contents** Discussion

PRINCIPLES OF HEREDITARY CANCER RISK ASSESSMENT AND GENETIC COUNSELING

Paraganglioma/Pheochromocytoma (PGL/PCC)-specific Screening Recommendations for Patients with Confirmed Germline Hereditary Syndromes⁵⁻⁸

Hereditary PGL/PCC syndrome^{f,9}

- Surveillance starting at 6–10 years for patients with SDHB mutations and 10–15 years for patients with all other SDHx mutations:
- Blood pressure monitoring at all medical visits.
- > Annual measurement of plasma free metanephrines or 24-hour urine for fractionated metanephrines.
- → Cross-sectional imaging of skull base to pelvis every 2–3 years. Whole body MRI (if available) or other non-radiation-containing imaging procedures. If whole body MRI not available, may consider abdominal MRI, skull base and neck MRI, and chest CT.^g
- > Since SDH genes have variability in their tumor penetrance and risk for malignancy, consideration can be given to modified screening intervals, especially for less penetrant genes such as SDHA.

Multiple endocrine neoplasia type 2^2

- Surveillance starting by age 11 years for children in the American Thyroid Association high risk (ATA-H) and highest risk (ATA-HST) categories and by age 16 years in children in the ATA moderate risk (ATA-MOD) category:
- Annual measurement of plasma free metanephrines or 24-hour urine for fractionated metanephrines.
- Adrenal imaging with CT or MRI is indicated in patients with positive biochemical results.

von Hippel Lindau syndrome (VHL)

- Blood pressure monitoring at all medical visits starting at age 2 years.
- Annual measurement of plasma free metanephrines (preferred) or 24-hour urine for fractionated metanephrines starting at age 5 years.
- Abdominal MRI (preferred) or CT with and without IV contrast every 2–3 years starting at age 15 years.

Surgical Recommendations for Patients with Confirmed Hereditary Syndromes

- Preoperative alert: Patients with a suspected or known diagnosis of a hereditary PGL/PCC syndrome should have blood and/or urine screening for tumors prior to any surgical procedures.
- Patients with hereditary PGL/PCC, multiple endocrine neoplasia type 2, and VHL have an appreciable risk for bilateral tumors. Consideration should be given to cortical-sparing adrenalectomy.

^f Patients with SDHD, SDHAF2, and MAX mutations are most at risk if the pathogenic variant was paternally inherited. Recommend following the above

recommendations if the parent of origin is unknown. Consider screening for patients with maternally inherited variants as case reports of tumor occurrence exist. ⁹ Available data suggest that patients with SDHAF2 mutations are primarily at risk for head and neck tumors and patients with MAX mutations are primarily at risk for adrenal tumors. Therefore, consideration can be given to more targeted imaging in these cohorts.

References

Note: All recommendations are category 2A unless otherwise indicated.

National Comprehensive	NCCN Guidelines Version 2.2022
Cancer Network®	Neuroendocrine and Adrenal Tumors

NCCN Guidelines Index Table of Contents Discussion

PRINCIPLES OF HEREDITARY CANCER RISK ASSESSMENT AND GENETIC COUNSELING REFERENCES

- ¹ Thakker RV, Newey PJ, Walls GV, et al. Clinical practice guidelines for multiple endocrine neoplasia type 1 (MEN1). J Clin Endocrinol Metab 2012;97:2990-3011. ² Wells SA Jr, Asa SL, Dralle H, et al. Revised American Thyroid Association guidelines for the mamagement of medullary thyroid carcinoma. Thyroid 2015;25:567-610.
- ³ Miller DT, Freedenberg D, Schorry E, et al. Health supervision for children with neurofibromatosis Type 1. Pediatrics 2019;143:e20190660.
- ⁴ The VHL Alliance. The VHL Handbook: What you need to know about VHL. 6th ed. 2020.

NCCN

- ⁵ Rednam SP, Erez A, Druker H, et al. Von Hippel Lindau and Hereditary Pheochromocytoma/Paraganglioma Syndroms: Clinical Features, Genetics, and Surveillance Recommendations in Childhood. Clin Cacer Res 2017;23:e68-e75.
- ⁶ Muth A, Crona J, Gimm O, et al. Genetic testing and surveillance guidelines in hereditary pheochromocytoma and paraganglioma. J Intern Med 2019;285:187-204.
- ⁷ Tufton N, Sahdev A, Akker SA. Radiological surveillance screening in asymptomatic succinate dehydrogenase mutation carriers. J Endocr Soc 2017;1:897-907.
- ⁸ Neumann HPH, Young WF Jr, Eng C. Pheochromocytoma and paraganglioma. N Engl J Med 2019;381:552-565.
- ⁹ Amar L, Pacak K, Steichen O, et al. International consensus on initial screening and follow-up of asymptomatic SDHx mutation carriers. Nat Rev Endocrinol 2021;17:435-444.

Comprehensive NCCN Guidelines Version 2.2022 Neuroendocrine and Adrenal Tumors

NCCN Guidelines Index **Table of Contents** Discussion

PRINCIPLES OF SYSTEMIC ANTI-TUMOR THERAPY

Recurrent, Locoregionally Advanced, and/or Distant Metastatic Neuroendocrine Tumors of the Gastrointestinal Tract (Well-Differentiated Grade 1/2)

- Systemic therapy may not be appropriate for every patient with recurrent, locoregionally advanced and/or distant metastatic disease. Consider multidisciplinary discussion to determine the best choice of treatment, including: observation for patients with stable disease with mild tumor burden, liver-directed therapy for patients with liver-predominant metastases, cytoreductive surgery, or systemic therapy, which may be appropriate considerations.
- Currently, there are no data to support a specific sequence of regional versus systemic therapy, and no data to guide sequencing of the following systemic therapy options.
- There is no known role for systemic treatment in the adjuvant setting for NETs.
- Doses and schedules are subject to appropriate modifications depending on the circumstances.
- For management of hormone-related symptoms for GI tumors, see NET-9. For management of carcinoid syndrome, see NET-12.

Neuroendocrine Tumors of the Gastrointestinal Tract (Well-Differentiated Grade 1/2)^{a,b,c}

	Preferred Regimens	Other Recommended Regimens	Useful in Certain Circumstances
Recurrent, Locoregional Advanced Disease, and/or Distant Metastases (if progression on octreotide LAR or lanreotide) ^c	 Everolimus^{d,1,2} PRRT with 177Lu-dotatate (if SSTR-positive and progression on octreotide LAR/lanreotide) (category 1 for progressive mid- gut tumors)^e 	• None	 Consider (listed in alphabetical order): Cytotoxic chemotherapy, if no other options feasible (all category 3): Anticancer agents such as 5-fluorouracil (5-FU), capecitabine, dacarbazine, oxaliplatin, streptozocin, and temozolomide can be used in patients with progressive disease. (See <u>Discussion</u> for details.)

^a For symptom and/or tumor control, octreotide LAR 20–30 mg IM or lanreotide 120 mg SC every 4 weeks. For added symptom control, octreotide 100–250 mcg SC TID can be considered.

^b The PROMID trial showed an antitumor effect of octreotide LAR in advanced neuroendocrine tumors of the midgut.³ The CLARINET trial showed an antitumor effect of lanreotide in advanced, well-differentiated metastatic grade 1 and grade 2 GEP NETs.⁴

^c If clinically significant disease progression, treatment with octreotide LAR or lanreotide should be discontinued for non-functional tumors and continued in patients with functional tumors; these regimens may be used in combination with any of the subsequent options. For details on the administration of octreotide LAR or lanreotide with 177Lu-dotatate, see NE-G.

^dEffectiveness of everolimus in the treatment of patients with carcinoid syndrome has not been established.

^eSee Principles of PRRT with 177Lu-dotatate (NE-G).

National

Cancer

Network[®]

NCCN

Note: All recommendations are category 2A unless otherwise indicated.

Clinical Trials: NCCN believes that the best management of any patient with cancer is in a clinical trial. Participation in clinical trials is especially encouraged.

References

NCCN NCCN Network[®]

NCCN Guidelines Version 2.2022 Neuroendocrine and Adrenal Tumors NCCN Guidelines Index Table of Contents Discussion

PRINCIPLES OF SYSTEMIC ANTI-TUMOR THERAPY Recurrent and/or Distant Metastatic Neuroendocrine Tumors of Lung and Thymus

- Systemic therapy may not be appropriate for every patient with recurrent and/or distant metastatic disease. Consider multidisciplinary
 discussion to determine the best choice of treatment, including: observation for patients with stable disease with mild tumor burden, liverdirected therapy for patients with liver-predominant metastases, cytoreductive surgery, or systemic therapy, which may be appropriate
 considerations.
- Currently, there are no data to support a specific sequence of regional versus systemic therapy and no data to guide sequencing of the following systemic therapy options.
- There is no known role for systemic treatment in the adjuvant setting for NETs.
- Doses and schedules are subject to appropriate modifications depending on the circumstances.
- For management of carcinoid syndrome, see NET-12.

Bronchopulmonary/Thymus Neuroendocrine Tumors^c

	Preferred Regimens	Other Recommended Regimens	Useful in Certain Circumstances
Recurrent and/or Distant Metastases (clinically significant tumor burden and low grade/progression/ intermediate grade [atypical carcinoid] or symptomatic)	 Clinical trial Everolimus^{d,1,2} (category 1 for bronchopulmonary NET) Octreotide LAR^{a,3} or lanreotide^{a,4} (if SSTR-positive and/or hormonal symptoms) 	• None	 PRRT with 177Lu-dotatate (if SSTR-positive and progression on octreotide LAR or lanreotide)^e Temozolomide^{5,6} ± capecitabine^{f,7,8} Cisplatin + etoposide^{f,9,10} Carboplatin + etoposide^{f,10,11}

^a For symptom and/or tumor control, octreotide LAR 20–30 mg IM or lanreotide 120 mg SC every 4 weeks. For added symptom control, octreotide 100–250 mcg SC TID can be considered.

^c If clinically significant disease progression, treatment with octreotide LAR or lanreotide should be discontinued for non-functional tumors and continued in patients with functional tumors; these regimens may be used in combination with any of the subsequent options. For details on the administration of octreotide LAR or lanreotide with 177Lu-dotatate, <u>see NE-G</u>.

^dEffectiveness of everolimus in the treatment of patients with carcinoid syndrome has not been established.

^eSee Principles of PRRT with 177Lu-dotatate (NE-G).

References

Note: All recommendations are category 2A unless otherwise indicated.

^f Cisplatin + etoposide, carboplatin + etoposide, or temozolomide ± capecitabine can be considered for intermediate-grade/atypical tumors with Ki-67 proliferative index and mitotic index in the higher end of the defined spectrum.

National Comprehensive Cancer Network® NCCN Guidelines Version 2.2022 Neuroendocrine and Adrenal Tumors

PRINCIPLES OF SYSTEMIC ANTI-TUMOR THERAPY

Recurrent, Locoregionally Advanced, and/or Distant Metastatic Pancreatic Neuroendocrine Tumors (Well-Differentiated Grade 1/2)

- Systemic therapy may not be appropriate for every patient with recurrent, locoregionally advanced and/or distant metastatic disease.
 Consider multidisciplinary discussion to determine the best choice of treatment, including: observation for patients with stable disease with mild tumor burden, liver-directed therapy for patients with liver-predominant metastases, cytoreductive surgery, or systemic therapy.
- Currently, there are no data to support a specific sequence of regional versus systemic therapy and no data to guide sequencing of the following systemic therapy options.
- There is no known role for systemic treatment in the adjuvant setting for PanNETs.
- Doses and schedules are subject to appropriate modifications depending on the circumstances.
- For management of hormone-related symptoms and complications with octreotide or lanreotide, see PanNET-1 through PanNET-5.

Pancreatic Neuroendocrine Tumors (Well-Differentiated Grade 1/2)^c

	Preferred Regimens	Other Recommended Regimens	Useful in Certain Circumstances
Recurrent, Locoregional Advanced Disease, and/or Distant Metastases	 Everolimus¹² (category 1 for progressive disease) 10 mg by mouth, daily Octreotide LAR^{a,b} or lanreotide^{a,5} (if SSTR-positive) Sunitinib¹³ (category 1 for progressive disease) 37.5 mg by mouth, daily Temozolomide + capecitabine^{14,15} (preferred when tumor response is needed for symptoms or debulking) PRRT with 177Lu-dotatate (if SSTR-positive and progression on octreotide LAR or lanreotide)^e 	 Cytotoxic chemotherapy options considered in patients with bulky, symptomatic, and/or progressive disease include: 5-FU + doxorubicin + streptozocin (FAS)¹⁶ Streptozocin + doxorubicin¹⁷ Streptozocin + 5-FU¹⁸ FOLFOX (leucovorin + 5-FU + oxaliplatin)¹⁹ CAPEOX (capecitabine + oxaliplatin)²⁰ 	 Consider belzutifan in the setting of germline VHL alteration in patients with progressive PanNETs^{g,21}

^a For symptom and/or tumor control, octreotide LAR 20–30 mg IM or lanreotide 120 mg SC every 4 weeks. For added symptom control, octreotide 100–250 mcg SC TID can be considered.

NCCN

^b The PROMID trial showed an antitumor effect of octreotide LAR in advanced neuroendocrine tumors of the midgut.¹ The CLARINET trial showed an antitumor effect of lanreotide in advanced, well-differentiated metastatic grade 1 and grade 2 GEP NETs.² ^c If clinically significant disease progression, treatment with octreotide LAR or lanreotide should be discontinued for non-functional tumors and continued in patients with functional tumors; these regimens may be used in combination with any of the subsequent options. For details on the administration of octreotide LAR or lanreotide with 177Lu-dotatate, <u>see NE-G</u>.

^eSee Principles of PRRT with 177Lu-dotatate (NE-G).

^g The study excluded patients with prior systemic anticancer therapy, including anti-vascular endothelial growth factor therapy, patients needing immediate surgical intervention for tumor treatment, or patients with evidence of metastatic disease on screening imaging. Jonasch E, Donskov F, Iliopoulos O, et al. Belzutifan for renal cell carcinoma in von Hippel-Lindau disease. N Engl J Med 2021;385:2036-2046.

<u>References</u>

Note: All recommendations are category 2A unless otherwise indicated. Clinical Trials: NCCN believes that the best management of any patient with cancer is in a clinical trial. Participation in clinical trials is especially encouraged.

NE-F 3 OF 9

NCCN NCCN Network[®]

NCCN Guidelines Version 2.2022 Neuroendocrine and Adrenal Tumors

PRINCIPLES OF SYSTEMIC ANTI-TUMOR THERAPY Well-Differentiated, Grade 3 Neuroendocrine Tumors

Well-Differentiated, Grade 3 Neuroendocrine Tumors		
Locally Advanced/Metastatic Disease with Favorable Biology (Unresectable with Clinically Significant Tumor Burden or Evidence of Disease Progression)	Locoregional Disease (Resectable) with Unfavorable Biology	Locally Advanced/Metastatic Disease with Unfavorable Biology
 Octreotide LAR^a or lanreotide^a (if SSTR-positive and/or hormonal symptoms) Clinical trial (preferred) PRRT with 177Lu-dotatate^h (if SSTR-positive) Everolimus Sunitinib (pancreas only) Pembrolizumabⁱ (if MSI-H, dMMR, or TMB-H [≥10 mut/Mb]) Chemotherapy (ie, temozolomide ± capecitabine,^{j,14} FOLFOX, CAPEOX, cisplatin/etoposide, or carboplatin/etoposide) 	 Clinical trial (preferred) Neoadjuvant chemotherapy on a case-by-case basis (eg, Ki-67 >55%) Temozolomide ± capecitabine^j Oxaliplatin-based therapy (FOLFOX, CAPEOX) Cisplatin/etoposide or carboplatin/ etoposide 	 Clinical trial (preferred) Cisplatin/etoposide or carboplatin/ etoposide Temozolomide ± capecitabine^{j,14} Oxaliplatin-based therapy (ie, FOLFOX or CAPEOX) Pembrolizumabⁱ (if MSI-H, dMMR, or TMB-H [≥10 mut/Mb]) Irinotecan-based therapy (eg, FOLFIRI, cisplatin + irinotecan, or FOLFIRINOX) Nivolumab + ipilimumab^{22,23} (category 2B)

^a For symptom and/or tumor control, octreotide LAR 20–30 mg IM or lanreotide 120 mg SC every 4 weeks. For added symptom control, octreotide 100–250 mcg SC TID can be considered.

^hConsider trial of SSA before PRRT. Preliminary data suggest reduced efficacy if high Ki-67 and/or FDG-PET avid. <u>See Principles of PRRT with 177Lu-dotatate (NE-G)</u>. ⁱ Pembrolizumab can be considered for patients with dMMR, MSI-H, or advanced TMB-H tumors (as determined by an FDA-approved test) that have progressed

following prior treatment and have no satisfactory alternative treatment options.

^j Temozolomide ± capecitabine may have more activity in tumors arising in the pancreas compared to GI NETs.

Note: All recommendations are category 2A unless otherwise indicated.

Clinical Trials: NCCN believes that the best management of any patient with cancer is in a clinical trial. Participation in clinical trials is especially encouraged.

References

National Cancer NCCN **Network**[®]

Comprehensive NCCN Guidelines Version 2.2022 Neuroendocrine and Adrenal Tumors

NCCN Guidelines Index
Table of Contents
Discussion

PRINCIPLES OF SYSTEMIC ANTI-TUMOR THERAPY

Extrapulmonary Poorly Differentiated Neuroendocrine Carcinoma/Large or Small Cell Carcinoma/ Mixed Neuroendocrine-Non-Neuroendocrine Neoplasm

Extrapulmonary Poorly Differentiated Neuroendocrine Carcinoma/Large or Small Cell Carcinoma/Mixed Neuroendocrine-Non-Neuroendocrine Neoplasm			
Resectable disease	Locoregional unresectable disease: Chemoradiation (concurrent/sequential)	Locoregional unresectable/metastatic disease: Systemic therapy ^{k,l}	
 Cisplatin + etoposide¹⁰ Carboplatin + etoposide²⁴ FOLFOX FOLFIRI Temozolomide ± capecitabine 	 Cisplatin + etoposide Carboplatin + etoposide Capecitabine (when etoposide + platinum is not feasible) 	 Chemotherapy: Cisplatin + etoposide¹⁰ Carboplatin + etoposide²⁴ Cisplatin + irinotecan Carboplatin + irinotecan FOLFOX FOLFIRI FOLFIRI FOLFIRINOX^{25,26} Temozolomide ± capecitabine Immunotherapy: Nivolumab + ipilimumab^{22,23,27} (category 2B) (only for metastatic disease with progression) Pembrolizumabⁱ (if MSI-H, dMMR, or TMB-H tumors [≥10 mut/Mb]) Targeted Therapy: Dabrafenib + trametinib (if <i>BRAF</i> V600E mutation-positive)^{m,28} Entrectinib (if <i>NTRK</i> gene fusion-positive)^{n,29,30} Larotrectinib (if <i>RET</i> gene fusion-positive)^{o,32} 	
 ⁱ Pembrolizumab can be considered for patients with dMMR, MSI-H, or advanced TMB-tumors (as determined by an FDA-approved test) that have progressed following prior treatment and have no satisfactory alternative treatment options. ^k There are no comparative data to define optimal treatment after first-line systemic therapy. ⁱ Tumor/somatic molecular profiling should be considered for patients with locoregional unresectable/metastatic disease who are candidates for anti-cancer therapy to identify actionable alterations. Consider specifically testing for potentially actionable somatic findings including, but not limited to: <i>NTRK</i> fusions, <i>RET</i> fusions, <i>BRAF</i> V600E mutations, MSI-H, MMR deficiency, and TMB-H. Testing on tumor tissue is preferred; however, cell-free DNA testing can be considered if tumor tissue testing is not feasible 		 mutation-positive tumors that have progressed following prior treatment and have no satisfactory alternative treatment options. ⁿ Entrectinib and larotrectinib can be considered for patients with <i>NTRK</i> gene fusion-positive tumors without a known acquired resistance mutation, that are metastatic or where surgical resection is likely to result in severe morbidity, and that have no satisfactory alternative treatments or that have progressed following treatment. ^o Selpercatinib can be considered for patients with <i>RET</i> gene fusion-positive tumors that have progressed on or following prior systemic treatment or who 	

Note: All recommendations are category 2A unless otherwise indicated.

NCCN National Comprehensive Cancer Network® NCCN Guidelines Version 2.2022 Adrenal Gland Tumors

NCCN Guidelines Index Table of Contents Discussion

PRINCIPLES OF SYSTEMIC ANTI-TUMOR THERAPY Locoregional Unresectable/Metastatic Adrenocortical Carcinoma^p

Locoregional Unresectable/Metastatic Adrenocortical Carcinoma						
Preferred Regimens	Other Recommended Regimens	Useful in Certain Circumstances				
 Cisplatin + etoposide³³ ± doxorubicin ± mitotane^{q,r,34} Carboplatin + etoposide ± doxorubicin ± mitotane^{q,r} 	 Pembrolizumab^{35,36} ± mitotane^{q,r} Mitotane monotherapy^{q,r} 	• Streptozocin ± mitotane ^{q,r,34}				

^p <u>See Discussion</u> for further information regarding the phase III FIRM-ACT trial.

^q Monitor mitotane blood levels. Some institutions recommend target levels of 14–20 mcg/mL if tolerated. Steady-state levels may be reached several months after initiation of mitotane. Life-long hydrocortisone ± fludrocortisone replacement usually is required with mitotane.

^r Mitotane may have more benefit for control of hormone symptoms than control of tumor.

Note: All recommendations are category 2A unless otherwise indicated.

Clinical Trials: NCCN believes that the best management of any patient with cancer is in a clinical trial. Participation in clinical trials is especially encouraged.

References

NCCN Guidelines Version 2.2022 Comprehensive Neuroendocrine and Adrenal Tumors

PRINCIPLES OF SYSTEMIC ANTI-TUMOR THERAPY Paraganglioma/Pheochromocytoma

Paraganglioma/Pheochromocytoma	
Locally Unresectable	Distant Metastases
 Clinical trial (preferred) SSAs (octreotide LAR or lanreotide)^{a,s} Sunitinib 37.5 mg once daily HSA iobenguane I 131^t or other 131I-MIBG (requires prior positive MIBG scan) Consider PRRT with 177Lu-dotatate (if SSTR-positive)^{u,v} 	 Clinical trial (preferred) SSAs (octreotide LAR or lanreotide)^{a,s} Sunitinib 37.5 mg once daily Systemic chemotherapy (eg, CVD^w or temozolomide) HSA iobenguane I 131^t or other 131I-MIBG (requires prior positive MIBG scan) Consider PRRT with 177Lu-dotatate (if SSTR-positive)^{u,v}

^a For symptom and/or tumor control, octreotide LAR 20–30 mg IM or lanreotide 120 mg SC every 4 weeks. For added symptom control, octreotide 100–250 mcg SC TID can be considered.

^s SSAs may be used for indolent, low-volume progressing disease for antiproliferative effect and/or antisecretory effect. Data about anti-proliferative effects are limited. ^t HSA iobenquane I 131 is an FDA-approved option.

^u SSTR PET tracers include: 68Ga-DOTATATE, 64Cu-DOTATATE, and 68Ga-DOTATOC.

^v Data are limited on the use of PRRT with 177Lu-dotatate in this setting. See Principles of PRRT with 177Lu-dotatate (NE-G).

^w CVD = cyclophosphamide, vincristine, and dacarbazine.

National

Cancer

Network[®]

NCCN

Note: All recommendations are category 2A unless otherwise indicated. Clinical Trials: NCCN believes that the best management of any patient with cancer is in a clinical trial. Participation in clinical trials is especially encouraged. References

NE-F 7 OF 9

NCCN Guidelines Version 2.2022 Comprehensive **Neuroendocrine and Adrenal Tumors**

NCCN Guidelines Index **Table of Contents** Discussion

PRINCIPLES OF SYSTEMIC ANTI-TUMOR THERAPY REFERENCES

¹ Pavel ME, Baudin E, Oberg KE, et al. Efficacy of everolimus plus octreotide LAR in patients with advanced neuroendocrine tumor and carcinoid syndrome: final overall survival from the randomized, placebo-controlled phase 3 RADIANT-2 study. Ann Oncol; 2017;28:1569-1575.

National

Cancer

Network[®]

NCCN

- ²Pavel ME, Singh S, Strosberg JR, et al. Health-related quality of life for everolimus versus placebo in patients with advanced, non-functional, welldifferentiated gastrointestinal or lung neuroendocrine tumours (RADIANT-4): a multicentre, randomised, double-blind, placebo-controlled, phase 3 trial. Lancet Oncol 2017;18:1411-1422.
- ³Rinke A, Muller HH, Schade-Brittinger C, et al. Placebo-controlled, doubleblind, prospective, randomized study on the effect of octreotide LAR in the control of tumor growth in patients with metastatic neuroendocrine midgut tumors: a report from the PROMID Study Group. J Clin Oncol 2009;27:4656-4663.
- 4 Caplin ME, Pavel M, Cwikla JB, et al. Lanreotide in metastatic enteropancreatic neuroendocrine tumors. N Engl J Med 2014;371:224-233.
- ⁵ Crona J, Fanola I, Lindholm DP, et al. Effect of temozolomide in patients with metastatic bronchial carcinoids. Neuroendocrinology 2013;98:151-155.
- ⁶Ekebald S, Sundin A, Janson ET, et al. Temozolomide as monotherapy is effective in treatment of advanced malignant neuroendocrine tumors. Clin Cancer Res 2007;13:2986-2991.
- ⁷Al-Toubah T, Morse B, Strosberg J. Capecitabine and temozolomide in advanced lung neuroendocrine neoplasms. Oncologist 2020;25:e48-e52.
- ⁸Papaxoinis G, Kordatou Z, McCallum L, et al. Capecitabine and temozolomide in patients with advanced pulmonary carcinoid tumours. Neuroendocrinology 2020:110:413-421.
- ⁹ Iwasa S, Morizane C, Okusaka T, et al. Cisplatin and etoposide as first-line chemotherapy for poorly differentiated neuroendocrine carcinoma of the hepatobiliary tract and pancreas. Jpn J Clin Oncol 2010;40:313-318.
- ¹⁰ Chong CR, Wirth LJ, Nishino M, et al. Chemotherapy for locally advanced and metastatic pulmonary carcinoid tumors. Lung Cancer 2014;86:241-246.
- ¹¹ Rossi A, Di Maio M, Chiodini P, et al. Carboplatin- or cisplatin-based chemotherapy in first-line treatment of small-cell lung cancer: the COCIS metaanalysis of individual patient data. J Clin Oncol 2012;30:1692-1698.

- ¹² Yao JC, Shah MH, Ito T, et al. Everolimus for advanced pancreatic neuroendocrine tumors. N Engl J Med 2011:364:514-523.
- ¹³ Raymond E. Dahan L. Raoul JL. et al. Sunitinib malate for the treatment of pancreatic neuroendocrine tumors. N Engl J Med 2011;364:501-513.
- ¹⁴ Fine RL, Gulati AP, Krantz BA, et al. Capecitabine and temozolomide (CAPTEM) for metastatic well differentiated neuroendocrine cancers: The Pancreas Center at Columbia University experience. Cancer Chemother Pharmacol 2013:71:663-670.
- ¹⁵ Strosberg JR, Fine RL, Choi J, et al. First-line chemotherapy with capecitabine and temozolomide in patients with metastatic pancreatic endocrine carcinomas. Cancer 2011:117:268-275.
- ¹⁶ Kouvaraki MA, Ajani JA, Hoff P, et al. Fluorouracil, doxorubicin, and streptozocin in the treatment of patients with locally advanced and metastatic pancreatic endocrine carcinomas. J Clin Oncol 2004;22:4762-71.
- ¹⁷ Moertel CG, Lefkopoulo M, Lipsitz S, Hahn RG, Klaassen D. Streptozocindoxorubicin, streptozocin-fluorouracil or chlorozotocin in the treatment of advanced islet-cell carcinoma. N Engl J Med 1992;326:519-523.
- ¹⁸ Sun W, Lipsitz S, Catalano P, Mailliard JA, Haller DG. Phase II/III study of doxorubicin with fluorouracil compared with streptozocin with fluorouracil or dacarbazine in the treatment of advanced carcinoid tumors: Eastern Cooperative Oncology Group Study E1281. J Clin Oncol 2005;23:4897-4904.
- ¹⁹ Kunz PL, Balise RR, Fehrenbacher L, et al. Oxaliplatin-fluoropyrimidine chemotherapy plus bevacizumab in advanced neuroendocrine tumors: an analysis of 2 phase II trials. Pancreas 2016:45:1394-1400.
- ²⁰ Spada F, Antonuzzo L, Marconcini R, et al. Oxaliplatin-based chemotherapy in advanced neuroendocrine tumors: clinical outcomes and preliminary correlation with biological factors. Neuroendocrinology 2016;103:806-814.
- ²¹ Jonasch E, Donskov F, Iliopoulos O, et al. Belzutifan for renal cell carcinoma in von Hippel-Lindau disease. N Engl J Med 2021;385:2036-2046.
- ²² Patel SP, Maverson E, Chae YK, et al. A phase II basket trial of Dual Anti-CTLA-4 and Anti-PD-1 Blockade in Rare Tumors (DART) SWOG S1609: Highgrade neuroendocrine neoplasm cohort. Cancer 2021;127:3194-3201.
- ²³ Patel SP, Othus M, Chae YK, et al. A Phase II basket trial of Dual Anti-CTLA-4 and Anti-PD-1 Blockade in Rare Tumors (DART SWOG 1609) in patients with nonpancreatic neuroendocrine tumors. Clin Cancer Res 2020;26:2290-2296.

Continued

NCCN Guidelines Version 2.2022 Comprehensive Neuroendocrine and Adrenal Tumors

NCCN Guidelines Index **Table of Contents** Discussion

PRINCIPLES OF SYSTEMIC ANTI-TUMOR THERAPY REFERENCES

- ²⁴ Frizziero M, Spada F, Lamarca A, et al. Carboplatin in combination with oral or intravenous etoposide for extra-pulmonary, poorly-differentiated neuroendocrine carcinomas. Neuroendocrinology 2019;109:100-112.
- ²⁵ Zhu J, Strosberg JR, Dropkin E, Strickler JH. Treatment of high-grade metastatic pancreatic neuroendocrine carcinoma with FOLFIRINOX. J Gastrointest Cancer 2015;46:166-169.

National

Cancer

Network[®]

NCCN

- ²⁶ Borghesani M, Reni A, Zaninotto E, et al. Outcomes of upfront treatment with mFOLFIRINOX regimen in G3 GEP-NENs: A monocentric retrospective experience. Paper presented at: 18th Annual ENETS Conference for the Diagnosis and Treatment of Neuroendocrine Tumor Disease; February 25-27, 2021: Virtual Conference.
- ²⁷ Klein O, Kee D, Markman B, et al. Immunotherapy of ipilimumab and nivolumab in patients with advanced neuroendocrine tumors: A subgroup analysis of the CA209-538 Clinical Trial for Rare Cancers. Clin Cancer Res 2020;26:4454-4459.
- ²⁸ Salama AKS, Li S, Macrae ER, et al. Dabrafenib and trametinib in patients with tumors with BRAFV600E mutations: Results of the NCI-MATCH trial Subprotocol H. J Clin Oncol 2020:38:3895-3904.
- ²⁹ Sigal DS, Bhangoo MS, Hermel JA, et al. Comprehensive genomic profiling identifies novel NTRK fusions in neuroendocrine tumors. Oncotarget 2018:9:35809-35812.
- ³⁰ Doebele RC, Drilon A, Paz-Ares L, et al. Entrectinib in patients with advanced or metastatic NTRK fusion-positive solid tumours: Integrated analysis of three phase 1-2 trials. Lancet Oncol 2020;21:271-282.
- ³¹ Drilon A, Laetsch TW, Kummar S, et al. Efficacy of larotrectinib in TRK fusionpositive cancers in adults and children. N Engl J Med 2018;378:731-739.
- ³² Subbiah V, Wolf J, Konda B, et al. Tumour-agnostic efficacy and safety of selpercatinib in patients with RET fusion-positive solid tumours other than lung or thyroid tumours (LIBRETTO-001): A phase 1/2, open-label, basket trial. Lancet Oncol 2022:23:1261-1273.
- ³³ Williamson SK, Lew D, Miller GJ, et al. Phase II evaluation of cisplatin and etoposide followed by mitotane at disease progression in patients with locally advanced or metastatic adrenocortical carcinoma: a Southwest Oncology Group Study. Cancer 2000;88:1159-1165.

- ³⁴ Fassnacht M, Terzolo M, Allolio B, et al. Combination chemotherapy in advanced adrenocortical carcinoma. N Engl J Med 2012;366:2189-2197. ³⁵ Raj N, Zheng Y, Kelly V, et al. PD-1 blockade in advanced adrenocortical carcinoma. J Clin Oncol 2020;38:71-80.
- ³⁶ Habra MA, Stephen B, Campbell M, et al. Phase II clinical trial of pembrolizumab efficacy and safety in advanced adrenocortical carcinoma. J Immunother Cancer 2019;7:253.

National NCCN Guidelines Version 2.2022 Comprehensive Neuroendocrine and Adrenal Tumors **Network**[®]

NCCN Guidelines Index **Table of Contents** Discussion

PRINCIPLES OF PEPTIDE RECEPTOR RADIONUCLIDE THERAPY (PRRT) WITH 177LU-DOTATATE¹⁻¹⁰

- Lutetium 177Lu-dotatate is a radiolabeled SSA used as PRRT.
- It is approved by the FDA for the treatment of SSTR-positive GEP NETs, including foregut, midgut, and hindgut NET in adults.^{1,2}
- Currently there are no randomized data, but there are reports of treatment efficacy and favorable outcomes when PRRT is used for PanNETs, pheochromocytomas, paragangliomas, and bronchopulmonary/thymic NETs.³⁻¹⁰ If feasible, participation in clinical trials of PRRT is strongly recommended for patients with such rare groups of NET.

Key Eligibility:

NCCN

Well-differentiated NET

Cancer

- SSTR expression of NET as detected by SSTR-PET/CT or SSTR-PET/MR^{a,b,c}
- Adequate bone marrow, renal, and hepatic function

Preparing Eligible Patients for 177Lu-dotatate

- Do not administer long-acting SSAs (eg, octreotide LAR, lanreotide) for 4 weeks prior to each 177Lu-dotatate treatment. Administer shortacting octreotide as needed for symptom control of carcinoid syndrome: discontinue at least 24 hours prior to initiating 177Lu-dotatate.
- Counsel patients about the risks of:
- Radiation exposure to themselves and others
- ► Myelosuppression
- Secondary myelodysplastic syndrome (MDS) and leukemia
- ▶ Renal toxicity
- Hepatic toxicity
- Embryo-fetal toxicity
- ► Infertility
- Neuroendocrine hormonal crisis or carcinoid crisis: flushing, diarrhea, hypotension, bronchoconstriction, or other signs and symptoms • Nausea/vomiting (related to amino acid infusion required as part of therapy)
- Discuss radiation safety precautions during and after 177Lu-dotatate.
- Verify pregnancy status in females of reproductive potential.
- Advise on use of effective contraception for up to 7 months (females) and 4 months (males) after last dose of 177Lu-dotatate. **Dose and Administration**
- 177Lu-dotatate is administered intravenously (IV) via peripheral IV at a dose of 200 mCi over 30-40 minutes every 8 weeks for a total of 4 treatments.
- Amino acid solution:
- > IV infusion of amino acids is a critical part of 177Lu-dotatate therapy for nephroprotection.
- ^aSee Principles of Imaging (NE-B).

^b PET/CT or PET/MRI of skull base to mid-thigh with IV contrast when possible. Data are limited on the optimal timing of scans following administration of SSAs. ^c SSTR PET tracers include: 68Ga-DOTATATĚ, 64Cu-DOTATATE, and 68Ga-DOTATOC.

Note: All recommendations are category 2A unless otherwise indicated.

Clinical Trials: NCCN believes that the best management of any patient with cancer is in a clinical trial. Participation in clinical trials is especially encouraged.

Continued References NE-G 1 OF 3

National Comprehensive	NCCN Guidelines Version 2.2022
Cancer Network®	Neuroendocrine and Adrenal Tumors

PRINCIPLES OF PEPTIDE RECEPTOR RADIONUCLIDE THERAPY (PRRT) WITH 177LU-DOTATATE¹⁻¹⁰

- Amino acids are administered 30 minutes before, concurrently with, and 3 hours after 177Lu-dotatate.
- Commercial amino acid formulations infused at high rates are more emetogenic than compounded amino acids.
- Solutions containing only arginine/lysine are only available through compounding pharmacies, but are much less emetogenic than commercial amino acid solutions. Options for amino acids are as follows:
 - ◊ Arginine 2.5%/lysine 2.5% in 1000 mL NaCl infused at 250 mL/h for 4 hours.
 - Ore Commercial amino acid formulation (typically containing approximately 20 amino acids) mixed in sterile water for a total volume of approximately 2000 mL. Infusion rate can be increased to roughly 300–500 mL/h, as tolerated. Recommend starting at low rate of 50 mL/h and increasing by 10 mL/h every 10 minutes as tolerated based on symptoms such as nausea. 177Lu-dotatate infusion should begin after at least 250 mL of amino acids have been infused.
- Aggressive antiemetic prophylaxis is recommended for patients when commercial amino acid solutions are used with PRRT.

Post-treatment Instructions

NCCN

- Detailed instructions on post-treatment radiation-risk reduction strategies should be provided per institutional radiation safety guidelines.
- Complete blood count (CBC), serum chemistry including renal and hepatic functions should be monitored.
- SSAs (octreotide or lanreotide) can be administered 4-24 hours after each 177Lu-dotatate treatment.

Timing of SSAs (Octreotide or Lanreotide) in Relation to 177Lu-dotatate

- Most patients treated with PRRT will have progressed on a first-line SSA.
- Generally, patients with hormonally functional tumors should continue octreotide LAR or lanreotide along with 177Lu-dotatate. It is unclear whether patients with nonfunctional tumors benefit from continuation of SSA treatment during and after 177Lu-dotatate treatment.
- There are theoretical concerns regarding the competition between SSAs and 177Lu-dotatate for SSTR binding. Therefore, the following actions are recommended:
- > Do not administer long-acting SSAs for 4 weeks prior to each 177Lu-dotatate treatment.
- > Stop short-acting SSAs 24 hours before each 177Lu-dotatate treatment.
- → SSAs (short- and long-acting) can be resumed 4–24 hours after each 177Lu-dotatate treatment.

References

Note: All recommendations are category 2A unless otherwise indicated.

National

Cancer

Network[®]

NCCN

Comprehensive NCCN Guidelines Version 2.2022 Neuroendocrine and Adrenal Tumors

PRINCIPLES OF PEPTIDE RECEPTOR RADIONUCLIDE THERAPY (PRRT) WITH 177LU-DOTATATE REFERENCES

- ¹ National Institutes of Health. Lutetium 177Lu dotatate package insert. Available at: https://dailymed.nlm.nih.gov/dailymed/drugInfo.cfm?setid=72d1a024-00b7-418ab36e-b2cb48f2ab55. Accessed April 13, 2021.
- ² Strosberg J, El-Haddad G, Wolin E, et al. Phase 3 trial of ¹⁷⁷Lu-dotatate for midgut neuroendocrine tumors. N Engl J Med 2017;376:125-135.
- ³ Brabander T, van der Zwan WA, Teunissen JJM, et al. Long-term efficacy, survival, and safety of [¹⁷⁷Lu-DOTA⁰, Tyr³] octreotate in patients with gastroenteropancreatic and bronchial neuroendocrine tumors. Clin Cancer Res 2017:23:4617-4624.
- ⁴ Baum RP, Kulkarni HR, Singh A, et al. Results and adverse events of personalized peptide receptor radionuclide therapy with 90Yttrium and 177Lutetium in 1048 patients with neuroendocrine neoplasms. Oncotarget 2018;9:16932-16950.
- ⁵ Sharma N, Naraev BG, Engelman EG, et al. Peptide receptor radionuclide therapy outcomes in a North American cohort with metastatic well-differentiated neuroendocrine tumors. Pancreas 2017;46:151-156.
- ⁶ Katona BW, Roccardo GA, Soulen MC, et al. Efficacy of peptide receptor radionuclide therapy in a United States-based cohort of metastatic neuroendocrine tumor patients: Single-institution retrospective analysis. Pancreas 2017:46:1121-1126.
- ⁷ Kong G, Grozinsky-Glasberg S, Hofman MS, et al. Efficacy of peptide receptor radionuclide therapy for functional metastatic paraganglioma and pheochromocytoma. J Clin Endocrinol Metab 2017;102:3278-3287.
- ⁸ Vyakaranam AR, Crona J, Norlén O, et al. Favorable outcome in patients with pheochromocytoma and paraganglioma treated with 177Lu-DOTATATE. Cancers (Basel) 2019;11:909.
- ⁹ Jaiswal SK, Sarathi V, Menon SS, et al. 177Lu-DOTATATE therapy in metastatic/inoperable pheochromocytoma-paraganglioma. Endocr Connect 2020;9:864-873.
- ¹⁰ Mirvis E, Toumpanakis C, Mandair D, et al. Efficacy and tolerability of peptide receptor radionuclide therapy (PRRT) in advanced metastatic bronchial neuroendocrine tumours (NETs). Lung Cancer 2020;150:70-75.

National Comprehensive	NCCN Guidelines Version 2.2022
Cancer Network®	Neuroendocrine and Adrenal Tumors

NCCN Guidelines Index **Table of Contents** Discussion

PRINCIPLES OF LIVER-DIRECTED THERAPY FOR NEUROENDOCRINE TUMOR METASTASES

- Liver-directed therapy consists of three categories of treatment:
- Surgical resection (which may include intraoperative thermal ablation of lesions); see Surgical Principles for Management of **Neuroendocrine Tumors (NE-D)**
- + Hepatic arterial embolization, including bland transarterial embolization [TAE], chemoembolization [TACE], and radioembolization [TARE]
- Percutaneous thermal ablation

National

NCCN

Indications for Hepatic Arterial Embolization

- Embolization is recommended for well-differentiated NETs with liver-dominant, unresectable metastases that are:
- Symptomatic on an SSA or following another form of systemic therapy
- Progressive on an SSA or following another form of systemic therapy
- > Presenting with bulky liver disease; embolization may be employed as debulking therapy without waiting for progression.
- Objective radiologic response rates vary widely in retrospective studies, but average approximately 60%, with symptom palliation in approximately 85% of patients with hormonal syndromes.
- Relative contraindications include significant baseline liver dysfunction (jaundice, ascites) and a liver tumor burden >70%. Prior Whipple surgery or biliary instrumentation (ie, sphincterotomy, stent) increases the risk of liver abscess due to biliary bacterial colonization; infectious complications occur in about 20% of cases following TAE/TACE and 8% after TARE, even with broad-spectrum antibiotic coverage. **Embolization Modalities**
- TAE and TACE
- There are no completed randomized studies comparing TAE with conventional TACE and both are acceptable.
- Drug-eluting embolics are associated with increased hepatobiliary toxicity in the NET population, and are not recommended.
- > In patients with bilobar disease, TAE/TACE is generally performed over at least two procedures, approximately one month apart. Patients with very high liver tumor burden may require three or four embolizations to safely treat the entire liver. Short-acting octreotide should be administered pre-embolization for patients with hormonal syndromes. Overnight observation is typically appropriate to monitor and treat symptoms of post-embolization syndrome such as pain and nausea and exacerbation of hormone-related symptoms.
- TARE may be considered particularly in the following scenarios:
- Lobar or segmental (less than lobular) disease distribution.
- > Patients with prior Whipple surgery or biliary tract instrumentation (lower risk of hepatobiliary infection than TAE/TACE).¹⁻⁴
- TARE is better tolerated than TAE/TACE, but late radioembolization-induced chronic hepatotoxicity (RECHT) may occur in long-term survivors, and is particularly a concern among patients undergoing bilobar radioembolization.
- ▶ To date there is no evidence for or against the safety of sequencing TARE and PRRT.^{5,6}

Continued

References

NCCN National Comprehensive Cancer Network® NCCN Guidelines Version 2.2022 Neuroendocrine and Adrenal Tumors

NCCN Guidelines Index Table of Contents Discussion

PRINCIPLES OF LIVER-DIRECTED THERAPY FOR NEUROENDOCRINE TUMOR METASTASES

Ablative Therapy

- Percutaneous thermal ablation, often using microwave energy (radiofrequency and cryoablation are also acceptable), can be considered for oligometastatic liver disease, generally up to four lesions each smaller than 3 cm. Feasibility considerations include safe percutaneous imaging-guided approach to the target lesions, and proximity to vessels, bile ducts, or adjacent non-target structures that may require hydro- or aero-dissection for displacement.
- Stereotactic body radiation therapy (SBRT)/stereotactic ablative radiotherapy (SABR) (≤5 fractions) and hypofractionated RT (6–20 fractions) using stereotactic or intensity-modulated RT/volumetric modulated arc therapy techniques with image-guided RT can be considered for oligometastatic disease at multiple sites, including (but not limited to) liver, adrenal, bone (including spine), lung, mediastinum, head and neck, and lymph nodes. An ablative dose is delivered to the tumor while respecting the surrounding organ and adjacent normal tissue constraints. Generally, if this is possible in 5 or fewer fractions, SBRT/SABR techniques are used, while hypofractionated RT is used for larger lesions or lesions next to large vessels, large airways, or hollow viscous organs at risk of complications. Motion management and image-guided RT techniques are strongly recommended to maintain RT precision and reduce the risk of toxicity.

Comprehensive NCCN Guidelines Version 2.2022 Neuroendocrine and Adrenal Tumors **Network**[®]

National

Cancer

NCCN

PRINCIPLES OF LIVER-DIRECTED THERAPY FOR NEUROENDOCRINE TUMOR METASTASES REFERENCES

- ¹ Devulapalli KK, Fidelman N, Soulen MC, et al. 90Y radioembolization for hepatic malignancy in patients with previous biliary intervention: Multicenter analysis of hepatobiliary infections. Radiology 2018;288:774-781.
- ² Patel S, Tuite CM, Mondschein JI, Soulen MC. Effectiveness of an aggressive antibiotic regimen for chemoembolization in patients with previous biliary intervention. J Vasc Interv Radiol 2006;17:1931-1934.
- ³ Kim W, Clark TW, Baum RA, Soulen MC. Risk factors for liver abscess formation after hepatic chemoembolization. J Vasc Interv Radiol 2001;12:965-968.
- ⁴ Cholapranee A, van Houten D, Deitrick G, et al. Risk of liver abscess formation in patients with prior biliary intervention following vttrium-90 radioembolization. Cardiovasc Intervent Radiol 2015;38:397-400.
- ⁵ Braat AJAT, Ahmadzadehfar H, Kappadath SC, et al. Radioembolization with 90Y resin microspheres of neuroendocrine liver metastases after initial peptide receptor radionuclide therapy. Cardiovasc Intervent Radiol 2020;43:246-253.
- ⁶ Braat AJAT, Bruijnen RCG, van Rooij R, et al. Additional holmium-166 radioembolisation after lutetium-177-dotatate in patients with neuroendocrine tumour liver metastases (HEPAR PLuS): a single-centre, single-arm, open-label, phase 2 study. Lancet Oncol 202;21:561-570.

NCCN NCCN Network[®]

NCCN Guidelines Version 2.2022 Neuroendocrine and Adrenal Tumors NCCN Guidelines Index Table of Contents Discussion

PRINCIPLES OF HORMONE CONTROL

Carcinoid Syndrome

- Carcinoid syndrome (CS) primarily occurs in patients with metastatic well-differentiated NETs originating in the distal small intestine and proximal colon (midgut). CS can also be secondary to pulmonary NETs and rarely pancreatic NETs. Serotonin along with other vasoactive substances contributes to the syndrome.
- Signs and symptoms include flushing, diarrhea, wheezing (rare), and carcinoid heart disease (CHD) (in patients with highly elevated serotonin levels). • Serotonin is thought to be the most important factor in the etiology of CS diarrhea and CHD, but the etiology of flushing is less well understood.
- Refractory flushing or diarrhea is defined as suboptimal symptom control in the setting of long-acting SSAs (octreotide LAR or lanreotide) used in approved doses.
- It is important to note that diarrhea can be multifactorial: other common causes include direct side effects from SSAs, pancreatic exocrine insufficiency from SSA use resulting in steatorrhea, bile malabsorption from ileocecectomy or cholecystectomy, and short-gut symptom.
- In patients with CS, invasive procedures should only be performed in centers with experienced anesthesiologists.

Symptom Management

- · CS-diarrhea and flushing
- Long-acting SSAs (octreotide LAR and lanreotide) are highly active for control of both flushing and diarrhea.
- Telotristat 250 mg TID can be considered specifically for patients with refractory diarrhea secondary to CS (usually with proven elevated serotonin or 5-HIAA), in combination with long-acting SSA. Symptomatic benefit can sometimes be delayed for several weeks after initiation of the drug.
- Patients who experience symptom exacerbation towards the end of each 4-week SSA cycle can often benefit from more frequent administration (ie, every 3 weeks).
 Dose escalation can also sometimes benefit patients with refractory symptoms.
- Short-acting octreotide, given subcutaneously, administered at doses of 100–250 mcg every 8 hours as needed, can be prescribed to patients with suboptimal control of flushing and/or diarrhea.
- Serotonin antagonists such as ondansetron can improve refractory CS diarrhea in patients with refractory symptoms.
- Treatments that effectively cytoreduce secretory metastatic tumors are likely to palliate hormonal symptoms. For patients with liver-dominant disease, surgical cytoreduction or hepatic arterial embolization are highly effective at control of flushing and/or diarrhea. PRRT with 177Lu-dotatate has been associated with delay in diarrhea progression.
- Nonspecific antidiarrheals (ie, loperamide, diphenoxylate/atropine, tincture of opium) and cyproheptadine can be beneficial for management of refractory diarrhea, regardless of cause.
- Cyproheptadine can be considered for control of flushing for patients who cannot tolerate SSA.

Non CS-diarrhea

- In patients who develop diarrhea/steatorrhea exacerbation while on SSA, a trial of pancreatic enzymes for pancreatic exocrine insufficiency should be considered.
- Patients with persistent diarrhea after ileocecectomy or cholecystectomy, especially if associated with urgency, can be treated empirically with bile acid binding drugs such as cholestyramine.
- For patients with presumed short-gut syndrome, suggest referral to appropriate gastroenterologist expert.
- Nonspecific antidiarrheals (ie, loperamide, diphenoxylate/atropine, tincture of opium) and cyproheptadine can be beneficial for management of refractory diarrhea, regardless of cause.
- Carcinoid heart disease (CHD)
- CHD should be monitored by a cardiologist with expertise in the disease as the echocardiographic diagnosis of CHD can be challenging. Valve replacement (typically tricuspid and pulmonary) is indicated for patients with symptomatic disease.

Continued

Note: All recommendations are category 2A unless otherwise indicated.

Clinical Trials: NCCN believes that the best management of any patient with cancer is in a clinical trial. Participation in clinical trials is especially encouraged.

NE-I 1 OF 2

Version 2.2022, 12/21/22 © 2022 National Comprehensive Cancer Network® (NCCN®), All rights reserved. NCCN Guidelines® and this illustration may not be reproduced in any form without the express written permission of NCCN.

Comprehensive NCCN Guidelines Version 2.2022 **Neuroendocrine and Adrenal Tumors**

PRINCIPLES OF HORMONE CONTROL

Pancreatic Neuroendocrine Tumors

National

Cancer

Network[®]

NCCN

• Medical, surgical, and interventional treatments that effectively cytoreduce secretory tumors are likely to also palliate hormonal symptoms. The following recommendations pertain to non-cytotoxic treatments, which can reduce hormonal secretions or mitigate secretory effects.

Hormone	Management
Gastrin	 Manage gastric hypersecretion with high-dose PPIs, generally given two times a day. Consider octreotide LAR^a or lanreotide.
Insulin	 Stabilize glucose levels with diet and/or diazoxide or everolimus. Octreotide LAR^a or lanreotide can be considered but only if tumor expresses SSTRs. In the absence of SSTRs, octreotide LAR^a or lanreotide can profoundly worsen hypoglycemia.
VIP	 Octreotide LAR^a or lanreotide are the first-line management for control of hormone symptoms. Correct electrolyte imbalance (K+, Mg2+, HCO3-) and dehydration. Corticosteroids can be effective in patients with SSTR-refractory disease.
Glucagon	 Octreotide LAR^a or lanreotide are the first-line management for control of hormone symptoms. Treat hyperglycemia and diabetes, as appropriate.

^a Short-acting octreotide can be added to octreotide LAR or lanreotide for rapid relief of symptoms or for breakthrough symptoms.

NCCN Guidelines Version 2.2022 Comprehensive Neuroendocrine and Adrenal Tumors

NCCN Guidelines Index **Table of Contents** Discussion

American Joint Committee on Cancer (AJCC) TNM Staging System for Neuroendocrine Tumors of the Stomach (NET G1 and G2, and rare well-differentiated G3) (8th ed., 2017)

Table 1. Definitions for T, N, M

National

Cancer

Network[®]

Stomach

NCCN

- **Primary Tumor** Т
- Primary tumor cannot be assessed ТХ
- No evidence of primary tumor **T**0
- Invades the lamina propria or submucosa and less than or equal to 1 cm in T1* size
- T2* Invades the muscularis propria or greater than 1 cm in size
- Invades through the muscularis propria into subserosal tissue without T3* penetration of overlying serosa
- **T4*** Invades visceral peritoneum (serosa) or other organs or adjacent structures
- *Note: For any T, add (m) for multiple tumors [TX(#) or TX(m),

where X = 1-4 and # = number of primary tumors identified**1; for multiple tumors with different Ts. use the highest.

** Example: If there are two primary tumors, one of which penetrates only the subserosa, we define the primary tumor as either T3(2) or T3(m).

Regional Lymph Nodes Ν

- Regional lymph nodes cannot be assessed NX
- No regional lymph node metastasis N0
- Regional lymph node metastasis N1

Μ Distant Metastasis

- **M**0 No distant metastasis
- M1 Distant metastasis
 - M1a Metastasis confined to liver
 - M1b Metastases in at least one extrahepatic site (e.g., lung, ovary, nonregional lymph node, peritoneum, bone)
 - M1c Both hepatic and extrahepatic metastases

Used with permission of the American College of Surgeons, Chicago, Illinois. The original source for this information is the AJCC Cancer Staging Manual, Eighth Edition (2017) published by Springer International Publishing.

Table 2. AJCC Prognostic Stage Groups

	•	0	
	Т	Ν	Μ
Stage I	T1	N0	M0
Stage II	T2, T3	N0	M0
Stage III	T1, T2, T3	N1	M0
	T4	N0, N1	M0
Stage IV	Any T	Any N	M1

NCCN Guidelines Version 2.2022 Comprehensive Neuroendocrine and Adrenal Tumors

American Joint Committee on Cancer (AJCC)

National

Cancer

Network[®]

NCCN

TNM Staging System for Well-Differentiated Neuroendocrine Tumors of the Duodenum and Ampulla of Vater (8th ed., 2017)

Table 3. Definitions for T, N, M Table 4. AJCC Prognostic Stage Gro				tage Groups		
Duo	denum/Ampulla		т	Ν	М	
Т	Primary Tumor	Stage I	T1	N0	MO	
ТΧ	Primary tumor not assessed	Stage II	T2	N0	MO	
T1	Tumor invades the mucosa or submucosa only and is ≤1 cm (duodenal tumors); Tumor ≤1 cm and confined within the sphincter of Oddi (ampullary tumors)	-	Т3	N0	M0	
Т2	Tumor invades the muscularis propria or is >1 cm (duodenal); Tumor invades through sphincter into duodenal submucosa or muscularis propria, or is >1 cm (ampullary)	Stage III	T4 Any T	N0 N1	M0 M0	
Т3	Tumor invades the pancreas or peripancreatic adipose tissue	Stage IV	Any T	Any N	M1	
T4	Tumor invades the visceral peritoneum (serosa) or other organs					
Note:	Multiple tumors should be designated as such (and the largest tumor should be used to assign the T category): • If the number of tumors is known, use T(#); e.g., pT3(4)N0M0. • If the number of tumors is unavailable or too numerous, use the suffix <i>m</i> —T(m)—e.g., pT3(m)N0M0.					
Ν	Regional Lymph Nodes					

- **NX** Regional lymph nodes cannot be assessed
- No regional lymph node involvement N0
- Regional lymph node involvement **N1**

Distant Metastasis Μ

M0 No distant metastasis

M1 Distant metastases

- M1a Metastasis confined to liver
- Metastases in at least one extrahepatic site (e.g., lung, M1b ovary, nonregional lymph node, peritoneum, bone)
- M1c Both hepatic and extrahepatic metastases

Continued

Used with permission of the American College of Surgeons, Chicago, Illinois. The original source for this information is the AJCC Cancer Staging Manual, Eighth Edition (2017) published by Springer International Publishing.

NCCN Guidelines Version 2.2022 Comprehensive Neuroendocrine and Adrenal Tumors

American Joint Committee on Cancer (AJCC)

National

Cancer

Network[®]

NCCN

TNM Staging System for Neuroendocrine Tumors of the Jejunum and Ileum (small bowel [NET G1 and G2, and rare well-differentiated G3] arising in the jejunum and ileum.) (8th ed., 2017)

Table 5. Definitions for T, N, M		Table 6. AJCC Prognostic Stage Group				
<u>Jejunı</u>	<u>ım/lleum</u>		т	Ν	Μ	
Т	Primary Tumor	Stage I	T1	N0	M0	
ТХ	Primary tumor cannot be assessed	Stage II	T2	N0	MO	
Т0	No evidence of primary tumor	U	Т3	N0	MO	
T1*	Invades lamina propria or submucosa and less than or equal to1 cm in size	Stage III	T1	N1, N2	MO	
T2*	Invades muscularis propria or greater than 1 cm in size		T2	N1, N2	MO	
Т3*	Invades through the muscularis propria into subserosal tissue without penetration of overlying serosa		Т3	N1, N2	M0	
T4*	Invades visceral peritoneum (serosal) or other organs or adjacent structures		T4	N0	MO	
* <i>Note:</i> For any T, add (m) for multiple tumors [TX(#) or TX(m), where X = 1–4, and # = number of		o 11/	T4	N1, N2	MO	
primai	y tumors identified**]; for multiple tumors with different T, use the highest.	Stage IV	Any T	Any N	M1	

**Example: If there are two primary tumors, only one of which invades through the muscularis propria into subserosal tissue without penetration of overlying serosa (ieiunal or ileal), we define the primary tumor as either $T_3(2)$ or $T_3(m)$.

Regional Lymph Nodes Ν

Regional lymph nodes cannot be assessed NX

- No regional lymph node involvement metastasis has occurred N0
- N1 Regional lymph node metastasis less than 12 nodes
- Large mesenteric masses (>2 cm) and/or extensive nodal deposits (12 N2 or greater), especially those that encase the superior mesenteric vessels

Distant Metastasis М

- M0 No distant metastasis
- M1 Distant metastasis
 - M1a Metastasis confined to liver
 - M1b Metastases in at least one extrahepatic site (e.g., lung, ovary, nonregional lymph node, peritoneum, bone)
 - M1c Both hepatic and extrahepatic metastases

Used with permission of the American College of Surgeons, Chicago, Illinois. The original source for this information is the AJCC Cancer Staging Manual, Eighth Edition (2017) published by Springer International Publishing.

NCCN Guidelines Version 2.2022 Comprehensive Neuroendocrine and Adrenal Tumors

American Joint Committee on Cancer (AJCC)

National

Cancer

Network[®]

NCCN

TNM Staging System for Neuroendocrine Tumors of the Colon and Rectum [neuroendocrine tumor G1 and G2, and rare well-differentiated G3] (8th ed., 2017)

	7. Definitions for T, N, M	Table 8. AJ	CC Prog	nostic G	roups
	and Rectum		т	Ν	Μ
T*	Primary Tumor	Stage I	T1	N0	M0
ТХ	Primary tumor cannot be assessed	Stage IIA	T2	N0	M0
Т0	No evidence of primary tumor	Stage IIB	Т3	N0	MO
T1	Tumor invades the lamina propria or submucosa and is ≤2 cm	Stage IIIA	T4	N0	MO
T1	a Tumor <1 cm in greatest dimension	Stage IIIB	T1	N1	MO
T1	5 Tumor 1–2 cm in greatest dimension	U	T2	N1	MO
Т2	Tumor invades the muscularis propria or is >2 cm with invasion of the lamina propria or submucosa		T3	N1	M0
Т3	Tumor invades through the muscularis propria into subserosal tissue without penetration of overlying serosa	Stage IV	T4 TX, T0	N1 Any N	M0 M1
T4	Tumor invades the visceral peritoneum (serosa) or other organs or adjacent structures		T1	Any N	M1
	For any T, add "(m)" for multiple tumors [TX(#) or TX(m), where X = 1–4 and		T2	Any N	M1
	umber of primary tumors identified**]; for multiple tumors with different T, use the highest. <i>nple:</i> If there are two primary tumors, only one of which invades through the muscularis propria into the		Т3	Any N	M1
	erosal tissue without penetration of the overlying serosa, we define the primary tumor as either T3(2) or T3(m).		T4	Any N	M1
Ν	Regional Lymph Nodes	<i>Note:</i> For m			
NX	Regional lymph nodes cannot be assessed	tumors, the be used and			
N0 No regional lymph node metastasis has occurred number of tumo				uld be ind	icated
N1	Regional lymph node metastasis	in parenthes	sis, e.g., T	3(2) or T3	(m).

Μ **Distant Metastasis**

- **M**0 No distant metastasis
- M1 Distant metastasis
 - M1a Metastasis confined to liver
 - M1b Metastases in at least one extrahepatic site (e.g., lung, ovary, nonregional lymph node, peritoneum, bone)
 - M1c Both hepatic and extrahepatic metastases

Used with permission of the American College of Surgeons, Chicago, Illinois. The original source for this information is the AJCC Cancer Staging Manual, Eighth Edition (2017) published by Springer International Publishing.

NCCN Guidelines Version 2.2022 Comprehensive Neuroendocrine and Adrenal Tumors Network[®]

American Joint Committee on Cancer (AJCC)

National

Cancer

NCCN

TNM Staging System for Neuroendocrine Tumors of the Pancreas [well-differentiated neuroendocrine tumors arising in the pancreas] (8th ed., 2017)

Table 9. Definitions for T, N, M		Table 10. AJCC Prognostic Stage Groups				
Pan	creatic		т	Ν	Μ	
Т	Primary Tumor	Stage I	T1	N0	MO	
ТΧ	Tumor cannot be assessed	Stage II	T2	N0	MO	
T1	Tumor limited to the pancreas,* <2 cm	U	Т3	N0	MO	
T2	Tumor limited to the pancreas,* 2-4 cm	Stage III	T4	NO	MO	
Т3	Tumor limited to the pancreas,* >4 cm; or tumor invading the duodenum or common bile duct	C C	Any T	N1	MO	
Τ4	Tumor invading adjacent organs (stomach, spleen, colon, adrenal gland) or the wall of large vessels (celiac axis or the superior mesenteric artery)	Stage IV	Any T	Any N	M1	

*Limited to the pancreas means there is no invasion of adjacent organs (stomach, spleen, colon, adrenal gland) or the wall of large vessels (celiac axis or the superior mesenteric artery). Extension of tumor into peripancreatic adipose tissue is NOT a basis for staging.

Note: Multiple tumors should be designated as such (the largest tumor should be used to assign T category):

- If the number of tumors is known, use T(#); e.g., pT3(4) N0 M0.
- If the number of tumors is unavailable or too numerous, use the m suffix, T(m); e.g., pT3(m) N0 M0.
- **Regional Lymph Nodes** Ν
- NX Regional lymph nodes cannot be assessed
- N0 No regional lymph node involvement
- Regional lymph node involvement N1

Μ Distant Metastasis

- M0 No distant metastasis
- M1 Distant metastases
- M1a Metastasis confined to liver
- M1b Metastases in at least one extrahepatic site (e.g., lung, ovary, nonregional lymph node, peritoneum, bone)
- M1c Both hepatic and extrahepatic metastases

Used with permission of the American College of Surgeons, Chicago, Illinois. The original source for this information is the AJCC Cancer Staging Manual, Eighth Edition (2017) published by Springer International Publishing.

NCCN Guidelines Version 2.2022 Comprehensive Neuroendocrine and Adrenal Tumors

American Joint Committee on Cancer (AJCC)

National

Cancer

Network[®]

NCCN

TNM Staging System for Neuroendocrine Tumors of the Appendix [NET G1 and G2, and rare well-differentiated G3] (8th ed., 2017)

Table 11. Definitions for T, N, M		Table 12. AJCC Prognostic Stage Groups			
<u>App</u>	endiceal Neuroendocrine Tumors		т	Ν	М
Т	Primary Tumor	Stage I	T1	N0	M0
ТΧ	Primary tumor cannot be assessed	Stage II	T2	N0	MO
Т0	No evidence of primary tumor	C	Т3	N0	MO
T1	Tumor 2 cm or less in greatest dimension	Stage III	T1	N1	M0
Т2	Tumor more than 2 cm but less than or equal to 4 cm		T2	N1	MO
Т3	Tumor more than 4 cm or with subserosal invasion or involvement of the mesoappendix		Т3	N1	M0
Т4	Tumor perforates the peritoneum or directly invades other adjacent organs or structures (excluding direct mural extension to adjacent subserosa of adjacent bowel), e.g., abdominal wall and skeletal muscle	Stage IV	T4 T4 TX, T0 T1	N0 N1 Any N Any N	M0 M0 M1 M1
N NX N0	Regional Lymph Nodes Regional lymph nodes cannot be assessed No regional lymph node metastasis		T2 T3 T4	Any N Any N Any N Any N	M1 M1 M1

Regional lymph node metastasis N1

Distant Metastasis Μ

- **M**0 No distant metastasis
- M1 Distant metastasis
- M1a Metastasis confined to liver
- Metastases in at least one extrahepatic site (e.g., lung, M1b ovary, nonregional lymph node, peritoneum, bone)
- M1c Both hepatic and extrahepatic metastases

Continued

Used with permission of the American College of Surgeons, Chicago, Illinois. The original source for this information is the AJCC Cancer Staging Manual, Eighth Edition (2017) published by Springer International Publishing.

NCCN Guidelines Version 2.2022 Comprehensive Neuroendocrine and Adrenal Tumors **Network**[®]

NCCN Guidelines Index **Table of Contents** Discussion

American Joint Committee on Cancer (AJCC)

National

Cancer

NCCN

TNM Staging System for Adrenal – Neuroendocrine Tumors [Pheochromocytoma and paraganglioma] (8th ed., 2017)

<i>Table 13.</i> Definitions for T, N, M <u>Adrenal</u>		<i>Table 14.</i> AJCC Prognostic Stage Groups Pheochromocytoma/Sympathetic Paragang				
т	Primary Tumor		т	Ν	М	
ТΧ	Primary tumor cannot be assessed	Stage I	T1	N0	M0	
T1	PH <5 cm in greatest dimension, no extra-adrenal invasion	Stage II	T2	N0	M0	
T2	PH ≥5 cm or PG-sympathetic of any size, no extra-adrenal invasion	Stage III	T1	N1	M0	
Т3	Tumor of any size with local invasion into surrounding tissues (e.g., liver, pancreas, spleen, kidneys)		T2	N1	M0	
PG S PG P	vithin adrenal gland Sympathetic: functional Parasympathetic: nonfunctional, usually in the head and neck region Parasympathetic paraganglioma are not staged because they are largely benign.	Stage IV	T3 Any T	Any N Any N	M0 M1	
Ν	Regional Lymph Nodes					

- NX Regional lymph nodes cannot be assessed
- No regional lymph node metastasis N0
- Regional lymph node metastasis N1

Μ **Distant Metastasis**

- **M**0 No distant metastasis
- M1 Distant metastasis
 - Distant metastasis to only bone M1a
 - M1b Distant metastasis to only distant lymph nodes/liver or lung
 - M1c Distant metastasis to bone plus multiple other sites

ioma

Used with permission of the American College of Surgeons, Chicago, Illinois. The original source for this information is the AJCC Cancer Staging Manual, Eighth Edition (2017) published by Springer International Publishing.

NCCN Guidelines Version 2.2022 Comprehensive Neuroendocrine and Adrenal Tumors

American Joint Committee on Cancer (AJCC) TNM Staging System for Adrenal Cortical Carcinoma (8th ed., 2017)

<i>Table 15.</i> Definitions for T, N, M <u>Adrenal Cortical Carcinoma</u>		Table 16. AJCC Prognostic Stage Groups			
			т	Ν	М
Т	Primary Tumor	Stage I	T1	N0	M0
ТΧ	Primary tumor cannot be assessed	Stage II	T2	N0	MO
Т0	No evidence of primary tumor	Stage III	T1	N1	MO
T1	Tumor ≤5 cm in greatest dimension, no extra-adrenal invasion	-	T2	N1	MO
T2	Tumor >5 cm, no extra-adrenal invasion		Т3	Any N	MO
Т3	Tumor of any size with local invasion but not invading adjacent organs		T4	Any N	MO
Т4	Tumor of any size that invades adjacent organs (kidney, diaphragm, pancreas, spleen, or liver) or large blood vessels (renal vein or vena cava)	Stage IV	Any T	Any N	M1

Regional Lymph Nodes Ν

National

Cancer

Network[®]

NCCN

Regional lymph nodes cannot be assessed NX

No regional lymph node metastasis N0

Metastasis in regional lymph node(s) N1

Distant Metastasis Μ

- No distant metastasis MO
- M1 Distant metastasis

G **Histologic Grade**

- Low grade (≤20 mitoses per 50 HPF) LG
- High grade (>20 mitosis per 50 HPF); TP53 or CTNNB mutation HG

Continued

Used with permission of the American College of Surgeons, Chicago, Illinois. The original source for this information is the AJCC Cancer Staging Manual, Eighth Edition (2017) published by Springer International Publishing.

NCCN Guidelines Version 2.2022 Comprehensive Neuroendocrine and Adrenal Tumors

NCCN Guidelines Index **Table of Contents** Discussion

American Joint Committee on Cancer (AJCC)

TNM Staging System for Lung (8th ed., 2017) [carcinomas of the lung, including non-small cell and small cell carcinomas, and bronchopulmonary carcinoid tumors].

Table 17. Definitions for T, N, M

National

Cancer

Network[®]

Lung

NCCN

- Т **Primary Tumor**
- ТΧ Primary tumor cannot be assessed, or tumor proven by the presence of malignant cells in sputum or bronchial washings but not visualized by imaging or bronchoscopy
- **T0** No evidence of primary tumor
- Carcinoma in situ Tis Squamous cell carcinoma in situ (SCIS) Adenocarcinoma in situ (AIS): adenocarcinoma with pure lepidic pattern, ≤3 cm in greatest dimension
- Tumor ≤3 cm in greatest dimension, surrounded by lung or visceral pleura, without bronchoscopic evidence of invasion more proximal than **T1** the lobar bronchus (i.e., not in the main bronchus)
- Minimally invasive adenocarcinoma: adenocarcinoma (<3 cm in greatest dimension) with a predominantly lepidic pattern and <5 mm invasion T1mi in greatest dimension
- T1a Tumor ≤1 cm in greatest dimension. A superficial, spreading tumor of any size whose invasive component is limited to the bronchial wall and may extend proximal to the main bronchus also is classified as T1a, but these tumors are uncommon.
- T1b Tumor >1 cm but \leq 2 cm in greatest dimension
- Tumor >2 cm but ≤3 cm in greatest dimension T1c
- **T2**
- Tumor >3 cm but ≤5 cm or having any of the following features: Involves the main bronchus regardless of distance to the carina, but without involvement of the carina
 - Invades visceral pleura (PL1 or PL2)
 - Associated with atelectasis or obstructive pneumonitis that extends to the hilar region, involving part or all of the lung T2 tumors with these features are classified as T2a if ≤ 4 cm or if the size cannot be determined and T2b if ≥ 4 cm but ≤ 5 cm.
 - T2a Tumor >3 cm but \leq 4 cm in greatest dimension
 - T2b Tumor >4 cm but ≤5 cm in greatest dimension
- **T**3 Tumor >5 cm but ≤7 cm in greatest dimension or directly invading any of the following: parietal pleural (PL3), chest wall (including superior sulcus tumors), phrenic nerve, parietal pericardium; or separate tumor nodule(s) in the same lobe as the primary
- Tumor >7 cm or tumor of any size invading one or more of the following: diaphragm, mediastinum, heart, great vessels, trachea, recurrent **T4** laryngeal nerve, esophagus, vertebral body, or carina; separate tumor nodule(s) in an ipsilateral lobe different from that of the primary

Continued

Used with permission of the American College of Surgeons, Chicago, Illinois. The original source for this information is the AJCC Cancer Staging Manual, Eighth Edition (2017) published by Springer International Publishing.

Comprehensive NCCN Guidelines Version 2.2022 **Neuroendocrine and Adrenal Tumors**

NCCN Guidelines Index **Table of Contents** Discussion

American Joint Committee on Cancer (AJCC)

National

Cancer

Network[®]

NCCN

TNM Staging System for Lung (8th ed., 2017) [carcinomas of the lung, including non-small cell and small cell carcinomas, and bronchopulmonary carcinoid tumors].

Table	<i>17.</i> Definitions for T, N, M (continued)	Table 18. AJCC Prognostic Stage Groups				
Lung			Т	Ν	М	
Ν	Regional Lymph Nodes	Occult Carcinoma	ТХ	N0	M0	
NX	Regional lymph nodes cannot be assessed	Stage 0	Tis	N0	M0	
N0	No regional lymph node metastasis	Stage IA1	T1mi, T1a	N0	MO	
N1	Metastasis in ipsilateral peribronchial and/or ipsilateral hilar lymph nodes	Stage IA2	T1b	N0	M0	
NO	and intrapulmonary nodes, including involvement by direct extension	Stage IA3 Stage IB	T1c	N0	M0	
N2 N3	Metastasis in ipsilateral mediastinal and/or subcarinal lymph node(s)		T2a	N0	M0	
	Metastasis in contralateral mediastinal, contralateral hilar, ipsilateral or contralateral scalene, or supraclavicular lymph node(s)	Stage IIA	T2b	N0	MO	
		Stage IIB	T1a, T1b, T1c	N1	M0	
Μ	Distant Metastasis		T2a, T2b	N1	MO	
MO	No distant metastasis		Т3	N0	MO	
M1	Distant metastasis	Stage IIIA	T1a, T1b, T1c	N2	M0	
M1	1a Separate tumor nodule(s) in a contralateral lobe; tumor with pleural or pericardial nodules or malignant pleural or pericardial effusion. Most pleural (pericardial) effusions with lung cancer are a result of the		T2a, T2b	N2	M0	
			Т3	N1	M0	
	tumor. In a few patients, however, multiple microscopic examinations		T4	N0, N1	M0	
	of pleural (pericardial) fluid are negative for tumor, and the fluid Stage is nonbloody and not an exudate. If these elements and clinical	Stage IIIB	T1a, T1b, T1c	N3	M0	
	judgment dictate that the effusion is not related to the tumor, the		T2a, T2b	N3	MO	
	effusion should be excluded as a staging descriptor.		Т3	N2	M0	
M1	b Single extrathoracic metastasis in a single organ (including		T4	N2	MO	
5.4.4	involvement of a single nonregional node)	Stage IIIC	Т3	N3	MO	
M1	 Multiple extrathoracic metastases in a single organ or in multiple organs 		T4	N3	MO	
		Stage IVA	Any T	Any N	M1a	
			Any T	Any N	M1b	
		Stage IVB	Any T	Any N	M1c	

Continued

Used with permission of the American College of Surgeons, Chicago, Illinois. The original source for this information is the AJCC Cancer Staging Manual, Eighth Edition (2017) published by Springer International Publishing.

NCCN Guidelines Version 2.2022 Comprehensive Neuroendocrine and Adrenal Tumors

NCCN Guidelines Index **Table of Contents** Discussion

American Joint Committee on Cancer (AJCC)

National

Cancer

Network[®]

NCCN

TNM Staging System for Thymus (8th ed., 2017) [including thymoma, thymic carcinoma, thymic neuroendocrine tumors, combined thymic carcinoma]

T*,**	Primary Tumor	Μ	Distant Metastasis			
ТХ	Primary tumor cannot be assessed	M0	No pleural, pericardial, or distant			
Т0	No evidence of primary tumor		metastasis			
T1	Tumor encapsulated or extending into the mediastinal fat; may involve the mediastinal pleura	M1 M1a	Pleural, pericardial, or distant metasta Separate pleural or pericardial nodule			
T1a	T1a Tumor with no mediastinal pleura involvement		Pulmonary intraparenchymal nodule or			
T1b	Tumor with direct invasion of mediastinal pleura		distant organ metastasis		asis	
T2	Tumor with direct invasion of the pericardium (either partial or full thickness)					
Т3	Tumor with direct invasion into any of the following: lung, brachiocephalic vein, superior vena cava, phrenic nerve, chest wall, or extrapericardial pulmonary artery or	Table 20	20. AJCC Prognostic Stage Groups			
	veins		т	Ν	Μ	
T4	Tumor with invasion into any of the following: aorta (ascending, arch, or descending), arch vessels, intrapericardial pulmonary artery, myocardium, trachea, esophagus	Stage I	T1a, b	N0	M0	
		Stage II	T2	N0	MO	
NI* D			IA T3	N0	M0	
	egional Lymph Nodes	Stage II	IB T4	N0	MO	
	egional lymph nodes cannot be assessed	Stage IV	/A Any T	N1	MO	
	o regional lymph node metastasis		Any T	N0, N1	M1a	
	V1 Metastasis in anterior (perithymic) lymph nodes		/B Any T	N2	M0, M1a	
N2 Ⅳ	letastasis in deep intrathoracic or cervical lymph nodes	-	Any T	Any N	M1b	

*Involvement must be microscopically confirmed in pathological staging, if possible.

**T categories are defined by "levels" of invasion; they reflect the highest degree of invasion regardless of

how many other (lower-level) structures are invaded. T1, level 1 structures: thymus, anterior mediastinal fat,

mediastinal pleura; T2, level 2 structures: pericardium; T3, level 3 structures: lung, brachiocephalic vein,

superior vena cava, phrenic nerve, chest wall, hilar pulmonary vessels; T4, level 4 structures: aorta

(ascending, arch, or descending), arch vessels, intrapericardial pulmonary artery, myocardium, trachea, esophagus.

Continued

Used with permission of the American College of Surgeons, Chicago, Illinois. The original source for this information is the AJCC Cancer Staging Manual, Eighth Edition (2017) published by Springer International Publishing.

NCCN Guidelines Version 2.2022 Comprehensive **Neuroendocrine and Adrenal Tumors**

NCCN Guidelines Index **Table of Contents** Discussion

American Joint Committee on Cancer (AJCC)

TNM Staging System for Ampulla of Vater (8th ed., 2017) [applies to all primary carcinomas that arise in the ampulla or on the duodenal papilla, including high-grade neuroendocrine carcinomas such as small cell carcinoma and large cell neuroendocrine carcinoma]

Table 21. Definitions for T, N, M

National

Cancer

Network[®]

NCCN

Ampulla of Vater (high-grade neuroendocrine carcinoma)

Primary Tumor	M D	istant Metas	tasis	
Primary tumor cannot be assessed	M0 No distant metastasis			
No evidence of primary tumor	M1 D	M1 Distant metastasis		
Carcinoma <i>in situ</i>				
Tumor limited to ampulla of Vater or sphincter of Oddi or tumor invades beyond the sphincter of Oddi (perisphincteric invasion) and/or into the duodenal submucosa	Table 22. A	JCC Progno T	ostic Stag N	e Groups M
Tumor limited to ampulla of Vater or sphincter of Oddi	Stage 0	TiS	N0	M0
Tumor invades beyond the sphincter of Oddi (perisphincteric invasion) and/or into the duodenal submucosa	Stage IA	T1a	N0	M0
Tumor invades into the muscularis propria of the duodenum	Stage IB	T1b, T2	N0	M0
Tumor directly invades the pancreas (up to 0.5 cm) or tumor extends more than 0.5 cm into the pancreas, or extends into peripancreatic or periduodenal tissue or duodenal serosa without involvement of the celiac axis or superior mesenteric artery	Stage IIA	T3a	N0	M0
	Stage IIB	T3b	N0	M0
Tumor directly invades pancreas (up to 0.5 cm)	Stage IIIA	T1a, T1b,	N1	M0
Tumor extends more than 0.5 cm into the pancreas, or extends into peripancreatic tissue or periduodenal tissue or duodenal serosa without involvement of the celiac		T2, T3a, T3b		
axis or superior mesenteric artery	Stage IIIB	T4	Any N	M0
Tumor involves the celiac axis, superior mesenteric artery, and/or common hepatic		Any T	N2	M0
artery, irrespective of size	Stage IV	Any T	Any N	M1
Regional Lymph Nodes				
Regional lymph nodes cannot be assessed				
lo regional lymph node metastasis				
	Primary tumor cannot be assessed No evidence of primary tumor Carcinoma <i>in situ</i> Tumor limited to ampulla of Vater or sphincter of Oddi or tumor invades beyond the sphincter of Oddi (perisphincteric invasion) and/or into the duodenal submucosa Tumor limited to ampulla of Vater or sphincter of Oddi Tumor invades beyond the sphincter of Oddi (perisphincteric invasion) and/or into the duodenal submucosa Tumor invades into the muscularis propria of the duodenum Tumor directly invades the pancreas (up to 0.5 cm) or tumor extends more than 0.5 cm into the pancreas, or extends into peripancreatic or periduodenal tissue or duodenal serosa without involvement of the celiac axis or superior mesenteric artery Tumor directly invades pancreas (up to 0.5 cm) Tumor extends more than 0.5 cm into the pancreas, or extends into peripancreatic tissue or periduodenal tissue or duodenal serosa without involvement of the celiac axis or superior mesenteric artery Tumor involves the celiac axis, superior mesenteric artery, and/or common hepatic artery, irrespective of size Regional Lymph Nodes Regional lymph nodes cannot be assessed	Primary tumor cannot be assessedM0NNo evidence of primary tumorM1DCarcinoma <i>in situ</i> Table 22. ATumor limited to ampulla of Vater or sphincter of Oddi or tumor invades beyond the sphincter of Oddi (perisphincteric invasion) and/or into the duodenal submucosaTable 22. ATumor limited to ampulla of Vater or sphincter of Oddi Tumor invades beyond the sphincter of Oddi (perisphincteric invasion) and/or into the duodenal submucosaStage 0Tumor invades beyond the sphincter of Oddi (perisphincteric invasion) and/or into the duodenal submucosaStage 18Tumor invades into the muscularis propria of the duodenumStage IIBTumor directly invades the pancreas (up to 0.5 cm) or tumor extends more than 0.5 cm into the pancreas, or extends into peripancreatic or periduodenal tissue or duodenal serosa without involvement of the celiac axis or superior mesenteric artery Tumor directly invades pancreas (up to 0.5 cm)Stage IIBTumor involves the celiac axis, superior mesenteric artery, and/or common hepatic artery, irrespective of sizeStage IIBStage IIVStage IIIBRegional Lymph Nodes Regional lymph nodes cannot be assessedStage Stage IV	Primary tumor cannot be assessed No evidence of primary tumor Carcinoma <i>in situ</i> M0No distant meta M1Tumor limited to ampulla of Vater or sphincter of Oddi or tumor invades beyond the sphincter of Oddi (perisphincteric invasion) and/or into the duodenal submucosaTable 22. AJCC Progno Table 22. AJCC Progno Stage IATumor limited to ampulla of Vater or sphincter of Oddi tumor invades beyond the sphincter of Oddi (perisphincteric invasion) and/or into the duodenal submucosaStage 0TiSTumor invades into the muscularis propria of the duodenum O.5 cm into the pancreas, or extends into peripancreatic or periduodenal tissue or duodenal serosa without involvement of the celiac axis or superior mesenteric artery Tumor involves the celiac axis, superior mesenteric artery, and/or common hepatic artery, irrespective of sizeStage IIIBT1aTegional Lymph Nodes Regional lymph nodes cannot be assessedAny T	Primary tumor cannot be assessed No evidence of primary tumor Carcinoma <i>in situ</i> M0No distant metastasis M1Distant metastasis M1M0Tumor limited to ampulla of Vater or sphincter of Oddi or tumor invades beyond the sphincter of Oddi (perisphincteric invasion) and/or into the duodenal submucosa Tumor limited to ampulla of Vater or sphincter of Oddi Tumor invades beyond the sphincter of Oddi (perisphincteric invasion) and/or into the duodenal submucosaTable 22. AJCC Prognostic StagTumor limited to ampulla of Vater or sphincter of Oddi Tumor invades beyond the sphincter of Oddi (perisphincteric invasion) and/or into the duodenal submucosaTable 22. AJCC Prognostic StagTumor invades beyond the sphincter of Oddi (perisphincteric invasion) and/or into the duodenal submucosaTable 22. AJCC Prognostic StagTumor invades into the muscularis propria of the duodenum Tumor directly invades the pancreas (up to 0.5 cm) or tumor extends more than 0.5 cm into the pancreas, or extends into peripancreatic tassue or periduodenal tissue or duodenal serosa without involvement of the celiac axis or superior mesenteric artery Tumor involves the celiac axis, superior mesenteric artery, and/or common hepatic artery, irrespective of sizeTalAny TN0Stage IIBT4Any N Any TN2Stage IVAny TN2Stage IVAny TAny N

- Metastasis to one to three regional lymph nodes N1
- N2 Metastasis to four or more regional lymph nodes

Used with permission of the American College of Surgeons, Chicago, Illinois. The original source for this information is the AJCC Cancer Staging Manual, Eighth Edition (2017) published by Springer International Publishing.

Comprehensive NCCN Guidelines Version 2.2022 **Neuroendocrine and Adrenal Tumors**

NCCN Categories of Evidence and Consensus					
Category 1	Based upon high-level evidence, there is uniform NCCN consensus that the intervention is appropriate.				
Category 2A	Based upon lower-level evidence, there is uniform NCCN consensus that the intervention is appropriate.				
Category 2B	Based upon lower-level evidence, there is NCCN consensus that the intervention is appropriate.				
Category 3	Based upon any level of evidence, there is major NCCN disagreement that the intervention is appropriate.				

All recommendations are category 2A unless otherwise indicated.

NCCN Categories of Preference				
Preferred intervention	Interventions that are based on superior efficacy, safety, and evidence; and, when appropriate, affordability.			
Other recommended intervention	Other interventions that may be somewhat less efficacious, more toxic, or based on less mature data; or significantly less affordable for similar outcomes.			
Useful in certain circumstances	Other interventions that may be used for selected patient populations (defined with recommendation).			

All recommendations are considered appropriate.

National

Cancer

Network[®]

NCCN

National Comprehensive NCCN Guidelines Version 2.2022 Cancer Network[®] Neuroendocrine and Adrenal Tumors

Discussion This discussion section corresponds to the NCCN Guidelines for Neuroendocrine and Adrenal Tumors. Last updated: December 14th, 2021.

Table of Contents

NCCN

Overview	MS-2 Pheochromocytomas/Paragangliomas	MS-36
Literature Search Criteria and Guidelines Update Methodology.	MS-2 Multiple Endocrine Neoplasia	MS-40
Histologic Classification and Staging of Neuroendocrine and Adrenal Tumors		
Histologic Classification		
Staging	Future Trial Design	
Pathologic Reporting	References MS-5	MS-48
Other Potential Prognostic Markers	MS-5	
Principles of Genetic Risk Assessment and Counseling	ns-5110 In	
Sporadic Neuroendocrine Tumors	MS-6	
Neuroendocrine Tumors of the Gastrointestinal Tract (Well- Differentiated Grade 1/2), Lung, and Thymus	MS-6 TESS	
Neuroendocrine Tumors of the Pancreas (Well-Differentiated Gra 1/2)N		
Neuroendocrine Tumors of Unknown Primary	S-28	
Well-Differentiated Grade 3 Neuroendocrine Tumors	S-28	
Poorly Differentiated Neuroendocrine Carcinomas/Large or Small Carcinomas or Unknown Primary		
Adrenal Gland Tumors	S-32	

Overview

NCCN

Neuroendocrine tumors (NETs) are thought to arise from cells throughout the diffuse endocrine system. They comprise a broad family of tumors, the most common of which are in the gastrointestinal (GI) tract, lungs and bronchi [so-called bronchopulmonary], thymus, and pancreas. Sites of origin within the GI tract include the stomach, small intestine, appendix, and rectum.^{1,2} Other NETs include those arising in the parathyroid, thyroid, adrenal, and pituitary glands.

An analysis of the SEER database estimated that the incidence of NETs in the United States was 6.98 cases per 100,000 people in the year 2012.² This analysis suggested that the incidence of NETs is increasing, and that the prevalence of individuals with NETs in the United States may exceed 170,000. Other independent analyses of the SEER database also found that the incidence of GI NETs increased from 1975 to 2008.^{3,4} The reasons for this increase are unclear, although it seems likely that improved diagnosis and classification is one factor.⁵

Most NETs seem to be sporadic and risk factors for sporadic NETs are poorly understood. NETs may also arise in the context of inherited genetic syndromes, including multiple endocrine neoplasia types 1 (MEN1), 2 (MEN2), and 4 (MEN4), and succinate dehydrogenase (SDHx) mutations. NETs have also been associated with other conditions, including von Hippel-Lindau (VHL) disease, tuberous sclerosis complex, and neurofibromatosis.^{6,7} MEN1, associated with mutations in the *menin* gene, is characterized by multiple tumors of the parathyroid, pituitary, and pancreatic glands.⁸ MEN2, associated with mutations in the *RET* protooncogene, is characterized by the development of medullary thyroid cancer, pheochromocytoma (often bilateral), and hyperparathyroidism.⁹ NETs have also been associated with other conditions, including VHL disease, tuberous sclerosis complex, and neurofibromatosis.^{6,7}

Patients with NETs can have symptoms attributable to hormonal hypersecretion. These symptoms include intermittent flushing and diarrhea in patients with GI NETs,¹⁰ bronchospasm and wheezing in lung NETs,¹⁰ hypertension in patients with pheochromocytoma or paraganglioma,¹¹ and symptoms attributable to secretion of insulin, glucagon, gastrin, and other peptides in patients with pancreatic NETs.¹² Patients with hormonal symptoms are considered to have "functional" tumors, and those without symptoms are considered to have "nonfunctional" tumors.

Appropriate diagnosis and treatment of NETs often involves collaboration between specialists in multiple disciplines, using specific biochemical, radiologic, and surgical methods. Specialists include pathologists, endocrinologists, radiologists (including nuclear medicine specialists), and medical, radiation, and surgical oncologists.

These guidelines discuss the diagnosis and management of both sporadic and hereditary neuroendocrine and adrenal tumors and are intended to assist with clinical decision-making. Most of the guideline sections pertain to well-differentiated, low- to intermediate-grade tumors, although welldifferentiated high-grade tumors and poorly differentiated/ large or small cell carcinomas are also addressed (see *Poorly Differentiated Neuroendocrine Carcinomas/Large or Small Cell Carcinomas or Unknown Primary*, below). Medical practitioners should note that unusual patient scenarios (presenting in <5% of patients) are not specifically discussed in these guidelines.

Literature Search Criteria and Guidelines Update Methodology

Prior to the update of this version of the NCCN Guidelines for Neuroendocrine Tumors, an electronic search of the PubMed database was performed to obtain key literature published in the field since the previous Guidelines update, using the following search terms:

National Comprehensive NCCN Guidelines Version 2.2022 Cancer Network[®] Neuroendocrine and Adrenal Tumors

neuroendocrine tumor OR adrenal cancer OR carcinoid OR pheochromocytoma OR paraganglioma OR Multiple Endocrine Neoplasia. The PubMed database was chosen as it remains the most widely used resource for medical literature and indexes peer-reviewed biomedical literature.¹³

NCCN

The search results were narrowed by selecting studies in humans published in English. Results were confined to the following article types: Clinical Trial, Phase II; Clinical Trial, Phase III; Practice Guideline; Randomized Controlled Trial; Meta-Analysis; Systematic Reviews; and Validation Studies.

The data from key PubMed articles as well as articles from additional sources deemed as relevant to these guidelines as discussed by the panel during the Guidelines update have been included in this version of the Discussion section. Recommendations for which high-level evidence is lacking are based on the panel's review of lower-level evidence and expert opinion.

NCCN recommendations have been developed to be inclusive of individuals of all sexual and gender identities to the greatest extent possible. When citing published studies and recommendations from other organizations, the terms used (eg, *male*, *female*) reflect the cited sources.

The complete details of the development and update of the NCCN Guidelines are available at <u>www.NCCN.org</u>.

Histologic Classification and Staging of Neuroendocrine and Adrenal Tumors

NETs are generally subclassified by site of origin, stage, and histologic characteristics.

Histologic Classification

Neuroendocrine neoplasms (NENs) are divided into NETs and neuroendocrine carcinomas (NECs). The 2019 WHO classification of NENs includes significant updates.¹⁴ Previously, the GI NENs and the pancreatic NENs were classified separately; now they share a common classification scheme.^{14,15} NETs are well-differentiated while NECs are poorly differentiated neoplasms. Well differentiated NETs are further classified into 3 categories: low-grade (G1); intermediate-grade (G2); highgrade (G3). All poorly differentiated NECs are G3 but not all G3 NENs are poorly differentiated. Some tumors can have mixed, both well and poorly differentiated histology and are termed as mixed neuroendocrine-nonneuroendocrine neoplasms (MiNENs).

Tumor differentiation and tumor grade often correlate with mitotic count and Ki-67 proliferation index. In fact, most commonly used histologic classification schemes, including the European Neuroendocrine Tumor Society (ENETS), World Health Organization (WHO) systems, and the International Agency for Research on Cancer, incorporate mitotic rate and Ki-67 index.^{12,15-19} Numerous studies have confirmed that increased mitotic rate and high Ki-67 index are associated with a more aggressive clinical course and worse prognosis.²⁰⁻²³ In GI and pancreatic NETs, welldifferentiated, low-grade tumors have a mitotic count of less than 2/10 high-power field (HPF) and/or a Ki-67 index of less than 3%. Welldifferentiated, intermediate-grade tumors have a mitotic count of 2 to 20/10 HPF and/or a Ki-67 index of 3% to 20%. In high-grade welldifferentiated tumors, the mitotic count exceeds 20/10 HPF and/or the Ki-67 index exceeds 20%.

Grade is generally defined by mitotic count and/or Ki-67 index, whichever is higher. If both mitotic rate and Ki-67 index are used and these are discordant, it is currently recommended that the higher grade be used to assign classification.²⁴⁻²⁶ Ki-67 immunohistochemistry should be analyzed

and/or counted in the areas of highest activity referred to as "hot spots". A key recommendation is that tumor differentiation, mitotic rate, and Ki-67 index should all be included in the pathology report. Doing so allows the treating physician to factor these data into the clinical picture to make appropriate treatment decisions in GI and pancreatic NENs. The current grading of lung NENs does not rely on Ki-67.²⁷

NCCN

The classification of lung and thymus NETs varies from that of gastroenteropancreatic NETs in some classification systems, and in particular does not include Ki-67 and includes the assessment of necrosis. Well-differentiated NETs of the lung and thymus are considered typical (low-grade, <2 mitoses/10 HPF and no necrosis) or atypical (intermediate grade, 2–10 mitosis/10 HPF and/or foci of necrosis), using histologic criteria.²⁸

High-grade, poorly differentiated lung and thymus NECs are of either small cell or large cell cytology, with greater than 10 mitoses/10 HPF and extensive foci of necrosis.^{26,29-31}

Considerable debate remains as to the most appropriate Ki-67 proliferative threshold for the determination of tumor grade and consequent treatment decisions.^{32,33} A retrospective database review of 252 patients with high-grade GI NEC suggested that platinum-based chemotherapy is most active in those with a Ki-67 index of greater than or equal to 55%.³⁴ These results suggest that a higher Ki-67 cutoff than is currently recommended may be more appropriate to classify tumors as high grade. Conversely, for low-grade tumors, some studies have suggested that the currently accepted cutoff may be too low. An analysis of data from 274 patients with pancreatic NETs found that a 5% Ki-67 cutoff (rather than 2%) was the optimal prognostic indicator.³⁵ A comparable analysis based on 691 patients with jejunal-ileocecal NETs similarly found that a threshold of 5 mitoses/10 HPF provided better prognostic information than one of 2 mitoses/10 HPF.³⁶

Staging

NETs are staged according to the AJCC tumor (T), node (N), metastasis (M) staging system. The AJCC introduced its first TNM staging system for the classification of NETs in its 7th edition of the AJCC Cancer Staging Manual.³⁷ The T and N definitions and other staging definitions were revised in the 8th edition of the AJCC Cancer Staging Manual. ³⁸ The 8th edition also added the first staging system for thymic tumors and adrenal NETs (including staging for pheochromocytoma and paraganglioma).³⁸ NETs of the stomach, duodenum/ampulla, jejunum/ileum, appendix, colon/rectum, and pancreas have separate staging systems. The association of tumor stage with prognosis has been confirmed in analyses of the SEER database and the National Cancer Database.³⁹⁻⁴⁵ An analysis of 691 patients with jejunal-ileocecal NETs treated at the Moffitt Cancer Center between 2000 and 2010 revealed 5-year survival rates of 100%, 100%, 91%, and 72% for stages I through IV, respectively, further validating the TNM staging system.³⁶ Of note, however, this analysis also suggested that, unlike other malignancies, primary tumor size and depth of invasion had little bearing on survival in early-stage disease.³³ Similar results were reported in a separate analysis of 6792 small intestine NETs in the SEER database, which found that outcomes were similar for patients with T1 and T2 tumors.⁴⁶ These results have been supported in additional analyses, confirming that the presence of lymph node and distant metastases have the strongest effect on survival.^{47,48}

NETs of the lungs and bronchi are staged in the same manner as more common lung carcinomas. As in lung carcinoma, more advanced tumor stage for NETs of the lungs and bronchi is associated with worse prognosis.^{37,38}

The TNM staging system for the classification of pancreatic NETs in the 8th edition of the AJCC Cancer Staging Manual is separate from exocrine pancreatic carcinoma.^{37,38} The primary tumor (T) is differentiated based on

size and involvement of major vessels or other organs (see *Staging* in the guidelines). A retrospective analysis of 425 patients with pancreatic NETs treated at the Moffitt Cancer Center between 1999 and 2010 validated the AJCC 2017 classification system, with 5-year overall survival (OS) rates of 92%, 84%, 81%, and 57% for stages I through IV, respectively (P < .001).⁴⁹ Although the trends of this analysis are consistent with population-based studies, the survival rates from this analysis were significantly higher than those seen in population-based studies.^{50,51} For example, in the SEER database analysis of pancreatic NETs, the 5-year survival rate for patients with metastatic disease was only 19.5%.⁵¹

Pathologic Reporting

NCCN

In addition to information on histologic classification and stage, the margin status (positive or negative) and the presence of vascular or perineural invasion should be included in the pathology report; some studies have suggested that these factors may also have prognostic significance.^{52,53}

Whether or not tumors are associated with symptoms of hormone hypersecretion ("functioning" or "non-functioning") is a clinical rather than histologic diagnosis. The presence of hormone-staining granules without a clinical syndrome does not make a tumor "functioning." Thus, functional status is usually not included in the pathology report.

Other Potential Prognostic Markers

Chromogranin A is a secreted protein that may be elevated in patients with NETs; elevated levels have been associated with poorer prognosis. In select cases, chromogranin A may have prognostic value but treatment decisions are not based solely on changes in chromogranin. The neuroendocrine neoplasms test (NETest) is a blood-based biomarker test that measures the expression level of multiple analytes.⁵⁴ It can help in the identification of small bowel, pancreas, and bronchopulmonary neuroendocrine neoplasms, as well as pheochromocytomas and

paragangliomas. In a validation study, the NETest demonstrated high sensitivity (>95%) in patients with well-differentiated, metastatic NETs.55 The molecular basis of NETs remains poorly understood, and additional molecular predictors of outcome remain investigational. One study found that overexpression of mammalian target of rapamycin (mTOR) or its downstream targets was associated with shorter OS in 195 neuroendocrine tissue samples (15% were located in the pancreas; 85% were GI carcinoids).⁵⁶ Small bowel carcinoid (neuroendocrine) tumors have been found to have recurrent mutations in the cyclin-dependent kinase inhibitor, CDKN1B (p27),⁵⁷ and loss of CDKN1B expression has been reported to be an adverse prognostic factor in gastroenteropancreatic NETs.⁵⁸ Circulating tumor cells (CTCs) have also been studied as possible prognostic markers, based on the idea that tumor cells in the blood would be indicative of more disseminated disease. Another study found that the presence of greater than or equal to 1 CTC in 7.5 mL of blood was independently associated with worse progressionfree survival (PFS) and OS in patients with varyingly pretreated metastatic NETs from various primary sites.⁵⁹

More research is required, however, before these and other new molecular assays are routinely used in the clinic. A multinational consensus meeting of experts concluded that, to date, no single currently available biomarker is sufficient as a diagnostic, prognostic, or predictive marker in patients with NETs.⁶⁰

Principles of Genetic Risk Assessment and Counseling

In the 2021 guidelines, the panel included a new principles of genetic risk assessment and counseling for hereditary endocrine neoplasias. This section outlines how to go about genetic counseling, provides an overview of clinical manifestations associated with these disorders, and advises the readers of resources that can be accessed for more information (eg, how to find a genetic counselor, see *Principles of Genetic Risk Assessment*

and Counseling in the algorithm). Recommendations are provided regarding pre-test counseling, considerations when determining the most appropriate testing strategy, post-test counseling, and criteria for genetic risk evaluation for hereditary endocrine neoplasia syndromes.

Genetic risk evaluation is recommended in patients with any of the following: 1) adrenocortical carcinoma (ACC); 2)

NCCN

paraganglioma/pheochromocytoma; 3) gastrinoma (duodenal/pancreatic or type 2 gastric NET); 4) multifocal pancreatic NETs; 5) parathyroid adenoma or primary hyperparathyroidism before age 30, multiple parathyroid adenomas, multigland hyperplasia (without obvious secondary causes), or recurrent primary hyperparathyroidism; 6) clinical suspicion for MEN2 due to the presence of medullary thyroid cancer or other combination of MEN2-related features; 7) a mutation identified on tumor genomic testing that has clinical implications if also identified in the germline (eg, tumor analysis shows a mutation in BRCA1/2 or mismatch repair (MMR) gene); 8) a close blood relative with a known pathogenic variant/likely pathogenic variant in a cancer susceptibility gene; 9) a firstdegree relative meeting one of the above criteria but not available for testing; and 10) clinical suspicion for MEN1 due to 2 or more of the following, or 1 of the following and a family history of 1 or more of the following: primary hyperparathyroidism, duodenal/pancreatic NET, pituitary adenoma, or foregut carcinoid (bronchial, thymic, or gastric). Genetic risk evaluation should be considered at any age in patients with duodenal/pancreatic NET.

Genetic syndromes covered in this section include hereditary paraganglioma/pheochromocytoma syndrome; MEN1, MEN2, and MEN4; neurofibromatosis type 1; tuberous sclerosis complex; and VHL syndrome. Some resources are also listed for hereditary cancer predisposition syndromes associated with ACCs such as Li-Fraumeni syndrome, Lynch syndrome, MEN1, and familial adenomatous polyposis (see *Principles of* *Genetic Risk Assessment and Counseling* in the algorithm). Additional screening recommendations are also provided for patients with hereditary paraganglioma/pheochromocytoma, MEN2, and VHL syndrome.

Sporadic Neuroendocrine Tumors

Neuroendocrine Tumors of the Gastrointestinal Tract (Well-Differentiated Grade 1/2), Lung, and Thymus

Approximately one-third of neuroendocrine (carcinoid) tumors arise in the lungs or thymus, and two-thirds arise in the GI tract. Sites of origin within the GI tract include the stomach, small intestine, appendix, and rectum.^{1,2} The prognosis for patients with NETs varies according to the stage at diagnosis, histologic classification, and primary site of the tumor (see *Histologic Classification and Staging of Neuroendocrine and Adrenal Tumors*, above).

NETs of the GI tract, lung, or thymus may secrete various hormones and vasoactive peptides. Bronchial and thymic NETs have been associated with adrenocorticotropic hormone (ACTH) production and are a cause of Cushing syndrome.^{61,62} NETs arising in the small intestine or appendix are more commonly associated with carcinoid syndrome, related to the secretion of serotonin, histamine, or tachykinins into the systemic circulation causing episodic flushing and diarrhea.⁶³ Approximately 50% to 66% of patients with carcinoid syndrome develop valvular cardiac complications consisting of tricuspid regurgitation and/or pulmonary stenosis.⁶⁴

The metabolic products released by intestinal NETs are rapidly destroyed by liver enzymes in the portal circulation. Thus, the classical syndrome, occurring in approximately 8% to 28% of patients with NETs,^{65,66} is not usually observed unless liver metastases or rarely retroperitoneal disease have occurred, in which case hepatic metastases release metabolic products directly into the systemic circulation via the hepatic veins.

These guidelines address seven major subtypes of NETs of the GI tract, lung, and thymus: 1) jejunal/ileal/colon, 2) duodenal, 3) appendix, 4) rectal, 5) gastric, 6) bronchopulmonary, and 7) thymus.

NCCN

Evaluation of Neuroendocrine Tumors of the Gastrointestinal Tract (Well-Differentiated Grade 1/2), Lung, and Thymus

Patients who present with suspected NETs of the GI tract, lung, or thymus should be evaluated with imaging studies to assess disease burden and possible primary location. Commonly used techniques include CT and MRI. NETs of the GI tract, lung, and thymus are highly vascular and can appear isodense with liver on conventional CT scan, depending on contrast phase. Multiphase CT or MRI scans with contrast should therefore be used for evaluation of liver metastasis. Chest CT scans with or without contrast are also recommended as appropriate to assess for lung metastases.

Because most NETs overexpress high-affinity receptors for somatostatin,^{63,67} a peptide hormone generated by the hypothalamus that blocks the release of growth hormones,68 somatostatin receptor (SSR)based imaging may be considered in the initial evaluation of patients with NETs. Such imaging can provide useful information on overall tumor burden and location; additionally, positive imaging confirms the presence of SSRs, which can have therapeutic implications. A major advance in imaging NETs came with the 2016 FDA approval of PET/CT imaging using the radiolabeled somatostatin analog gallium-68 (68Ga) DOTATATE. Several studies have shown the diagnostic utility, safety, specificity, and high sensitivity of 68Ga-DOTATATE PET/CT.⁶⁹⁻⁷³ A systematic review and meta-analysis of 22 studies determined that 68Ga-DOTATATE had a pooled sensitivity and specificity of 91% and 94%, respectively, for the initial diagnosis of NETs.⁷⁴ One study even showed that it was able to more correctly identify patients for peptide receptor radiotherapy than ¹¹¹indium-diethylenetriaminepentaacetic acid (¹¹¹In-DPTA) scintigraphy.⁷⁵ The 2018 Appropriate Use Criteria for Somatostatin Receptor PET

Imaging in NETs recommends the use of SSR PET over ¹¹¹In-DPTA scintigraphy.^{69-71,76} Unless otherwise indicated, the preferred SSR-based imaging in this discussion includes SSR-PET/CT or SSR-PET/MRI imaging using 68Ga-DOTATATE, 68Ga-DOTATOC, or 64Cu-DOTATATE. SSR scintigraphy using ¹¹¹In-octreotide (with SPECT/CT) is appropriate only if SSR-PET is not available. SSR-PET imaging is more sensitive than SSR scintigraphy for determining SSR status. Data are limited on whether long-acting SSR inhibition interferes with 68Ga-DOTATATE PET/CT scans, but one study⁷⁷ showed that timing does not make a difference.

Additional imaging recommendations vary by disease site and include colonoscopy, endoscopic ultrasound (EUS), and/or esophagogastroduodenoscopy (EGD) as appropriate for duodenal and gastric NETs; endorectal ultrasound for rectal NETs; and bronchoscopy and brain MRI, as appropriate for bronchopulmonary NETs.

Biochemical evaluation can also be helpful in the initial diagnostic evaluation, particularly in patients who have clinical symptoms that are suggestive of hormone hypersecretion. Evaluation of serotonin secretion, using a 24-hour urine or plasma collection for 5-hydroxyindoleacetic acid (5-HIAA), is generally recommended in patients with metastatic lung or GI NETs, particularly if carcinoid syndrome, manifested by symptoms of flushing and diarrhea, is suspected. Screening for hormones in asymptomatic individuals is not routinely recommended.

Chromogranin A is sometimes used as a biochemical marker in nonfunctioning tumors. Whereas one meta-analysis calculated the sensitivity and specificity of chromogranin A to be 73% and 95%, respectively, for diagnosis of NETs,⁷⁸ others have questioned its value. Chromogranin A is elevated in patients with renal or hepatic impairment and in patients receiving proton pump inhibitors (PPIs), and in general should not be relied upon in isolation as a diagnostic test. In 2021, the panel removed chromogranin A from the algorithm as it lacks specificity and test values

can fluctuate, which can lead to false-positive results. Unlike chromogranin A, the NETest scores are not impacted by the use of PPIs.⁵⁴ However, the panel did not include NETest in the algorithm as there are no randomized or phase II data for NETest. While these tests can be useful for select patients, test results alone should not be used to guide treatment decisions.

Genetic counseling and testing for inherited genetic syndromes should be considered. A workup for Cushing syndrome and carcinoid syndrome (discussed in *Evaluation and Treatment of Cushing Syndrome*, below) may also be indicated in cases of bronchopulmonary or thymic NETs if signs and symptoms of hypercortisolemia are suspected. Details of the evaluation and diagnosis of a patient with Cushing syndrome from a bronchial NET have been published.⁷⁹

Management of Locoregional Disease

NCCN

The management of locoregional NETs of the GI tract, lung, and thymus depends on tumor size, primary site, and the general condition of the patient. Resection is the primary treatment approach for most localized NETs of the GI tract, lung, and thymus. Although symptoms of hormone hypersecretion are more common in patients with metastatic disease, for patients with locoregional disease and symptoms of hormone hypersecretion, symptom control with octreotide or lanreotide is paramount. Octreotide and lanreotide also may be considered for tumor control in patients with locoregional disease who have SSR-positive imaging (see *Management of Locoregional Advanced and/or Distant Metastatic Gastrointestinal Tract (Well-Differentiated Grade 1/2), Neuroendocrine Tumors* or of the Bronchopulmonary or Thymic Neuroendocrine Tumors, below). Specific recommendations for management of NET subtypes are described herein.

Gastric Neuroendocrine Tumors

Three types of gastric NETs are recognized: type 1 (associated with chronic atrophic gastritis or high gastric pH); type 2 (associated with antrum-sparing type A Zollinger-Ellison syndrome); and type 3 (sporadic and unifocal)⁸⁰ Types 1 and 2 gastric NETs are both associated with hypergastrinemia; the major difference between them is that patients with type 1 gastric NETs generally have antrum-sparing atrophic gastritis with a loss of the usual negative feedback loop on the gastrin-producing cells of the antrum by acid, resulting in hypergastrinemia and excess stimulation of the endocrine cells of the fundus, and patients with type 2 gastric NETs have evidence of acid hypersecretion secondary to gastrinoma (Zollinger-Ellison syndrome).⁸⁰ Type 1 gastric NETs pursue an indolent course, with a rate of metastases of less than 5%. Evidence suggestive of type 1 disease includes a histologic diagnosis of atrophic gastritis on gastric biopsy, elevated gastric pH, vitamin B12 deficiency, and positive antiintrinsic factor antibodies (not all tests need to be done to make a diagnosis). For rare type 1 tumors that are greater than 2 cm, the workup should include multiphasic CT or MRI of the abdomen performed with contrast. Type 2 tumors are rare and occur in the setting of gastrinoma in which elevated gastrin levels produce gastric neuroendocrine hyperplasia and multifocal gastric NETs. A SEER-based analysis of 3523 patients with gastric neuroendocrine neoplasms found a 5-year OS rate of 53.7%.81

Endoscopic surveillance and endoscopic resection of prominent tumors is recommended for patients with locoregional type 1 gastric NETs every 2 to 3 years or as clinically indicated. For locoregional type 2 gastric NETs, the primary gastrinoma should, in general, be resected. If the primary tumor is not resected, endoscopic surveillance and endoscopic resection of prominent gastric NETs should be considered and/or octreotide or lanreotide can be given. Gastric acid hypersecretion should be managed with high-dose PPIs. Patients with non-metastatic gastric NETs and normal gastrin levels (type 3) often have more aggressive tumors and are

usually treated with radical resection of the tumor and regional lymphadenectomy. For early-stage, smaller tumors, endoscopic or wedge resection can be considered if there is no evidence of regional lymphadenopathy on EUS or other imaging.⁸² Endoscopic resection should be reserved for small (<1 cm), superficial, low-grade tumors.

Thymic Neuroendocrine Tumors

NCCN

The 5-year survival rate of thymic NETs is 62%.⁸³ Localized (stage I–II) and locoregional (stage III A/B) NETs in the thymus are generally treated with surgical resection without adjuvant therapy if they have been completely resected with negative margins. There are limited data on the utility of radiation with or without cytotoxic chemotherapy in patients with unresectable disease or in the setting of incomplete resection or positive margins.^{84,85} Observation may be considered for patients with incomplete resection and/or positive margins. Radiation therapy (RT) (category 3) is considered in select cases by some panel members to be an option for low-grade (typical carcinoid) tumors. If tumors are intermediate grade (atypical carcinoid), treatment with RT with or without systemic therapy should be considered given evidence that radiation and cytotoxic chemotherapy appear to have greater efficacy in tumors with higher mitotic and proliferative indices. For atypical carcinoid or intermediate disease, the data are extrapolated from small cell lung cancer recommendations. Cytotoxic chemotherapy options include cisplatin with etoposide or carboplatin with etoposide.

Bronchopulmonary Neuroendocrine Tumors

Neuroendocrine tumors are most commonly located in the lung or bronchus and account for 30.6% of NETs.⁸⁶ Surgery, including lobectomy or other anatomic resection and mediastinal node dissection or sampling, is recommended for patients with stage I, II, and IIIA bronchopulmonary tumors. If surgery is contraindicated, thermal ablation or stereotactic body RT (SBRT) is recommended. If surgery is feasible and the disease is in stage I, II, or low-grade IIIA, patients may be monitored under surveillance procedures as described (see *Surveillance of Resected Neuroendocrine Tumors of the Gastrointestinal Tract (Well-Differentiated Grade 1/2), Lung, and Thymus*, below). If the stage IIIA disease is intermediate grade, observation is an option. Cytotoxic chemotherapy (category 2B) may be considered and includes cisplatin with etoposide, carboplatin with etoposide, or temozolomide. There are limited data on the effectiveness of adjuvant therapy in this setting. Response rates in small studies with less than 40 patients with atypical NETs found a 19% to 22% response rate when patients were treated with any chemotherapy.⁸⁷⁻⁸⁹ Otherwise, efficacy has been extrapolated from small cell lung cancer trials.⁹⁰⁻⁹²

Management of Locoregional Disease, Bronchopulmonary or Thymic Neuroendocrine Tumors

If surgical resection is not medically feasible for patients with low-grade, stage IIIA/B/C bronchopulmonary disease or stage IIIA/B thymic disease, then observation (if asymptomatic) or systemic therapy are recommended. Systemic therapy options include octreotide or lanreotide, if the patient is SSR-positive and/or has hormonal symptoms, everolimus, temozolomide with or without capecitabine, and RT. If the stage IIIA/B/C bronchopulmonary disease or stage IIIA/B thymic disease in this setting is intermediate grade (atypical carcinoid), additional treatment options from those listed above include RT in the presence or absence of concurrent systemic therapy alone.^{87,88,93} Observation is also an option (if asymptomatic and non-progressive).

Neuroendocrine Tumors of the Duodenum, Small Intestine, and Colon For non-functioning, localized lesions arising in the duodenum, endoscopic resection is preferred if feasible. Transduodenal local excision with regional lymphadenectomy, and pancreatoduodenectomy are other options for primary treatment of non-metastatic duodenal NETs. If

endoscopic resection was performed, follow-up upper endoscopy (EGD) should be performed as appropriate.

For patients presenting with tumors in the jejunum, ileum, or colon, surgical resection(s) of the bowel with regional lymphadenectomy is recommended. The surgical procedure should include careful examination of the entire bowel, because multiple synchronous lesions may be present. In addition, the proximity to or involvement of the superior mesenteric artery and superior mesenteric vein should be assessed during surgery.

Appendiceal Neuroendocrine Tumors

NCCN

Most appendiceal NETs are identified incidentally, during appendectomy performed for appendicitis. Most appendiceal NETs have well-differentiated histology, and for most appendiceal tumors less than or equal to 2 cm, simple appendectomy is sufficient because metastases are uncommon.^{94,95}

However, some controversy exists regarding the management of appendiceal NETs measuring less than 2 cm with more aggressive histologic features. A population-based study analyzing the SEER database found evidence that lymph node metastases can develop in some patients with appendiceal NETs 2 cm or smaller.⁹⁶ Some NCCN Member Institutions thus consider more aggressive treatment for 1- to 2- cm tumors with poor prognostic features, such as lymphovascular or mesoappendiceal invasion or atypical histologic features. In a retrospective case series that included 79 patients with appendiceal carcinoid (neuroendocrine) tumors, small-vessel invasion was a risk factor for metastases in patients with tumors less than 2 cm.⁹⁷

Patients with tumors greater than 2 cm, an incomplete resection, or positive nodes/margins are at risk for locoregional or distant metastases. These patients should be staged with abdominal/pelvic CT or MRI scans with intravenous (IV) contrast. To make an unequivocal diagnosis, SSR-

based imaging may be considered if there are equivocal CT findings. If no distant disease is identified, a right hemicolectomy should be considered. Results from a systematic review and meta-analysis with 261 patients suggest that a right hemicolectomy was beneficial in appendiceal NETs greater than 2 cm.⁹⁸ Additionally, a small proportion of appendiceal NETs may also contain evidence of adenocarcinoma (ie, "adenocarcinoid" or "goblet cell carcinoid"). These tumors should be managed according to the NCCN Guidelines for Colon Cancer (available at <u>www.NCCN.org</u>).

Neuroendocrine Tumors of the Rectum

An analysis of the SEER database revealed that patients with NET tumors of the rectum had the best prognosis (HR, 1.87; 95% CI, 1.76-1.98).⁸⁶ The treatment of rectal lesions is based on the size of the primary tumor. For small (<1 cm) and incidental lesions, complete endoscopic resection with negative margins may be sufficient, but for resection with indeterminate margins and low grade (G1), endoscopy at 6 to 12 months by endoscopy is recommended to assess for residual disease. If endoscopy results determine residual disease or intermediate grade after endoscopy, or if the small incidental tumors have indeterminate margins and intermediate grade (G2), the pathway for all other rectal tumors should be followed. All other rectal lesions should be staged using rectal MRI or endorectal ultrasound. If the lesion is less than or equal to 2 cm or minimally invasive (T1), endoscopic or transanal excision is recommended. Given the higher risk of invasion with larger tumors, examination under anesthesia (EUA) and/or EUS before the procedure should be considered for tumors 1 to 2 cm in size. A retrospective review found that metastases were present in 66% of 87 patients with well-differentiated rectal NETs of 11 to 19 mm.⁹⁹

Tumors larger than 2 cm or that are node positive, those with invasion of the muscularis propria (T2–T4), or those associated with lymph node metastases should be treated with low anterior resection or, in rare cases, an abdominoperineal resection.¹⁰⁰

Surveillance of Resected Neuroendocrine Tumors of the Gastrointestinal Tract (Well-Differentiated Grade 1/2), Lung, and Thymus

Surveillance of bronchopulmonary and GI NETs should include complete patient history and physical (H&P) examination and a multiphasic CT or an MRI scan with contrast (usually abdominal with or without pelvis). For patients with primary lung and thymic tumors, chest CT scans with or without contrast are recommended. Surveillance imaging of the chest may also be considered if clinically indicated in patients with primary GI tumors. Most patients with NETs of the jejunum/ileum/colon; duodenum, rectum, and thymus; and type 3 gastric NETs with normal gastrin levels should be reevaluated 12 weeks to 12 months after resection (earlier if the patient is symptomatic). After 1-year post-resection, follow-up should occur every 12 to 24 months for up to 10 years post-resection. After 10 years, surveillance should be considered as clinically indicated. If initial scans are negative, the frequency of follow-up scans may decrease. For high-grade tumors, more frequent surveillance may be appropriate.

Relevant biochemical evaluations can also be performed based on preresection findings. Elevated levels of chromogranin A have been associated with recurrence.¹⁰¹⁻¹⁰³ In addition, an analysis of a large prospective database showed that chromogranin A levels elevated twice the normal limit or higher were associated with shorter survival times for patients with metastatic NETs (HR, 2.8; 95% CI, 1.9–4.0; P < .001).¹⁰⁴ Chromogranin A levels can be elevated in several concurrent medical conditions, including renal or hepatic insufficiency, and are also commonly elevated in the setting of concurrent PPIs. Several panelists therefore caution that rising chromogranin A levels in an asymptomatic patient with a tumor that looks stable on imaging does not necessarily indicate that a patient should be initiated on a new therapy.

5-HIAA, a metabolite of serotonin, in a 24-hour urine or plasma sample may also be considered as a biochemical marker in some cases, particularly in patients with metastatic small-intestinal NETs. A systematic review and meta-analysis revealed a predictive role of urinary 5-HIAA for mortality.¹⁰⁵ During monitoring of patients after treatment of a NET, decreasing levels of 5-HIAA indicate a response to treatment, whereas increasing or excessive concentration indicates that the treatment has not been successful. However, a patient with symptoms may still have a NET even if the concentration of 5-HIAA is normal. Diet and a variety of drugs can affect the 5-HIAA test. Therefore, patients should be advised not to eat avocados, bananas, cantaloupe, eggplant, pineapples, plums, tomatoes, hickory nuts/pecans, plantains, kiwi, dates, grapefruit, honeydew, or walnuts for 48 hours before the start of and during urine collection. Medications that can increase 5-HIAA include acetaminophen, ephedrine, diazepam, nicotine, glyceryl guaiacolate (an ingredient found in some cough medicines), and phenobarbital.

SSR-based imaging or 18F-fluorodeoxyglucose (FDG)-PET/CT scans (for high-grade tumors) are not routinely recommended for surveillance after definitive resection, but may be indicated to assess disease location and disease burden for comparison in cases of subsequent possible recurrence.

In specific cases, follow-up recommendations for patients with resected GI NETs differ from the above general recommendations. For rectal tumors smaller than 1 cm and negative margins, prognosis is excellent and no follow-up is usually required. Follow-up endoscopies with rectal MRI or endorectal ultrasound are recommended for rectal tumors that are between 1 and 2 cm, 6 and 12 months after primary therapy, and then as clinically indicated.

For appendiceal tumors 2 cm or smaller without aggressive features, no surveillance is indicated. Patients with small, well-differentiated appendiceal NETs are at very low risk for recurrence,¹⁰⁶⁻¹⁰⁸. However, because recurrences have rarely been reported even after resection of

small appendiceal tumors, any patients with symptoms of hormone hypersecretion should be more fully evaluated.

NCCN

For hypergastrinemic patients with type 1 gastric NETs, follow-up endoscopies are recommended every 2 to 3 years or as clinically indicated. For hypergastrinemic patients with type 2 gastric NETs, followup endoscopies should be considered. If clinically indicated, imaging studies should also be performed. Because gastrin levels remain persistently high in patients with atrophic gastritis, gastrin levels are generally uninformative in patients with type 1 gastric NETs. After baseline gastrin, the panel does not recommend following gastrin and chromogranin A levels for type 1 tumors.

Evaluation of Locoregional Advanced Disease and/or Distant Metastatic Gastrointestinal Tract (Well-Differentiated Grade 1/2), Bronchopulmonary, and Thymic Neuroendocrine Tumors

Baseline imaging recommendations for patients suspected to have distant metastatic disease include multiphase technique CT or MRL^{109,110} The most common sites of metastases from intestinal NETs include regional/mesenteric lymph nodes, liver, and bones. When evaluating locoregional advanced and/or metastatic NETs of the GI tract, lung, and thymus, or for suspected carcinoid syndrome, abdominal/pelvic multiphasic CT or MRI scans with IV contrast and chest CT scans with contrast are recommended. Chest CT scans may be performed with or without contrast when evaluating for metastases from primary tumors in other sites.

SSR-based imaging, if not already done, is recommended to assess the SSR status of locoregional advanced and/or metastatic NETs of the GI tract, lung, or thymus, if treatment with octreotide or lanreotide is being considered. Poorly differentiated bronchopulmonary or thymic tumors may have less avidity for 68Ga-DOTATATE PET/CT;¹¹¹ therefore, FDG-PET/CT or PET/MRI may be considered for NETs that are poorly differentiated or have atypical histology. If carcinoid syndrome is suspected, a cardiology consultation and echocardiogram are recommended to assess whether the patient has carcinoid heart disease, and SSR-based imaging may be considered to assess the SSR status of NETs.¹¹² The echocardiogram may include a comprehensive assessment of the right-sided and left-sided valves using two-dimensional, color-flow and continuous wave Doppler assessment, standard assessment of right and left heart size and function, and two-dimensional and color-flow assessment of the atrial septum with an agitated saline injection if left-sided valve disease is present.¹¹³ The comprehensive assessment of the right-sided and left-sided valves has three components: 1) tricuspid valve assessment using parasternal inflow, short axis, and apical 4-chamber views; 2) pulmonary valve assessment using parasternal outflow, short axis, and apical or subcoastal outflow views; and 3) left-sided valves using standard parasternal and apical views.

Twenty-four-hour urine or plasma 5-HIAA may also be considered, and then repeated over time to monitor subsequent disease progression. As previously mentioned, if carcinoid syndrome is suspected, evaluation of serotonin secretion, using a 24-hour urine or plasma collection for 5-HIAA, is recommended. Bronchial and thymic tumors may also be associated with hypersecretion of ACTH that causes the development of Cushing syndrome;¹¹⁴ therefore, if clinically indicated, patients should be screened for hypercortisolemia. If Cushing syndrome is suspected, see discussion below (see *Evaluation and Treatment of Cushing Syndrome*, below).

Management of Locoregional Advanced and/or Distant Metastatic Gastrointestinal Tract (Well-Differentiated Grade 1/2) Neuroendocrine Tumors

Somatostatin Analogs for Control of Symptoms and Tumor Growth Patients who have metastatic NETs and carcinoid syndrome should be treated with octreotide or lanreotide.¹¹⁵ The long-acting release (LAR)

formulation of octreotide is commonly used for the chronic management of symptoms in patients with carcinoid syndrome. Standard doses of octreotide LAR are 20 to 30 mg intramuscularly every 4 weeks. Dose and frequency may be further increased for symptom control as needed. Therapeutic levels are not achieved for 10 to 14 days after LAR injection. Octreotide (usually 150–250 mcg subcutaneously three times daily) can be added to octreotide LAR for rapid relief of symptoms or for breakthrough symptoms.¹¹⁶⁻¹¹⁸

NCCN

Lanreotide has a similar mechanism of action as octreotide, but is administered as a deep subcutaneous injection. Several studies have shown it to be effective at controlling symptoms of hormone secretion in patients with GI NETs, gastrinomas, or tumors secreting vasoactive intestinal polypeptide (VIPomas).¹¹⁹⁻¹²³ The multinational phase III ELECT trial randomized 115 patients with carcinoid syndrome who were either naïve to or responsive to octreotide to receive 120 mg of lanreotide or placebo and evaluated the number of days patients required use of rescue octreotide.¹²⁴ Patients in the lanreotide arm required less frequent rescue octreotide than those in the placebo arm (33.7% vs. 48.5%; *P* = .017). Overall, lanreotide treatment improved symptom control, irrespective of prior octreotide use.^{124,125}

If carcinoid syndrome is poorly controlled, telotristat may be considered for persistent symptoms (eg, diarrhea), after ruling out non-carcinoid syndrome causes. Patients should be evaluated for pancreatic exocrine deficiency and bile acid diarrhea. Telotristat or telotristat ethyl is a small-molecule tryptophan hydroxylase (TPH) inhibitor, which decreases urinary 5-HIAA levels and the frequency of bowel movements (BMs) in patients with carcinoid syndrome.^{126,127} It was approved by the FDA in February 2017 and the recommendation to use telotristat for persistent diarrhea in this context is based on the results of the TELESTAR study. The TELESTAR study was a multicenter, randomized, double-blind, placebo-

controlled phase III trial of 135 patients with metastatic NETs and a documented history of carcinoid syndrome, who were experiencing an average of 4 or more BMs a day while receiving stable-dose somatostatin analog therapy for at least 3 months prior to enrollment in the study.¹²⁸ Patients were randomized to receive placebo, telotristat ethyl (250 mg), or telotristat ethyl (500 mg) in a 1:1:1 ratio three times per day orally for 12 weeks during a double-blind treatment period. From baseline to week 12, mean BM frequency reductions per day for placebo, telotristat ethyl (250 mg), and telotristat ethyl (500 mg) were -0.9, -1.7, and -2.1, respectively. In addition, both telotristat dosages significantly decreased mean urinary 5-HIAA compared to placebo at week 12 (P < .001).¹²⁸ Compared to placebo, treatment with telotristat at either dosage did not result in a statistically significant change in the number of observed flushing episodes;¹²⁸ therefore, additional options should be considered to manage other symptoms associated with carcinoid syndrome. In the TELEPRO real-world study, patients given telotristat ethyl had a decrease in diarrhea and other carcinoid syndrome symptoms.¹²⁹ Additional therapies that may be considered to achieve disease control are hepatic arterial embolization, cytoreductive surgery for liver-predominant disease, or other systemic therapy based on disease site.

During treatment for carcinoid syndrome, a cardiology consultation and echocardiogram to assess whether the patient has carcinoid heart disease should also be performed every 2 to 3 years,¹¹⁵ or as clinically indicated. Cardiac heart disease is frequent in patients with carcinoid syndrome; in one study, 59% of patients with carcinoid syndrome were diagnosed with tricuspid regurgitation.^{130,131} A study of 250 patients with carcinoid syndrome showed that patients with 5-HIAA levels of 300 µmol or greater (57 mg) over 24 hours and with 3 or more flushing episodes per day were more likely to have carcinoid heart disease.¹³² To monitor disease control and/or progression, surveillance imaging of the abdomen and pelvis using

multiphasic CT or MRI every 12 weeks to 12 months and chest CT scans with or without contrast should be performed as clinically indicated.

In patients with GI tract primary tumors who have clinically significant tumor burden or progressive disease, initiation of either octreotide LAR or lanreotide is recommended to potentially control tumor growth if they are not already receiving it. The recommendation to consider octreotide LAR in these patients is based on the results of the PROMID study, a placebocontrolled phase III trial of 85 patients with metastatic midgut NETs (proliferative index, Ki-67, up to 2%), which showed median times to tumor progression of 14.3 and 6 months in the octreotide LAR and placebo groups, respectively (P = .000072).¹³³ After 6 months of treatment, stable disease was observed in 66.7% of patients in the octreotide LAR group and in 37.2% of patients in the placebo group. Results of long-term survival of patients in the PROMID study¹³⁴ found that median OS was not significantly different between the arms (83.7 months in the placebo arm and 84.7 months in the octreotide arm; HR, 0.83; 95% CI, 0.44-1.46; P = .51).¹³⁵ However, post-study treatment included octreotide LAR in 38 of 43 patients in the placebo arm, possibly confounding interpretation of longterm survival results.

The recommendation that lanreotide be considered for control of tumor growth in patients with clinically significant tumor burden or progressive disease is based on results of the CLARINET study. The CLARINET study randomized 204 patients with locally advanced or metastatic nonfunctioning pancreatic or intestinal NETs (proliferative index, Ki-67, up to 10%) to receive either lanreotide or placebo and followed patients for PFS. Results from this trial showed that treatment with lanreotide for 2 years resulted in an improvement in PFS over placebo (PFS, not reached vs. 18 months; HR, 0.47; 95% CI, 0.30–0.73; P < .001).¹³⁶ Subsequent data from a pre-planned interim analysis of the open-label extension of the CLARINET study estimated PFS in patients treated with lanreotide at 32.8 months (95% CI, 30.9–68.0).¹³⁷ The difference in the reported median PFS between the PROMID and CLARINET studies is likely explained by a difference in the study populations, as the majority of the patients enrolled in the CLARINET trial had stable disease in the 3 to 6 months before randomization.¹³⁶ The long-term efficacy and safety of lanreotide was demonstrated in a 48-week phase II trial with Japanese patients with NETs.¹³⁸ Stable disease was observed in 71.4% of patients while progressive disease was observed in 21.4% of patients.

Patients with clinically significant progression of metastatic bronchopulmonary and GI NETs can pursue several other options, as discussed below.

Resection of Metastatic Disease

In some cases, patients with limited hepatic metastases or other sites of disease can undergo complete resection of the primary tumor and metastases with curative intent. One study of 172 patients who underwent hepatic resection of metastatic NETs showed that long-term survival can be achieved in selected cases: the reported 10-year OS rate was 50.4%.¹³⁹ A systematic review reported 5-year OS rates ranging from 41% to 100% in patients undergoing hepatic resection.¹⁴⁰ Most patients with resected metastatic disease, however, will eventually experience recurrence.^{141,142} Noncurative debulking surgery can also be considered in select cases, especially if the patient is symptomatic either from tumor bulk or hormone production.

Resection of the primary site in the setting of unresectable metastases is generally not indicated if the primary site remains asymptomatic and is relatively stable.¹⁴⁰ However, taking a careful history is recommended as surgery may be an option for asymptomatic patients with previous, intermittent obstructions. A retrospective study did not find a survival improvement of resecting asymptomatic primary small bowel tumors.¹⁴³ However, it is not uncommon for patients with small bowel primary tumors

to experience symptoms of intermittent abdominal pain from episodic bowel obstruction or bowel ischemia related to the primary tumor and surrounding fibrosis. Palliative small bowel resection is recommended in these patients.

NCCN

If resection is performed and future treatment with octreotide or lanreotide is anticipated, a prophylactic cholecystectomy can be considered given the association between long-term treatment with somatostatin analogs and the development of biliary symptoms and gallstones.¹¹⁵

Liver-Directed Therapies for Metastatic Neuroendocrine Tumors of the Gastrointestinal Tract (Well-Differentiated Grade 1/2)

For patients with locoregional advanced, liver-predominant, progressive disease or patients with poorly controlled carcinoid syndrome, liverdirected therapies are recommended, mainly with the palliative goals of extending life and relieving hormonal symptoms.¹⁴⁴⁻¹⁴⁷

Cytoreductive surgery or ablative therapies such as radiofrequency ablation (RFA) or cryoablation may be considered if near-complete treatment of tumor burden can be achieved (category 2B).¹⁴⁸⁻¹⁵² Ablative therapy in this setting is non-curative. Data on the use of these interventions are emerging. For unresectable liver metastases, hepatic regional therapy (arterial embolization,¹⁵³ chemoembolization,¹⁵⁴⁻¹⁵⁶ or radioembolization [category 2B])¹⁵⁶⁻¹⁶⁰ is recommended. No single modality of embolization therapy has been shown to be superior to another, but there is a difference in both long-term and short-term toxicities among the different modalities. Palliative RT is recommended for symptomatic bone metastases.

Everolimus for Advanced Neuroendocrine Tumors of the Gastrointestinal Tract (Well-Differentiated Grade 1/2), Lung, and Thymus For patients with progressive metastatic GI tract NETs or intermediate grade (atypical carcinoid) bronchopulmonary NETs, everolimus (category

1 for bronchopulmonary NET) is a recommended treatment option. However, the safety and effectiveness of everolimus in the treatment of patients with carcinoid syndrome have not been established. Everolimus is an inhibitor of mTOR and was well tolerated and showed evidence of antitumor effect in patients with advanced NETs when given with octreotide LAR in a phase II trial.¹⁶¹ In the randomized phase III RADIANT-2 trial, 429 patients with advanced NETs and carcinoid syndrome were randomized to receive octreotide LAR with everolimus or placebo.¹⁶² Based on central review, patients receiving octreotide plus everolimus had a median PFS of 16.4 months, compared with 11.3 months for patients receiving octreotide alone (P = .026). This difference in the primary endpoint of PFS did not, however, meet the predefined threshold for statistical significance. An open-label extension of the RADIANT-2 trial allowed patients who had progressed or completed the double-blind core phase to take everolimus plus octreotide LAR. The median OS was not statistically different for patients receiving everolimus plus octreotide LAR (29.2 months) or placebo plus octreotide LAR (during the open-label extension; 35.2 months) at the final cutoff date.¹⁶³ Adverse events associated with everolimus included stomatitis, rash, fatigue, and diarrhea.^{162,163} Other side effects have also been described.¹⁶⁴⁻¹⁶⁶

A subsequent trial, RADIANT-4, was an international, double-blind, placebo-controlled, phase 3 trial that randomized 302 patients with progressive, non-functional lung or GI NETs 2:1 to receive everolimus or placebo.¹⁶⁷ In contrast to RADIANT-2, patients in RADIANT-4 were not receiving a somatostatin analog at the time of study enrollment and concurrent somatostatin analog was not a study requirement. Median PFS was 11.0 months (95% CI, 9.2–13.3) in the everolimus arm and 3.9 months (95% CI, 3.6–7.4) in the placebo arm. The hazard ratio for progression or death was 0.48 (95% CI, 0.35–0.67; *P* < .001). Drug-related grade 3/4 adverse events included stomatitis (9% vs. 0%), infections (7% vs. 0%), diarrhea (7% vs. 2%), anemia (4% vs. 1%), fatigue

National Comprehensive NCCN Guidelines Version 2.2022 Cancer Network[®] Neuroendocrine and Adrenal Tumors

(3% vs. 1%), and hyperglycemia (3% vs. 0%). A real-world report highlights the outcomes of 169 pretreated patients with advanced NETs of the pancreas (n = 85) or other sites (n = 84) who received everolimus through a compassionate use program.¹⁶⁸ An increased risk of adverse events in patients who had received previous radiolabeled peptide therapy or chemotherapy was noted. An exploratory analysis of a subgroup of patients with advanced, progressive, well-differentiated, non-functional lung NETs from RADIANT-4 reported improved PFS by central review (HR, 0.50; 95% CI, 0.28–0.88) in the everolimus arm (9.2 months) compared to the placebo arm (3.6 months).¹⁶⁹ Additionally, a secondary endpoint analysis of RADIANT-4 found that health-related quality-of-life outcomes were maintained in patients receiving everolimus and placebo, with no significant difference between them.¹⁷⁰

NCCN

Systemic Therapy for Advanced Neuroendocrine Tumors of the Gastrointestinal Tract (Well-Differentiated Grade 1/2), Lung, and Thymus **Cytotoxic chemotherapy:** The benefits associated with cytotoxic chemotherapy in patients with advanced NETs appear, at best, to be modest. Tumor response rates are generally low, and no PFS benefit has been clearly demonstrated.¹⁷¹

Capecitabine was tested in patients with metastatic carcinoid (neuroendocrine) tumors in a phase II trial; no objective responses were reported, although 13 of 19 patients were reported to have experienced stable disease.¹⁷² The combination of capecitabine and oxaliplatin was assessed in a phase II study, with response rates of 23% in patients with poorly differentiated NETs and 30% in well-differentiated disease.¹⁷³ 5-fluorouracil (5-FU) was assessed in the phase III E1281 trial in combination with streptozocin or doxorubicin.¹⁷⁴ Response rates in both arms were around 16%. Dacarbazine was given following progression, with a response rate of 8%. Responses to temozolomide in advanced NETs are rare.¹⁷⁵

A phase II trial assessed bevacizumab plus capecitabine and included 49 patients with advanced and/or metastatic GI NETs.¹⁷⁶ A PFS of 23.4 months was reported, with 18% of patients achieving a partial response and 70% achieving stable disease. Similar results were seen in 2 small trials of FOLFOX (fluorouracil, leucovorin, oxaliplatin) and CAPEOX (capecitabine, oxaliplatin) combined with bevacizumab where a PFS of 19.3 months and 16.7 months, respectively, was reported.¹⁷⁷ However, these findings have not been confirmed in phase III studies.

The panel lists cytotoxic chemotherapy (namely 5-FU, capecitabine, dacarbazine, oxaliplatin, streptozocin, and temozolomide) for progressive NETs of the GI tract as a category 3 recommendation. While some panelists believe the toxicity of systemic therapy does not warrant its widespread use in this population, others believe that it is an important alternative for patients without other options for treatment. For patients with clinically significant bronchopulmonary or thymic tumor burden that is low or intermediate grade, temozolomide either administered alone or in combination with octreotide or lanreotide is an option to manage tumor burden and any associated symptoms.^{87,178} In a retrospective study of 31 patients with progressive metastatic bronchial NETs, temozolomide monotherapy was associated with partial responses in 14% of patients.¹⁷⁸ A small retrospective study examined the combination of temozolomide and capecitabine in patients with advanced lung NETs. The results showed an objective response rate (ORR) of 30%, with a median OS of 68 months (95% CI, 35.3 months-100.7 months) and a median PFS of 13 months (95% CI, 4.4 months–21.6 months).¹⁷⁹ Another study comprising 33 patients with advanced pulmonary carcinoids treated with temozolomide and capecitabine reported a median OS of 30.4 months and a median PFS of 9.0 months.¹⁸⁰

Radiolabeled Somatostatin Analogs for Advanced Neuroendocrine Tumors of the Gastrointestinal Tract (Well-Differentiated Grade 1/2), Lung, and Thymus

NCCN

Several early studies initially reported that treatment with radiolabeled somatostatin analogs was associated with tumor responses in patients with advanced NETs.¹⁸¹⁻¹⁸⁵ A prospective phase II study of radiopeptide therapy in 90 patients with metastatic NETs refractory to octreotide showed that treatment was associated with improvement in symptoms; radiographic regression, however, was relatively uncommon.¹⁸⁶ Numerous large, non-randomized cohort analyses have also reported encouraging survival rates with this approach.¹⁸⁷⁻¹⁸⁹

A recent phase III study, NETTER-1, randomized 229 patients with advanced midgut NETs to receive treatment with either 177Lu-dotatate or high-dose octreotide. Results of this study showed that treatment with 177Lu-dotatate was associated with a significant improvement in PFS (not reached vs. 8.4 months; P < .0001).¹⁹⁰ Objective tumor responses were observed in 18% of patients who received 177Lu-dotatate versus 3% in the control group (P < .001). Another recent study examined the long-term efficacy, survival, and toxicity of 177Lu-dotatate in a group of 610 Dutch patients with metastatic gastroenteropancreatic and bronchial NETs.¹⁹¹ PFS and OS for all patients were 29 months [95% CI, 26–33 months] and 63 months (95% CI, 55–72 months), respectively.¹⁹¹ Other smaller studies also found improved OS (58.8 months, n = 114)¹⁹² and median PFS (20.1 months with typical disease and 15.7 months with atypical disease; n = 34)¹⁹³ with peptide receptor radionuclide therapy (PRRT) treatment in patients with advanced bronchopulmonary NETs.

PRRT with 177Lu-dotatate was approved by the FDA in January 2018 for the treatment of adult patients with unresectable, low- or intermediategrade, locally advanced or metastatic gastroenteropancreatic NETs.¹⁹⁴ A meta-analysis of 18 studies with 1920 patients with unresectable metastatic NETs treated with 177Lu-dotatate PRRT found a pooled disease response rate of 29% to 31% and a combined disease control rate of 74% to 81%.¹⁹⁵ NCCN recommends considering PRRT with 177Ludotatate as a treatment option for some patients with advanced and/or metastatic GI tract, bronchopulmonary, and thymic NETs that are SSRpositive with imaging. Treatment with 177Lu-dotatate is recommended for patients with unresectable GI NETs that have progressed if there was SSR-positive imaging and progression on octreotide and lanreotide (category 1 for mid-gut tumors). Treatment with 177Lu-dotatate is also recommended for patients with bronchopulmonary or thymic NETs, SSRpositive imaging, and disease progression while taking octreotide or lanreotide, if the tumor is either low grade (typical) with clinically significant tumor burden, or intermediate grade (atypical). Please see Principles of Peptide Receptor Radionuclide Therapy (PRRT) with 177Lu-dotatate in the algorithm for practical guidance and information, including patient eligibility, patient preparation for treatment, dose and administration of 177Lu-dotatate, post-treatment instructions, and timing of somatostatin analogues.

For patients with locoregional advanced disease and/or distant metastases of the GI tract, following progression on octreotide or lanreotide, everolimus and PRRT with 177Lu-dotatate are preferred regimens while the cytotoxic chemotherapy regimens listed above are "useful in certain circumstances."

Use of Somatostatin Analogs with 177Lu-dotatate

Most patients treated with PRRT will have progressed on first-line somatostatin analog treatment. Patients with hormonally functional tumors should continue octreotide or lanreotide along with 177Lu-dotatate. It is unclear whether patients with nonfunctional tumors benefit from continuation of somatostatin analog treatment during and after 177Ludotatate treatment. A recent study looked at whether 68Ga-DOTATATE uptake before or after long-acting somatostatin analog treatment was

affected in patients with NETs and found that the uptake in the primary tumor and metastatic sites were not compromised.⁷⁷ However, there are still theoretical concerns regarding the competition between somatostatin analogs and 177Lu-dotatate for SSR binding. Somatostatin analog treatment interruption may not be necessary, but the panel recommends the following adjustments. Concomitant use of long-acting somatostatin analogs such as lanreotide and octreotide is not recommended in the 4 to 6 weeks prior to each treatment with 177Lu-dotatate. Additionally, short-acting somatostatin analogs should be stopped 24 hours before each 177Lu-dotatate treatment. Somatostatin analogs (short- and long-acting) can be resumed 4 to 24 hours after each 177Lu-dotatate therapy for nephroprotection.

NCCN

Liver Transplantation Considered Investigational for Liver Metastases of Neuroendocrine Tumors of the Gastrointestinal Tract (Well-Differentiated Grade 1/2)

Several series have now reported the results of liver transplantation patients with carcinoid tumors whose metastases are confined to the liver.¹⁹⁶⁻²⁰¹ Results from a multicenter database of 85 patients at 28 centers who underwent liver transplantation for NETs were also reported.²⁰² A meta-analysis showed that, while 5-year survival rates are encouraging, the majority of patients undergoing liver transplantation ultimately develop recurrence.²⁰³ The panel acknowledged the considerable associated risks and deemed liver transplantation to be investigational and not part of routine care at this time.

Management of Distant Metastatic Bronchopulmonary or Thymic Neuroendocrine Tumors

Lung NETs include a spectrum from low-grade typical NETs to intermediate-grade atypical NETs.²⁰⁴ If patients present with asymptomatic, low tumor burden that is low grade (typical carcinoid), they can be observed with chest CT scans with contrast and abdominal/pelvic

multiphasic CT or MRI scans every 3 to 6 months. Alternatively, these patients can be treated with octreotide and lanreotide (if the patient is SSR-positive and/or has hormonal symptoms). No clear consensus exists on the timing of octreotide or lanreotide initiation in asymptomatic patients with metastatic NETs and low tumor burden. Although initiation of octreotide or lanreotide is an option in these patients, deferring initiation until evidence of tumor progression is seen may also be appropriate in selected patients. The phase 3 RADIANT-2 trial included 44/429 patients with lung NETs and only nine of these were atypical carcinoids.⁸⁹ However, this study did not stratify according to the type of tumor; 33 patients received octreotide LAR + everolimus and 11 patients received octreotide is no clear consensus on the timing of initiation of octreotide or lanreotide in such patients and either approach may be appropriate in selected patients.

A clinical trial is preferred for patients with clinically significant tumor burden and low grade (typical carcinoid) disease, evidence of disease progression, intermediate grade (atypical carcinoid) disease, or symptomatic disease. Observation can be considered if asymptomatic or for tumors on the lower end of the proliferative index-defined spectrum. Treatment options include initiation of octreotide or lanreotide, if the patient is SSR-positive and/or has hormonal symptoms. Additional options include initiation of everolimus (based on the results of the RADIANT 4 study, described above) (category 1 for bronchopulmonary NET with distant metastases), PRRT with 177Lu-dotatate (if the patient is SSRpositive and progresses on octreotide and lanreotide), and liver-directed therapy for liver-predominant disease. Cisplatin/etoposide, carboplatin/etoposide, or temozolomide, ¹⁷⁸ with or without capecitabine,^{179,180} can be considered for intermediate grade (atypical tumors) with Ki-67 proliferative index and mitotic index in the higher end of the defined spectrum.⁸⁷ For symptom control, the addition of focal therapy,

such as endobronchial therapy debulking or ablation, can be considered. A clinical trial, everolimus, octreotide, and lanreotide are preferred treatment options while PRRT with 177Lu-dotatate and the chemotherapy regimens are listed as "useful in certain circumstances."

NCCN

Although rare, some patients may present with multiple lung nodules or tumorlets and widespread peripheral airway neuroendocrine cell hyperplasia. In this case, a diagnosis of diffuse idiopathic pulmonary neuroendocrine cell hyperplasia (DIPNECH) can be made.²⁰⁴ This condition is generally indolent, and patients can be observed with chest CT scans without contrast every 12 to 24 months or as clinically indicated. If patients are symptomatic, treatment with octreotide or lanreotide (if SSR-positive and/or chronic cough/dyspnea is not responsive to inhalers) is recommended.

Neuroendocrine Tumors of the Pancreas (Well-Differentiated Grade 1/2)

According to a population-based study, malignant pancreatic NETs account for approximately 1% of pancreatic cancers by incidence and 10% of pancreatic cancers by prevalence.²⁰⁵ Although the peak incidence of occurrence is between ages 40 and 69 years, a significant number of patients diagnosed with pancreatic NETs are younger than 35 years.^{205,206} Based on an analysis of pancreatic NETs in the SEER database from 1973 to 2000, the annual incidence per 1 million was 1.8 in females and 2.6 in males.⁵¹ An estimated 40% to 91% of pancreatic NETs are nonfunctional. The remainder manifest with clinically evident hormonal symptoms.^{12,51} Consistent with these numbers, analysis of the NCCN NETs Outcomes Database found that 22% of patients with pancreatic NETs have a hormonal syndrome.⁶⁵ Of these functioning tumors, up to 70% are insulinomas, and only 10% are associated with metastases. Approximately 15% are glucagonomas. Gastrinomas and somatostatinomas account for another 10%; gastrinomas and

somatostatinomas (80%–90%) are associated with a relatively high risk for metastases.²⁰⁶ The remaining rare pancreatic NETs include VIPoma and cholecystokinin-producing tumors.²⁰⁷

Pancreatic NETs occurring in patients with MEN1 are typically multiple and require different treatment strategies from those used for patients with sporadic pancreatic NETs, which are usually solitary (see MEN1, below). Gastrinoma and insulinoma are the most common pancreatic NETs in patients with MEN1.²⁰⁸

Evaluation of Neuroendocrine Tumors of the Pancreas (Well-Differentiated Grade 1/2)

The recommended evaluation also includes an abdominal multiphasic CT or MRI scan (with or without pelvis). A chest CT scan with or without contrast may be included as appropriate. SSR-based imaging and EUS can also be considered if additional imaging is needed.²⁰⁹ Consideration of genetic counseling and testing for inherited genetic syndromes is recommended for all patients with pancreatic NETs. Personal and family history should also be evaluated in patients with pancreatic NETs for the possibility of MEN1 (see *Multiple Endocrine Neoplasia*, below) or other hereditary syndromes as appropriate.

Hormone-secreting tumors, even when very small, may result in significant clinical symptoms, and lesion identification can be difficult.²¹⁰ These cases often require additional imaging, such as EUS and somatostatin scintigraphy.

Because many pancreatic NETs secrete hormones, biochemical evaluation should also be considered in patients with pancreatic NETs.²⁰⁶ Biochemical evaluation is generally guided by the presence of symptoms that might indicate excess hormone secretion. Screening for hormones in asymptomatic individuals is not routinely recommended. However, chromogranin A is non-specific and is often elevated in all NETs. The

range of symptoms associated with hormonal secretion is diverse. Classic syndromes include those associated with insulinomas, which secrete insulin, resulting in fasting or nocturnal hypoglycemia. Gastrinomas secrete gastrin, and patients often present with recurrent peptic ulcers. Glucagonomas are associated with the development of hyperglycemia or diabetes mellitus and/or migratory necrolytic erythema. Patients with somatostatinomas may also present with hyperglycemia or diabetes mellitus and/or diarrhea/steatorrhea. VIPomas are characterized by watery diarrhea, hypokalemia, and achlorhydria (WDHA syndrome) from secretion of VIP. The guidelines describe appropriate tests for each of these situations. Non-functioning tumors are not accompanied by any symptoms or hormone secretion, but often have elevated pancreatic polypeptide (PP; category 3) and chromogranin A. PP has more utility than chromogranin A and can be useful in a prognostic setting but test results alone should not be used to guide treatment decisions.

Chromogranin A levels are elevated in 60% or more of patients with either functioning or nonfunctioning pancreatic endocrine tumors.²¹¹⁻²¹³ In addition, analysis of a large prospective database found that chromogranin A levels elevated twice the normal limit or higher were associated with shorter survival times for patients with metastatic NETs (HR, 2.8; 95% CI, 1.9–4.0; P < .001).¹⁰⁴ Chromogranin A was also found to be a prognostic factor in a prospective study of patients treated with everolimus.²¹⁴ Care should be taken in measuring chromogranin A and interpreting the results, because spuriously elevated levels of chromogranin A have been reported in patients using PPIs, those with renal or liver failure, those with hypertension, and those with chronic gastritis.

Evaluation of Gastrinomas

NCCN

Gastrinoma should be suspected in patients with severe and refractory gastroduodenal ulcers or symptoms such as dyspepsia, usually accompanied by diarrhea. Evaluation of a patient with suspected gastrinoma includes measurement of serum gastrin levels.²¹⁵ Diagnosis of gastrinoma can be confounded by the concurrent use of PPIs, which will elevate serum gastrin levels. Importantly, most patients who are found to have an elevated level of serum gastrin do not have a gastrinoma but have achlorhydria or are receiving PPIs or antacids. To confirm diagnosis, gastrin levels must be measured after the patient is off PPI therapy for at least 1 week.²¹⁶

Imaging with abdominal multiphasic CT/MRI scan (with or without pelvis) with IV contrast is recommended. Other tests, such as SSR-based imaging, chest CT scan with or without contrast, EUS, and other biochemical tests may be performed as appropriate. Approximately 70% of patients with MEN1 and gastrinoma have tumors situated in the duodenum.

Evaluation of Insulinomas

Insulinomas should be suspected in people who have hypoglycemia (generally fasting or nocturnal) and a pancreatic mass. However, some insulinomas can be small and not visible on imaging and so should be suspected in persons presenting with hypoglycemia. Evaluation with a 72-hour fast, which tests serum insulin, pro-insulin, and C-peptide during concurrent hypoglycemia, is the gold standard.²¹⁷ An insulin level greater than 3 mclU/mL (usually >6 mclU/mL), C-peptide concentrations of at least 0.6 ng/mL, and proinsulin levels of greater than or equal to 5 pmol/L when fasting blood glucose is less than 55 mg/dL is suspicious for insulinoma.²¹⁷ Other biochemical tests may be performed as appropriate. Other causes of hypoglycemia, such as adrenal insufficiency and malnutrition, and other causes of non–insulin-mediated hypoglycemia should be ruled out prior to performing a 72-hour fast. The *Endocrine Society Guidelines on Hypoglycemia* have details regarding the general workup for hypoglycemia.²¹⁷

Imaging with abdominal, with or without pelvis, multiphasic CT with contrast or MRI is recommended to localize insulinomas. Some insulinomas are too small to be imaged with CT or MRI, and in those cases EUS can be useful. If imaging is negative, then insulinomas can often be localized by injecting calcium into selective pancreatic arteries and measuring the insulin levels in the right (usually) or left hepatic vein (Imamura-Doppman procedure).²¹⁸ Most experts recommend this test only for patients with persistent or recurrent insulin-mediated hypoglycemia and when other localization tests are equivocal or negative.

Ninety percent of insulinomas pursue an indolent course and can be cured surgically. To rule out metastatic disease, chest CT scans with or without contrast and SSR-based imaging can also be done. However, insulinomas are less consistently octreotide-avid than other pancreatic NETs, and SSR-based imaging may consequently be less useful as an imaging technique in insulinomas than in other tumor subtypes. SSR-based imaging should be performed if octreotide or lanreotide is being considered as a treatment for metastatic disease. Octreotide or lanreotide should only be administered to patients whose tumors are SSR-positive. Patients with insulinoma should be carefully monitored when receiving octreotide or lanreotide because in some cases these drugs can profoundly worsen hypoglycemia (see *Preoperative Management*, below).²¹⁹

Evaluation of Glucagonomas and VIPomas

NCCN

For patients with recent-onset diabetes, cachexia, and/or a necrolytic erythematous skin rash and a pancreatic mass, the panel recommends a blood test for glucagon and blood glucose. For suspected VIPomas with characteristic watery diarrhea, testing for VIP and electrolytes is recommended. For both glucagonomas and VIPomas, abdominal, with or without pelvis, multiphase contrast-enhanced CT or MRI scans with IV contrast is recommended to identify the primary tumors. Chest CT scans with or without contrast can be performed. SSR-based imaging and EUS can be performed as appropriate if the tumor is not able to be localized or there is concern for metastatic disease. Genetic counseling and testing for inherited genetic syndromes should be considered.

Primary Treatment of Locoregional Resectable Neuroendocrine Tumors of the Pancreas (Well-Differentiated Grade 1/2)

Resection is the primary treatment approach for localized pancreatic NETs when possible, and can result in excellent outcomes. Exceptions to surgery include patients with other life-limiting comorbidities or high surgical risk, particularly if tumors are small and indolent.

Preoperative Management

Surgical resection is the optimal treatment for locoregional pancreatic endocrine tumors. Before excision, however, any symptoms of hormonal excess must be treated. Octreotide or lanreotide can be used for symptom control in most pancreatic NET subtypes.¹¹⁵ Octreotide or lanreotide should be used with caution in patients with insulinoma, because they can also suppress counterregulatory hormones such as growth hormone, glucagon, and catecholamines. In this situation, octreotide and lanreotide can precipitously worsen hypoglycemia and can result in fatal complications.²¹⁹ Octreotide and lanreotide should not be used in patients with insulinoma who have a negative result by SSR-based imaging.

In addition, specific measures are often recommended based on symptoms. For insulinomas, it is important to stabilize glucose levels with diet and/or diazoxide and/or everolimus. For gastrinomas, gastrin hypersecretion may be treated with high-dose PPIs. For patients with glucagonoma, treatment of hyperglycemia and diabetes is necessary, especially to control blood sugars prior to surgery. All patients who might require splenectomy should receive preoperative trivalent vaccine (ie, pneumococcus, *haemophilus influenzae b*, meningococcal group c).

Surgical Management of Non-functioning Pancreatic Neuroendocrine Tumors (Well-Differentiated Grade 1/2)

NCCN

Most patients with localized pancreatic NETs should undergo surgical resection, absent any contraindications. Exceptions include patients with other life-limiting comorbidities, high surgical risk, or widely metastatic disease. Additionally, several studies have suggested that patients with incidentally discovered tumors less than 1 cm in size may be safely followed in some cases, depending on the site of the tumor.^{220,221} Other studies, including an analysis of the SEER database, suggest that some small tumors (measuring <2 cm in size in these studies) can pursue a more aggressive course.²²²⁻²²⁴ Other retrospective studies suggest that nonoperative management can be safe for nonfunctioning pancreatic NETs less than 1.7 cm or less than 3 cm.^{225,226} Based on these limited data, the panel includes observation alone as a recommended option for selected cases of incidentally discovered, small (≤2 cm), low-grade nonfunctional pancreatic NETs. Other recommended options include enucleation or resection, with or without regional lymphadenectomy. As appropriate, central pancreatectomy or spleen-preserving surgery should be considered.

The panel recommends surgical resection for larger tumors absent contraindications. Resection for larger (>2 cm), node-positive, or malignant-appearing nonfunctional tumors should include total removal of the tumor with negative margins (including adjacent organs). Regional lymphadenectomy should also be performed. As appropriate, central pancreatectomy or spleen-preserving surgery should be considered. Serial imaging is recommended and lymph node resection should also be considered for tumors of 1 to 2 cm, because there is a small but real risk of lymph node metastases.^{227,228} MRI over CT should be considered to minimize radiation risks.

Surgical Management of Gastrinomas

The treatment approach for gastrinoma usually depends on the results of preoperative localization studies and on findings during exploratory laparotomy. In patients with occult gastrinoma (ie, no primary tumor or metastasis is seen on imaging), the panel recommends either observation or exploratory surgery, including duodenotomy and intraoperative ultrasound with enucleation or local resection of tumors if identified at operation, and removal of periduodenal nodes.

Gastrinomas in the duodenum are treated with duodenotomy and intraoperative ultrasound with local resection or enucleation of tumors and periduodenal node dissection.

Gastrinomas in the head of the pancreas that are exophytic or peripheral as determined by imaging and are not immediately adjacent to the pancreatic duct should be enucleated. The periduodenal nodes should also be removed. Gastrinomas in the pancreatic head that are deeper or invasive and those with proximity to the main pancreatic duct should be managed with pancreatoduodenectomy.

Gastrinomas in the distal pancreas are treated with distal pancreatectomy and splenectomy. Gastrinomas in some cases may be associated with lymph node metastases,²²⁹ which are removed with splenectomy.

Surgical Management of Insulinomas

The primary treatment for exophytic or peripheral insulinomas, because they are primarily benign, is enucleation. Sporadic tumors are usually solitary, whereas familial tumors are multiple. If enucleation is not possible because of invasion or tumor location within the pancreas, then pancreatoduodenectomy for tumors in the head of the pancreas or distal pancreatectomy with preservation of the spleen for smaller tumors not involving splenic vessels may be performed. A minimally invasive resection can be considered. A meta-analysis reported that laparoscopic

procedures are safe for patients with insulinomas and may be associated with shorter hospital stays.²³⁰

Surgical Management of Glucagonomas

NCCN

Most glucagonomas are malignant and calcified and located in the tail of the pancreas, with regional node involvement. The recommended treatment is distal pancreatectomy with splenectomy and resection of the peripancreatic lymph nodes. For tumors in the pancreatic head, pancreatoduodenectomy with resection of the peripancreatic lymph nodes is recommended. Small (<2 cm) peripheral glucagonomas are rare; enucleation or local excision with peripancreatic lymph dissection may be considered for small peripheral tumors of the head or distal pancreas. A hypercoagulable state has been reported in 10% to 33% of patients with glucagonoma.^{231,232} Therefore, perioperative anticoagulation can be considered because of the increased risk of pulmonary emboli.

Surgical Management of VIPomas

Distal VIPomas are treated with distal pancreatectomy with resection of peripancreatic lymph nodes and with or without splenectomy. Pancreatoduodenectomy with dissection of peripancreatic nodes is recommended for tumors in the head of the pancreas. Small (<2 cm) peripheral VIPomas are rare; enucleation or local excision with peripancreatic lymph dissection may be considered for small peripheral tumors of the head or distal pancreas.

Surgical Management of Other Pancreatic Neuroendocrine Tumors (Well-Differentiated Grade 1/2)

The treatment recommendations for tumors secreting hormones such as somatostatinoma, ACTH, parathyroid hormone-related peptide (PTHrP), and PP are similar to those for nonfunctioning tumors. Tumors that are small (<2 cm) and peripheral can be enucleated or resected, with or without regional lymphadenectomy. Deeper, larger (>2 cm), or invasive tumors are treated with pancreatoduodenectomy if they are located in the

head of the pancreas, and with distal pancreatectomy and splenectomy if they are distally localized. Resection for larger (>2 cm) or malignantappearing tumors should include total removal of the tumor with negative margins (including adjacent organs) and regional lymph nodes.

Surveillance of Resected Pancreatic Neuroendocrine Tumors (Well-Differentiated Grade 1/2)

Disease recurrence has been observed in 21% to 42% of patients with pancreatic NETs and can occur after many years.²³³⁻²³⁵ Higher lymph node ratio and Ki-67 status may indicate a higher chance of recurrence.²³³ Patients should undergo follow-up 12 weeks to 12 months after resection, or earlier if the patient presents with symptoms. After 1-year postresection, follow-up should occur every 6 to 12 months for up to 10 years post-resection with an H&P. Appropriate biochemical markers can be considered as clinically indicated. After 10 years, surveillance should be considered as clinically indicated.²³⁶ Abdominal multiphasic CT or MRI should be performed. Chest CT scans (with or without contrast) can be performed as clinically indicated. These surveillance recommendations may also apply to cases where observation of patients with metastatic disease has been chosen. Less frequent surveillance may be appropriate for low-risk tumors such as well-differentiated stage I pancreatic NETs. SSR-based imaging or FDG-PET/CT scans are not recommended for routine surveillance.

The optimal duration of surveillance is unknown. In one study of 123 patients with resected sporadic pancreatic NETs, most recurrences occurred within 5 years of resection, and all recurrences occurred within 10 years.²³⁷ In select cases, including resectable locoregional or oligometastatic recurrence, surgical resection may be considered.

Management of Locoregional Advanced and/or Metastatic Neuroendocrine Tumors of the Pancreas (Well-Differentiated Grade 1/2)

NCCN

To evaluate the extent of locoregional advanced disease and/or distant metastases, multiphasic CT or MRI scans with IV contrast of the abdomen, with or without pelvis, should be performed. SSR-based imaging is also recommended. A chest CT scan with or without contrast and appropriate biochemical evaluation may be carried out if clinically indicated. Metastases in patients with NETs of the pancreas, when they develop, often occur first in the liver. In patients with limited hepatic disease, surgical excision of both the primary tumor and liver metastases should be considered with curative intent when possible and can be performed in a staged or synchronous fashion. A meta-analysis reported that 5-year OS ranges from 41% to 100% in this patient population.¹⁴⁰ Noncurative debulking surgery can also be considered in select cases. When performing staged pancreatoduodenectomy and liver resection, hepatectomy should be considered before pancreatic resection to reduce the risk of perihepatic sepsis from the contaminated biliary tree.²³⁸ Although resection may provide clinical benefit, most patients with metastatic disease will experience recurrence.^{141,142} Additional resection or ablation may be possible. A study of 172 patients who had liver resection of metastatic NETs (55 with the primary tumor in the pancreas) showed that significant long-term survival can be achieved after recurrence in many patients, with a 10-year OS rate of 50.4%.¹³⁹

If resection is performed for advanced NETs and future treatment with octreotide or lanreotide is anticipated, cholecystectomy is recommended given the association between long-term treatment with somatostatin analogs and the development of biliary symptoms and gallstones.¹¹⁵

Unfortunately, most patients who present with advanced pancreatic NETs have unresectable disease. For selected patients with unresectable disease who are asymptomatic and have low tumor burden and stable disease, observation can be considered, with marker assessment and

abdominal and pelvic multiphasic CT or MRI scans every 12 weeks to 12 months until clinically significant disease progression occurs. Chest CT scans with or without contrast may also be performed if clinically indicated. In addition, however, treatment with lanreotide or octreotide can be considered (see discussion below). The optimal time to begin therapy in this patient population is not known.

For symptomatic patients with unresectable disease, those who initially present with clinically significant tumor burden, or those with clinically significant disease progression, octreotide or lanreotide should be considered if patients are not already receiving treatment with these options. Several different options can be considered if the disease continues to progress. Systemic options include targeted therapy (everolimus [category 1 for progressive disease], sunitinib [category 1 for progressive disease], and consideration of belzutifan [in the setting of germline VHL alteration in patients with progressive pancreatic NETs]); PRRT with 177Lu-dotatate if SSR-positive imaging and progression on octreotide or lanreotide) temozolomide/capecitabine or treatment with other cytotoxic chemotherapy; or palliative RT for symptomatic bone metastases. The options above, as well as liver-directed therapies, are discussed in more detail in the following sections. These regimens were also preference stratified. Everolimus, octreotide, lanreotide, sunitinib, temozolomide/capecitabine, and PRRT with 177Lu-dotatate are preferred treatment options. Cytotoxic chemotherapy options, for patients with bulky, symptomatic, and/or progressive disease are listed as "other recommended" regimens and include 5-FU/doxorubicin/streptozocin, streptozocin/doxorubicin, streptozocin/5-FU, FOLFOX, and CAPEOX. Consideration of belzutifan is a "useful in certain circumstances" option.

Somatostatin Analogs

Patients with pancreatic NETs and symptoms of hormone hypersecretion should, in most cases, receive treatment with either lanreotide or

octreotide and/or other medication to manage their symptoms as previously described. Patients without hormone-related symptoms who have uptake with somatostatin scintigraphy can also be considered for treatment with octreotide or lanreotide. Results from the CLARINET study, in which 204 patients with gastroenteropancreatic NETs (including both carcinoid and pancreatic NETs) were randomized to receive treatment with either lanreotide or placebo, showed that treatment with lanreotide was associated with in an improvement in PFS (PFS, not reached vs. 18 months; HR, 0.47; 95% CI, 0.30–0.73; P < .001).¹³⁶ Although no randomized studies to date have directly shown an antitumor effect of octreotide in pancreatic NETs, the PROMID trial showed an improvement in its primary endpoint of time to tumor progression (14.3 vs. 6 months; P = .000072) in carcinoid (neuroendocrine) tumors of the midgut.¹³³ Lanreotide and octreotide share the same mechanism of action, and the panel believes that either lanreotide or octreotide are appropriate options for tumor control in this setting.

Additional therapies can be given in place of or in addition to octreotide or lanreotide, as discussed below.

Molecularly Targeted Therapies

NCCN

The molecularly targeted agents everolimus and sunitinib have been confirmed to have antitumor activity and to improve PFS in patients with advanced pancreatic NETs. In addition, data have shown the clinical benefits of belzutifan in patients with pancreatic NETs not requiring immediate surgery, in the setting of germline *VHL*.

Everolimus, administered orally at a dose of 10 mg once daily, was evaluated in a multicenter study (RADIANT-3) enrolling 410 patients with advanced, progressive, pancreatic NETs.²³⁹ In this study, the median PFS duration for patients randomized to everolimus was 11.0 months, compared with 4.6 months for patients receiving placebo (P < .001). Subset analyses of RADIANT-3 suggested that the PFS benefit

associated with everolimus is independent of prior or concurrent somatostatin analog therapy or prior chemotherapy.^{167,240,241} Everolimus can also be considered to stabilize glucose levels for patients with insulinomas.²⁴² Adverse events associated with everolimus include stomatitis, hyperglycemia, and, in rare cases, pneumonitis.²³⁹ Other side effects have also been described.¹⁶⁴⁻¹⁶⁶ One report highlighted the outcomes of 169 pretreated patients with advanced NETs of the pancreas (n = 85) or other sites (n = 84) who received everolimus through a compassionate use program.¹⁶⁸ A higher risk of adverse events was noted in patients with previous radiolabeled peptide therapy and chemotherapy.

Sunitinib, administered orally at a dose of 37.5 mg once daily, was compared with placebo in a multicenter randomized study of patients with advanced, progressive, metastatic pancreatic NETs.²⁴³ The study was designed to enroll 340 patients but was discontinued after enrollment of 171 patients, before the predefined efficacy analysis. At discontinuation, patients who received sunitinib had a median PFS duration of 11.4 months, compared with 5.5 months for patients receiving placebo (P < .001). The ORR seen with sunitinib was 9.3%.²⁴³ A large proportion of patients on the placebo arm subsequently received sunitinib at progression, and no significant difference in OS was observed between the arms.²⁴⁴ Long-term treatment (median 87.1 weeks) did not alter the safety profile.²⁴⁵ Adverse events associated with sunitinib include fatigue and, in rare cases, congestive heart failure.²⁴⁶ Other side effects have also been described, including diarrhea, mucositis, and weakness.²⁴⁷⁻²⁴⁹

A phase II study evaluated belzutifan in 61 patients with germline *VHL* alterations who had localized/nonmetastatic renal cell carcinoma and allowed the presence of VHL disease-associated tumors in other organ systems.²⁵⁰ The study excluded patients with prior systemic anticancer therapy, including anti-vascular endothelial growth factor (VEGF) therapy, patients needing immediate surgical intervention for tumor treatment, or

patients with evidence of metastatic disease on screening imaging, but included patients with pancreatic NETs and central nervous system hemangioblastomas. Data showed that belzutifan resulted in an ORR of 91% in 22 patients with pancreatic NETs, as assessed by an independent review committee using RECIST, version 1.1. Fourteen percent of patients achieved a complete response. The median time to response and median duration of response for these patients were 5.5 months (range, 2.5 months–16.4 months) and not reached (range, 2.9+ months–22.3+ months), respectively, with responses still ongoing at the time to data cutoff (median follow-up of 21.8 months [range, 20.2 months–30.1 months] for all patients). The most common grade 3 adverse events were anemia (8%), hypertension (8%), and fatigue (5%) across all patients.

NCCN

Cytotoxic Chemotherapy for Advanced Pancreatic Neuroendocrine Tumors (Well-Differentiated Grade 1/2)

Cytotoxic chemotherapy is another option for patients with locoregional advanced or metastatic pancreatic NETs. While a number of regimens have been associated with antitumor activity in this setting, there is no panel consensus on which cytotoxic chemotherapy regimen is best. The alkylating agents streptozocin and temozolomide appear to have the most antitumor activity in pancreatic NETs.

Streptozocin is FDA approved for use in patients with advanced pancreatic NETs. The combination of doxorubicin and streptozocin was initially reported to be associated with an overall response rate of 69% and a survival benefit in a relatively small randomized study of patients with advanced pancreatic NETs.²⁵¹ A retrospective review from MD Anderson Cancer Center reported an ORR of 39% with the combination of 5-FU, doxorubicin, and streptozocin.²⁵² A phase II trial assessed bevacizumab combined with 5-FU and streptozocin.²⁵³ A PFS of 23.7 months was reported, with 56% of patients achieving a partial response and 44% achieving stable disease.

Oral temozolomide-based therapy is also used in patients with advanced pancreatic NETs. Temozolomide has been administered using different schedules, either alone or in combination with other agents.^{175,254-257} A retrospective series reported that the combination of temozolomide with capecitabine was associated with an objective radiographic response rate of 70% and a median PFS of 18 months.²⁵⁷ Another retrospective review of the temozolomide and capecitabine combination reported a 61% response rate in 18 patients, with 1 surgically proven complete pathologic response.²⁵⁸ A meta-analysis of 384 patients with advanced neuroendocrine neoplasms reported an OS greater than 12 months and a 73% disease control rate.²⁵⁹ Another study with 32 patients found that the combination treatment led to a median OS of 24 months and improved PFS.²⁶⁰

Temozolomide-based combination regimens have also been formally evaluated in prospective, phase II studies. One such study assessed the safety and efficacy of temozolomide administered with bevacizumab, a monoclonal antibody targeted against VEGF.²⁵⁴ Five of the 15 patients (33%) with pancreatic NETs had a radiographic response (with no responses in the 19 patients with carcinoid tumors), and the toxicity was acceptable. The combination of temozolomide with everolimus has also been studied and found to be safe, with partial responses observed in 40% of patients with pancreatic NETs.²⁶¹

These results suggest that the activity of temozolomide in pancreatic NETs is at least comparable to that of streptozocin, and support its use in pancreatic NETs. The combination of temozolomide with everolimus has also been studied. There is no current consensus, however, on the optimal temozolomide dosing regimen or whether temozolomide should be administered alone or in combination with other agents.

Other cytotoxic agents appear to be less active than streptozocin or temozolomide in pancreatic NETs. 5-FU was assessed in the phase II/III

E1281 trial in combination with streptozocin or doxorubicin in patients with NETs of various locations, including the pancreas.¹⁷⁴ Response rates in both arms were around 16%. Dacarbazine was given following progression, with a response rate of 8%. Other studies have also shown the combination of 5-FU and streptozocin to be effective in this setting.^{262,263} One study with 88 patients with pancreatic NETs found a partial response rate of 31%, a median PFS of 9 months, and an OS of 30 months,²⁶⁴ while a smaller study obtained a disease control rate of 78% with the use of FOLFOX.²⁶⁵ The combination of capecitabine and oxaliplatin was assessed in a phase II study, with response rates of 23% in patients with poorly differentiated NETs and 30% in well-differentiated disease.¹⁷³ As oxaliplatin-based chemotherapy has shown some promising results,²⁶⁶ more studies are needed to expand these findings.

Radiolabeled Somatostatin Analogs for Advanced Pancreatic Neuroendocrine Tumors (Well-Differentiated Grade 1/2)

NCCN

Treatment with radiolabeled somatostatin analogs has been reported to result in tumor responses in patients with advanced pancreatic NETs.¹⁸¹⁻¹⁸⁵ Numerous large, non-randomized cohort analyses have also reported encouraging survival rates with this approach.^{188,189,191} Most recently, the study of 177Lu-dotatate in a group of 610 Dutch patients with metastatic gastroenteropancreatic NETs and bronchial NETs included 133 patients with pancreatic NETs.¹⁹¹ Patients with a primary NET in the pancreas had the longest OS (71 months) and six patients had a complete response.¹⁹¹ In general, these studies have enrolled only patients with evidence of high tumoral SSR expression. A randomized study of high-dose octreotide versus 177Lu-dotatate has been reported in patients with advanced midgut NETs, and results from this study suggest this approach is both safe and associated with improved PFS in this setting.¹⁹⁰ Prospective, randomized studies of radiolabeled somatostatin analogs have not yet been completed in patients with advanced pancreatic NETs.²⁶⁷

The panel recommends PRRT with 177Lu-dotatate as a treatment option for patients with locoregional advanced pancreatic NETs and/or distant metastases who have symptomatic disease, clinically significant tumors burden, or clinically significant progressive disease, and disease progression with positive SSR imaging.

Liver-Directed Therapies

Liver-directed therapies may be considered in patients with progressive liver-predominant metastatic disease, to reduce tumor bulk and relieve symptoms of hormone hypersecretion.¹⁴⁶ The panel lists cytoreductive surgery or ablative therapy (ie, RFA,¹⁵² cryotherapy, microwave^{149,151}) (category 2B) as recommendations for these patients. Although some groups report that the risks of cytoreductive surgery outweigh its benefits,²⁶⁸ others have reported good outcomes.^{269,270}

Additional options include hepatic regional therapies including bland hepatic arterial embolization,¹⁵³ radioembolization,¹⁵⁷⁻¹⁶⁰ and chemoembolization.²⁷¹ Whereas embolization in general is considered an effective approach in patients with liver-predominant disease,^{144,145,147} only limited data compare the various embolization techniques, and the optimal embolization approach remains uncertain. After any prior biliary instrumentation, there are increased risks of infectious complications associated with liver-directed therapies.²⁷²

Liver Transplantation Considered Investigational

Several series have now reported the results of liver transplantation in patients with pancreatic NETs whose metastases are confined to the liver.^{196-201,273} A meta-analysis showed that, while 5-year survival rates are encouraging, the majority of patients undergoing liver transplantation ultimately develop recurrence.²⁰³ The panel acknowledged the considerable associated risks and deemed liver transplantation to be investigational and not part of routine care at this time.

Neuroendocrine Tumors of Unknown Primary

NCCN

A SEER database analysis reported high incidence rates for NETs with an unknown primary site of 0.84 per 100,000 persons.^{1,2} When a NET of unknown primary is diagnosed, attempts are usually first made to identify the origin of the neoplasm to help guide treatment decisions.^{274,275} If the primary tumor cannot be identified, treatment decisions are generally guided by tumor histology (see *Histologic Classification and Staging of Neuroendocrine and Adrenal Tumors*, above). Many of these tumors are poorly differentiated and aggressive.²⁷⁶

Evaluation of Neuroendocrine Tumors of Unknown Primary

The initial evaluation of a patient with biopsy-proven NETs of unknown primary includes family history, clinical manifestations, laboratory studies, imaging studies, and/or immunohistochemical studies. Family history is particularly relevant as it may identify affected relatives and patients who are at increased risk for multiple endocrine tumors, such as patients with MEN1 or MEN2.

Given the differences in systemic treatment approaches for carcinoid and pancreatic NETs, establishing whether a patient has a primary pancreatic NET can have important treatment implications. Potential primary sites may be investigated with imaging studies, such as chest CT scans with or without contrast, and multiphasic abdominal and pelvic CT or MRI scans. Many express specific receptors for amines or peptides (eg, SSRs), and SSR-based imaging may be helpful in localizing primary NETs.^{70,277} Ultrasound or EUS of the pancreas is useful for patients with possible insulinomas or other NETs of the pancreas. In addition, radionucleotide bone imaging (bone scan) is recommended to evaluate patients suspected of having metastatic bone disease. An FDG-PET/CT or PET/MRI scan and brain imaging with contrast (CT or MRI) can occasionally be useful in finding a primary tumor, but are less sensitive in well-differentiated NETs and should only be considered in cases of poorly differentiated tumors.

Colonoscopy can also be considered, especially in cases of welldifferentiated liver metastases, to identify possible primary tumors in the small intestine or colon.²⁷⁸ It is not uncommon for small bowel NETs to be small and difficult to visualize, although in some cases imaging may demonstrate an associated mesenteric mass. Exploratory surgery is generally not recommended for purely diagnostic purposes. However, if a small bowel primary tumor is suggested by symptoms and radiologic findings and if metastases are completely resectable, surgery can be considered.²⁷⁸

Primary Treatment of Neuroendocrine Tumors of Unknown Primary

NETs of unknown primary should be treated presumptively as gastroenteropancreatic NETs. If the primary tumor is not identified, poorly differentiated NETs should be treated as described for *Poorly Differentiated Neuroendocrine Carcinomas/Large or Small Cell Carcinomas or Unknown Primary*, below. In the absence of a primary tumor identified in the pancreas, well-differentiated tumors should be treated similarly to typical grade 1/2 NETs, as described above.

Well-Differentiated Grade 3 Neuroendocrine Tumors

Well-differentiated G3 NETs were introduced as a new category in the 2017 WHO classification update of pancreatic NENs, and in the 2019 WHO classification for digestive system (gastroenteropancreatic) NENs (including unknown primary tumors). These encompass tumors that have a high proliferation rate, with a mitotic index greater than 20 or a Ki-67 index greater than 20%, and a well-differentiated morphology.²⁷⁹ These occur mostly in the pancreas, stomach, and colon, although they can occur at any primary site. Well-differentiated G3 tumors have a better prognosis than poorly differentiated NECs, but a worse prognosis when compared to G1–G2 well-differentiated NETs.²⁵ The results from two studies showed that patients with well-differentiated G3 NETs had a

National Comprehensive NCCN Guidelines Version 2.2022 Cancer Network[®] Neuroendocrine and Adrenal Tumors

significantly higher median OS (41–99 months vs. 17 months) compared to patients with poorly differentiated NECs.^{280,281}

Evaluation of Well-Differentiated Grade 3 Neuroendocrine Tumors

NCCN

Imaging with multiphasic abdominal/pelvic CT or MRI scans with contrast, with or without chest CT scans (if clinically indicated), and SSR-based PET imaging (SSR-PET) is recommended. SSR-based PET imaging should include PET/CT or PET/MRI of the skull base to mid-thigh with IV contrast (both arterial and portal venous phase), when possible. Data are limited on the optimal timing of SSR scans following administration of somatostatin analogs. FDG-PET/CT scans can be performed as appropriate if SSR PET imaging is negative. There are some instances where FDG PET is useful in patients with positive SSR PET. Biochemical evaluation should be performed if the patient has symptoms suggestive of a secretory tumor. Pathology review is recommended and assessment of p53, Rb, and p16, by histopathologic analysis or molecular profiling, can be considered if there is uncertainty about the tumor's degree of differentiation, as a mutation in these genes would suggest a poorly differentiated NEC.²⁸²⁻²⁸⁴ SSR 2A staining may also be helpful.²⁸⁵ Genetic counseling and testing for inherited genetic syndromes is recommended only for duodenal or pancreatic NETs.

Primary Treatment of Well-Differentiated Grade 3 Neuroendocrine Tumors Treatment recommendations are based on the biology of the tumor. A tumor with favorable biology typically possesses Ki-67 less than 55%, is slow-growing, and may yield a positive SSR-based PET result. A tumor with unfavorable biology typically has Ki-67% greater than or equal to 55%, is faster-growing, and may yield a negative SSR-based PET result. Importantly, the data informing the appropriate Ki-67 cutoff are limited and variability/heterogeneity of Ki-67 in a given tumor and over time in serial biopsies make decision-making less straightforward in this entity compared to other NENs. The combination of clinical course and histopathologic workup should dictate therapy, not solely Ki-67. For locoregional (resectable) disease, resection is recommended, along with regional lymphadenectomy, if feasible, regardless of tumor biology.²⁸⁶ Patient factors should be considered.

For resectable locoregional disease with unfavorable biology, a clinical trial is preferred. Neoadjuvant chemotherapy can also be given on a caseby-case basis and options include temozolomide with or without capecitabine, oxaliplatin-based therapy (FOLFOX or CAPEOX), cisplatin/etoposide, or carboplatin/etoposide. Temozolomide may have more activity in tumors arising in the pancreas. Following the completion of neoadjuvant chemotherapy, the patient should undergo resection with regional lymphadenectomy if feasible.

For resectable locally advanced or metastatic disease with favorable biology, resection of the primary and metastatic sites may be performed, if feasible. The treatment for unresectable locally advanced or metastatic tumors depends on the degree of tumor burden. If the patient is asymptomatic with low tumor burden, observation with a short interval follow-up scan is an option for select patients; otherwise, octreotide or lanreotide is recommended if the patient is SSR-positive and/or has hormonal symptoms. There are multiple treatment modalities if the patient has a clinically significant tumor burden or evidence of disease progression. Octreotide or lanreotide is recommended if the patient is SSR-positive and/or has hormonal symptoms. Enrollment in a clinical trial is preferred. Other recommended treatment options include PRRT with 177Lu-dotatate, everolimus, sunitinib (pancreas only), chemotherapy, or liver-directed therapy (for liver-predominant disease). Chemotherapy options consist of temozolomide with or without capecitabine,²⁶⁰ oxaliplatin-based therapy (FOLFOX, CAPEOX), cisplatin/etoposide, or carboplatin/etoposide. Pembrolizumab (category 2B) is also an option for patients with advanced tumor mutational burden-high (TMB-H) tumors

(≥10 mutations/Mb), as determined by an FDA-approved test, that have progressed following prior treatment and have no satisfactory alternative treatment options.^{287,288} There is some concern with the TMB cutoff. In some cancers, compared to a TMB-low status, a TMB-H status did not result in a higher objective response rate (ORR) in patients treated with an immune checkpoint inhibitor,²⁸⁹ especially after additional cohort stratification.²⁹⁰ Please see *Principles of Peptide Receptor Radionuclide Therapy (PRRT) with 177Lu-dotatate* in the algorithm for practical guidance and information, including patient eligibility, patient preparation for treatment, dose and administration of 177Lu-dotatate, post-treatment instructions, and timing of somatostatin analogues.

NCCN

In the event of locally advanced or metastatic disease with unfavorable biology, a clinical trial is a preferred option. Other recommended options include chemotherapy (as described above) and the combination of nivolumab and ipilimumab (category 2B).²⁹¹ Pembrolizumab is also an option for patients with advanced TMB-H tumors, as determined by an FDA-approved test, that have progressed following prior treatment and have no satisfactory alternative treatment options.^{287,288} Additional chemotherapy options in this setting include irinotecan-based therapies (eg, FOLFIRI, cisplatin/irinotecan, FOLFIRINOX). The addition of liver-directed therapies, including embolization, selective internal RT, ablation, and SBRT, can be considered in selected cases with residual liver-predominant disease after systemic therapy. Palliative RT is recommended for symptomatic bone metastases.

Evolving data suggest that well-differentiated tumors with intermediate Ki-67 levels (in the 20%–55% range) may not respond as well to platinum/etoposide as patients with higher Ki-67 (>55%).³⁴ A few studies reported that treatment with platinum-based chemotherapy yielded almost no response (0%–2% response rate).^{280,281,292}

Surveillance of Well- Differentiated Grade 3 Neuroendocrine Tumors Surveillance for resectable locoregional, locally advanced, or metastatic disease consists of a routine patient H&P examination along with appropriate imaging studies (abdominal/pelvic MRI scans with contrast or abdominal/pelvic multiphasic CT, and chest CT scans as clinically indicated) every 12 to 24 weeks for the first 2 years and every 6 to 12 months thereafter, for up to 10 years. Surveillance for resectable locoregional disease depends on the tumor biology and Ki-67%. Patients with unresectable locally advanced or metastatic disease with favorable biology should be monitored every 12 to 24 weeks (depending on tumor biology), with an H&P and a chest CT with or without contrast and an abdominal/pelvic MRI with contrast or a chest/abdominal/pelvic multiphasic CT scan. SSR-PET/CT or SSR-PET/MRI or FDG PET/CT scans and biochemical markers are also recommended as clinically indicated. Patients with unresectable locally advanced or metastatic disease with unfavorable biology should follow the same surveillance recommendations (except for SSR imaging) but should be followed every 8 to 12 weeks (depending on tumor biology).

Poorly Differentiated Neuroendocrine Carcinomas/Large or Small Cell Carcinomas or Unknown Primary

Although rare, extrapulmonary poorly differentiated NECs can occur in a wide variety of organs. They are characterized by a high mitotic index and high Ki-67 index. The most aggressive of these tumors histologically resemble classic small cell carcinoma of the lung. The most frequent organs involved are the cervix, esophagus, pharynx and larynx, colon, rectum, prostate, pancreas, and bladder.²⁹³ Most extrapulmonary poorly differentiated NECs are aggressive and require combined multimodality treatment, usually following a treatment paradigm that parallels the treatment of small cell lung cancer. These tumors are rarely associated with a hormonal syndrome. Gastrointestinal tumors with mixed histology of poorly differentiated adenocarcinoma can be treated according to the

NCCN Guidelines for Colon Cancer and Pancreatic Adenocarcinoma (available at <u>www.NCCN.org</u>).

NCCN

Results from a SEER database analysis of NECs found that 9% were extrapulmonary.²⁹³ The median survival for all NECs was 7.7 months. Compared to other primary NECs (26.0%), the survival was lower for lung NECs (5.6%) and GI NECs (13.1%) at 5 years. The median survival of patients with GI NECs was 7.5 months, with patients with small intestine tumors doing better (25.1 months) than patients with pancreatic tumors (5.7 months). The median survival for patients with unknown primary NECs was 2.5 months.

Evaluation of Poorly Differentiated/Large or Small Cell Carcinomas or Unknown Primary

CT scans of the chest, abdomen, and pelvis or CT scans of the chest and MRI of the abdomen and pelvis are recommended as baseline staging studies. Brain imaging with MRI or CT scan with contrast and FDG-PET should be performed as clinically indicated, and should be considered routinely in poorly differentiated NECs of the thorax and neck. Biochemical markers are recommended if symptoms are suggestive of a secretory tumor. SSR imaging is not part of the routine evaluation of poorly differentiated NECs. Tumor biomarkers such as microsatellite instability (MSI), MMR, and TMB testing (by an FDA-approved test) should be considered as they can aid in assessing targeted therapy options.

Primary Treatment of Extrapulmonary Poorly Differentiated/Large or Small Cell Neuroendocrine Carcinomas or Unknown Primary

For resectable poorly differentiated/large or small cell NECs, poorly differentiated of unknown primary, treatment options depend on the disease site. Such options include surgical resection and adjuvant chemotherapy with or without radiotherapy, neoadjuvant chemotherapy with or without radiation and resection, chemotherapy alone, RT alone, and definitive chemoradiation (with cisplatin/etoposide or

carboplatin/etoposide). For unresectable locoregional disease, concurrent or sequential radiotherapy in combination with chemotherapy, or chemotherapy alone are recommended. If metastatic disease is present, chemotherapy alone is recommended.

Cytotoxic chemotherapy regimens, such as cisplatin/etoposide^{294,295} or carboplatin/etoposide,²⁹⁶ FOLOFOX,²⁹⁷ FOLFIRI,²⁹⁸ and temozolomide with or without capecitabine,²⁹⁹ are generally used as primary treatment for resectable, locoregional unresectable, or metastatic disease. For locoregional unresectable or metastatic disease, additional chemotherapy options include cisplatin/irinotecan, 295 carboplatin/irinotecan, and FOLFIRINOX.^{300,301} The efficacy of second-line or later lines of chemotherapy is very limited and survival is short.³⁰² The combination of ipilimumab and nivolumab (category 2B) can be considered if the disease progresses following chemotherapy.^{291,303} The results of one phase II study (S1609 DART) revealed an ORR of 44% in patients with nonpancreatic high-grade NECs (including lung primaries) treated with combined ipilimumab and nivolumab.³⁰³ Subsequent data from an additional cohort of patients (N = 19) with high-grade NENs (median Ki-67 80%) revealed an ORR of 26% and a 6-month PFS of 32%.³⁰⁴ The median PFS was 2.0 months and the median OS was 8.7 months. The subgroup analysis of the CA209-538 trial, centered on patients with advanced NENs that received the combined treatment, demonstrated an ORR of 24%.²⁹¹ The median PFS was 4.8 months and the OS was 14.8 months. Immunerelated toxicity occurred in 66% of cases. Importantly, preliminary data from the multi-cohort phase II study (N = 123) of durvalumab plus tremelimumab for patients with NENs of gastroenteropancreatic or lung origin suggested only modest activity (irRECIST ORR 9.1%) in G3 gastroenteropancreatic NENs.³⁰⁵

Finally, pembrolizumab can also be considered for patients with MMRdeficient, MSI-high, or advanced TMB-high (as determined by an FDA-

approved test) tumors that have progressed following prior treatment and have no satisfactory alternative treatment options.^{287,288,306}

Surveillance of Poorly Differentiated/Large or Small Cell Carcinomas or Unknown Primary

For patients with resectable disease, surveillance after treatment completion consists of a routine H&P along with appropriate imaging studies (chest CT with or without contrast and abdominal/pelvic MRI with contrast or chest/abdominal/pelvic multiphasic CT) every 12 weeks for the first year and every 6 months thereafter. However, patients with locoregional, unresectable disease and with metastatic disease should be monitored more closely every 6 to 16 weeks with an H&P and appropriate imaging studies as described.

Adrenal Gland Tumors

NCCN

Adrenocortical carcinomas are rare (incidence, 0.7–2 per million).^{307,308} ACC has a bimodal age distribution, with peak incidences in early childhood and the fourth to fifth decades of life. Females are more frequently affected (55%-60%).^{307,309} Most cases are sporadic; however, ACCs have been observed in association with several hereditary syndromes, including Li-Fraumeni syndrome, Lynch syndrome, Beckwith-Wiedemann syndrome, MEN1, and familial adenomatous polyposis.^{8,310-315} The underlying mechanisms of carcinogenesis in sporadic ACCs have not been fully elucidated; however, inactivating somatic mutations of the *p53* tumor suppressor gene (chromosome 17p13^{316,317}) and alterations at the 11p15 locus (site of the *IGF2* gene^{318,319}) seem to occur frequently.

Approximately 60% of patients present with evidence of adrenal steroid hormone excess, with or without virilization.³⁰⁸ Signs and symptoms associated with hypersecretion of cortisol, called Cushing syndrome, include weight gain, weakness (primarily in proximal muscles), hypertension, psychiatric disturbances, hirsutism, centripetal obesity, purple striae, dorsocervical fat pad and supraclavicular fat pad

enlargement, hyperglycemia, and hypokalemia. Aldosterone-secreting tumors may present with hypertension, weakness, and hypokalemia. Androgen-secreting tumors in females may induce hirsutism, virilization, deepening of the voice, and oligo/amenorrhea.³⁰⁸ In males, estrogensecreting tumors may induce gynecomastia and testicular atrophy. Hormonally inactive ACCs typically produce symptoms related to tumor burden, including abdominal pain, back pain, early satiety, and weight loss.³⁰⁸

Evaluation and Treatment of Adrenal Gland Tumors

All patients with adrenal gland tumors need biochemical evaluation and appropriate imaging. Biochemical evaluation to evaluate for hyperaldosteronism, Cushing syndrome, pheochromocytoma, and suspected ACC should be done with every adrenal mass. Comprehensive guidelines for the workup of adrenal tumors, adrenal incidentalomas, hyperaldosteronism, Cushing syndrome, and pheochromocytoma and paraganglioma are published through the Endocrine Society³²⁰⁻³²² and the European Society of Endocrinology (ESE).^{323,324}

NCCN recommends doing a morphologic evaluation of adrenal nodules with adrenal protocol CT, or MRI with or without contrast, to determine the size, heterogeneity, lipid content (with MRI), contrast washout (with CT), and margin characteristics. If the Hounsfield unit (HU) attenuation value is less than 10 on unenhanced CT, then the tumor is probably benign. If the HU attenuation value is greater than 10 on unenhanced CT, then enhanced CT and washout at 15 minutes is recommended. If the absolute washout value is greater than 60% at 15 minutes, the tumor is likely benign; if less than 60%, the tumor is possibly malignant.^{325,326} Functional evaluation should be done as noted above. Most ACCs secrete multiple hormones; therefore, if imaging is suspicious for adrenal cortical carcinoma, evaluation for sex steroid in addition to the above evaluation is indicated. If several hormones are over-secreted, ACCs are more likely.

History of a primary cancer outside of the adrenal gland raises the question of metastatic disease to the adrenals. However, it is very important that pheochromocytoma is ruled out prior to considering diagnostic biopsy of the adrenal mass. In these patients, an image-guided needle biopsy can be considered only if clinical suspicion for pheochromocytoma is low and plasma or urine fractionated metanephrines are normal. False-negative biopsies are possible; therefore, proceeding directly to surgery should be considered in some cases. If the tumor is determined to be a metastasis from another site, treatment should be according to the appropriate NCCN disease-specific treatment guideline (to see the NCCN Guidelines Table of Contents, go to www.NCCN.org). If biopsy reveals adrenal cortical tissue, then morphologic and functional evaluation should proceed as described here.

Evaluation and Treatment of Hyperaldosteronism

NCCN

When hyperaldosteronism (also called *primary aldosteronism*) is suspected, plasma aldosterone and plasma renin activity should be assessed. Patients with primary aldosteronism have elevated plasma levels of aldosterone and low levels of renin activity. The plasma aldosterone-to-renin ratio in patients with primary hyperaldosteronism is usually greater than 30.³²² Confirmatory testing is often recommended for equivocal results. Twenty-four-hour urine for aldosterone, following salt loading or a saline suppression test, as well as sodium and potassium levels should be considered for definitive diagnosis. Serum electrolytes should also be measured, because excessive aldosterone production causes both retention of sodium and excretion of potassium. The Endocrine Society has developed detailed guidelines for the detection, diagnosis, and treatment of primary aldosteronism,³²² and these guidelines have been modified over time.^{327,328}

Hyperaldosteronism is rarely associated with malignancy, but malignancy should be suspected if the tumor has an irregular or inhomogeneous

morphology, is lipid-poor, does not wash out on contrast-enhanced CT, is larger than 4 cm, or is secreting more than one hormone. When malignant hyperaldosteronism is suspected, an open adrenalectomy is recommended, because these tumors are prone to rupture.³²⁴

Benign hyperaldosteronism is much more common and can be caused by a unilateral adrenal adenoma or bilateral adrenal hyperplasia. Adrenal vein sampling for aldosterone and cortisol can be considered for distinguishing these two causes of benign hyperaldosteronism and should be considered if the patient is a surgical candidate, because CT imaging cannot always differentiate between an adenoma and hyperplasia. It may be reasonable, however, to exclude adrenal vein sampling in patients younger than 40 years when imaging only shows one affected gland, because bilateral hyperplasia is rare in this population. Minimally invasive adrenalectomy is recommended for adenoma, whereas medical management with spironolactone or eplerenone for hypertension and hypokalemia is recommended for patients with bilateral adrenal hyperplasia and for nonsurgical candidates.

Evaluation and Treatment of Cushing Syndrome

Patients who present with symptoms of Cushing syndrome should be evaluated for evidence of hypercortisolemia with one of the following tests: 1) overnight 1-mg dexamethasone suppression test; 2) 2 to 3 midnight salivary cortisol measurements; or 3) free cortisol in a 24-hour urine sample.^{321,329} Elevated levels of cortisol are indicative of Cushing syndrome. Plasma ACTH should be checked to determine if it is ACTH dependent or ACTH independent (ACTH <5 pg/mL). Adrenal masses that secrete cortisol are not mediated by ACTH (ACTH independent), and ACTH dependent tumors can arise in the pituitary or ectopic NET sources. If a clear pituitary adenoma is not visible by MRI, inferior petrosal sinus vein sampling can be considered to differentiate between pituitary and ectopic causes in ACTH-dependent Cushing syndrome. Endocrinology

referral should be considered for the biochemical workup, localization of hypercortisolemia, and medical therapy for hypercortisolism until more definitive therapy can be arranged.

NCCN

Cushing syndrome can be associated with either benign adrenal tumors (adrenal adenoma) or malignant adrenal tumors. Malignancy should be suspected if the tumor is larger than 4 cm or is inhomogeneous with irregular margins and/or has local invasion and other malignant imaging characteristics. Some centers may use 6 cm as a cutoff instead of 4 cm. FDG PET/CT scans, chest CT scans with or without contrast, and CT or MRI scans with contrast of the abdomen and pelvis are recommended. Benign adrenal tumors (ie, <4 cm, contralateral gland normal, circumscribed tumor, other benign imaging characteristics) should be resected. It is important that patients who have cortisol-secreting adrenal tumor receive perioperative glucocorticoids since the contralateral adrenal secretion will be transiently suppressed. For more details, please see the Endocrine Society's Clinical Practice Guidelines for the Treatment of Cushing Syndrome.³³⁰

Treatment of Nonfunctioning, Benign Adrenal Tumors

Adrenal tumors that do not secrete hormones are often discovered incidentally during scans for unrelated reasons (*incidentalomas*). It is still important to evaluate for biochemical secretion of hormones for hyperaldosteronism, Cushing syndrome, and pheochromocytoma and paraganglioma as listed above to confirm they are non-secreting. Please refer to the American Association of Clinical Endocrinology and American Association of Endocrine Surgeons (AACE/AAES) guidelines³³¹ and the ESE guidelines³²⁴ for the management of adrenal incidentalomas. Most nonfunctioning tumors are benign and can be left untreated. Masses showing radiographic features of myelolipoma are considered benign. In addition, tumors smaller than 4 cm that are homogenous, with smooth margins, and that appear lipid-rich according to CT or MRI criteria are also

usually benign. A minimally invasive adrenalectomy is preferred for these tumors if resection is indicated due to tumor growth. If malignancy is suspected and the disease is localized, locally resectable, or regionally advanced, an open adrenalectomy is recommended.

Evaluation of Adrenocortical Carcinoma

ACC should be strongly suspected in tumors larger than 4 cm with irregular margins or that are internally heterogeneous and if they secrete multiple hormones.³⁰⁸ On CT scans with IV contrast, adjacent lymph nodes or liver metastases may be present. On unenhanced CTs, the HU number is typically higher in carcinomas than in adenomas, and a threshold value of 10 HU has been proposed as a means of distinguishing benign from malignant adrenal tumors.³⁰⁸ If the HU attenuation value is less than 10 on unenhanced CT, then the tumor is probably benign. If the HU attenuation value is greater than 10 on unenhanced CT, then enhanced CT and washout at 15 minutes is recommended. If the absolute washout value is greater than 60% at 15 minutes, the tumor is likely benign; if less than 60%, the tumor is possibly malignant.^{325,326} MRIs more clearly document local invasion and involvement of the inferior vena cava than CT scans.³⁰⁸ Whether CT or MRI scans are performed, they should be performed using an adrenal protocol to determine size, heterogeneity, lipid content (MRI), contrast washout (CT), and margin characteristics.

FDG PET/CT, chest CT scans with or without contrast, CT or MRI scans with contrast of the abdomen and pelvis, and a biochemical workup are also recommended for resectable, unresectable, or suspected metastatic disease.

One study found that 5.8% of adults with ACC tested positive for Li Fraumeni syndrome (*TP53* gene) and genetic testing should be routinely offered to all patients with ACC.³³² Another analysis found that approximately 3% of patients with ACC have Lynch syndrome, leading the authors to recommend that patients with ACC also undergo genetic testing

for Lynch syndrome.³¹⁴ Patients with ACC may also consider MSI, MMR, and TMB (by an FDA-approved test) testing. Genetic counseling and testing for inherited genetic syndromes is also recommended.

Treatment and Surveillance of Non-metastatic Adrenocortical Carcinoma Surgical resection of the tumor with removal of adjacent lymph nodes is recommended in patients with localized ACC, and may require removal of adjacent structures such as the liver, kidney, pancreas, spleen, and/or diaphragm for complete resection. Open adrenalectomy is recommended in tumors with a high risk of being malignant because of increased risk for local recurrence and peritoneal spread when performed laparoscopically.³³³ It is thus important to achieve negative margins and avoid breaching the tumor capsule.

Because of the rarity of ACCs, no randomized, prospective trials of adjuvant therapy have been published. Most retrospective reports have examined the use of adjuvant mitotane, an oral adrenocorticolytic agent.³³⁴ A recent systematic review and meta-analysis of the benefits of mitotane after resection of ACC in patients without distant metastasis included five retrospective studies reporting on 1249 patients.³³⁵ The meta-analysis found benefit of adjuvant mitotane, with significantly longer recurrence-free survival and OS, suggesting that adjuvant mitotane may be an effective postoperative strategy. The randomized phase III ADIUVO trial is currently underway to assess the efficacy of adjuvant mitotane in patients with ACCs considered to be at low to intermediate risk for progression (ClinicalTrials.gov identifier: NCT00777244). Disease-free survival is the primary endpoint.

Based on the available data, adjuvant therapy can be considered if the patient is at high risk for local recurrence based on positive margins, ruptured capsule, large size, and high grade. Adjuvant external beam RT to the tumor bed can be considered in these cases, particularly if concern exists regarding tumor spillage or close margins after surgery. Adjuvant

mitotane therapy can also be considered after resection of ACC, although its use in this setting is controversial (category 3). Mitotane blood levels should be monitored. Some institutions recommend target levels of 14 to 20 mcg/mL if tolerated. Steady-state levels may be reached several months after initiation of mitotane. Because of the adrenolytic effects of mitotane, replacement doses of corticosteroids (hydrocortisone with or without fludrocortisone) should be prescribed to treat adrenal insufficiency if it is used; corticosteroids may be required for the rest of the patient's life. Because of the potential risks and uncertain benefits of adjuvant mitotane, several NCCN Member Institutions do not advocate its use in the adjuvant treatment of patients with resected ACCs.

A follow-up should be performed every 12 weeks to 12 months for up to 5 years, and then as clinically indicated. Recurrences after 5 years are thought to be very rare. A chest CT scan, with or without contrast, and an abdominal CT or MRI scan with contrast and biomarkers (if the tumor is initially functional) should be considered.

Management of Locoregional Unresectable or Metastatic Adrenocortical Carcinoma

Resection may be considered if greater than 90% of the tumor and metastases can be removed. In the case of bulky disease or if less than 90% of the tumor is removable, surgery can be reconsidered following a response to systemic therapy. Observation with chest CT scans with or without contrast, abdominal/pelvic CT or MRI scans with contrast, and relevant biomarkers (if the tumor is initially functional) every 12 weeks can also be considered for clinically indolent disease, with systemic treatment initiated at tumor progression. For locoregional unresectable or metastatic disease, local therapy may be considered (ie, SBRT, thermal ablative therapies, liver-directed therapies).

Systemic therapy should be considered, preferably in a clinical trial. Choices of systemic therapy for advanced ACC are mitotane monotherapy

or various combinations of cisplatin, carboplatin, etoposide, doxorubicin, streptozocin, and mitotane. Mitotane monotherapy has been studied in the setting of locally advanced or metastatic disease.³³⁶⁻³³⁸ Partial response rates are thought to be 10% to 30% at most.³³⁹ Pembrolizumab can also be considered as a single agent or in combination with mitotane. These regimens were preference stratified. Preferred regimens include cisplatin or carboplatin in combination with etoposide, with or without doxorubicin, and with or without mitotane. Pembrolizumab, with or without mitotane, and mitotane monotherapy are listed as "other recommended" regimens. Streptozocin, with or without mitotane, is listed as "useful in certain circumstances."

NCCN

A small phase II study investigating the use of pembrolizumab in patients with advanced ACCs found an ORR of 23% and a disease control rate of 52%.³⁴⁰ The median OS was 24.9 months. Another small study with 16 patients with advanced ACC demonstrated an ORR of 14% (95% CI, 2%–43%).³⁴¹ One phase II study reported a 15% ORR and a 54% clinical benefit rate.³⁴²

Several studies have evaluated the combination of mitotane with other cytotoxic agents, including cisplatin and etoposide. One of the larger studies analyzed the combination of mitotane (4 g/day) with cisplatin, etoposide, and doxorubicin in 72 patients with unresectable adrenal carcinoma, yielding an ORR of 49% (according to WHO criteria) and a complete hormonal response in 16 of 42 patients with functioning tumors.³⁴³ Another study examined the combination of mitotane with streptozocin and reported an ORR of 36%.³⁴⁴ Of 12 patients in this study with advanced disease, 3 (25%) were converted to a resectable status with this therapy and remained disease-free or with stable disease 3 to 18 years after surgery; 1 (8%) had stable disease for 3 months, and the other 8 (67%) showed no response.

Analysis of results from the international randomized controlled phase III FIRM-ACT trial comparing treatment of metastatic ACC with etoposide, doxorubicin, cisplatin, and mitotane versus treatment with streptozotocin and mitotane with a crossover design found no difference between the regimens in the primary endpoint of OS (14.8 vs. 12.0 months; HR, 0.79; 95% CI, 0.61–1.02; P = .07).³⁴⁵ However, response rates and PFS were improved with the 4-drug regimen and an OS benefit was seen in those who did not cross over to the other combination (17.1 vs. 4.7 months). Rates of serious adverse events were similar in the two arms.

However, the toxicity of concurrent chemotherapy plus mitotane should be considered when making treatment decisions, and mitotane monotherapy may still be appropriate in selected cases. The optimal doses and duration of mitotane treatment for metastatic disease have not yet been standardized, but some institutions recommend target levels of 14 to 20 mcg/mL, if tolerated. Higher doses may be difficult for patients to tolerate, whereas lower doses may be less effective.³³⁹ Steady-state levels may be reached several months after initiation of mitotane. As noted above, because of the adrenolytic effects of mitotane, replacement doses of corticosteroids (hydrocortisone with or without fludrocortisone) should be prescribed to treat adrenal insufficiency. This replacement therapy may be required for the remainder of the patient's lifetime. A follow-up with chest CT scans, with or without contrast, and abdominal/pelvic CT or MRI scans, with contrast, or FDG-PET/CT scans should be performed every 12 weeks to 12 months, up to 5 years, and then as clinically indicated.

Pheochromocytomas/Paragangliomas

Pheochromocytomas are neoplasms of the chromaffin cells of the adrenal medulla in 80% to 90% of cases. Ectopic/extra-adrenal pheochromocytomas that arise from sympathetic and para-aortic sympathetic ganglia are called paragangliomas.³²⁰ Pheochromocytomas and paragangliomas occur in 0.05% to 0.1% of hypertensive patients, and

their combined annual incidence in the United States is estimated to be between 500 and 1600 cases.³⁴⁶ Approximately 10% to 15% of pheochromocytomas and paragangliomas are malignant, but it could be up to 40%.^{323,347} Pheochromocytomas release catecholamines (epinephrine and norepinephrine) and their metabolites metanephrine and normetanephrine, resulting in hypertension, arrhythmia, and/or hyperglycemia. About 40% of paragangliomas secrete catecholamines. Head and neck paragangliomas only secrete catecholamines about 5% of the time and often it is dopamine.

NCCN

The peak incidence of occurrence for pheochromocytomas is between the third and fifth decades of life, but they generally occur at a younger age and are more likely to be bilateral in patients with familial disease. Paragangliomas are more likely to be malignant than pheochromocytomas in the adrenal medulla (about 40% vs. 10%). Pheochromocytomas and paragangliomas associated with a familial syndrome tend to be more aggressive and more likely to metastasize than sporadic tumors.³⁴⁸ In fact, a study showed that 87.5% of patients presenting with these tumors prior to age 20 harbored a germline mutation in one of several genes tested if they also had metastatic disease.³⁴⁹ For those without metastases, the rate of identification of these mutations was still high, at 64.7%. The OS of patients with pheochromocytomas and paragangliomas can be heterogeneous, but a systematic review and meta-analysis of seven studies of 738 patients reported survival to be 63% at 5 years.³⁵⁰ Predicting who will go on to develop metastasis is difficult, but some studies have reported that almost half of patients have not progressed a year after diagnosis.³⁵¹ Delays at a median of 5.5 years with a range from 0.3 to 53.4 years between initial diagnosis and metastasis have been reported in a retrospective study spanning 55 years of patients with pheochromocytomas or paragangliomas, and many such patients survive long term after treatment of metastatic disease.³⁵² Thus, patients presenting during childhood, adolescence, or young adulthood require

careful, lifelong surveillance (see *Surveillance* of *Pheochromocytomas/Paragangliomas*, below).

Evaluation for Pheochromocytomas/Paragangliomas

A patient with possible pheochromocytoma should be evaluated with fractionated metanephrines and normetanephrines in 24-hour urine or free metanephrines in plasma. Elevated levels of metanephrines or normetanephrines are suggestive of pheochromocytoma or paraganglioma. In general, adrenal pheochromocytomas more commonly secrete metanephrines and paragangliomas secrete normetanephrines, with a few exceptions.³²⁰ Concurrent medications should be reviewed before testing for those that interfere with plasma or blood metanephrine/normetanephrine evaluation, including acetaminophen, certain beta- and alpha-adrenoreceptor blocking drugs, serotonin-reuptake inhibitors, and monoamine oxidase inhibitors.³⁵³ Elevations in metanephrine or normetanephrine levels that are three times above the upper limit of normal are diagnostic. Urine or plasma catecholamines are no longer routinely recommended for the evaluation of pheochromocytoma as 15% to 20% of patients with pheochromocytoma have normal levels of urine catecholamines due to intermittent secretion in some tumors and insignificant secretion by others.³⁵⁴ Measurement of serum and/or 24-hour urine fractionated catecholamines can be considered since rare tumors preferentially secrete catecholamines, and cervical paragangliomas can secrete dopamine.

Adrenal protocol CT scans (abdomen/pelvis) are recommended. Other imaging studies, including abdominal/pelvic multiphasic CT or MRI scans, SSR-based imaging (PET/CT or PET/MRI), FDG-PET/CT scans (skull base to mid-thigh), chest CT scans with or without contrast, and metaiodobenzylguanidine (MIBG) scans should be performed as appropriate if metastatic or multifocal disease is suspected. CT scans are most helpful for adrenal masses and paragangliomas. However, there are

some instances where extra-adrenal paragangliomas are seen better with MRI scans.

Genetic Counseling/Testing in Pheochromocytomas/Paragangliomas

NCCN

While many pheochromocytomas and paragangliomas are thought to be sporadic, increasing evidence shows that a number of pheochromocytomas and paragangliomas are in fact associated with inherited genetic syndromes.^{346,355} Pheochromocytomas occur in patients with MEN2A, MEN2B, and other familial diseases such as neurofibromatosis and VHL syndrome (see Principles of Genetic Risk Assessment and Counseling in the algorithm). Paragangliomas are also associated with polycythemia-paraganglioma-somatostatinoma syndrome due to somatic mutations in the *HIF2A* gene.^{356,357} In addition to germline mutations associated with these syndromes (ie, RET, NF1, VHL), germline mutations in SDHB, SDHA, SDHAF2, SDHD, SDHC, TMEM127, MAX, FH, and MDH2 have also been associated with an increased incidence of pheochromocytomas and paragangliomas.^{347,355-361} SDHB gene mutations are associated with a 40% to 60% risk of developing metastatic disease.³⁴⁷ Patients younger than 45 years of age or those with multifocal, bilateral, or recurrent lesions are more likely to have a heritable mutation, although many individuals with a hereditary syndrome present with solitary disease and no family history.³⁶¹ Because a significant proportion of patients with a pheochromocytoma or paraganglioma have a heritable mutation,³⁵⁵ genetic counseling is recommended in patients with such a diagnosis and in those with a family history of these tumors, with genetic testing when appropriate. The Endocrine Society has published guidelines that include a genetic testing decision algorithm.³²⁰

Individuals with known germline mutations associated with pheochromocytomas and paragangliomas should undergo lifelong biochemical and clinical surveillance, beginning around ages 6 to 8 years.³⁶¹ The type and timing of the surveillance should be based on which

gene is affected and take into account known genotype-phenotype relationships. MRI may be the preferable imaging modality for tumor detection in these individuals in order to limit radiation exposure.

Primary Treatment of Pheochromocytomas/Paragangliomas

Surgical resection is the mainstay of treatment for both benign and malignant pheochromocytomas and paragangliomas. Surgery or stress can cause a sudden release of large amounts of catecholamines, causing very significant and sometimes life-threatening hypertension. Therefore, patients with pheochromocytomas or paragangliomas should receive preoperative alpha-adrenergic blockade with aggressive volume repletion and high-salt diet for 7 to 14 days or until stable. Alpha 1-selective receptor blockers include terazosin, doxazosin, and prazosin, and nonselective receptor blockers include phenoxybenzamine. If additional blood pressure control is needed after alpha blockade, the addition of dihydropyridine calcium channel blockers can be considered. Calcium channel blockers are not recommended as monotherapy unless the patient cannot tolerate alpha blockade. Metyrosine can be used in addition to alpha blockade to control blood pressure. Beta blockade (B1-selective blockers or non-selective beta-blockers) can also be added to alpha blockade to control tachycardia. Generally, alpha- and beta-blockers should be administered independently, and use of combination beta-/alpha-blockers is not recommended. Non-selective alpha blockade phentolamine (IV) can be used intraoperatively for additional blood pressure control.

Resection is the recommended treatment for patients with resectable tumors. A minimally invasive approach, when safe and feasible, is the preferred treatment for adrenal medullary tumors, including pheochromocytomas.³⁶²⁻³⁶⁴

For locally unresectable tumors, observation is recommended, if asymptomatic. RT is recommended with cytoreductive resection, when

possible. Alternatively, if tumors are positive on MIBG scan,^{365,366} treatment with high-specific-activity (HSA) iobenguane I-131 or other iodine-131-MIBG therapy is recommended. If tumors are SSR-positive upon imaging, PRRT with 177Lu-dotatate or treatment with octreotide or lanreotide (if symptomatic) may be considered. The panel advises diligence to ensure that the maximum cumulative radiation dose is not reached for these patients. In addition, medical therapy as described above should be continued for unresectable secreting tumors.

NCCN

The results of a phase 2, open-label, multicenter study investigating HSA iobenguane I-131 to treat patients with malignant, recurrent, and/or unresectable pheochromocytoma or paraganglioma^{367,368} revealed that the primary endpoint, which was a reduction in antihypertension medication by at least half, was met by 25% of all patients who received at least one therapeutic dose (n = 68) and 32% of patients who received two therapeutic doses $(n = 50)^{369}$. The objective tumor response was evaluated as a secondary endpoint. Overall 23% of patients had partial response, which went up to 30% in patients who received two therapeutic doses, and 68% of patients had stable disease. The median OS was 37 months. The most commonly reported side effects in patients who received any dose of HSA iobenguane I-131 were nausea, myelosuppression, and fatigue. In 2018, HSA iobenguane I-131 became an FDA-approved option for patients who have an MIBG positive scan; have unresectable, locally advanced, or metastatic pheochromocytoma or paraganglioma; and require systemic anticancer therapy.

A study of 20 patients with high SSR expressing pheochromocytoma or paraganglioma treated with 177Lu-dotatate measured the effectiveness of PRRT in controlling hypertension.³⁷⁰ Most patients receiving PRRT saw no increase or reduction in medication to treat hypertension. The median PFS was 39 months and median OS was not reached with a median follow-up time of 28 months. A systematic review and meta-analysis of 201 patients

with inoperable or metastatic pheochromocytomas or paragangliomas determined that treatment with PRRT led to an ORR of 25% (95% Cl, 19%–32%) and a disease control rate of 84% (95% Cl, 77%–89%).³⁷¹ Clinical responses were reported in 61% of patients.

An ENETS Centre study with 22 patients with progressive or metastatic pheochromocytomas or paragangliomas treated patients with PRRT with either 90Y-dotatate or 177Lu-dotatate, and 131I-MIBG.³⁷² Patients treated with PRRT had increased PFS and treatment response compared to 131I-MIBG treatment, but no significant differences were seen in OS. Other case studies have been presented at conferences³⁷³⁻³⁷⁵ or published^{376,377} that have also shown improvements in patients with high SSR expressing pheochromocytoma or paraganglioma treated with 177Lu-dotatate.

When distant metastases are present, observation is recommended if asymptomatic. Medical therapy with octreotide or lanreotide should be continued for secreting tumors. For the latter, cytoreductive resection is recommended when possible. Other options for treating unresectable, metastatic disease include: 1) clinical trial; 2) systemic chemotherapy (eg, cyclophosphamide/vincristine/dacarbazine [CVD] or temozolomide)^{255,378-381}; 3) HSA iobenguane 1311 or other iodine-131-MIBG therapy after positive MIBG scan^{365,366,369}; 4) if SSR-positive PET imaging, consider PRRT with 177Lu-dotatate; or 5) palliative RT for symptomatic metastases.

A retrospective review of 52 evaluable patients treated with various systemic chemotherapy regimens for metastatic pheochromocytomas or paragangliomas showed that patients with a response to chemotherapy (reduction in symptoms, antihypertensive medications, or tumor size) had a median survival of 6.4 years and non-responders had a median survival of 3.7 years.³⁷⁹ Approximately 33% of patients exhibited a tumor response.

A review of 48 patients with pheochromocytoma or paraganglioma treated with iodine-131-MIBG therapy at four centers showed that, while partial responses were rare, stable disease was achieved after 83.1% of treatments.³⁸² A meta-analysis of 17 studies that included a total of 243 patients with malignant paraganglioma or pheochromocytoma found a stable disease rate of 52% (95% CI, 0.41–0.62) after iodine-131-MIBG therapy.³⁸³ Partial and complete responses were seen in 27% and 3% of patients, respectively.

Surveillance of Pheochromocytomas/Paragangliomas

NCCN

Surveillance intervals for patients with pheochromocytomas or paragangliomas are similar to those for other NETs. Following complete resection, H&P should be performed and blood pressure and tumor markers should be measured after 12 weeks to 12 months, then every 6 to 12 months for the first 3 years, and then annually for up to 10 years. After 10 years, surveillance should be considered as clinically indicated. In addition, chest CT scans with or without contrast, and abdominal/pelvic CT or MRI scans with contrast can be considered. Timing for these surveillance events and procedures can be earlier if symptoms dictate or less frequently if the disease is stable and there are no new symptoms. For locally unresectable disease or distant metastases, H&P should be performed and blood pressure and relevant markers should be measured every 12 weeks to 12 months. Chest/abdominal/pelvic CT scans with contrast, chest CT scans (with or without contrast) and abdominal/pelvic MRI scans without contrast (if the patient is at risk for a hypertensive episode), FDG-PET/CT scans, or SSR-based imaging can be considered. In addition, individuals with hereditary paraganglioma/pheochromocytoma may require more frequent and longer follow-up (see Principles of Genetic Risk Assessment and Counseling in the algorithm).

Multiple Endocrine Neoplasia

The MEN syndromes are characterized by tumors that arise from endocrine organs and cells throughout the body. The two most common syndromes are MEN1 and MEN2. MEN1 is an autosomal-dominant inherited syndrome characterized by hyperparathyroidism (most commonly 4-gland hyperplasia), pituitary adenomas, and pancreatic NETs; MEN1 may also be associated with NETs of the lung and thymus, adrenal tumors, multiple lipomas, and cutaneous angiomas. MEN2 is also an autosomal-dominant inherited syndrome and is associated with medullary thyroid carcinoma (MTC) (98%); pheochromocytoma (50%), often bilateral; and hyperparathyroidism (25%). In addition, familial MTC occurs in patients without MEN2 and is inherited as an autosomal dominant disease.

MEN1 is associated with the germline mutation or inactivation of the tumor suppressor gene *MEN1* (chromosomal locus 11q13 encoding the menin protein),³⁸⁴ whereas MEN2 and familial MTC are associated with germline mutations of the proto-oncogene, *RET* (chromosomal locus 10q11.2), that lead to activation of the tyrosine kinase receptor, RET.³⁸⁵ Somatic mutation of the *MEN1* gene is also the most common known genetic alteration in sporadic parathyroid adenomas, gastrinomas, insulinomas, and bronchial NETs.⁸ Somatic *RET* mutations are found in sporadic MTC.³⁸⁶

MEN1

MEN1 (or Werner syndrome) is typically characterized by tumors of the parathyroid and pituitary glands; NETs of the pancreas, thymus, bronchi, or GI tract; adrenal tumors; and/or multiple lipomas and skin angiomas. Over 98% of patients with MEN1 either have or will develop primary hyperparathyroidism, and about 50% will develop symptoms from functioning benign or malignant neoplasms of the pancreas.⁸ About 30% to 40% of patients have functioning tumors of the pituitary, and an

additional 20% to 55% of patients also have or will develop nonfunctioning pancreatic NETs.³⁸⁷ Approximately 2% of patients with MEN1 develop thymic or bronchopulmonary NETs.³⁸⁸ Thymic and duodenopancreatic neuroendocrine neoplasias are the leading cause of death in patients with MEN1.³⁸⁹ Approximately 30% of patients with MEN1 die from NETs.³⁸⁸

Examples of functional syndromes include hypercalcemia related to parathyroid hyperplasia; galactorrhea or amenorrhea associated with a prolactinoma; Zollinger-Ellison syndrome associated with gastrinoma and hypersecretion of gastrin; and Cushing's syndrome or acromegaly related to a pituitary tumor or solitary or bilateral adrenal tumors. Ectopic Cushing syndrome may be caused by a neuroendocrine tumor of the pancreas, thymus, or bronchus, or by an MTC. In addition, although rare, patients may develop symptoms as a result of an excess of several hormones from more than one gland, such as hyperparathyroidism and a simultaneous gastrinoma, insulinoma, or a functioning pituitary tumor. However, in most patients, a single hormonal syndrome dominates the clinical picture.

About 80% of patients with MEN1 and hypoglycemia related to insulinoma have multiple islet cell neoplasms. Patients with MEN1 and Zollinger-Ellison syndrome also frequently have more than one tumor. Of these tumors, 70% are gastrin-secreting NETs in the duodenum and/or periduodenal lymph nodes. Nonfunctioning pancreatic NETs are usually larger when clinically detected, and are more likely to be associated with metastases at the time of presentation. The development of metastatic NETs of the pancreas or thymus are the most common causes of death associated with MEN1. The clinical characteristics of pancreatic endocrine tumors are summarized under *Neuroendocrine Tumors of the Pancreas*, above.

Evaluation of MEN1 Syndromes

NCCN

A clinical diagnosis for MEN1 can be made when an individual patient has two or more MEN1-associated tumors (ie, multi-gland parathyroid hyperplasia, enteropancreatic NETs, pituitary tumors).³⁸⁸ For patients known or suspected to have MEN1, clinical evaluation includes biochemical evaluation of hormone levels and imaging to localize the site of tumors. In particular, patients should be evaluated for pancreatic neuroendocrine, parathyroid, and pituitary tumors (see below). In addition, genetic counseling and testing for inherited genetic syndromes should be provided (see *Genetic Counseling/Testing in MEN1*, below).

Evaluation for Parathyroid Tumors in MEN1

Primary hyperparathyroidism associated with parathyroid adenomas is the most common manifestation of MEN1. Measurement of serum calcium levels is recommended if hyperparathyroidism is suspected. If calcium levels are elevated, parathyroid hormone (PTH) and 25-OH vitamin D levels should be checked.

Imaging of parathyroid glands is less helpful in MEN1 because of the multiple gland hyperplasia.³⁸⁸ Imaging of the parathyroid glands using neck ultrasound, 4-D CT, and/or sestamibi scanning with single photon emission CT (SPECT) is optional but may aid in identifying ectopically situated parathyroid glands. Preference of scan will depend on institutional practice/protocol.

The technetium 99m (Tc 99m) sestamibi and ultrasound scanning are about 80% and 70% sensitive, respectively, for identifying solitary parathyroid adenomas found in most patients with sporadic hyperparathyroidism. However, these scans are only about 35% accurate in patients with familial hyperparathyroidism and 4-gland hyperplasia. Neither scan can distinguish between adenomatous and hyperplastic parathyroid glands. Because most patients with familial hyperparathyroidism have multiple abnormal parathyroid glands, preoperative localization studies are less accurate and abnormal parathyroid glands are best identified during surgery.^{390,391} Tc 99m

sestamibi with SPECT can improve sensitivity and specificity compared to planar scan.³⁹²

4D-CT is a method of multiphase CT imaging that uses a fourth dimension of changes in contrast attenuation over time and is increasingly used for preoperative imaging.³⁹³ It has 60% to 87% sensitivity and allows for more robust diagnostic accuracy than traditional sonography or nuclear scintigraphy techniques. Three- or four-phase CT scanning protocols consist of precontrast, arterial, early-delayed, and late-delayed phases.

Evaluation for Pancreatic Tumors in MEN1

NCCN

Approximately 75% of patients with MEN1 and pancreatic NETs have associated symptoms of hormone hypersecretion. The various characteristics of endocrine tumors of the pancreas (eg, gastrinoma, insulinoma, glucagonoma, VIPoma, somatostatinoma) are summarized under *Neuroendocrine Tumors of the Pancreas*, above. The workup for pancreatic NETs in the context of MEN1 is similar to that for sporadic pancreatic NETs. Abdominal, with or without pelvis, multiphasic CT or MRI is recommended. Imaging with EUS and SSR-based imaging can be used as appropriate if there are equivocal CT findings. In particular, EUS is recommended if resection is being considered to preoperatively assess and localize tumors. For details on the evaluation for pancreatic tumors, see *Neuroendocrine Tumors of the Pancreas*, above.

Evaluation for Pituitary Tumors in MEN1

Pituitary or sella MRI with contrast is recommended when evaluating for pituitary tumors. Various laboratory tests are also used to evaluate for suspected pituitary tumors. The panel lists serum prolactin and insulin-like growth factor 1 (IGF-1) levels among recommended tests (category 2B). Elevated prolactin levels are indicative of prolactinoma, and increased IGF-1 occurs in acromegaly.

Additional biochemical evaluation that can be considered includes measurement of thyroid-stimulating hormone (TSH [free T4]), produced by some adenomas, and luteinizing hormone (LH) and follicle-stimulating hormone (FSH). Screening for Cushing syndrome may also be considered.

Evaluation for Bronchial/Thymic Tumors in MEN1

Chest CT with contrast and abdominal/pelvic multiphasic CT or MRI are recommended to evaluate for bronchopulmonary or thymic tumors in patients with MEN1. Other biochemical evaluation should be done as clinically indicated.

Genetic Counseling/Testing in MEN1

Genetic counseling and *MEN1* genetic testing should be offered to individuals with a clinical diagnosis of MEN1 (see *Evaluation of MEN1 Syndromes*, above) and to at-risk relatives of individuals with known germline *MEN1* mutations.^{387,388} Genetic risk evaluation is also recommended in a patient with clinical suspicion for MEN1 with two or more of the following, or one of the following and a family history of one or more of the following: primary hyperparathyroidism, duodenal/pancreatic NET, pituitary adenoma, or foregut carcinoid (bronchial, thymic, or gastric). It should be noted that a germline *MEN1* mutation is uncommon in individuals with a single MEN1-associated tumor and no family history. Only 10% of patients with MEN1 have a *de novo* germline mutation in *MEN1*, and thus no family history of MEN1-associated tumors.

For patients with a clinical diagnosis of MEN1 and a negative MEN1 genetic test result, physicians should consider having the patients and their first-degree family members follow the related surveillance recommendations (See *MEN1 Surveillance*, below).

Primary Treatment of MEN1 Syndromes

NCCN

Primary therapy of locoregional disease in patients with MEN1 focuses on treatment of the specific hormonal syndrome and/or treatment of the underlying hyperplasia or tumor. When a patient presents with hyperparathyroidism and pancreatic NETs, the hyperparathyroidism is usually treated first. A consultation with an endocrinologist for all patients with MEN1 should be considered.

Primary Treatment of Parathyroid Tumors in MEN1

Treatment options for parathyroid hyperplasia in patients with MEN1 include subtotal parathyroidectomy with or without thymectomy (the bilateral upper thymus is a common site of ectopic parathyroid glands and thymic NETs) with or without cryopreservation of parathyroid tissue. Total parathyroidectomy with autotransplantation of parathyroid tissue with or without thymectomy, and with or without cryopreservation of parathyroid glands, is another recommended option.³⁹⁴⁻³⁹⁶ A randomized, prospective trial compared these surgical approaches in 32 patients with MEN1 and hyperparathyroidism.³⁹⁷ No significant differences were observed in outcomes including recurrent hyperparathyroidism. Adverse outcomes include persistent hyperparathyroidism (2%–5%) and hypocalcemia (1%) because of inadequate or excessive resection, respectively, even by expert surgeons. Additionally, postoperative bleeding or hoarseness due to injury to the recurrent laryngeal nerve may occur in about 1% of patients.

Primary Treatment of Pancreatic Tumors in MEN1

Treatment of pancreatic NETs associated with MEN1 is similar to sporadic pancreatic NETs and focuses on surgical excision preceded by medical management if necessary (see relevant site-specific recommendations in *Neuroendocrine Tumors of the Pancreas*, above). However, in contrast to patients with sporadic disease where a tumor is usually solitary, pancreatic NETs associated with MEN1 are frequently multiple.³⁹⁸ Removal of a

single functioning tumor, although a reasonable approach for sporadic tumors, may miss additional tumors in the setting of MEN1. MEN1- associated metastatic pancreatic NETs are often slower growing than metastatic sporadic tumors. Observation can be considered for non-functioning, indolent tumors. Surgical resection should be considered in cases of: 1) symptomatic functional tumors refractory to medical management; 2) a tumor larger than 1 to 2 cm in size; or 3) a tumor with a relatively rapid rate of growth over 6 to 12 months. The panel recommends endoscopy with EUS prior to pancreatic surgery to preoperatively assess and localize tumors.

For clinically significant progressive disease or symptomatic patients, treatment options are as for metastatic disease in the sporadic setting (see *Management of Locoregional Advanced and/or Metastatic Neuroendocrine Tumors of the Pancreas*, above).

All patients who might require splenectomy should receive trivalent vaccine (ie, pneumococcus, *haemophilus influenzae b*, meningococcal group C) preoperatively. Furthermore, in patients undergoing abdominal surgery in whom octreotide or lanreotide treatment is planned, prophylactic cholecystectomy can be considered due to a higher risk of cholelithiasis in patients receiving somatostatin analogs.¹¹⁵ Metastatic disease in patients with MEN1 is treated as in patients with NETs arising sporadically, according to the appropriate tumor type.

Primary Treatment of Pituitary Tumors in MEN1

The panel recommends consultation with endocrinology for the treatment of patients with pituitary tumors associated with MEN1, including those with prolactinoma, Cushing syndrome, acromegaly, and nonfunctioning tumors.

National Comprehensive NCCN Guidelines Version 2.2022 Cancer Network[®] Neuroendocrine and Adrenal Tumors

Primary Treatment of Bronchial/Thymic Tumors in MEN1

The recommendations for the workup and treatment of bronchopulmonary and thymic tumors are the same as for patients with sporadic disease (see *Neuroendocrine Tumors of the Gastrointestinal Tract (Well-Differentiated Grade 1/2), Lung, and Thymus* in the algorithm).

MEN1 Surveillance

NCCN

All patients with MEN1 should be followed for the development or progression of MEN1-associated tumors, regardless of previous tumors or treatments. In contrast to sporadic hyperparathyroidism, patients with familial hyperparathyroidism (including MEN1), isolated familial hyperparathyroidism, or hyperparathyroidism associated with jaw tumor syndrome are more likely to develop recurrent disease.³⁹⁹ Consider referral to an endocrinologist. The patients are also more likely to have or develop new parathyroid carcinomas, pancreatic NETs, pituitary tumors, and/or bronchial/thymic tumors. Carcinoid (neuroendocrine) tumors occur in approximately 3% of patients with MEN1.³⁸⁸ Bronchial NETs occur more frequently in females, while thymic NETs occur more frequently in males. In addition, smokers appear to be at increased risk for the development of thymic NETs.³⁸⁸ In one prospective study, the authors compared the use of lanreotide to active surveillance in patients with MEN1-associated pancreatic NETs less than 2 cm.⁴⁰⁰ The results revealed that lanreotide treatment significantly improves the median PFS (median not reached vs. 40 months).

The panel recommends annual calcium and serum PTH levels to screen for parathyroid tumors. If calcium levels rise, 25-OH vitamin D should be measured and imaging with neck ultrasound and/or parathyroid sestamibi with SPECT scan (SPECT-CT preferred) or 4D-CT should be performed. Cross-sectional CT or MRI with contrast of the neck can also be considered. MRI over CT should be considered to minimize radiation risks. Surveillance for MEN-1–associated pancreatic NETs is accomplished by following serum hormones as symptoms indicate or if they were previously elevated. Cross-sectional imaging with abdominal/pelvic CT or MRI with contrast every 1 to 3 years or serial EUS can also be considered in patients with MEN1.

Surveillance for pituitary tumors includes a pituitary or sella MRI with contrast of the pituitary every 3 to 5 years. Prolactin, IGF-1, and other previously abnormal pituitary hormones should be followed every 3 to 5 years or as symptoms indicate.

For surveillance of bronchial or thymic NETs, the panel suggests that cross-sectional chest CT or MRI with contrast be considered every 1 to 3 years. MRI over CT should be considered to minimize radiation risks.

All close family members of patients with MEN1 should receive genetic counseling, and genetic testing should be considered as described above.

MEN2 and Familial MTC

MEN2 can be further subdivided into MEN2A (Sipple syndrome) and MEN2B based on the spectrum of accompanying endocrine tumors and disorders. MTC is seen in nearly all patients with MEN2A and MEN2B and is often the first manifestation of the syndrome.²⁰⁶ Patients with MEN2A may also have or develop pheochromocytoma (usually bilateral, 50%) and hyperparathyroidism (about 25%).²⁰⁶ Some patients with MEN2A have lichen planus amyloidosis or Hirschsprung disease. Most patients with MEN2B have mucosal neuromas or intestinal ganglioneuromas in addition to MTC; 50% of these patients have pheochromocytoma, but almost none have hyperparathyroidism (<1%).²⁰⁶ Nearly all patients with MEN2B have Marfanoid habitus and/or poor dentition. Some patients also have ectopic lenses in the eye or very flexible joints.

MTC is a calcitonin-secreting tumor of the parafollicular or C cells of the thyroid, accounting for about 4% to 7% of thyroid cancers but about 15% of all thyroid cancer deaths. About 75% of MTC cases are sporadic, whereas approximately 25% are considered familial or hereditary. Familial MTC associated with MEN2 normally arises in the first to third decades of life, but sporadic MTC is typically diagnosed in the fourth to fifth decades of life. All types of familial MTC are typically multifocal and preceded by C-cell hyperplasia; however, sporadic MTC is usually unifocal. Familial MTC arising in the absence of other endocrine malignancies or disorders is the least aggressive, whereas MTC associated with MEN2B is the most aggressive. MEN2A, MEN2B, and familial MTC are all autosomal-dominant inherited diseases and are associated with germline mutations of the proto-oncogene, *RET*.^{9,401}

The initial symptoms associated with MEN2A and MEN2B include a mass in the thyroid gland (with or without adjacent central or lateral cervical lymph node adenopathy) and, less frequently, symptoms of excess hormone production related to MTC (such as diarrhea and facial flushing), pheochromocytoma (headaches, increased perspiration, and rapid heart rate), or hyperparathyroidism.

For a full discussion of the management of MTC, consult the NCCN Guidelines for Medullary Thyroid Cancer (available at <u>www.NCCN.org</u>). The following discussion focuses on the presentation of MEN2 and on the issues unique to MTC in this setting.

Evaluation of MEN2A, MEN2B, and Familial MTC

NCCN

A clinical diagnosis of MEN2A includes findings of two or more MEN2Aassociated tumors (MTC, pheochromocytoma, or hyperparathyroidism) in a single individual or in first-degree relatives.^{402,403} A clinical diagnosis of MEN2B includes the presence of MTC, pheochromocytoma, mucosal neuromas of the lips and tongue, medullated corneal nerve fibers, distinctive facies with enlarged lips, Marfanoid body habitus, or the inability to cry tears.^{402,403} For patients known or suspected to have MEN2A or MEN2B, a clinical evaluation includes: 1) biochemical tests evaluating hormone levels; 2) imaging tests to localize MEN2-associated tumors; and 3) genetic counseling and testing for inherited genetic syndromes.

Before surgical resection of MTC in these patients, basal calcitonin and carcinoembryonic antigen (CEA) levels should be measured, because these test results help guide the extent of nodal dissection required, particularly in patients with occult disease detected by screening. Patients with low calcitonin and high CEA levels usually have more aggressive tumors. Neck ultrasound of thyroid and cervical lymph nodes should also be performed to document intrathyroidal tumors and to possibly identify cervical lymph node metastases.

Patients with MEN2 should be evaluated for a coexisting pheochromocytoma (see *Evaluation for Pheochromocytomas/ Paragangliomas*, above) before administration of anesthetic or before any invasive procedure. Because patients with pheochromocytoma have persistent vasoconstriction, medical therapy (ie, alpha blockade with volume repletion, high salt diet, additional therapy as needed) is required preoperatively (see *Primary Treatment of Pheochromocytomas/Paragangliomas*, above).

For patients with MEN2 who have a parathyroid tumor, serum calcium level should be measured. If it is found to be elevated, PTH and 25-OH vitamin D levels should be measured. A neck ultrasound, sestamibi scan with SPECT, or 4D-CT can also be performed as appropriate. Preference of scan will depend on institutional practice/protocol.

Genetic Counseling/Testing in MEN2

Genetic counseling and *RET* genetic testing should be offered to individuals with MTC or primary C-cell hyperplasia or a clinical diagnosis of MEN2 (see *Evaluation of MEN2A, MEN2B, and Familial MTC*,

above).^{402,403} Genetic counseling and testing should also be offered to atrisk relatives of an individual with a known germline *RET* mutation at a very young age.^{402,403} Surveillance should start by age 11 for children in the American Thyroid Association high and highest risk categories and by age 16 in children in the moderate risk category.⁴⁰⁴ Surveillance comprises an annual measurement of plasma-free metanephrines or 24-hour urine for fractionated metanephrines and adrenal imaging in patients with positive biochemical results.⁴⁰⁴ All patients with MTC should be tested for germline mutation of the *RET* oncogene even if the family history is not suggestive of a hereditary syndrome, because about 50% of patients with presumed sporadic MTC have a *de novo* germline mutation.⁴⁰³

For patients with a clinical diagnosis of MEN2 and a negative *RET* genetic test result, physicians should consider having the patients follow the related surveillance recommendations. This also applies to at-risk relatives even if the affected relative had a negative test result or no genetic testing.⁴⁰² See *MEN2 Surveillance*, below.

Primary Treatment of MEN2A, MEN2B, and Familial MTC

NCCN

In patients with a positive *RET* oncogene test who are otherwise asymptomatic, prophylactic thyroidectomy is performed during the first 5 years of life depending on the aggressiveness of the inherited *RET* mutation or at diagnosis,^{402,405-407} as detailed in the NCCN Guidelines for Medullary Thyroid Carcinoma (available at <u>www.NCCN.org</u>).

The treatment of MTC associated with MEN2 is similar to the management of its sporadic counterpart (see the NCCN Guidelines for Medullary Thyroid Carcinoma, available at <u>www.NCCN.org</u>). However, patients with familial disease are much more likely to have bilateral thyroid carcinomas. In addition, patients may have synchronous pheochromocytoma and MTC. In these cases, resection of pheochromocytoma should take priority over thyroidectomy. Patients with MEN2 and familial MTC may be prone to hypoparathyroidism because the thyroid gland is often already removed prophylactically or for treatment of C-cell hyperplasia or MTC. The consensus of the panel is for parathyroidectomy of abnormal glands. Subtotal parathyroidectomy is recommended when all glands appear abnormal. Some surgeons recommend prophylactic parathyroidectomy of all normal parathyroid glands with immediate autotransplantation in patients with MTC, while others believe the risk of hypoparathyroidism with this approach (about 6%) is too high to warrant the procedure. If a normal parathyroid gland is not preserved in situ in patients with MEN2A, it can be autotransplanted to the forearm, since recurrent primary hyperparathyroidism occurs in almost 20% of these patients. If hyperparathyroidism recurs with a documented elevated PTH level in the ipsilateral basilic vein, the tumor can be removed or subtotally resected.

Management of patients with pheochromocytoma and MEN2 is similar to that of pheochromocytoma in other settings. As patients with MEN2 have an appreciable risk for bilateral tumors, a cortical-sparing adrenalectomy may be considered. An interesting retrospective, population-based, observational study of 563 patients with MEN2 and pheochromocytoma from 30 centers across three continents found that adrenal-sparing resections led to similar rates of recurrence with lower rates of adrenal insufficiency or steroid dependency (43% vs. 86%).⁴⁰⁸ More studies are needed, however, before this approach can be routinely recommended.

MEN2 Surveillance

Follow-up surveillance is described in the NCCN Guidelines for Medullary Thyroid Carcinoma (available at <u>www.NCCN.org</u>) for patients with *RET* mutations treated for MTC or for patients who have undergone parathyroidectomy. Follow-up for treatment of pheochromocytomas in these patients is similar to patients who have sporadic disease (see *Surveillance of Pheochromocytomas/Paragangliomas* above).

National Comprehensive NCCN Guidelines Version 2.2022 Cancer Network[®] Neuroendocrine and Adrenal Tumors

Future Trial Design

NCCN

Recent successes have shown that large randomized controlled trials studying treatments for NETs can provide practice-changing results. Current recommendations for clinical trials in NETs include the following⁴⁰⁹:

- Pancreatic NETs should be studied separately from tumors in other locations.
- Well-differentiated and poorly differentiated NECs should be studied in separate trials.
- PFS is an appropriate primary endpoint for phase III trials and many phase II trials.
- Trials studying treatment for hormonal symptoms are as critical as those assessing effects on tumor progression and should include quality-of-life endpoints.

Rigorous studies will allow continued progress in the development of improved treatments for patients with NETs.

National NCCN Cancer **Network**[®]

Comprehensive NCCN Guidelines Version 2.2022 Neuroendocrine and Adrenal Tumors

References

1. Yao JC, Hassan M, Phan A, et al. One hundred years after "carcinoid": epidemiology of and prognostic factors for neuroendocrine tumors in 35,825 cases in the United States. J Clin Oncol 2008;26:3063-3072. Available at: https://www.ncbi.nlm.nih.gov/pubmed/18565894.

Dasari A, Shen C, Halperin D, et al. Trends in the incidence. prevalence, and survival outcomes in patients with neuroendocrine tumors in the United States. JAMA Oncol 2017;3:1335-1342. Available at: https://www.ncbi.nlm.nih.gov/pubmed/28448665.

3. Fraenkel M, Kim M, Faggiano A, et al. Incidence of gastroenteropancreatic neuroendocrine tumours: a systematic review of the literature. Endocr Relat Cancer 2014;21:R153-163. Available at: https://www.ncbi.nlm.nih.gov/pubmed/24322304.

4. Tsikitis VL, Wertheim BC, Guerrero MA. Trends of incidence and survival of gastrointestinal neuroendocrine tumors in the United States: a seer analysis. J Cancer 2012;3:292-302. Available at: https://www.ncbi.nlm.nih.gov/pubmed/22773933.

5. Hallet J, Law CH, Cukier M, et al. Exploring the rising incidence of neuroendocrine tumors: a population-based analysis of epidemiology, metastatic presentation, and outcomes. Cancer 2015;121:589-597. Available at: https://www.ncbi.nlm.nih.gov/pubmed/25312765.

6. Anlauf M, Garbrecht N, Bauersfeld J, et al. Hereditary neuroendocrine tumors of the gastroenteropancreatic system. Virchows Arch 2007;451 Suppl 1:S29-38. Available at: https://www.ncbi.nlm.nih.gov/pubmed/17684762.

7. Larson AM, Hedgire SS, Deshpande V, et al. Pancreatic neuroendocrine tumors in patients with tuberous sclerosis complex. Clin Genet 2012:82:558-563. Available at:

https://www.ncbi.nlm.nih.gov/pubmed/22035404.

8. Marx S, Spiegel AM, Skarulis MC, et al. Multiple endocrine neoplasia type 1: clinical and genetic topics. Ann Intern Med 1998;129:484-494. Available at: https://www.ncbi.nlm.nih.gov/pubmed/9735087.

9. Donis-Keller H, Dou S, Chi D, et al. Mutations in the RET protooncogene are associated with MEN 2A and FMTC. Hum Mol Genet 1993:2:851-856. Available at: https://www.ncbi.nlm.nih.gov/pubmed/8103403.

10. Jenson RT, Norton JA. Carcinoid Tumors and Carcinoid Syndrome. In: DeVita VT, Hellman S, Rosenberg SA, eds. Cancer: Principles and Practice of Oncology Vol. Vol 2 (ed 6). Philadelphia, Pa: Lippincott Williams and Wilkins: 2001:1813-1826.

11. Joynt KE, Moslehi JJ, Baughman KL. Paragangliomas: etiology, presentation, and management. Cardiol Rev 2009;17:159-164. Available at: https://www.ncbi.nlm.nih.gov/pubmed/19525677.

12. Klimstra DS, Arnold R, Capella C, et al. Neuroendocrine Neoplasms of the Pancreas. In: Bosman FT, Carneiro, F., Hruban, R. H., Theise, N.D., ed. WHO Classification of Tumours of the Digestive System (ed 4th). Lyon: IARC; 2010:322-326.

13. U.S. National Library of Medicine-Key MEDLINE® Indicators. Available at: http://www.nlm.nih.gov/bsd/bsd_key.html. Accessed April 26, 2016.

14. Klimstra DS, Kloppel G, La Rosa S, et al. WHO Classification of Tumors. Digestive System Tumours. (ed 5th): International Agency for Research on Cancer: 2019.

15. WHO Classification of Tumours of Endocrine Organs. Vol. 10 (ed 4). Lyon, France: International Agency for Research on Cancer (IARC); 2017.

16. Rindi G, Kloppel G, Alhman H, et al. TNM staging of foregut (neuro)endocrine tumors: a consensus proposal including a grading system. Virchows Arch 2006;449:395-401. Available at: https://www.ncbi.nlm.nih.gov/pubmed/16967267.

National Comprehensive NCCN Guidelines Version 2.2022 Cancer Network[®] Neuroendocrine and Adrenal Tumors

17. Rindi G, Kloppel G, Couvelard A, et al. TNM staging of midgut and hindgut (neuro) endocrine tumors: a consensus proposal including a grading system. Virchows Arch 2007;451:757-762. Available at: <u>https://www.ncbi.nlm.nih.gov/pubmed/17674042</u>.

NCCN

18. Marchevsky AM, Hendifar A, Walts AE. The use of Ki-67 labeling index to grade pulmonary well-differentiated neuroendocrine neoplasms: current best evidence. Mod Pathol 2018;31:1523-1531. Available at: https://www.ncbi.nlm.nih.gov/pubmed/29802361.

19. Rindi G, Klimstra DS, Abedi-Ardekani B, et al. A common classification framework for neuroendocrine neoplasms: an International Agency for Research on Cancer (IARC) and World Health Organization (WHO) expert consensus proposal. Mod Pathol 2018;31:1770-1786. Available at: https://www.ncbi.nlm.nih.gov/pubmed/30140036.

20. Hochwald SN, Zee S, Conlon KC, et al. Prognostic factors in pancreatic endocrine neoplasms: an analysis of 136 cases with a proposal for low-grade and intermediate-grade groups. J Clin Oncol 2002;20:2633-2642. Available at: <u>https://www.ncbi.nlm.nih.gov/pubmed/12039924</u>.

21. Panzuto F, Boninsegna L, Fazio N, et al. Metastatic and locally advanced pancreatic endocrine carcinomas: analysis of factors associated with disease progression. J Clin Oncol 2011;29:2372-2377. Available at: <u>https://www.ncbi.nlm.nih.gov/pubmed/21555696</u>.

22. Panzuto F, Nasoni S, Falconi M, et al. Prognostic factors and survival in endocrine tumor patients: comparison between gastrointestinal and pancreatic localization. Endocr Relat Cancer 2005;12:1083-1092. Available at: <u>http://www.ncbi.nlm.nih.gov/pubmed/16322345</u>.

23. Pape UF, Jann H, Muller-Nordhorn J, et al. Prognostic relevance of a novel TNM classification system for upper gastroenteropancreatic neuroendocrine tumors. Cancer 2008;113:256-265. Available at: https://www.ncbi.nlm.nih.gov/pubmed/18506737.

24. Rindi G, Bordi C, La Rosa S, et al. Gastroenteropancreatic (neuro)endocrine neoplasms: the histology report. Dig Liver Dis 2011;43

Suppl 4:S356-360. Available at: https://www.ncbi.nlm.nih.gov/pubmed/21459341.

25. Basturk O, Yang Z, Tang LH, et al. The high-grade (WHO G3) pancreatic neuroendocrine tumor category is morphologically and biologically heterogenous and includes both well differentiated and poorly differentiated neoplasms. Am J Surg Pathol 2015;39:683-690. Available at: <u>https://www.ncbi.nlm.nih.gov/pubmed/25723112</u>.

26. van Velthuysen ML, Groen EJ, van der Noort V, et al. Grading of neuroendocrine neoplasms: mitoses and Ki-67 are both essential. Neuroendocrinology 2014;100:221-227. Available at: <u>https://www.ncbi.nlm.nih.gov/pubmed/25358267</u>.

27. Travis WD, Colby TV, Corrin B, et al. Histological typing of lung and pleural tumours (ed 3): Springer-Verlag Berlin Heidelberg; 1999.

28. WHO Classification of Tumours of the Lung, Pleura, Thymus and Heart. Vol. 7 (ed 4th). Lyon, France: International Agency for Research on Cancer (IARC); 2015.

29. Marx A, Shimosato Y, Kuo TT, et al. Thymic neuroendocrine tumours. In: Travis WD BE, Muller-Hermelink HK, Harris CC, ed. WHO Classification of Tumours of the Lung, Pleura, Thymus and Heart. Lyon: IARC; 2004.

30. Beasley MB, Thunnissen FB, Hasleton PS, et al. Carcinoid tumour. In: Travis WD BE, Muller-Hermelink HK, Harris CC, ed. WHO Classification of Tumours of the Lung, Pleura, Thymus and Heart. Lyon: IARC; 2004.

31. Righi L, Gatti G, Volante M, Papotti M. Lung neuroendocrine tumors: pathological characteristics. J Thorac Dis 2017;9:S1442-S1447. Available at: <u>https://www.ncbi.nlm.nih.gov/pubmed/29201447</u>.

32. Klimstra DS. Pathology reporting of neuroendocrine tumors: essential elements for accurate diagnosis, classification, and staging. Semin Oncol 2013;40:23-36. Available at:

https://www.ncbi.nlm.nih.gov/pubmed/23391110.

National Comprehensive NCCN Guidelines Version 2.2022 Cancer Network[®] Neuroendocrine and Adrenal Tumors

33. Kulke MH. Are neuroendocrine tumors going mainstream? J Clin Oncol 2013;31:404-405. Available at: https://www.ncbi.nlm.nih.gov/pubmed/23248246.

NCCN

34. Sorbye H, Welin S, Langer SW, et al. Predictive and prognostic factors for treatment and survival in 305 patients with advanced gastrointestinal neuroendocrine carcinoma (WHO G3): the NORDIC NEC study. Ann Oncol 2013;24:152-160. Available at: https://www.ncbi.nlm.nih.gov/pubmed/22967994.

35. Scarpa A, Mantovani W, Capelli P, et al. Pancreatic endocrine tumors: improved TNM staging and histopathological grading permit a clinically efficient prognostic stratification of patients. Mod Pathol 2010;23:824-833. Available at: <u>https://www.ncbi.nlm.nih.gov/pubmed/20305616</u>.

36. Strosberg JR, Weber JM, Feldman M, et al. Prognostic validity of the American Joint Committee on Cancer staging classification for midgut neuroendocrine tumors. J Clin Oncol 2013;31:420-425. Available at: https://www.ncbi.nlm.nih.gov/pubmed/23248248.

37. Edge SB, Byrd DR, Compton CC, et al., eds. AJCC Cancer Staging Manual (ed 7th). New York: Springer; 2010.

38. Amin MB, Edge SB, Greene FL, et al. AJCC Cancer Staging Manual, 8th edition. New York: Springer; 2017.

39. Chagpar R, Chiang YJ, Xing Y, et al. Neuroendocrine tumors of the colon and rectum: prognostic relevance and comparative performance of current staging systems. Ann Surg Oncol 2013;20:1170-1178. Available at: <u>https://www.ncbi.nlm.nih.gov/pubmed/23212760</u>.

40. Landry CS, Woodall C, Scoggins CR, et al. Analysis of 900 appendiceal carcinoid tumors for a proposed predictive staging system. Arch Surg 2008;143:664-670; discussion 670. Available at: <u>https://www.ncbi.nlm.nih.gov/pubmed/18645109</u>.

41. Landry CS, Brock G, Scoggins CR, et al. A proposed staging system for rectal carcinoid tumors based on an analysis of 4701 patients. Surgery

2008;144:460-466. Available at: https://www.ncbi.nlm.nih.gov/pubmed/18707046.

42. Landry CS, Brock G, Scoggins CR, et al. A proposed staging system for small bowel carcinoid tumors based on an analysis of 6,380 patients. Am J Surg 2008;196:896-903; discussion 903. Available at: https://www.ncbi.nlm.nih.gov/pubmed/19095106.

43. Landry CS, Brock G, Scoggins CR, et al. Proposed staging system for colon carcinoid tumors based on an analysis of 2,459 patients. J Am Coll Surg 2008;207:874-881. Available at: https://www.ncbi.nlm.nih.gov/pubmed/19183534.

44. Landry CS, Brock G, Scoggins CR, et al. A proposed staging system for gastric carcinoid tumors based on an analysis of 1,543 patients. Ann Surg Oncol 2009;16:51-60. Available at: https://www.ncbi.nlm.nih.gov/pubmed/18953609.

45. Li X, Gou S, Liu Z, et al. Assessment of the American Joint Commission on Cancer 8th edition staging system for patients with pancreatic neuroendocrine tumors: A Surveillance, Epidemiology, and End Results analysis. Cancer Med 2018;7:626-634. Available at: https://www.ncbi.nlm.nih.gov/pubmed/29380547.

46. Kim MK, Warner RR, Roayaie S, et al. Revised staging classification improves outcome prediction for small intestinal neuroendocrine tumors. J Clin Oncol 2013;31:3776-3781. Available at: https://www.ncbi.nlm.nih.gov/pubmed/24043726.

47. Curran T, Pockaj BA, Gray RJ, et al. Importance of lymph node involvement in pancreatic neuroendocrine tumors: impact on survival and implications for surgical resection. J Gastrointest Surg 2015;19:152-160; discussion 160. Available at:

https://www.ncbi.nlm.nih.gov/pubmed/25118642.

48. Qadan M, Ma Y, Visser BC, et al. Reassessment of the current American Joint Committee on Cancer staging system for pancreatic neuroendocrine tumors. J Am Coll Surg 2014;218:188-195. Available at: https://www.ncbi.nlm.nih.gov/pubmed/24321190.

National Comprehensive NCCN Guidelines Version 2.2022 Cancer Network[®] Neuroendocrine and Adrenal Tumors

49. Strosberg JR, Cheema A, Weber J, et al. Prognostic validity of a novel American Joint Committee on Cancer Staging Classification for pancreatic neuroendocrine tumors. J Clin Oncol 2011;29:3044-3049. Available at: <u>https://www.ncbi.nlm.nih.gov/pubmed/21709192</u>.

50. Bilimoria KY, Bentrem DJ, Merkow RP, et al. Application of the pancreatic adenocarcinoma staging system to pancreatic neuroendocrine tumors. J Am Coll Surg 2007;205:558-563. Available at: <u>https://www.ncbi.nlm.nih.gov/pubmed/17903729</u>.

51. Halfdanarson TR, Rabe KG, Rubin J, Petersen GM. Pancreatic neuroendocrine tumors (PNETs): incidence, prognosis and recent trend toward improved survival. Ann Oncol 2008;19:1727-1733. Available at: <u>https://www.ncbi.nlm.nih.gov/pubmed/18515795</u>.

52. Ballian N, Loeffler AG, Rajamanickam V, et al. A simplified prognostic system for resected pancreatic neuroendocrine neoplasms. HPB (Oxford) 2009;11:422-428. Available at:

https://www.ncbi.nlm.nih.gov/pubmed/19768147.

NCCN

53. Klimstra DS, Modlin IR, Adsay NV, et al. Pathology reporting of neuroendocrine tumors: application of the Delphic consensus process to the development of a minimum pathology data set. Am J Surg Pathol 2010;34:300-313. Available at: <u>https://www.ncbi.nlm.nih.gov/pubmed/20118772</u>.

54. Modlin IM, Kidd M, Malczewska A, et al. The NETest: The clinical utility of multigene blood analysis in the diagnosis and management of neuroendocrine tumors. Endocrinol Metab Clin North Am 2018;47:485-504. Available at: <u>https://www.ncbi.nlm.nih.gov/pubmed/30098712</u>.

55. Al-Toubah T, Cives M, Valone T, et al. Sensitivity and specificity of the NETest: A validation study. Neuroendocrinology 2020. Available at: <u>https://www.ncbi.nlm.nih.gov/pubmed/32615553</u>.

56. Qian ZR, Ter-Minassian M, Chan JA, et al. Prognostic significance of MTOR pathway component expression in neuroendocrine tumors. J Clin Oncol 2013;31:3418-3425. Available at: <u>https://www.ncbi.nlm.nih.gov/pubmed/23980085</u>.

57. Francis JM, Kiezun A, Ramos AH, et al. Somatic mutation of CDKN1B in small intestine neuroendocrine tumors. Nat Genet 2013;45:1483-1486. Available at: <u>https://www.ncbi.nlm.nih.gov/pubmed/24185511</u>.

58. Kim HS, Lee HS, Nam KH, et al. p27 loss is associated with poor prognosis in gastroenteropancreatic neuroendocrine tumors. Cancer Res Treat 2014;46:383-392. Available at: https://www.ncbi.nlm.nih.gov/pubmed/25036575.

59. Khan MS, Kirkwood A, Tsigani T, et al. Circulating tumor cells as prognostic markers in neuroendocrine tumors. J Clin Oncol 2013;31:365-372. Available at: <u>https://www.ncbi.nlm.nih.gov/pubmed/23248251</u>.

60. Oberg K, Modlin IM, De Herder W, et al. Consensus on biomarkers for neuroendocrine tumour disease. Lancet Oncol 2015;16:e435-e446. Available at: <u>https://www.ncbi.nlm.nih.gov/pubmed/26370353</u>.

61. Alexandraki KI, Grossman AB. The ectopic ACTH syndrome. Rev Endocr Metab Disord 2010;11:117-126. Available at: <u>https://www.ncbi.nlm.nih.gov/pubmed/20544290</u>.

62. Neary NM, Lopez-Chavez A, Abel BS, et al. Neuroendocrine ACTHproducing tumor of the thymus--experience with 12 patients over 25 years. J Clin Endocrinol Metab 2012;97:2223-2230. Available at: https://www.ncbi.nlm.nih.gov/pubmed/22508705.

63. Pasieka JL, McKinnon JG, Kinnear S, et al. Carcinoid syndrome symposium on treatment modalities for gastrointestinal carcinoid tumours: symposium summary. Can J Surg 2001;44:25-32. Available at: <u>https://www.ncbi.nlm.nih.gov/pubmed/11220795</u>.

64. Palaniswamy C, Frishman WH, Aronow WS. Carcinoid heart disease. Cardiol Rev 2012;20:167-176. Available at: <u>https://www.ncbi.nlm.nih.gov/pubmed/22314145</u>.

65. Choti MA, Bobiak S, Strosberg JR, et al. Prevalence of functional tumors in neuroendocrine carcinoma: An analysis from the NCCN NET database [abstract]. ASCO Meeting Abstracts 2012;30:4126. Available at: <u>http://meetinglibrary.asco.org/content/98670-114</u>.

National Comprehensive NCCN Guidelines Version 2.2022 Cancer Network[®] Neuroendocrine and Adrenal Tumors

66. Soga J, Yakuwa Y, Osaka M. Carcinoid syndrome: a statistical evaluation of 748 reported cases. J Exp Clin Cancer Res 1999;18:133-141. Available at: <u>https://www.ncbi.nlm.nih.gov/pubmed/10464698</u>.

NCCN

67. Thorson AH. Studies on carcinoid disease. Acta Med Scand Suppl 1958;334:1-132. Available at: https://www.ncbi.nlm.nih.gov/pubmed/13544882.

68. Oberg KE, Reubi JC, Kwekkeboom DJ, Krenning EP. Role of somatostatins in gastroenteropancreatic neuroendocrine tumor development and therapy. Gastroenterology 2010;139:742-753, 753 e741. Available at: <u>https://www.ncbi.nlm.nih.gov/pubmed/20637207</u>.

69. Gabriel M, Decristoforo C, Kendler D, et al. 68Ga-DOTA-Tyr3octreotide PET in neuroendocrine tumors: comparison with somatostatin receptor scintigraphy and CT. J Nucl Med 2007;48:508-518. Available at: <u>https://www.ncbi.nlm.nih.gov/pubmed/17401086</u>.

70. Sadowski SM, Neychev V, Millo C, et al. Prospective study of 68Ga-DOTATATE positron emission tomography/computed tomography for detecting gastro-entero-pancreatic neuroendocrine tumors and unknown primary sites. J Clin Oncol 2016;34:588-596. Available at: <u>https://www.ncbi.nlm.nih.gov/pubmed/26712231</u>.

71. Srirajaskanthan R, Kayani I, Quigley AM, et al. The role of 68Ga-DOTATATE PET in patients with neuroendocrine tumors and negative or equivocal findings on 111In-DTPA-octreotide scintigraphy. J Nucl Med 2010;51:875-882. Available at:

https://www.ncbi.nlm.nih.gov/pubmed/20484441

72. Haug AR, Cindea-Drimus R, Auernhammer CJ, et al. Neuroendocrine tumor recurrence: diagnosis with 68Ga-DOTATATE PET/CT. Radiology 2014;270:517-525. Available at: <u>https://www.ncbi.nlm.nih.gov/pubmed/24056402</u>.

73. Haug AR, Cindea-Drimus R, Auernhammer CJ, et al. The role of 68Ga-DOTATATE PET/CT in suspected neuroendocrine tumors. J Nucl Med 2012;53:1686-1692. Available at: <u>https://www.ncbi.nlm.nih.gov/pubmed/22984220</u>.

74. Singh S, Poon R, Wong R, Metser U. 68Ga PET imaging in patients with neuroendocrine tumors: A systematic review and meta-analysis. Clin Nucl Med 2018;43:802-810. Available at: <u>https://www.ncbi.nlm.nih.gov/pubmed/30247209</u>.

75. Deppen SA, Liu E, Blume JD, et al. Safety and efficacy of 68Ga-DOTATATE PET/CT for diagnosis, staging, and treatment management of neuroendocrine tumors. J Nucl Med 2016;57:708-714. Available at: <u>https://www.ncbi.nlm.nih.gov/pubmed/26769865</u>.

76. Hope TA, Bergsland EK, Bozkurt MF, et al. Appropriate use criteria for somatostatin receptor PET imaging in neuroendocrine tumors. J Nucl Med 2018;59:66-74. Available at: https://www.ncbi.nlm.nih.gov/pubmed/29025982.

77. Ayati N, Lee ST, Zakavi R, et al. Long-acting somatostatin analog therapy differentially alters (68)Ga-DOTATATE uptake in normal tissues compared with primary tumors and metastatic lesions. J Nucl Med 2018;59:223-227. Available at:

https://www.ncbi.nlm.nih.gov/pubmed/28729431.

78. Yang X, Yang Y, Li Z, et al. Diagnostic value of circulating chromogranin a for neuroendocrine tumors: a systematic review and metaanalysis. PLoS One 2015;10:e0124884. Available at: <u>https://www.ncbi.nlm.nih.gov/pubmed/25894842</u>.

79. Florez JC, Shepard JA, Kradin RL. Case records of the Massachusetts General Hospital. Case 17-2013. A 56-year-old woman with poorly controlled diabetes mellitus and fatigue. N Engl J Med 2013;368:2126-2136. Available at: <u>https://www.ncbi.nlm.nih.gov/pubmed/23697472</u>.

80. Gilligan CJ, Lawton GP, Tang LH, et al. Gastric carcinoid tumors: the biology and therapy of an enigmatic and controversial lesion. Am J Gastroenterol 1995;90:338-352. Available at: <u>https://www.ncbi.nlm.nih.gov/pubmed/7872269</u>.

81. Cao LL, Lu J, Lin JX, et al. Incidence and survival trends for gastric neuroendocrine neoplasms: An analysis of 3523 patients in the SEER

National Comprehensive NCCN Guidelines Version 2.2022 Cancer Network[®] Neuroendocrine and Adrenal Tumors

database. Eur J Surg Oncol 2018;44:1628-1633. Available at: <u>https://www.ncbi.nlm.nih.gov/pubmed/29983275</u>.

NCCN

82. Saund MS, Al Natour RH, Sharma AM, et al. Tumor size and depth predict rate of lymph node metastasis and utilization of lymph node sampling in surgically managed gastric carcinoids. Ann Surg Oncol 2011;18:2826-2832. Available at: https://www.ncbi.nlm.nih.gov/pubmed/21455598.

83. Bakhos CT, Salami AC, Kaiser LR, et al. Thymic neuroendocrine tumors and thymic carcinoma: Demographics, treatment, and survival. Innovations (Phila) 2020;15:468-474. Available at: https://www.ncbi.nlm.nih.gov/pubmed/32938293.

84. Filosso PL, Yao X, Ahmad U, et al. Outcome of primary neuroendocrine tumors of the thymus: a joint analysis of the International Thymic Malignancy Interest Group and the European Society of Thoracic Surgeons databases. J Thorac Cardiovasc Surg 2015;149:103-109 e102. Available at: <u>https://www.ncbi.nlm.nih.gov/pubmed/25308116</u>.

85. Rimner A, Yao X, Huang J, et al. Postoperative radiation therapy is associated with longer overall survival in completely resected stage II and III thymoma-An analysis of the International Thymic Malignancies Interest Group retrospective database. J Thorac Oncol 2016;11:1785-1792. Available at: <u>https://www.ncbi.nlm.nih.gov/pubmed/27346413</u>.

86. Man D, Wu J, Shen Z, Zhu X. Prognosis of patients with neuroendocrine tumor: a SEER database analysis. Cancer Manag Res 2018;10:5629-5638. Available at: https://www.ncbi.nlm.nih.gov/pubmed/30519109.

87. Chong CR, Wirth LJ, Nishino M, et al. Chemotherapy for locally advanced and metastatic pulmonary carcinoid tumors. Lung Cancer 2014;86:241-246. Available at: https://www.ncbi.nlm.nih.gov/pubmed/25218177.

88. Wirth LJ, Carter MR, Janne PA, Johnson BE. Outcome of patients with pulmonary carcinoid tumors receiving chemotherapy or

chemoradiotherapy. Lung Cancer 2004;44:213-220. Available at: https://www.ncbi.nlm.nih.gov/pubmed/15084386.

89. Fazio N, Granberg D, Grossman A, et al. Everolimus plus octreotide long-acting repeatable in patients with advanced lung neuroendocrine tumors: analysis of the phase 3, randomized, placebo-controlled RADIANT-2 study. Chest 2013;143:955-962. Available at: https://www.ncbi.nlm.nih.gov/pubmed/23187897.

90. Lassen U, Kristjansen PE, Osterlind K, et al. Superiority of cisplatin or carboplatin in combination with teniposide and vincristine in the induction chemotherapy of small-cell lung cancer. A randomized trial with 5 years follow up. Ann Oncol 1996;7:365-371. Available at: https://www.ncbi.nlm.nih.gov/pubmed/8805928.

91. Pietanza MC, Kadota K, Huberman K, et al. Phase II trial of temozolomide in patients with relapsed sensitive or refractory small cell lung cancer, with assessment of methylguanine-DNA methyltransferase as a potential biomarker. Clin Cancer Res 2012;18:1138-1145. Available at: https://www.ncbi.nlm.nih.gov/pubmed/22228633.

92. Zauderer MG, Drilon A, Kadota K, et al. Trial of a 5-day dosing regimen of temozolomide in patients with relapsed small cell lung cancers with assessment of methylguanine-DNA methyltransferase. Lung Cancer 2014;86:237-240. Available at:

https://www.ncbi.nlm.nih.gov/pubmed/25194640.

93. Bian D, Qi M, Hu J, et al. The comparison of predictive factors regarding prognoses and invasion of thymic neuroendocrine tumors preoperatively and postoperatively. J Thorac Dis 2018;10:1657-1669. Available at: https://www.ncbi.nlm.nih.gov/pubmed/29707318.

94. Moertel CG, Weiland LH, Nagorney DM, Dockerty MB. Carcinoid tumor of the appendix: treatment and prognosis. N Engl J Med 1987;317:1699-1701. Available at:

https://www.ncbi.nlm.nih.gov/pubmed/3696178.

National Comprehensive NCCN Guidelines Version 2.2022 Cancer Network[®] Neuroendocrine and Adrenal Tumors

95. Sandor A, Modlin IM. A retrospective analysis of 1570 appendiceal carcinoids. Am J Gastroenterol 1998;93:422-428. Available at: <u>https://www.ncbi.nlm.nih.gov/pubmed/9517651</u>.

96. Mullen JT, Savarese DM. Carcinoid tumors of the appendix: a population-based study. J Surg Oncol 2011;104:41-44. Available at: <u>https://www.ncbi.nlm.nih.gov/pubmed/21294132</u>.

97. Kleiman DA, Finnerty B, Beninato T, et al. Features associated with metastases among well-differentiated neuroendocrine (carcinoid) tumors of the appendix: The significance of small vessel invasion in addition to size. Dis Colon Rectum 2015;58:1137-1143. Available at: https://www.ncbi.nlm.nih.gov/pubmed/26544810.

98. Ricci C, Ingaldi C, Alberici L, et al. Histopathological diagnosis of appendiceal neuroendocrine neoplasms: when to perform a right hemicolectomy? A systematic review and meta-analysis. Endocrine 2019;66:460-466. Available at:

https://www.ncbi.nlm.nih.gov/pubmed/31227991.

NCCN

99. Gleeson FC, Levy MJ, Dozois EJ, et al. Endoscopically identified welldifferentiated rectal carcinoid tumors: impact of tumor size on the natural history and outcomes. Gastrointest Endosc 2014;80:144-151. Available at: https://www.ncbi.nlm.nih.gov/pubmed/24462168.

100. Soga J. Carcinoids of the rectum: an evaluation of 1271 reported cases. Surg Today 1997;27:112-119. Available at: https://www.ncbi.nlm.nih.gov/pubmed/9017986.

101. Yao JC, Lombard-Bohas C, Baudin E, et al. Daily oral everolimus activity in patients with metastatic pancreatic neuroendocrine tumors after failure of cytotoxic chemotherapy: a phase II trial. J Clin Oncol 2010;28:69-76. Available at: <u>https://www.ncbi.nlm.nih.gov/pubmed/19933912</u>.

102. Massironi S, Rossi RE, Casazza G, et al. Chromogranin A in diagnosing and monitoring patients with gastroenteropancreatic neuroendocrine neoplasms: a large series from a single institution. Neuroendocrinology 2014;100:240-249. Available at: <u>https://www.ncbi.nlm.nih.gov/pubmed/25428270</u>.

103. Rossi RE, Ciafardini C, Sciola V, et al. Chromogranin A in the followup of gastroenteropancreatic neuroendocrine neoplasms: Is it really game over? A systematic review and meta-analysis. Pancreas 2018;47:1249-1255. Available at: <u>https://www.ncbi.nlm.nih.gov/pubmed/30325865</u>.

104. Ter-Minassian M, Chan JA, Hooshmand SM, et al. Clinical presentation, recurrence, and survival in patients with neuroendocrine tumors: results from a prospective institutional database. Endocr Relat Cancer 2013;20:187-196. Available at: <u>https://www.ncbi.nlm.nih.gov/pubmed/23319495</u>.

105. Joish VN, Shah S, Tierce JC, et al. Serotonin levels and 1-year mortality in patients with neuroendocrine tumors: a systematic review and meta-analysis. Future Oncol 2019;15:1397-1406. Available at: https://www.ncbi.nlm.nih.gov/pubmed/30734573.

106. Coskun H, Bostanci O, Dilege ME, et al. Carcinoid tumors of appendix: treatment and outcome. Ulus Travma Acil Cerrahi Derg 2006;12:150-154. Available at:

https://www.ncbi.nlm.nih.gov/pubmed/16676255.

107. Murray SE, Lloyd RV, Sippel RS, et al. Postoperative surveillance of small appendiceal carcinoid tumors. Am J Surg 2014;207:342-345; discussion 345. Available at: https://www.ncbi.nlm.nih.gov/pubmed/24393285.

108. Shapiro R, Eldar S, Sadot E, et al. Appendiceal carcinoid at a large tertiary center: pathologic findings and long-term follow-up evaluation. Am J Surg 2011;201:805-808. Available at: <u>https://www.ncbi.nlm.nih.gov/pubmed/21741512</u>.

109. Cwikla JB, Buscombe JR, Caplin ME, et al. Diagnostic imaging of carcinoid metastases to the abdomen and pelvis. Med Sci Monit 2004;10 Suppl 3:9-16. Available at:

https://www.ncbi.nlm.nih.gov/pubmed/16538192.

110. Kaltsas G, Rockall A, Papadogias D, et al. Recent advances in radiological and radionuclide imaging and therapy of neuroendocrine

National Comprehensive NCCN Guidelines Version 2.2022 Cancer Network[®] Neuroendocrine and Adrenal Tumors

tumours. Eur J Endocrinol 2004;151:15-27. Available at: <u>https://www.ncbi.nlm.nih.gov/pubmed/15248818</u>.

NCCN

111. Kayani I, Conry BG, Groves AM, et al. A comparison of 68Ga-DOTATATE and 18F-FDG PET/CT in pulmonary neuroendocrine tumors. J Nucl Med 2009;50:1927-1932. Available at: <u>https://www.ncbi.nlm.nih.gov/pubmed/19910422</u>.

112. Fox DJ, Khattar RS. Carcinoid heart disease: presentation, diagnosis, and management. Heart 2004;90:1224-1228. Available at: <u>https://www.ncbi.nlm.nih.gov/pubmed/15367531</u>.

113. Davar J, Connolly HM, Caplin ME, et al. Diagnosing and managing carcinoid heart disease in patients with neuroendocrine tumors: An expert statement. J Am Coll Cardiol 2017;69:1288-1304. Available at: <u>https://www.ncbi.nlm.nih.gov/pubmed/28279296</u>.

114. Phan AT, Oberg K, Choi J, et al. NANETS consensus guideline for the diagnosis and management of neuroendocrine tumors: well-differentiated neuroendocrine tumors of the thorax (includes lung and thymus). Pancreas 2010;39:784-798. Available at: <u>https://www.ncbi.nlm.nih.gov/pubmed/20664476</u>.

115. Oberg K, Kvols L, Caplin M, et al. Consensus report on the use of somatostatin analogs for the management of neuroendocrine tumors of the gastroenteropancreatic system. Ann Oncol 2004;15:966-973. Available at: <u>https://www.ncbi.nlm.nih.gov/pubmed/15151956</u>.

116. Brentjens R, Saltz L. Islet cell tumors of the pancreas: the medical oncologist's perspective. Surg Clin North Am 2001;81:527-542. Available at: <u>https://www.ncbi.nlm.nih.gov/pubmed/11459269</u>.

117. Janson ET, Oberg K. Long-term management of the carcinoid syndrome. Treatment with octreotide alone and in combination with alphainterferon. Acta Oncol 1993;32:225-229. Available at: <u>https://www.ncbi.nlm.nih.gov/pubmed/7686765</u>.

118. Kvols LK, Moertel CG, O'Connell MJ, et al. Treatment of the malignant carcinoid syndrome. Evaluation of a long-acting somatostatin

analogue. N Engl J Med 1986;315:663-666. Available at: <u>https://www.ncbi.nlm.nih.gov/pubmed/2427948</u>.

119. Khan MS, El-Khouly F, Davies P, et al. Long-term results of treatment of malignant carcinoid syndrome with prolonged release Lanreotide (Somatuline Autogel). Aliment Pharmacol Ther 2011;34:235-242. Available at: <u>https://www.ncbi.nlm.nih.gov/pubmed/21585408</u>.

120. O'Toole D, Ducreux M, Bommelaer G, et al. Treatment of carcinoid syndrome: a prospective crossover evaluation of lanreotide versus octreotide in terms of efficacy, patient acceptability, and tolerance. Cancer 2000;88:770-776. Available at:

https://www.ncbi.nlm.nih.gov/pubmed/10679645.

121. Ruszniewski P, Ish-Shalom S, Wymenga M, et al. Rapid and sustained relief from the symptoms of carcinoid syndrome: results from an open 6-month study of the 28-day prolonged-release formulation of lanreotide. Neuroendocrinology 2004;80:244-251. Available at: https://www.ncbi.nlm.nih.gov/pubmed/15627802.

122. Ruszniewski P, Valle JW, Lombard-Bohas C, et al. Patient-reported outcomes with lanreotide Autogel/Depot for carcinoid syndrome: An international observational study. Dig Liver Dis 2016;48:552-558. Available at: https://www.ncbi.nlm.nih.gov/pubmed/26917486.

123. Wymenga AN, Eriksson B, Salmela PI, et al. Efficacy and safety of prolonged-release lanreotide in patients with gastrointestinal neuroendocrine tumors and hormone-related symptoms. J Clin Oncol 1999;17:1111. Available at: https://www.ncbi.nlm.nih.gov/pubmed/10561168.

124. Vinik AI, Wolin EM, Liyanage N, et al. Evaluation of lanreotide depot/autogel efficacy and safety as a carcinoid syndrome treatment (Elect): A randomized, double-blind, placebo-controlled trial. Endocr Pract 2016;22:1068-1080. Available at:

https://www.ncbi.nlm.nih.gov/pubmed/27214300.

125. Fisher GA, Jr., Wolin EM, Liyanage N, et al. Lanreotide therapy in carcinoid syndrome: Prospective analysis of patient-reported symptoms in

patients responsive to prior octreotide therapy and patients naive to somatostatin analogue therapy in the Elect phase 3 study. Endocr Pract 2018;24:243-255. Available at:

https://www.ncbi.nlm.nih.gov/pubmed/29547049.

NCCN

126. Kulke MH, O'Dorisio T, Phan A, et al. Telotristat etiprate, a novel serotonin synthesis inhibitor, in patients with carcinoid syndrome and diarrhea not adequately controlled by octreotide. Endocr Relat Cancer 2014;21:705-714. Available at:

https://www.ncbi.nlm.nih.gov/pubmed/25012985.

127. Pavel M, Horsch D, Caplin M, et al. Telotristat etiprate for carcinoid syndrome: a single-arm, multicenter trial. J Clin Endocrinol Metab 2015;100:1511-1519. Available at: https://www.ncbi.nlm.nih.gov/pubmed/25636046.

128. Kulke MH, Horsch D, Caplin ME, et al. Telotristat ethyl, a tryptophan hydroxylase inhibitor for the treatment of carcinoid syndrome. J Clin Oncol 2017;35:14-23. Available at:

https://www.ncbi.nlm.nih.gov/pubmed/27918724.

129. Strosberg J, Joish VN, Giacalone S, et al. TELEPRO: Patientreported carcinoid syndrome symptom improvement following initiation of telotristat ethyl in the real world. Oncologist 2019;24:1446-1452. Available at: <u>https://www.ncbi.nlm.nih.gov/pubmed/31189618</u>.

130. Anderson AS, Krauss D, Lang R. Cardiovascular complications of malignant carcinoid disease. Am Heart J 1997;134:693-702. Available at: https://www.ncbi.nlm.nih.gov/pubmed/9351737.

131. Jacobsen MB, Nitter-Hauge S, Bryde PE, Hanssen LE. Cardiac manifestations in mid-gut carcinoid disease. Eur Heart J 1995;16:263-268. Available at: <u>https://www.ncbi.nlm.nih.gov/pubmed/7538079</u>.

132. Bhattacharyya S, Toumpanakis C, Chilkunda D, et al. Risk factors for the development and progression of carcinoid heart disease. Am J Cardiol 2011;107:1221-1226. Available at:

https://www.ncbi.nlm.nih.gov/pubmed/21296329.

133. Rinke A, Muller HH, Schade-Brittinger C, et al. Placebo-controlled, double-blind, prospective, randomized study on the effect of octreotide LAR in the control of tumor growth in patients with metastatic neuroendocrine midgut tumors: a report from the PROMID Study Group. J Clin Oncol 2009;27:4656-4663. Available at: https://www.ncbi.nlm.nih.gov/pubmed/19704057.

134. Arnold R, Wittenberg M, Rinke A, et al. Placebo controlled, double blind, prospective, randomized study on the effect of octreotide LAR in the control of tumor growth in patients with metastatic neuroendocrine midgut tumors (PROMID): Results on long-term survival [abstract]. ASCO Meeting Abstracts 2013;31:4030. Available at: http://meetinglibrary.asco.org/content/115200-132.

135. Rinke A, Wittenberg M, Schade-Brittinger C, et al. Placebocontrolled, double-blind, prospective, randomized study on the effect of octreotide LAR in the control of tumor growth in patients with metastatic neuroendocrine midgut tumors (PROMID): Results of long-term survival. Neuroendocrinology 2017;104:26-32. Available at: https://www.ncbi.nlm.nih.gov/pubmed/26731483.

136. Caplin ME, Pavel M, Cwikla JB, et al. Lanreotide in metastatic enteropancreatic neuroendocrine tumors. N Engl J Med 2014;371:224-233. Available at: <u>https://www.ncbi.nlm.nih.gov/pubmed/25014687</u>.

137. Caplin ME, Pavel M, Cwikla JB, et al. Anti-tumour effects of lanreotide for pancreatic and intestinal neuroendocrine tumours: the CLARINET open-label extension study. Endocr Relat Cancer 2016;23:191-199. Available at:

https://www.ncbi.nlm.nih.gov/pubmed/26743120.

138. Ito T, Fujimori N, Honma Y, et al. Long-term safety and efficacy of lanreotide autogel in Japanese patients with neuroendocrine tumors: Final results of a phase II open-label extension study. Asia Pac J Clin Oncol 2020. Available at: <u>https://www.ncbi.nlm.nih.gov/pubmed/32757459</u>.

139. Glazer ES, Tseng JF, Al-Refaie W, et al. Long-term survival after surgical management of neuroendocrine hepatic metastases. HPB

(Oxford) 2011;12:427-433. Available at: http://www.ncbi.nlm.nih.gov/pubmed/20662794.

NCCN

140. Lesurtel M, Nagorney DM, Mazzaferro V, et al. When should a liver resection be performed in patients with liver metastases from neuroendocrine tumours? A systematic review with practice recommendations. HPB (Oxford) 2015;17:17-22. Available at: <u>https://www.ncbi.nlm.nih.gov/pubmed/24636662</u>.

141. Mayo SC, de Jong MC, Pulitano C, et al. Surgical management of hepatic neuroendocrine tumor metastasis: results from an international multi-institutional analysis. Ann Surg Oncol 2010;17:3129-3136. Available at: <u>https://www.ncbi.nlm.nih.gov/pubmed/20585879</u>.

142. Saxena A, Chua TC, Perera M, et al. Surgical resection of hepatic metastases from neuroendocrine neoplasms: a systematic review. Surg Oncol 2012;21:e131-141. Available at: https://www.ncbi.nlm.nih.gov/pubmed/22658833.

143. Daskalakis K, Karakatsanis A, Hessman O, et al. Association of a prophylactic surgical approach to stage IV small intestinal neuroendocrine tumors with survival. JAMA Oncol 2018;4:183-189. Available at: https://www.ncbi.nlm.nih.gov/pubmed/29049611.

144. Johnston FM, Mavros MN, Herman JM, Pawlik TM. Local therapies for hepatic metastases. J Natl Compr Canc Netw 2013;11:153-160. Available at: <u>https://www.ncbi.nlm.nih.gov/pubmed/23411382</u>.

145. Jones NB, Shah MH, Bloomston M. Liver-directed therapies in patients with advanced neuroendocrine tumors. J Natl Compr Canc Netw 2012;10:765-774. Available at: https://www.ncbi.nlm.nih.gov/pubmed/22679118.

146. Kennedy A, Bester L, Salem R, et al. Role of hepatic intra-arterial therapies in metastatic neuroendocrine tumours (NET): guidelines from the NET-Liver-Metastases Consensus Conference. HPB (Oxford) 2015;17:29-37. Available at: https://www.ncbi.nlm.nih.gov/pubmed/25186181.

147. Lewis MA, Hubbard J. Multimodal liver-directed management of neuroendocrine hepatic metastases. Int J Hepatol 2011;2011:452343. Available at: <u>https://www.ncbi.nlm.nih.gov/pubmed/22121491</u>.

148. Du S, Ni J, Weng L, et al. Aggressive Locoregional Treatment Improves the Outcome of Liver Metastases from Grade 3 Gastroenteropancreatic Neuroendocrine Tumors. Medicine (Baltimore) 2015;94:e1429. Available at: https://www.ncbi.nlm.nih.gov/pubmed/26313798.

149. Liu DM, Kennedy A, Turner D, et al. Minimally invasive techniques in management of hepatic neuroendocrine metastatic disease. Am J Clin Oncol 2009;32:200-215. Available at: https://www.ncbi.nlm.nih.gov/pubmed/19346815.

150. Mohan H, Nicholson P, Winter DC, et al. Radiofrequency ablation for neuroendocrine liver metastases: a systematic review. J Vasc Interv Radiol 2015;26:935-942 e931. Available at: https://www.ncbi.nlm.nih.gov/pubmed/25840836.

151. Siperstein AE, Rogers SJ, Hansen PD, Gitomirsky A. Laparoscopic thermal ablation of hepatic neuroendocrine tumor metastases. Surgery 1997;122:1147-1154; discussion 1154-1145. Available at: https://www.ncbi.nlm.nih.gov/pubmed/9426432.

152. Taner T, Atwell TD, Zhang L, et al. Adjunctive radiofrequency ablation of metastatic neuroendocrine cancer to the liver complements surgical resection. HPB (Oxford) 2013;15:190-195. Available at: https://www.ncbi.nlm.nih.gov/pubmed/23374359.

153. Strosberg JR, Weber JM, Choi J, et al. A phase II clinical trial of sunitinib following hepatic transarterial embolization for metastatic neuroendocrine tumors. Ann Oncol 2012;23:2335-2341. Available at: https://www.ncbi.nlm.nih.gov/pubmed/22317769.

154. Gates J, Hartnell GG, Stuart KE, Clouse ME. Chemoembolization of hepatic neoplasms: safety, complications, and when to worry. Radiographics 1999;19:399-414. Available at: <u>https://www.ncbi.nlm.nih.gov/pubmed/10194787</u>.

National Comprehensive NCCN Guidelines Version 2.2022 Cancer Network[®] Neuroendocrine and Adrenal Tumors

155. Hur S, Chung JW, Kim HC, et al. Survival outcomes and prognostic factors of transcatheter arterial chemoembolization for hepatic neuroendocrine metastases. J Vasc Interv Radiol 2013;24:947-956; quiz 957. Available at: <u>https://www.ncbi.nlm.nih.gov/pubmed/23602421</u>.

156. Ruszniewski P, Malka D. Hepatic arterial chemoembolization in the management of advanced digestive endocrine tumors. Digestion 2000;62 Suppl 1:79-83. Available at:

https://www.ncbi.nlm.nih.gov/pubmed/10940692.

NCCN

157. Devcic Z, Rosenberg J, Braat AJ, et al. The efficacy of hepatic 90Y resin radioembolization for metastatic neuroendocrine tumors: a metaanalysis. J Nucl Med 2014;55:1404-1410. Available at: <u>https://www.ncbi.nlm.nih.gov/pubmed/25012459</u>.

158. Kennedy AS, Dezarn WA, McNeillie P, et al. Radioembolization for unresectable neuroendocrine hepatic metastases using resin 90Y-microspheres: early results in 148 patients. Am J Clin Oncol 2008;31:271-279. Available at: <u>http://www.ncbi.nlm.nih.gov/pubmed/18525307</u>.

159. Memon K, Lewandowski RJ, Mulcahy MF, et al. Radioembolization for neuroendocrine liver metastases: safety, imaging, and long-term outcomes. Int J Radiat Oncol Biol Phys 2012;83:887-894. Available at: <u>https://www.ncbi.nlm.nih.gov/pubmed/22137020</u>.

160. Braat A, Kappadath SC, Ahmadzadehfar H, et al. Radioembolization with (90)Y resin microspheres of neuroendocrine liver metastases: International multicenter study on efficacy and toxicity. Cardiovasc Intervent Radiol 2019;42:413-425. Available at: <u>https://www.ncbi.nlm.nih.gov/pubmed/30603975</u>.

161. Yao JC, Phan AT, Chang DZ, et al. Efficacy of RAD001 (everolimus) and octreotide LAR in advanced low- to intermediate-grade neuroendocrine tumors: results of a phase II study. J Clin Oncol 2008;26:4311-4318. Available at:

https://www.ncbi.nlm.nih.gov/pubmed/18779618.

162. Pavel ME, Hainsworth JD, Baudin E, et al. Everolimus plus octreotide long-acting repeatable for the treatment of advanced neuroendocrine

tumours associated with carcinoid syndrome (RADIANT-2): a randomised, placebo-controlled, phase 3 study. Lancet 2011;378:2005-2012. Available at: <u>https://www.ncbi.nlm.nih.gov/pubmed/22119496</u>.

163. Pavel ME, Baudin E, Oberg KE, et al. Efficacy of everolimus plus octreotide LAR in patients with advanced neuroendocrine tumor and carcinoid syndrome: final overall survival from the randomized, placebo-controlled phase 3 RADIANT-2 study. Ann Oncol 2017;28:1569-1575. Available at: <u>https://www.ncbi.nlm.nih.gov/pubmed/28444114</u>.

164. Choueiri TK, Je Y, Sonpavde G, et al. Incidence and risk of treatment-related mortality in cancer patients treated with the mammalian target of rapamycin inhibitors. Ann Oncol 2013;24:2092-2097. Available at: https://www.ncbi.nlm.nih.gov/pubmed/23658373.

165. Parithivel K, Ramaiya N, Jagannathan JP, et al. Everolimus- and temsirolimus-associated enteritis: report of three cases. J Clin Oncol 2010;29:e404-406. Available at: http://www.ncbi.nlm.nih.gov/pubmed/21357780.

166. Subramaniam S, Zell JA, Kunz PL. Everolimus causing severe hypertriglyceridemia and acute pancreatitis. J Natl Compr Canc Netw 2013;11:5-9. Available at:

https://www.ncbi.nlm.nih.gov/pubmed/23307976.

167. Yao JC, Fazio N, Singh S, et al. Everolimus for the treatment of advanced, non-functional neuroendocrine tumours of the lung or gastrointestinal tract (RADIANT-4): a randomised, placebo-controlled, phase 3 study. Lancet 2016;387:968-977. Available at: https://www.ncbi.nlm.nih.gov/pubmed/26703889.

168. Panzuto F, Rinzivillo M, Fazio N, et al. Real-world study of everolimus in advanced progressive neuroendocrine tumors. Oncologist 2014;19:966-974. Available at:

https://www.ncbi.nlm.nih.gov/pubmed/25117065.

169. Fazio N, Buzzoni R, Delle Fave G, et al. Everolimus in advanced, progressive, well-differentiated, non-functional neuroendocrine tumors:

National Comprehensive NCCN Guidelines Version 2.2022 Cancer Network[®] Neuroendocrine and Adrenal Tumors

RADIANT-4 lung subgroup analysis. Cancer Sci 2018;109:174-181. Available at: <u>https://www.ncbi.nlm.nih.gov/pubmed/29055056</u>.

NCCN

170. Pavel ME, Singh S, Strosberg JR, et al. Health-related quality of life for everolimus versus placebo in patients with advanced, non-functional, well-differentiated gastrointestinal or lung neuroendocrine tumours (RADIANT-4): a multicentre, randomised, double-blind, placebo-controlled, phase 3 trial. Lancet Oncol 2017;18:1411-1422. Available at: <u>https://www.ncbi.nlm.nih.gov/pubmed/28838862</u>.

171. Paulson AS, Bergsland EK. Systemic therapy for advanced carcinoid tumors: where do we go from here? J Natl Compr Canc Netw 2012;10:785-793. Available at: https://www.ncbi.nlm.nih.gov/pubmed/22679120.

172. Medley L, Morel AN, Farrugia D, et al. Phase II study of single agent capecitabine in the treatment of metastatic non-pancreatic neuroendocrine tumours. Br J Cancer 2011;104:1067-1070. Available at: https://www.ncbi.nlm.nih.gov/pubmed/21386841.

173. Bajetta E, Catena L, Procopio G, et al. Are capecitabine and oxaliplatin (XELOX) suitable treatments for progressing low-grade and high-grade neuroendocrine tumours? Cancer Chemother Pharmacol 2007;59:637-642. Available at: <u>https://www.ncbi.nlm.nih.gov/pubmed/16937105</u>.

174. Sun W, Lipsitz S, Catalano P, et al. Phase II/III study of doxorubicin with fluorouracil compared with streptozocin with fluorouracil or dacarbazine in the treatment of advanced carcinoid tumors: Eastern Cooperative Oncology Group Study E1281. J Clin Oncol 2005;23:4897-4904. Available at: <u>https://www.ncbi.nlm.nih.gov/pubmed/16051944</u>.

175. Ekeblad S, Sundin A, Janson ET, et al. Temozolomide as monotherapy is effective in treatment of advanced malignant neuroendocrine tumors. Clin Cancer Res 2007;13:2986-2991. Available at: <u>https://www.ncbi.nlm.nih.gov/pubmed/17505000</u>.

176. Mitry E, Walter T, Baudin E, et al. Bevacizumab plus capecitabine in patients with progressive advanced well-differentiated neuroendocrine

tumors of the gastro-intestinal (GI-NETs) tract (BETTER trial)--a phase II non-randomised trial. Eur J Cancer 2014;50:3107-3115. Available at: <u>https://www.ncbi.nlm.nih.gov/pubmed/25454413</u>.

177. Kunz PL, Balise RR, Fehrenbacher L, et al. Oxaliplatinfluoropyrimidine chemotherapy plus bevacizumab in advanced neuroendocrine tumors: An analysis of 2 phase II trials. Pancreas 2016;45:1394-1400. Available at: https://www.ncbi.nlm.nih.gov/pubmed/27171514.

178. Crona J, Fanola I, Lindholm DP, et al. Effect of temozolomide in patients with metastatic bronchial carcinoids. Neuroendocrinology 2013;98:151-155. Available at: https://www.ncbi.nlm.nih.gov/pubmed/23969949.

179. Al-Toubah T, Morse B, Strosberg J. Capecitabine and temozolomide in advanced lung neuroendocrine neoplasms. Oncologist 2020;25:e48-e52. Available at: <u>https://www.ncbi.nlm.nih.gov/pubmed/31455747</u>.

180. Papaxoinis G, Kordatou Z, McCallum L, et al. Capecitabine and temozolomide in patients with advanced pulmonary carcinoid tumours. Neuroendocrinology 2020;110:413-421. Available at: https://www.ncbi.nlm.nih.gov/pubmed/31437838.

181. Imhof A, Brunner P, Marincek N, et al. Response, survival, and longterm toxicity after therapy with the radiolabeled somatostatin analogue [90Y-DOTA]-TOC in metastasized neuroendocrine cancers. J Clin Oncol 2011;29:2416-2423. Available at:

https://www.ncbi.nlm.nih.gov/pubmed/21555692.

182. Krenning EP, Teunissen JJ, Valkema R, et al. Molecular radiotherapy with somatostatin analogs for (neuro-)endocrine tumors. J Endocrinol Invest 2005;28:146-150. Available at: https://www.ncbi.nlm.nih.gov/pubmed/16625865.

183. Kwekkeboom DJ, Bakker WH, Kam BL, et al. Treatment of patients with gastro-entero-pancreatic (GEP) tumours with the novel radiolabelled somatostatin analogue [177Lu-DOTA(0),Tyr3]octreotate. Eur J Nucl Med

National Comprehensive NCCN Guidelines Version 2.2022 Cancer Network[®] Neuroendocrine and Adrenal Tumors

Mol Imaging 2003;30:417-422. Available at: https://www.ncbi.nlm.nih.gov/pubmed/12634971.

NCCN

184. Kwekkeboom DJ, Teunissen JJ, Bakker WH, et al. Radiolabeled somatostatin analog [177Lu-DOTA0,Tyr3]octreotate in patients with endocrine gastroenteropancreatic tumors. J Clin Oncol 2005;23:2754-2762. Available at: <u>https://www.ncbi.nlm.nih.gov/pubmed/15837990</u>.

185. Kwekkeboom DJ, Teunissen JJM, Kam BL, et al. Treatment of patients who have endocrine gastroenteropancreatic tumors with radiolabeled somatostatin analogues. Hematol Oncol Clin North Am 2007;21:561-573. Available at:

http://www.ncbi.nlm.nih.gov/pubmed/17548040

186. Bushnell DL, Jr., O'Dorisio TM, O'Dorisio MS, et al. 90Y-edotreotide for metastatic carcinoid refractory to octreotide. J Clin Oncol 2010;28:1652-1659. Available at: https://www.ncbi.nlm.nih.gov/pubmed/20194865.

187. Kong G, Thompson M, Collins M, et al. Assessment of predictors of response and long-term survival of patients with neuroendocrine tumour treated with peptide receptor chemoradionuclide therapy (PRCRT). Eur J Nucl Med Mol Imaging 2014;41:1831-1844. Available at: https://www.ncbi.nlm.nih.gov/pubmed/24844348.

188. Villard L, Romer A, Marincek N, et al. Cohort study of somatostatinbased radiopeptide therapy with [(90)Y-DOTA]-TOC versus [(90)Y-DOTA]-TOC plus [(177)Lu-DOTA]-TOC in neuroendocrine cancers. J Clin Oncol 2012;30:1100-1106. Available at: https://www.ncbi.nlm.nih.gov/pubmed/22393097.

189. Horsch D, Ezziddin S, Haug A, et al. Peptide receptor radionuclide therapy for neuroendocrine tumors in Germany: first results of a multi-institutional cancer registry. Recent Results Cancer Res 2013;194:457-465. Available at: https://www.ncbi.nlm.nih.gov/pubmed/22918775.

190. Strosberg J, El-Haddad G, Wolin E, et al. Phase 3 trial of (177)Lu-Dotatate for midgut neuroendocrine tumors. N Engl J Med 2017;376:125-135. Available at: <u>https://www.ncbi.nlm.nih.gov/pubmed/28076709</u>. 191. Brabander T, van der Zwan WA, Teunissen JJM, et al. Long-term efficacy, survival, and safety of [(177)Lu-DOTA(0),Tyr(3)]octreotate in patients with gastroenteropancreatic and bronchial neuroendocrine tumors. Clin Cancer Res 2017;23:4617-4624. Available at: https://www.ncbi.nlm.nih.gov/pubmed/28428192.

192. Mariniello A, Bodei L, Tinelli C, et al. Long-term results of PRRT in advanced bronchopulmonary carcinoid. Eur J Nucl Med Mol Imaging 2016;43:441-452. Available at: https://www.ncbi.nlm.nih.gov/pubmed/26392198.

193. Ianniello A, Sansovini M, Severi S, et al. Peptide receptor radionuclide therapy with (177)Lu-DOTATATE in advanced bronchial carcinoids: prognostic role of thyroid transcription factor 1 and (18)F-FDG PET. Eur J Nucl Med Mol Imaging 2016;43:1040-1046. Available at: https://www.ncbi.nlm.nih.gov/pubmed/26611427.

194. Lutetium Lu 177 dotatate [package insert]. Millburn, NJ: Advanced Accelerator Applications USA, Inc. 2018. Available at: <u>https://dailymed.nlm.nih.gov/dailymed/drugInfo.cfm?setid=72d1a024-00b7-418a-b36e-b2cb48f2ab55</u>.

195. Saravana-Bawan B, Bajwa A, Paterson J, et al. Efficacy of 177Lu peptide receptor radionuclide therapy for the treatment of neuroendocrine tumors: A Meta-analysis. Clin Nucl Med 2019;44:719-727. Available at: https://www.ncbi.nlm.nih.gov/pubmed/31205149.

196. Bonaccorsi-Riani E, Apestegui C, Jouret-Mourin A, et al. Liver transplantation and neuroendocrine tumors: lessons from a single centre experience and from the literature review. Transpl Int 2010;23:668-678. Available at: <u>https://www.ncbi.nlm.nih.gov/pubmed/20478000</u>.

197. Gedaly R, Daily MF, Davenport D, et al. Liver transplantation for the treatment of liver metastases from neuroendocrine tumors: an analysis of the UNOS database. Arch Surg 2011;146:953-958. Available at: <u>https://www.ncbi.nlm.nih.gov/pubmed/21844436</u>.

National Comprehensive NCCN Guidelines Version 2.2022 Cancer Network[®] Neuroendocrine and Adrenal Tumors

198. Lehnert T. Liver transplantation for metastatic neuroendocrine carcinoma: an analysis of 103 patients. Transplantation 1998;66:1307-1312. Available at: <u>https://www.ncbi.nlm.nih.gov/pubmed/9846513</u>.

199. Le Treut YP, Gregoire E, Belghiti J, et al. Predictors of long-term survival after liver transplantation for metastatic endocrine tumors: an 85-case French multicentric report. Am J Transplant 2008;8:1205-1213. Available at: <u>https://www.ncbi.nlm.nih.gov/pubmed/18444921</u>.

200. Le Treut YP, Gregoire E, Klempnauer J, et al. Liver transplantation for neuroendocrine tumors in Europe-results and trends in patient selection: a 213-case European liver transplant registry study. Ann Surg 2013;257:807-815. Available at:

https://www.ncbi.nlm.nih.gov/pubmed/23532105.

NCCN

201. Rosenau J, Bahr MJ, von Wasielewski R, et al. Ki67, E-cadherin, and p53 as prognostic indicators of long-term outcome after liver transplantation for metastatic neuroendocrine tumors. Transplantation 2002;73:386-394. Available at:

http://www.ncbi.nlm.nih.gov/pubmed/11884935.

202. Sher LS, Levi DM, Wecsler JS, et al. Liver transplantation for metastatic neuroendocrine tumors: Outcomes and prognostic variables. J Surg Oncol 2015;112:125-132. Available at: https://www.ncbi.nlm.nih.gov/pubmed/26171686.

203. Rossi RE, Burroughs AK, Caplin ME. Liver transplantation for unresectable neuroendocrine tumor liver metastases. Ann Surg Oncol 2014;21:2398-2405. Available at: https://www.ncbi.nlm.nih.gov/pubmed/24562931.

204. Travis WD. Advances in neuroendocrine lung tumors. Ann Oncol 2010;21 Suppl 7:vii65-71. Available at: <u>https://www.ncbi.nlm.nih.gov/pubmed/20943645</u>.

205. Yao JC, Eisner MP, Leary C, et al. Population-based study of islet cell carcinoma. Ann Surg Oncol 2007;14:3492-3500. Available at: <u>https://www.ncbi.nlm.nih.gov/pubmed/17896148</u>.

206. Moore FD, Scoinski MA, Joste NE. Endocrine Tumors and Malignancies. In: Skarin A, ed. Atlas of Diagnostic Oncology (ed 3rd). Philadelphia: Elsevier Science Limited; 2003.

207. Rehfeld JF, Federspiel B, Bardram L. A neuroendocrine tumor syndrome from cholecystokinin secretion. N Engl J Med 2013;368:1165-1166. Available at: <u>https://www.ncbi.nlm.nih.gov/pubmed/23514309</u>.

208. Alexakis N, Neoptolemos JP. Pancreatic neuroendocrine tumours. Best Pract Res Clin Gastroenterol 2008;22:183-205. Available at: <u>https://www.ncbi.nlm.nih.gov/pubmed/18206821</u>.

209. James PD, Tsolakis AV, Zhang M, et al. Incremental benefit of preoperative EUS for the detection of pancreatic neuroendocrine tumors: a meta-analysis. Gastrointest Endosc 2015;81:848-856 e841. Available at: <u>https://www.ncbi.nlm.nih.gov/pubmed/25805462</u>.

210. Kulke MH, Bendell J, Kvols L, et al. Evolving diagnostic and treatment strategies for pancreatic neuroendocrine tumors. J Hematol Oncol 2011;4:29. Available at: https://www.ncbi.nlm.nih.gov/pubmed/21672194.

211. Bernini GP, Moretti A, Ferdeghini M, et al. A new human chromogranin 'A' immunoradiometric assay for the diagnosis of neuroendocrine tumours. Br J Cancer 2001;84:636-642. Available at: <u>https://www.ncbi.nlm.nih.gov/pubmed/11237384</u>.

212. Campana D, Nori F, Piscitelli L, et al. Chromogranin A: is it a useful marker of neuroendocrine tumors? J Clin Oncol 2007;25:1967-1973. Available at: <u>https://www.ncbi.nlm.nih.gov/pubmed/17513802</u>.

213. Nehar D, Lombard-Bohas C, Olivieri S, et al. Interest of Chromogranin A for diagnosis and follow-up of endocrine tumours. Clin Endocrinol (Oxf) 2004;60:644-652. Available at: https://www.ncbi.nlm.nih.gov/pubmed/15104570.

214. Yao JC, Pavel M, Phan AT, et al. Chromogranin A and neuronspecific enolase as prognostic markers in patients with advanced pNET

National Comprehensive NCCN Guidelines Version 2.2022 Cancer Network[®] Neuroendocrine and Adrenal Tumors

treated with everolimus. J Clin Endocrinol Metab 2011;96:3741-3749. Available at: <u>https://www.ncbi.nlm.nih.gov/pubmed/21994954</u>.

NCCN

215. Jensen RT, Fraker DL. Zollinger-Ellison syndrome. Advances in treatment of gastric hypersecretion and the gastrinoma. JAMA 1994;271:1429-1435. Available at: https://www.ncbi.nlm.nih.gov/pubmed/7513768.

216. Osefo N, Ito T, Jensen RT. Gastric acid hypersecretory states: recent insights and advances. Curr Gastroenterol Rep 2009;11:433-441. Available at: <u>https://www.ncbi.nlm.nih.gov/pubmed/19903418</u>.

217. Cryer PE, Axelrod L, Grossman AB, et al. Evaluation and management of adult hypoglycemic disorders: an Endocrine Society Clinical Practice Guideline. J Clin Endocrinol Metab 2009;94:709-728. Available at: <u>https://www.ncbi.nlm.nih.gov/pubmed/19088155</u>.

218. Doppman JL, Chang R, Fraker DL, et al. Localization of insulinomas to regions of the pancreas by intra-arterial stimulation with calcium. Ann Intern Med 1995;123:269-273. Available at: https://www.ncbi.nlm.nih.gov/pubmed/7611592.

219. Stehouwer CD, Lems WF, Fischer HR, et al. Aggravation of hypoglycemia in insulinoma patients by the long-acting somatostatin analogue octreotide (Sandostatin). Acta Endocrinol (Copenh) 1989;121:34-40. Available at: https://www.ncbi.nlm.nih.gov/pubmed/2545062.

220. Lee LC, Grant CS, Salomao DR, et al. Small, nonfunctioning, asymptomatic pancreatic neuroendocrine tumors (PNETs): role for nonoperative management. Surgery 2012;152:965-974. Available at: https://www.ncbi.nlm.nih.gov/pubmed/23102679.

221. Strosberg JR, Cheema A, Kvols LK. Stage I nonfunctioning neuroendocrine tumors of the pancreas: Surgery or surveillance? Journal of Clinical Oncology 2011;29:349-349. Available at: http://ascopubs.org/doi/abs/10.1200/jco.2011.29.4 suppl.349.

222. Cherenfant J, Stocker SJ, Gage MK, et al. Predicting aggressive behavior in nonfunctioning pancreatic neuroendocrine tumors. Surgery 2013;154:785-791; discussion 791-783. Available at: <u>https://www.ncbi.nlm.nih.gov/pubmed/24074416</u>.

223. Haynes AB, Deshpande V, Ingkakul T, et al. Implications of incidentally discovered, nonfunctioning pancreatic endocrine tumors: short-term and long-term patient outcomes. Arch Surg 2011;146:534-538. Available at: <u>https://www.ncbi.nlm.nih.gov/pubmed/21576607</u>.

224. Kuo EJ, Salem RR. Population-level analysis of pancreatic neuroendocrine tumors 2 cm or less in size. Ann Surg Oncol 2013;20:2815-2821. Available at: https://www.ncbi.nlm.nih.gov/pubmed/23771245.

225. Regenet N, Carrere N, Boulanger G, et al. Is the 2-cm size cutoff relevant for small nonfunctioning pancreatic neuroendocrine tumors: A French multicenter study. Surgery 2016;159:901-907. Available at: https://www.ncbi.nlm.nih.gov/pubmed/26590096.

226. Sadot E, Reidy-Lagunes DL, Tang LH, et al. Observation versus resection for small asymptomatic pancreatic neuroendocrine tumors: A matched case-control study. Ann Surg Oncol 2016;23:1361-1370. Available at: https://www.ncbi.nlm.nih.gov/pubmed/26597365.

227. Ferrone CR, Tang LH, Tomlinson J, et al. Determining prognosis in patients with pancreatic endocrine neoplasms: can the WHO classification system be simplified? J Clin Oncol 2007;25:5609-5615. Available at: https://www.ncbi.nlm.nih.gov/pubmed/18065733.

228. Parekh JR, Wang SC, Bergsland EK, et al. Lymph node sampling rates and predictors of nodal metastases in pancreatic neuroendocrine tumor resections: the UCSF experience with 149 patients. Pancreas 2012;41:840-844. Available at:

http://www.ncbi.nlm.nih.gov/pubmed/22781907.

229. Tsutsumi K, Ohtsuka T, Mori Y, et al. Analysis of lymph node metastasis in pancreatic neuroendocrine tumors (PNETs) based on the

National Comprehensive NCCN Guidelines Version 2.2022 Cancer **Neuroendocrine and Adrenal Tumors Network**[®]

tumor size and hormonal production. J Gastroenterol 2012;47:678-685. Available at: https://www.ncbi.nlm.nih.gov/pubmed/22350698.

NCCN

230. Su AP, Ke NW, Zhang Y, et al. Is laparoscopic approach for pancreatic insulinomas safe? Results of a systematic review and metaanalysis. J Surg Res 2014;186:126-134. Available at: https://www.ncbi.nlm.nih.gov/pubmed/23992857.

231. Eldor R, Glaser B, Fraenkel M, et al. Glucagonoma and the glucagonoma syndrome - cumulative experience with an elusive endocrine tumour. Clin Endocrinol (Oxf) 2011;74:593-598. Available at: https://www.ncbi.nlm.nih.gov/pubmed/21470282.

232. Castro PG, de Leon AM, Trancon JG, et al. Glucagonoma syndrome: a case report. J Med Case Rep 2011;5:402. Available at: https://www.ncbi.nlm.nih.gov/pubmed/21859461.

233. Boninsegna L, Panzuto F, Partelli S, et al. Malignant pancreatic neuroendocrine tumour: lymph node ratio and Ki67 are predictors of recurrence after curative resections. Eur J Cancer 2012;48:1608-1615. Available at: https://www.ncbi.nlm.nih.gov/pubmed/22129889.

234. Casadei R, Ricci C, Pezzilli R, et al. Are there prognostic factors related to recurrence in pancreatic endocrine tumors? Pancreatology 2010;10:33-38. Available at: http://www.ncbi.nlm.nih.gov/pubmed/20299821

235. Kim SJ, Kim JW, Oh DY, et al. Clinical course of neuroendocrine tumors with different origins (the pancreas, gastrointestinal tract, and lung). Am J Clin Oncol 2011;35:549-556. Available at: http://www.ncbi.nlm.nih.gov/pubmed/21659833.

236. Singh S, Moody L, Chan DL, et al. Follow-up recommendations for completely resected gastroenteropancreatic neuroendocrine tumors. JAMA Oncol 2018:4:1597-1604. Available at: https://www.ncbi.nlm.nih.gov/pubmed/30054622.

237. Strosberg JR, Cheema A, Weber JM, et al. Relapse-free survival in patients with nonmetastatic, surgically resected pancreatic neuroendocrine tumors: an analysis of the AJCC and ENETS staging classifications. Ann Surg 2012;256:321-325. Available at: https://www.ncbi.nlm.nih.gov/pubmed/22415420.

238. De Jong MC, Farnell MB, Sclabas G, et al. Liver-directed therapy for hepatic metastases in patients undergoing pancreaticoduodenectomy: a dual-center analysis. Ann Surg 2010;252:142-148. Available at: https://www.ncbi.nlm.nih.gov/pubmed/20531007.

239. Yao JC, Shah MH, Ito T, et al. Everolimus for advanced pancreatic neuroendocrine tumors. N Engl J Med 2011;364:514-523. Available at: https://www.ncbi.nlm.nih.gov/pubmed/21306238.

240. Lombard-Bohas C, Yao JC, Hobday T, et al. Impact of prior chemotherapy use on the efficacy of everolimus in patients with advanced pancreatic neuroendocrine tumors: a subgroup analysis of the phase III RADIANT-3 trial. Pancreas 2015;44:181-189. Available at: https://www.ncbi.nlm.nih.gov/pubmed/25479584.

241. Pommier R, Pavel M, Lombard-Bohas C, et al. Everolimus for the treatment of advanced pancreatic neuroendocrine tumors (pNET): Final overall survival (OS) results of the RADIANT-3 study. Gastrointest Cancer Res 2014:7:S29-S31. Available at:

https://www.ncbi.nlm.nih.gov/pmc/articles/PMC4812836/pdf/gcrs29.pdf.

242. Kulke MH, Bergsland EK, Yao JC. Glycemic control in patients with insulinoma treated with everolimus. N Engl J Med 2009;360:195-197. Available at: https://www.ncbi.nlm.nih.gov/pubmed/19129539.

243. Raymond E, Dahan L, Raoul JL, et al. Sunitinib malate for the treatment of pancreatic neuroendocrine tumors. N Engl J Med 2011;364:501-513. Available at:

https://www.ncbi.nlm.nih.gov/pubmed/21306237.

244. Raymond E, Niccoli P, Raoul J, et al. Updated overall survival (OS) and progression-free survival (PFS) by blinded independent central review (BICR) of sunitinib (SU) versus placebo (PBO) for patients (Pts) with advanced unresectable pancreatic neuroendocrine tumors (NET). Journal

National Comprehensive NCCN Guidelines Version 2.2022 Cancer Network[®] Neuroendocrine and Adrenal Tumors

of Clinical Oncology 2011;29:4008-4008. Available at: http://ascopubs.org/doi/abs/10.1200/jco.2011.29.15 suppl.4008.

NCCN

245. Valle JW, Borbath I, Rosbrook B, et al. Sunitinib in patients with pancreatic neuroendocrine tumors: update of safety data. Future Oncol 2019;15:1219-1230. Available at: https://www.ncbi.nlm.nih.gov/pubmed/30701988.

246. Richards CJ, Je Y, Schutz FA, et al. Incidence and risk of congestive heart failure in patients with renal and nonrenal cell carcinoma treated with sunitinib. J Clin Oncol 2011;29:3450-3456. Available at: <u>https://www.ncbi.nlm.nih.gov/pubmed/21810682</u>.

247. Sutent® (sunitinib malate) capsule [prescribing information]. New York, NY: Pfizer Laboratores. 2017. Available at: http://labeling.pfizer.com/showlabeling.aspx?id=607.

248. Schutz FA, Je Y, Richards CJ, Choueiri TK. Meta-analysis of randomized controlled trials for the incidence and risk of treatment-related mortality in patients with cancer treated with vascular endothelial growth factor tyrosine kinase inhibitors. J Clin Oncol 2012;30:871-877. Available at: https://www.ncbi.nlm.nih.gov/pubmed/22312105.

249. Safety information: Sutent (sunitinib malate) capsules. FDA; 2015. Available at: <u>https://wayback.archive-</u> <u>it.org/7993/20161023083541/http://www.fda.gov/Safety/MedWatch/Safetyl</u> nformation/ucm224050.htm. Accessed March 27, 2017.

250. Jonasch E, Donskov F, Iliopoulos O, et al. Belzutifan for renal cell carcinoma in von Hippel-Lindau disease. N Engl J Med 2021;385:2036-2046. Available at: <u>https://www.ncbi.nlm.nih.gov/pubmed/34818478</u>.

251. Moertel CG, Lefkopoulo M, Lipsitz S, et al. Streptozocin-doxorubicin, streptozocin-fluorouracil or chlorozotocin in the treatment of advanced islet-cell carcinoma. N Engl J Med 1992;326:519-523. Available at: https://www.ncbi.nlm.nih.gov/pubmed/1310159.

252. Kouvaraki MA, Ajani JA, Hoff P, et al. Fluorouracil, doxorubicin, and streptozocin in the treatment of patients with locally advanced and

metastatic pancreatic endocrine carcinomas. J Clin Oncol 2004;22:4762-4771. Available at: <u>https://www.ncbi.nlm.nih.gov/pubmed/15570077</u>.

253. Ducreux M, Dahan L, Smith D, et al. Bevacizumab combined with 5-FU/streptozocin in patients with progressive metastatic well-differentiated pancreatic endocrine tumours (BETTER trial)--a phase II non-randomised trial. Eur J Cancer 2014;50:3098-3106. Available at: <u>https://www.ncbi.nlm.nih.gov/pubmed/25454412</u>.

254. Chan JA, Stuart K, Earle CC, et al. Prospective study of bevacizumab plus temozolomide in patients with advanced neuroendocrine tumors. J Clin Oncol 2012;30:2963-2968. Available at: <u>https://www.ncbi.nlm.nih.gov/pubmed/22778320</u>.

255. Kulke MH, Stuart K, Enzinger PC, et al. Phase II study of temozolomide and thalidomide in patients with metastatic neuroendocrine tumors. J Clin Oncol 2006;24:401-406. Available at: https://www.ncbi.nlm.nih.gov/pubmed/16421420.

256. Kulke MH, Hornick JL, Frauenhoffer C, et al. O6-methylguanine DNA methyltransferase deficiency and response to temozolomide-based therapy in patients with neuroendocrine tumors. Clin Cancer Res 2009;15:338-345. Available at:

https://www.ncbi.nlm.nih.gov/pubmed/19118063.

257. Strosberg JR, Fine RL, Choi J, et al. First-line chemotherapy with capecitabine and temozolomide in patients with metastatic pancreatic endocrine carcinomas. Cancer 2011;117:268-275. Available at: https://www.ncbi.nlm.nih.gov/pubmed/20824724.

258. Fine RL, Gulati AP, Krantz BA, et al. Capecitabine and temozolomide (CAPTEM) for metastatic, well-differentiated neuroendocrine cancers: The Pancreas Center at Columbia University experience. Cancer Chemother Pharmacol 2013;71:663-670. Available at: https://www.ncbi.nlm.nih.gov/pubmed/23370660.

259. Lu Y, Zhao Z, Wang J, et al. Safety and efficacy of combining capecitabine and temozolomide (CAPTEM) to treat advanced neuroendocrine neoplasms: A meta-analysis. Medicine (Baltimore)

National Comprehensive NCCN Guidelines Version 2.2022 Cancer Network[®] Neuroendocrine and Adrenal Tumors

2018;97:e12784. Available at: https://www.ncbi.nlm.nih.gov/pubmed/30313101.

NCCN

260. Sahu A, Jefford M, Lai-Kwon J, et al. CAPTEM in metastatic welldifferentiated intermediate to high grade neuroendocrine tumors: A single centre experience. J Oncol 2019;2019:9032753. Available at: <u>https://www.ncbi.nlm.nih.gov/pubmed/30915122</u>.

261. Chan JA, Blaszkowsky L, Stuart K, et al. A prospective, phase 1/2 study of everolimus and temozolomide in patients with advanced pancreatic neuroendocrine tumor. Cancer 2013;119:3212-3218. Available at: <u>https://www.ncbi.nlm.nih.gov/pubmed/23733618</u>.

262. Clewemar Antonodimitrakis P, Sundin A, Wassberg C, et al. Streptozocin and 5-fluorouracil for the treatment of pancreatic neuroendocrine tumors: Efficacy, prognostic factors and toxicity. Neuroendocrinology 2016;103:345-353. Available at: <u>https://www.ncbi.nlm.nih.gov/pubmed/26279284</u>.

263. Dilz LM, Denecke T, Steffen IG, et al. Streptozocin/5-fluorouracil chemotherapy is associated with durable response in patients with advanced pancreatic neuroendocrine tumours. Eur J Cancer 2015;51:1253-1262. Available at:

https://www.ncbi.nlm.nih.gov/pubmed/25935542.

264. Girot P, Baudin E, Senellart H, et al. Oxaliplatin and 5-fluorouracil (FOLFOX) in advanced well-differentiated digestive neuroendocrine tumors: A multicenter national retrospective study from the French Group of Endocrine Tumors (GTE). J Clin Oncol 2019;37. Available at:

265. Faure M, Niccoli P, Autret A, et al. Systemic chemotherapy with FOLFOX in metastatic grade 1/2 neuroendocrine cancer. Mol Clin Oncol 2017;6:44-48. Available at: https://www.ncbi.nlm.nih.gov/pubmed/28123727.

266. Spada F, Antonuzzo L, Marconcini R, et al. Oxaliplatin-based chemotherapy in advanced neuroendocrine tumors: Clinical outcomes and preliminary correlation with biological factors. Neuroendocrinology

2016;103:806-814. Available at: https://www.ncbi.nlm.nih.gov/pubmed/26789262.

267. Gulenchyn KY, Yao X, Asa SL, et al. Radionuclide therapy in neuroendocrine tumours: a systematic review. Clin Oncol (R Coll Radiol) 2012;24:294-308. Available at: <u>https://www.ncbi.nlm.nih.gov/pubmed/22221516</u>.

268. Bloomston M, Muscarella P, Shah MH, et al. Cytoreduction results in high perioperative mortality and decreased survival in patients undergoing pancreatectomy for neuroendocrine tumors of the pancreas. J Gastrointest Surg 2006;10:1361-1370. Available at: https://www.ncbi.nlm.nih.gov/pubmed/17175455.

269. Gomez D, Malik HZ, Al-Mukthar A, et al. Hepatic resection for metastatic gastrointestinal and pancreatic neuroendocrine tumours: outcome and prognostic predictors. HPB (Oxford) 2007;9:345-351. Available at: <u>https://www.ncbi.nlm.nih.gov/pubmed/18345317</u>.

270. Pederzoli P, Falconi M, Bonora A, et al. Cytoreductive surgery in advanced endocrine tumours of the pancreas. Ital J Gastroenterol Hepatol 1999;31 Suppl 2:S207-212. Available at: https://www.ncbi.nlm.nih.gov/pubmed/10604132.

271. Perry LJ, Stuart K, Stokes KR, Clouse ME. Hepatic arterial chemoembolization for metastatic neuroendocrine tumors. Surgery 1994;116:1111-1116; discussion 1116-1117. Available at: <u>https://www.ncbi.nlm.nih.gov/pubmed/7985095</u>.

272. Devulapalli KK, Fidelman N, Soulen MC, et al. (90)Y Radioembolization for Hepatic Malignancy in Patients with Previous Biliary Intervention: Multicenter Analysis of Hepatobiliary Infections. Radiology 2018;288:774-781. Available at: https://www.ncbi.nlm.nih.gov/pubmed/29737954.

273. Mathe Z, Tagkalos E, Paul A, et al. Liver transplantation for hepatic

metastases of neuroendocrine pancreatic tumors: a survival-based analysis. Transplantation 2011;91:575-582. Available at: <u>https://www.ncbi.nlm.nih.gov/pubmed/21200365</u>.

National Comprehensive NCCN Guidelines Version 2.2022 Cancer Network[®] Neuroendocrine and Adrenal Tumors

274. Klimstra DS, Modlin IR, Coppola D, et al. The pathologic classification of neuroendocrine tumors: a review of nomenclature, grading, and staging systems. Pancreas 2010;39:707-712. Available at: <u>https://www.ncbi.nlm.nih.gov/pubmed/20664470</u>.

NCCN

275. Bellizzi AM. Assigning site of origin in metastatic neuroendocrine neoplasms: a clinically significant application of diagnostic immunohistochemistry. Adv Anat Pathol 2013;20:285-314. Available at: https://www.ncbi.nlm.nih.gov/pubmed/23939147.

276. Polish A, Vergo MT, Agulnik M. Management of neuroendocrine tumors of unknown origin. J Natl Compr Canc Netw 2011;9:1397-1402; quiz 1403. Available at: <u>https://www.ncbi.nlm.nih.gov/pubmed/22157557</u>.

277. Meko JB, Doherty GM, Siegel BA, Norton JA. Evaluation of somatostatin-receptor scintigraphy for detecting neuroendocrine tumors. Surgery 1996;120:975-983; discussion 983-974. Available at: https://www.ncbi.nlm.nih.gov/pubmed/8957483.

278. Wang SC, Parekh JR, Zuraek MB, et al. Identification of unknown primary tumors in patients with neuroendocrine liver metastases. Arch Surg 2010;145:276-280. Available at: https://www.ncbi.nlm.nih.gov/pubmed/20231629.

279. Coriat R, Walter T, Terris B, et al. Gastroenteropancreatic welldifferentiated grade 3 neuroendocrine tumors: Review and position statement. Oncologist 2016;21:1191-1199. Available at: <u>https://www.ncbi.nlm.nih.gov/pubmed/27401895</u>.

280. Velayoudom-Cephise FL, Duvillard P, Foucan L, et al. Are G3 ENETS neuroendocrine neoplasms heterogeneous? Endocr Relat Cancer 2013;20:649-657. Available at: <u>https://www.ncbi.nlm.nih.gov/pubmed/23845449</u>.

281. Heetfeld M, Chougnet CN, Olsen IH, et al. Characteristics and treatment of patients with G3 gastroenteropancreatic neuroendocrine neoplasms. Endocr Relat Cancer 2015;22:657-664. Available at: https://www.ncbi.nlm.nih.gov/pubmed/26113608.

282. Tang LH, Basturk O, Sue JJ, Klimstra DS. A practical approach to the classification of WHO grade 3 (G3) well-differentiated neuroendocrine tumor (WD-NET) and poorly differentiated neuroendocrine carcinoma (PD-NEC) of the pancreas. Am J Surg Pathol 2016;40:1192-1202. Available at: https://www.ncbi.nlm.nih.gov/pubmed/27259015.

283. Tang LH, Untch BR, Reidy DL, et al. Well-differentiated neuroendocrine tumors with a morphologically apparent high-grade component: A pathway distinct from poorly differentiated neuroendocrine carcinomas. Clin Cancer Res 2016;22:1011-1017. Available at: https://www.ncbi.nlm.nih.gov/pubmed/26482044.

284. Yachida S, Vakiani E, White CM, et al. Small cell and large cell neuroendocrine carcinomas of the pancreas are genetically similar and distinct from well-differentiated pancreatic neuroendocrine tumors. Am J Surg Pathol 2012;36:173-184. Available at: https://www.ncbi.nlm.nih.gov/pubmed/22251937.

285. Konukiewitz B, Schlitter AM, Jesinghaus M, et al. Somatostatin receptor expression related to TP53 and RB1 alterations in pancreatic and extrapancreatic neuroendocrine neoplasms with a Ki67-index above 20. Mod Pathol 2017;30:587-598. Available at: https://www.ncbi.nlm.nih.gov/pubmed/28059098.

286. Merola E, Rinke A, Partelli S, et al. Surgery with Radical Intent: Is There an Indication for G3 Neuroendocrine Neoplasms? Ann Surg Oncol 2020;27:1348-1355. Available at:

https://www.ncbi.nlm.nih.gov/pubmed/31720931.

287. Marabelle A, Fakih M, Lopez J, et al. Association of tumour mutational burden with outcomes in patients with advanced solid tumours treated with pembrolizumab: prospective biomarker analysis of the multicohort, open-label, phase 2 KEYNOTE-158 study. Lancet Oncol 2020;21:1353-1365. Available at:

https://www.ncbi.nlm.nih.gov/pubmed/32919526.

288. Merino DM, McShane LM, Fabrizio D, et al. Establishing guidelines to harmonize tumor mutational burden (TMB): in silico assessment of variation in TMB quantification across diagnostic platforms: phase I of the

National Comprehensive NCCN Guidelines Version 2.2022 Cancer Network[®] Neuroendocrine and Adrenal Tumors

Friends of Cancer Research TMB Harmonization Project. J Immunother Cancer 2020;8. Available at:

https://www.ncbi.nlm.nih.gov/pubmed/32217756.

NCCN

289. McGrail DJ, Pilie PG, Rashid NU, et al. High tumor mutation burden fails to predict immune checkpoint blockade response across all cancer types. Ann Oncol 2021;32:661-672. Available at: https://www.ncbi.nlm.nih.gov/pubmed/33736924.

290. Rousseau B, Foote MB, Maron SB, et al. The spectrum of benefit from checkpoint blockade in hypermutated tumors. N Engl J Med 2021;384:1168-1170. Available at: <u>https://www.ncbi.nlm.nih.gov/pubmed/33761214</u>.

291. Klein O, Kee D, Markman B, et al. Immunotherapy of ipilimumab and nivolumab in patients with advanced neuroendocrine tumors: A subgroup analysis of the CA209-538 clinical trial for rare cancers. Clin Cancer Res 2020;26:4454-4459. Available at:

https://www.ncbi.nlm.nih.gov/pubmed/32532787.

292. Hijioka S, Hosoda W, Matsuo K, et al. Rb Loss and KRAS mutation are predictors of the response to platinum-based chemotherapy in pancreatic neuroendocrine neoplasm with grade 3: A Japanese multicenter pancreatic NEN-G3 study. Clin Cancer Res 2017;23:4625-4632. Available at: <u>https://www.ncbi.nlm.nih.gov/pubmed/28455360</u>.

293. Dasari A, Mehta K, Byers LA, et al. Comparative study of lung and extrapulmonary poorly differentiated neuroendocrine carcinomas: A SEER database analysis of 162,983 cases. Cancer 2018;124:807-815. Available at: <u>https://www.ncbi.nlm.nih.gov/pubmed/29211313</u>.

294. Iwasa S, Morizane C, Okusaka T, et al. Cisplatin and etoposide as first-line chemotherapy for poorly differentiated neuroendocrine carcinoma of the hepatobiliary tract and pancreas. Jpn J Clin Oncol 2010;40:313-318. Available at: <u>https://www.ncbi.nlm.nih.gov/pubmed/20047862</u>.

295. Zhang P, Li J, Li J, et al. Etoposide and cisplatin versus irinotecan and cisplatin as the first-line therapy for patients with advanced, poorly differentiated gastroenteropancreatic neuroendocrine carcinoma: A

randomized phase 2 study. Cancer 2020;126 Suppl 9:2086-2092. Available at: <u>https://www.ncbi.nlm.nih.gov/pubmed/32293725</u>.

296. Frizziero M, Spada F, Lamarca A, et al. Carboplatin in combination with oral or intravenous etoposide for extra-pulmonary, poorly-differentiated neuroendocrine carcinomas. Neuroendocrinology 2019;109:100-112. Available at: https://www.ncbi.nlm.nih.gov/pubmed/30703770.

297. Hadoux J, Malka D, Planchard D, et al. Post-first-line FOLFOX chemotherapy for grade 3 neuroendocrine carcinoma. Endocr Relat Cancer 2015;22:289-298. Available at: <u>https://www.ncbi.nlm.nih.gov/pubmed/25770151</u>.

298. Hentic O, Hammel P, Couvelard A, et al. FOLFIRI regimen: an effective second-line chemotherapy after failure of etoposide-platinum combination in patients with neuroendocrine carcinomas grade 3. Endocr Relat Cancer 2012;19:751-757. Available at: https://www.ncbi.nlm.nih.gov/pubmed/22940375.

299. Rogowski W, Wachula E, Gorzelak A, et al. Capecitabine and temozolomide combination for treatment of high-grade, well-differentiated neuroendocrine tumour and poorly-differentiated neuroendocrine carcinoma - retrospective analysis. Endokrynol Pol 2019;70:313-317. Available at: <u>https://www.ncbi.nlm.nih.gov/pubmed/30843182</u>.

300. Zhu J, Strosberg JR, Dropkin E, Strickler JH. Treatment of high-grade metastatic pancreatic neuroendocrine carcinoma with FOLFIRINOX. J Gastrointest Cancer 2015;46:166-169. Available at: <u>https://www.ncbi.nlm.nih.gov/pubmed/25662891</u>.

301. Borghesani M, Reni A, Zaninotto E, et al. Outcomes of upfront treatment with mFOLFIRINOX regimen in G3 GEP- NENs: A monocentric retrospective experience. 18th Annual ENETS Conference for the Diagnosis and Treatment of Neuroendocrine Tumor Disease. Virtual Conference; 2021. Available at:

302. McGarrah PW, Leventakos K, Hobday TJ, et al. Efficacy of secondline chemotherapy in extrapulmonary neuroendocrine carcinoma.

National Comprehensive NCCN Guidelines Version 2.2022 Cancer Network[®] Neuroendocrine and Adrenal Tumors

Pancreas 2020;49:529-533. Available at: https://www.ncbi.nlm.nih.gov/pubmed/32282766.

NCCN

303. Patel SP, Othus M, Chae YK, et al. A phase II basket trial of dual anti-CTLA-4 and anti-PD-1 blockade in rare tumors (DART SWOG 1609) in patients with nonpancreatic neuroendocrine tumors. Clin Cancer Res 2020;26:2290-2296. Available at: https://www.ncbi.nlm.nih.gov/pubmed/31969335.

304. Patel SP, Mayerson E, Chae YK, et al. A phase II basket trial of dual anti-CTLA-4 and anti-PD-1 blockade in rare tumors (DART) SWOG S1609: High-grade neuroendocrine neoplasm cohort. Cancer 2021. Available at: https://www.ncbi.nlm.nih.gov/pubmed/33882143.

305. Capdevila J, Teule A, López C, et al. A multi-cohort phase II study of durvalumab plus tremelimumab for the treatment of patients (pts) with advanced neuroendocrine neoplasms (NENs) of gastroenteropancreatic or lung origin: The DUNE trial (GETNE 1601) [Abstract]. Ann Oncol 2020;31:S711-S724. Available at: <u>https://oncologypro.esmo.org/meeting-resources/esmo-virtual-congress-2020/a-multi-cohort-phase-ii-study-of-durvalumab-plus-tremelimumab-for-the-treatment-of-patients-pts-with-advanced-neuroendocrine-neoplasms-nens-of.</u>

306. Marabelle A, Le DT, Ascierto PA, et al. Efficacy of pembrolizumab in patients with noncolorectal high microsatellite instability/mismatch repairdeficient cancer: Results from the phase II KEYNOTE-158 study. J Clin Oncol 2020;38:1-10. Available at:

https://www.ncbi.nlm.nih.gov/pubmed/31682550.

307. Fassnacht M, Kroiss M, Allolio B. Update in adrenocortical carcinoma. J Clin Endocrinol Metab 2013;98:4551-4564. Available at: <u>https://www.ncbi.nlm.nih.gov/pubmed/24081734</u>.

308. Fassnacht M, Dekkers OM, Else T, et al. European Society of Endocrinology Clinical Practice Guidelines on the management of adrenocortical carcinoma in adults, in collaboration with the European Network for the Study of Adrenal Tumors. Eur J Endocrinol 2018;179:G1-G46. Available at: <u>https://www.ncbi.nlm.nih.gov/pubmed/30299884</u>. 309. Else T, Kim AC, Sabolch A, et al. Adrenocortical carcinoma. Endocr Rev 2014;35:282-326. Available at: <u>https://www.ncbi.nlm.nih.gov/pubmed/24423978</u>.

310. Koch CA, Pacak K, Chrousos GP. The molecular pathogenesis of hereditary and sporadic adrenocortical and adrenomedullary tumors. J Clin Endocrinol Metab 2002;87:5367-5384. Available at: <u>https://www.ncbi.nlm.nih.gov/pubmed/12466322</u>.

311. Lynch HT, Radford B, Lynch JF. SBLA syndrome revisited. Oncology 1990;47:75-79. Available at: <u>https://www.ncbi.nlm.nih.gov/pubmed/2300390</u>.

312. Soon PS, McDonald KL, Robinson BG, Sidhu SB. Molecular markers and the pathogenesis of adrenocortical cancer. Oncologist 2008;13:548-561. Available at: <u>https://www.ncbi.nlm.nih.gov/pubmed/18515740</u>.

313. Brandi ML, Gagel RF, Angeli A, et al. Guidelines for diagnosis and therapy of MEN type 1 and type 2. J Clin Endocrinol Metab 2001;86:5658-5671. Available at: <u>https://www.ncbi.nlm.nih.gov/pubmed/11739416</u>.

314. Raymond VM, Everett JN, Furtado LV, et al. Adrenocortical carcinoma is a lynch syndrome-associated cancer. J Clin Oncol 2013;31:3012-3018. Available at: https://www.ncbi.nlm.nih.gov/pubmed/23752102.

315. Petr EJ, Else T. Genetic predisposition to endocrine tumors: Diagnosis, surveillance and challenges in care. Semin Oncol 2016;43:582-590. Available at: <u>https://www.ncbi.nlm.nih.gov/pubmed/27899191</u>.

316. Ohgaki H, Kleihues P, Heitz PU. p53 mutations in sporadic adrenocortical tumors. Int J Cancer 1993;54:408-410. Available at: <u>https://www.ncbi.nlm.nih.gov/pubmed/8509216</u>.

317. Reincke M, Karl M, Travis WH, et al. p53 mutations in human adrenocortical neoplasms: immunohistochemical and molecular studies. J Clin Endocrinol Metab 1994;78:790-794. Available at: https://www.ncbi.nlm.nih.gov/pubmed/8126158.

National Comprehensive NCCN Guidelines Version 2.2022 Cancer Network[®] Neuroendocrine and Adrenal Tumors

318. Gicquel C, Bertagna X, Schneid H, et al. Rearrangements at the 11p15 locus and overexpression of insulin-like growth factor-II gene in sporadic adrenocortical tumors. J Clin Endocrinol Metab 1994;78:1444-1453. Available at: <u>http://www.ncbi.nlm.nih.gov/pubmed/7911125</u>.

NCCN

319. Gicquel C, Raffin-Sanson ML, Gaston V, et al. Structural and functional abnormalities at 11p15 are associated with the malignant phenotype in sporadic adrenocortical tumors: study on a series of 82 tumors. J Clin Endocrinol Metab 1997;82:2559-2565. Available at: <u>http://www.ncbi.nlm.nih.gov/pubmed/9253334</u>.

320. Lenders JW, Duh QY, Eisenhofer G, et al. Pheochromocytoma and paraganglioma: an endocrine society clinical practice guideline. J Clin Endocrinol Metab 2014;99:1915-1942. Available at: <u>https://www.ncbi.nlm.nih.gov/pubmed/24893135</u>.

321. Nieman LK, Biller BM, Findling JW, et al. The diagnosis of Cushing's syndrome: an Endocrine Society Clinical Practice Guideline. J Clin Endocrinol Metab 2008;93:1526-1540. Available at: https://www.ncbi.nlm.nih.gov/pubmed/18334580.

322. Funder JW, Carey RM, Mantero F, et al. The management of primary aldosteronism: Case detection, diagnosis, and treatment: An Endocrine Society Clinical Practice Guideline. J Clin Endocrinol Metab 2016;101:1889-1916. Available at: https://www.ncbi.nlm.nih.gov/pubmed/26934393.

323. Plouin PF, Amar L, Dekkers OM, et al. European Society of Endocrinology Clinical Practice Guideline for long-term follow-up of patients operated on for a phaeochromocytoma or a paraganglioma. Eur J Endocrinol 2016;174:G1-G10. Available at: https://www.ncbi.nlm.nih.gov/pubmed/27048283.

324. Fassnacht M, Arlt W, Bancos I, et al. Management of adrenal incidentalomas: European Society of Endocrinology Clinical Practice Guideline in collaboration with the European Network for the Study of Adrenal Tumors. Eur J Endocrinol 2016;175:G1-G34. Available at: https://www.ncbi.nlm.nih.gov/pubmed/27390021.

325. Ng CS, Altinmakas E, Wei W, et al. Combining washout and noncontrast data from adrenal protocol CT: Improving diagnostic performance. Acad Radiol 2018;25:861-868. Available at: https://www.ncbi.nlm.nih.gov/pubmed/29398440.

326. Caoili EM, Korobkin M, Francis IR, et al. Adrenal masses: characterization with combined unenhanced and delayed enhanced CT. Radiology 2002;222:629-633. Available at: <u>https://www.ncbi.nlm.nih.gov/pubmed/11867777</u>.

327. Williams TA, Reincke M. MANAGEMENT OF ENDOCRINE DISEASE: Diagnosis and management of primary aldosteronism: the Endocrine Society guideline 2016 revisited. Eur J Endocrinol 2018;179:R19-R29. Available at: https://www.ncbi.nlm.nih.gov/pubmed/29674485.

328. Vaidya A, Carey RM. Evolution of the primary aldosteronism syndrome: Updating the approach. J Clin Endocrinol Metab 2020;105. Available at: <u>https://www.ncbi.nlm.nih.gov/pubmed/32865201</u>.

329. Guignat L, Bertherat J. The diagnosis of Cushing's syndrome: an Endocrine Society Clinical Practice Guideline: commentary from a European perspective. Eur J Endocrinol 2010;163:9-13. Available at: https://www.ncbi.nlm.nih.gov/pubmed/20375177.

330. Nieman LK, Biller BM, Findling JW, et al. Treatment of Cushing's Syndrome: An Endocrine Society Clinical Practice Guideline. J Clin Endocrinol Metab 2015;100:2807-2831. Available at: https://www.ncbi.nlm.nih.gov/pubmed/26222757.

331. Zeiger MA, Thompson GB, Duh QY, et al. The American Association of Clinical Endocrinologists and American Association of Endocrine Surgeons medical guidelines for the management of adrenal incidentalomas. Endocr Pract 2009;15 Suppl 1:1-20. Available at: https://www.ncbi.nlm.nih.gov/pubmed/19632967.

332. Raymond VM, Else T, Everett JN, et al. Prevalence of germline TP53 mutations in a prospective series of unselected patients with

National Comprehensive NCCN Guidelines Version 2.2022 Cancer Network[®] Neuroendocrine and Adrenal Tumors

adrenocortical carcinoma. J Clin Endocrinol Metab 2013;98:E119-125. Available at: <u>https://www.ncbi.nlm.nih.gov/pubmed/23175693</u>.

NCCN

333. Gaujoux S, Mihai R, joint working group of E, Ensat. European Society of Endocrine Surgeons (ESES) and European Network for the Study of Adrenal Tumours (ENSAT) recommendations for the surgical management of adrenocortical carcinoma. Br J Surg 2017;104:358-376. Available at: <u>https://www.ncbi.nlm.nih.gov/pubmed/28199015</u>.

334. Autorino R, Bove P, De Sio M, et al. Open versus laparoscopic adrenalectomy for adrenocortical carcinoma: A meta-analysis of surgical and oncological outcomes. Ann Surg Oncol 2016;23:1195-1202. Available at: <u>https://www.ncbi.nlm.nih.gov/pubmed/26480850</u>.

335. Tang Y, Liu Z, Zou Z, et al. Benefits of adjuvant mitotane after resection of adrenocortical carcinoma: A systematic review and metaanalysis. Biomed Res Int 2018;2018:9362108. Available at: <u>https://www.ncbi.nlm.nih.gov/pubmed/29967789</u>.

336. Barzon L, Fallo F, Sonino N, et al. Adrenocortical carcinoma: experience in 45 patients. Oncology 1997;54:490-496. Available at: <u>https://www.ncbi.nlm.nih.gov/pubmed/9394846</u>.

337. Baudin E, Pellegriti G, Bonnay M, et al. Impact of monitoring plasma 1,1-dichlorodiphenildichloroethane (o,p'DDD) levels on the treatment of patients with adrenocortical carcinoma. Cancer 2001;92:1385-1392. Available at: <u>https://www.ncbi.nlm.nih.gov/pubmed/11745214</u>.

338. Haak HR, Hermans J, van de Velde CJ, et al. Optimal treatment of adrenocortical carcinoma with mitotane: results in a consecutive series of 96 patients. Br J Cancer 1994;69:947-951. Available at: <u>https://www.ncbi.nlm.nih.gov/pubmed/8180029</u>.

339. Veytsman I, Nieman L, Fojo T. Management of endocrine manifestations and the use of mitotane as a chemotherapeutic agent for adrenocortical carcinoma. J Clin Oncol 2009;27:4619-4629. Available at: https://www.ncbi.nlm.nih.gov/pubmed/19667279.

340. Raj N, Zheng Y, Kelly V, et al. PD-1 blockade in advanced adrenocortical carcinoma. J Clin Oncol 2020;38:71-80. Available at: <u>https://www.ncbi.nlm.nih.gov/pubmed/31644329</u>.

341. Habra MA, Stephen B, Campbell M, et al. Phase II clinical trial of pembrolizumab efficacy and safety in advanced adrenocortical carcinoma. J Immunother Cancer 2019;7:253. Available at: https://www.ncbi.nlm.nih.gov/pubmed/31533818.

342. Naing A, Meric-Bernstam F, Stephen B, et al. Phase 2 study of pembrolizumab in patients with advanced rare cancers. J Immunother Cancer 2020;8. Available at: <u>https://www.ncbi.nlm.nih.gov/pubmed/32188704</u>.

343. Berruti A, Terzolo M, Sperone P, et al. Etoposide, doxorubicin and cisplatin plus mitotane in the treatment of advanced adrenocortical carcinoma: a large prospective phase II trial. Endocr Relat Cancer 2005;12:657-666. Available at:

https://www.ncbi.nlm.nih.gov/pubmed/16172198.

344. Khan TS, Imam H, Juhlin C, et al. Streptozocin and o,p'DDD in the treatment of adrenocortical cancer patients: long-term survival in its adjuvant use. Ann Oncol 2000;11:1281-1287. Available at: http://www.ncbi.nlm.nih.gov/pubmed/11106117.

345. Fassnacht M, Terzolo M, Allolio B, et al. Combination chemotherapy in advanced adrenocortical carcinoma. N Engl J Med 2012;366:2189-2197. Available at: <u>https://www.ncbi.nlm.nih.gov/pubmed/22551107</u>.

346. Chen H, Sippel RS, O'Dorisio MS, et al. The North American Neuroendocrine Tumor Society consensus guideline for the diagnosis and management of neuroendocrine tumors: pheochromocytoma, paraganglioma, and medullary thyroid cancer. Pancreas 2010;39:775-783. Available at: <u>https://www.ncbi.nlm.nih.gov/pubmed/20664475</u>.

347. Lenders JWM, Eisenhofer G. Update on modern management of pheochromocytoma and paraganglioma. Endocrinol Metab (Seoul) 2017;32:152-161. Available at: https://www.ncbi.nlm.nih.gov/pubmed/28685506.

National Comprehensive NCCN Guidelines Version 2.2022 Cancer Network[®] Neuroendocrine and Adrenal Tumors

348. Turkova H, Prodanov T, Maly M, et al. Characteristics and outcomes of metastatic Sdhb and sporadic pheochromocytoma/paraganglioma: An National Institutes of Health study. Endocr Pract 2016;22:302-314. Available at: <u>https://www.ncbi.nlm.nih.gov/pubmed/26523625</u>.

NCCN

349. King KS, Prodanov T, Kantorovich V, et al. Metastatic pheochromocytoma/paraganglioma related to primary tumor development in childhood or adolescence: significant link to SDHB mutations. J Clin Oncol 2011;29:4137-4142. Available at: https://www.ncbi.nlm.nih.gov/pubmed/21969497.

350. Hamidi O, Young WF, Jr., Gruber L, et al. Outcomes of patients with metastatic phaeochromocytoma and paraganglioma: A systematic review and meta-analysis. Clin Endocrinol (Oxf) 2017;87:440-450. Available at: https://www.ncbi.nlm.nih.gov/pubmed/28746746.

351. Nicolas M, Dahia P. Predictors of outcome in phaeochromocytomas and paragangliomas. F1000Res 2017;6:2160. Available at: https://www.ncbi.nlm.nih.gov/pubmed/29333259.

352. Hamidi O, Young WF, Jr., Iniguez-Ariza NM, et al. Malignant pheochromocytoma and paraganglioma: 272 patients over 55 years. J Clin Endocrinol Metab 2017;102:3296-3305. Available at: <u>https://www.ncbi.nlm.nih.gov/pubmed/28605453</u>.

353. Neary NM, King KS, Pacak K. Drugs and pheochromocytoma--don't be fooled by every elevated metanephrine. N Engl J Med 2011;364:2268-2270. Available at: <u>http://www.ncbi.nlm.nih.gov/pubmed/21651412</u>.

354. Pacak K. Phaeochromocytoma: a catecholamine and oxidative stress disorder. Endocr Regul 2011;45:65-90. Available at: <u>https://www.ncbi.nlm.nih.gov/pubmed/21615192</u>.

355. Fishbein L, Merrill S, Fraker DL, et al. Inherited mutations in pheochromocytoma and paraganglioma: why all patients should be offered genetic testing. Ann Surg Oncol 2013;20:1444-1450. Available at: https://www.ncbi.nlm.nih.gov/pubmed/23512077.

356. Pacak K, Jochmanova I, Prodanov T, et al. New syndrome of paraganglioma and somatostatinoma associated with polycythemia. J Clin Oncol 2013;31:1690-1698. Available at: <u>https://www.ncbi.nlm.nih.gov/pubmed/23509317</u>.

357. Zhuang Z, Yang C, Lorenzo F, et al. Somatic HIF2A gain-of-function mutations in paraganglioma with polycythemia. N Engl J Med 2012;367:922-930. Available at: https://www.ncbi.nlm.nih.gov/pubmed/22931260.

358. Burnichon N, Cascon A, Schiavi F, et al. MAX mutations cause hereditary and sporadic pheochromocytoma and paraganglioma. Clin Cancer Res 2012;18:2828-2837. Available at: https://www.ncbi.nlm.nih.gov/pubmed/22452945.

359. Cascon A, Comino-Mendez I, Curras-Freixes M, et al. Whole-exome sequencing identifies MDH2 as a new familial paraganglioma gene. J Natl Cancer Inst 2015;107. Available at: https://www.ncbi.nlm.nih.gov/pubmed/25766404.

https://www.httpi.htm.htm.gov/publited/25766404.

360. van Hulsteijn LT, Dekkers OM, Hes FJ, et al. Risk of malignant paraganglioma in SDHB-mutation and SDHD-mutation carriers: a systematic review and meta-analysis. J Med Genet 2012;49:768-776. Available at: <u>https://www.ncbi.nlm.nih.gov/pubmed/23099648</u>.

361. Else T, S. G, Fishbein L. Hereditary Paraganglioma-Pheochromocytoma Syndromes. 2008 May 21 [Updated 2018 Oct 4]. In: Adam MP, Ardinger HH, Pagon RA, et al., editors. GeneReviews® [Internet]. Seattle (WA): University of Washington, Seattle; 1993-2018. Available at: <u>http://www.ncbi.nlm.nih.gov/books/NBK1548/</u>. Accessed October 30, 2018.

362. Conzo G, Musella M, Corcione F, et al. Laparoscopic adrenalectomy, a safe procedure for pheochromocytoma. A retrospective review of clinical series. Int J Surg 2013;11:152-156. Available at: <u>https://www.ncbi.nlm.nih.gov/pubmed/23267853</u>.

363. Grant CS. Pheochromocytoma. In: Clark OH, Duh QY, eds. Textbook of Endocrine Surgery. Philadelphia, PA: WB Saunders 1997.

National Comprehensive NCCN Guidelines Version 2.2022 Cancer Network[®] Neuroendocrine and Adrenal Tumors

364. Wang W, Li P, Wang Y, et al. Effectiveness and safety of laparoscopic adrenalectomy of large pheochromocytoma: a prospective, nonrandomized, controlled study. Am J Surg 2015;210:230-235. Available at: <u>https://www.ncbi.nlm.nih.gov/pubmed/25952614</u>.

NCCN

365. Krempf M, Lumbroso J, Mornex R, et al. Use of m-[1311]iodobenzylguanidine in the treatment of malignant pheochromocytoma. J Clin Endocrinol Metab 1991;72:455-461. Available at: <u>http://www.ncbi.nlm.nih.gov/pubmed/1991814</u>.

366. Rose B, Matthay KK, Price D, et al. High-dose 131Imetaiodobenzylguanidine therapy for 12 patients with malignant pheochromocytoma. Cancer 2003;98:239-248. Available at: <u>https://www.ncbi.nlm.nih.gov/pubmed/12872341</u>.

367. Pryma D, Chin B, Noto R, et al. Azedra (iobenguane I 131) in patients with malignant, recurrent and/or unresectable pheochromocytoma or paraganglioma (PPGL): Updated efficacy and safety results from a multi-center, open-label, pivotal phase 2 study. Journal of Clinical Oncology 2018;36:4005-4005. Available at:

http://ascopubs.org/doi/abs/10.1200/JCO.2018.36.15 suppl.4005.

368. Jimenez C CB, Noto RB et al. Azedra® (iobenguane I 131) in patients with metastatic and/or recurrent and/or unresectable pheochromocytoma or paraganglioma: biochemical tumor marker results of a multicenter, open-label pivotal phase 2b study. Abstract OR02-5. Endocrine Reviews 2018;39. Available at:

https://www.endocrine.org/meetings/endo-annual-meetings/abstractdetails?ID=43345.

369. Pryma DA, Chin BB, Noto RB, et al. Efficacy and safety of highspecific-activity (131)I-MIBG therapy in patients with advanced pheochromocytoma or paraganglioma. J Nucl Med 2019;60:623-630. Available at: <u>https://www.ncbi.nlm.nih.gov/pubmed/30291194</u>.

370. Kong G, Grozinsky-Glasberg S, Hofman MS, et al. Efficacy of peptide receptor radionuclide therapy for functional metastatic paraganglioma and pheochromocytoma. J Clin Endocrinol Metab 2017;102:3278-3287. Available at: <u>https://www.ncbi.nlm.nih.gov/pubmed/28605448</u>.

371. Satapathy S, Mittal BR, Bhansali A. 'Peptide receptor radionuclide therapy in the management of advanced pheochromocytoma and paraganglioma: A systematic review and meta-analysis'. Clin Endocrinol (Oxf) 2019;91:718-727. Available at: https://www.ncbi.nlm.nih.gov/pubmed/31569282.

372. Nastos K, Cheung VTF, Toumpanakis C, et al. Peptide receptor radionuclide treatment and (131)I-MIBG in the management of patients with metastatic/progressive phaeochromocytomas and paragangliomas. J Surg Oncol 2017;115:425-434. Available at: https://www.ncbi.nlm.nih.gov/pubmed/28166370.

373. Loh L, Lim D, Loke K, Ng D. PRRT for malignant pheochromocytomas and paragangliomas: The Singapore General Hospital Experience. Abstract N9. Neuroendocrinology 2016;103:93. Available at: https://www.karger.com/Journal/Issue/272015

https://www.enets.org/1538592159241.d.f.613.pdf.

374. Smit Duijzentkunst D, Kwekkeboom D. Treatment of paragangliomas with lutetium-177-octreotate based peptide receptor radionuclide therapy. Abstract N16. Neuroendocrinology 2017;105:254. Available at: https://www.karger.com/Article/Abstract/484263

https://www.karger.com/Article/Pdf/484263.

375. Prasad V, Zachert C, Schuchardt C, et al. Peptide receptor radionuclide therapy (PRRT) for progressive, somatostatin receptor positive pheochromocytoma/paraganglioma. Abstract from the Society of Nuclear Medicine, Inc. J Nucl Med 2008;49:101. Available at: http://jnm.snmjournals.org/content/49/supplement_1/101P.4.

376. Pinato DJ, Black JR, Ramaswami R, et al. Peptide receptor radionuclide therapy for metastatic paragangliomas. Med Oncol 2016;33:47. Available at: <u>https://www.ncbi.nlm.nih.gov/pubmed/27059363</u>.

377. van Essen M, Krenning EP, Kooij PP, et al. Effects of therapy with [177Lu-DOTA0, Tyr3]octreotate in patients with paraganglioma, meningioma, small cell lung carcinoma, and melanoma. J Nucl Med

National Comprehensive NCCN Guidelines Version 2.2022 Cancer Network[®] Neuroendocrine and Adrenal Tumors

2006;47:1599-1606. Available at: https://www.ncbi.nlm.nih.gov/pubmed/17015894.

NCCN

378. Averbuch SD, Steakley CS, Young RC, et al. Malignant pheochromocytoma: effective treatment with a combination of cyclophosphamide, vincristine, and dacarbazine. Ann Intern Med 1988;109:267-273. Available at: https://www.ncbi.nlm.nih.gov/pubmed/3395037.

379. Ayala-Ramirez M, Feng L, Habra MA, et al. Clinical benefits of systemic chemotherapy for patients with metastatic pheochromocytomas or sympathetic extra-adrenal paragangliomas: insights from the largest single-institutional experience. Cancer 2012;118:2804-2812. Available at: <u>https://www.ncbi.nlm.nih.gov/pubmed/22006217</u>.

380. Hadoux J, Favier J, Scoazec JY, et al. SDHB mutations are associated with response to temozolomide in patients with metastatic pheochromocytoma or paraganglioma. Int J Cancer 2014;135:2711-2720. Available at: <u>https://www.ncbi.nlm.nih.gov/pubmed/24752622</u>.

381. Tanabe A, Naruse M, Nomura K, et al. Combination chemotherapy with cyclophosphamide, vincristine, and dacarbazine in patients with malignant pheochromocytoma and paraganglioma. Horm Cancer 2013;4:103-110. Available at: https://www.ncbi.nlm.nih.gov/pubmed/23361939.

382. Yoshinaga K, Oriuchi N, Wakabayashi H, et al. Effects and safety of (1)(3)(1)I-metaiodobenzylguanidine (MIBG) radiotherapy in malignant neuroendocrine tumors: results from a multicenter observational registry. Endocr J 2014;61:1171-1180. Available at: https://www.ncbi.nlm.nih.gov/pubmed/25214026.

383. van Hulsteijn LT, Niemeijer ND, Dekkers OM, Corssmit EP. (131)l-MIBG therapy for malignant paraganglioma and phaeochromocytoma: systematic review and meta-analysis. Clin Endocrinol (Oxf) 2014;80:487-501. Available at: <u>https://www.ncbi.nlm.nih.gov/pubmed/24118038</u>.

384. Larsson C, Skogseid B, Oberg K, et al. Multiple endocrine neoplasia type 1 gene maps to chromosome 11 and is lost in insulinoma. Nature

1988;332:85-87. Available at: https://www.ncbi.nlm.nih.gov/pubmed/2894610.

385. Minoletti F, Butti MG, Coronelli S, et al. The two genes generating RET/PTC3 are localized in chromosomal band 10q11.2. Genes Chromosomes Cancer 1994;11:51-57. Available at: <u>https://www.ncbi.nlm.nih.gov/pubmed/7529046</u>.

386. Hofstra RM, Landsvater RM, Ceccherini I, et al. A mutation in the RET proto-oncogene associated with multiple endocrine neoplasia type 2B and sporadic medullary thyroid carcinoma. Nature 1994;367:375-376. Available at: <u>https://www.ncbi.nlm.nih.gov/pubmed/7906866</u>.

387. Giusti F, Marini F, Brandi ML. Multiple Endocrine Neoplasia Type 1. 2005 Aug 31 [Updated 2017 Dec 14]. In: Adam MP, Ardinger HH, Pagon RA, et al., editors. GeneReviews® [Internet]. Seattle (WA): University of Washington, Seattle; 1993-2018. Available at:

http://www.ncbi.nlm.nih.gov/books/NBK1538/. Accessed March 19, 2018.

388. Thakker RV, Newey PJ, Walls GV, et al. Clinical practice guidelines for multiple endocrine neoplasia type 1 (MEN1). J Clin Endocrinol Metab 2012;97:2990-3011. Available at: https://www.ncbi.nlm.nih.gov/pubmed/22723327.

389. Niederle B, Selberherr A, Bartsch D, et al. Multiple endocrine neoplasia type 1 (MEN1) and the pancreas - Diagnosis and treatment of functioning and non-functioning pancreatic and duodenal neuroendocrine neoplasia within the MEN1 syndrome - An international consensus statement. Neuroendocrinology 2020. Available at: <u>https://www.ncbi.nlm.nih.gov/pubmed/32971521</u>.

390. Mitchell BK, Merrell RC, Kinder BK. Localization studies in patients with hyperparathyroidism. Surg Clin North Am 1995;75:483-498. Available at: <u>https://www.ncbi.nlm.nih.gov/pubmed/7747254</u>.

391. Wei JP, Burke GJ, Mansberger AR, Jr. Preoperative imaging of abnormal parathyroid glands in patients with hyperparathyroid disease using combination Tc-99m-pertechnetate and Tc-99m-sestamibi

National Comprehensive NCCN Guidelines Version 2.2022 Cancer Network[®] Neuroendocrine and Adrenal Tumors

radionuclide scans. Ann Surg 1994;219:568-572; discussion 572-563. Available at: <u>https://www.ncbi.nlm.nih.gov/pubmed/8185405</u>.

392. Lavely WC, Goetze S, Friedman KP, et al. Comparison of SPECT/CT, SPECT, and planar imaging with single- and dual-phase (99m)Tc-sestamibi parathyroid scintigraphy. J Nucl Med 2007;48:1084-1089. Available at: <u>https://www.ncbi.nlm.nih.gov/pubmed/17574983</u>.

393. Bann DV, Zacharia T, Goldenberg D, Goyal N. Parathyroid localization using 4D-computed tomography. Ear Nose Throat J 2015;94:E55-57. Available at:

https://www.ncbi.nlm.nih.gov/pubmed/25923289.

NCCN

394. Kebebew E, Clark OH. Parathyroid adenoma, hyperplasia, and carcinoma: localization, technical details of primary neck exploration, and treatment of hypercalcemic crisis. Surg Oncol Clin N Am 1998;7:721-748. Available at: <u>https://www.ncbi.nlm.nih.gov/pubmed/9735131</u>.

395. Wells SA, Jr., Ellis GJ, Gunnells JC, et al. Parathyroid autotransplantation in primary parathyroid hyperplasia. N Engl J Med 1976;295:57-62. Available at: https://www.ncbi.nlm.nih.gov/pubmed/1272325.

396. Wilhelm SM, Wang TS, Ruan DT, et al. The american association of endocrine surgeons guidelines for definitive management of primary hyperparathyroidism. JAMA Surgery 2016;151:959-968. Available at: http://dx.doi.org/10.1001/jamasurg.2016.2310.

397. Lairmore TC, Govednik CM, Quinn CE, et al. A randomized, prospective trial of operative treatments for hyperparathyroidism in patients with multiple endocrine neoplasia type 1. Surgery 2014;156:1326-1334; discussion 1334-1325. Available at: <u>https://www.ncbi.nlm.nih.gov/pubmed/25262224</u>.

398. Adkisson CD, Stauffer JA, Bowers SP, et al. What extent of pancreatic resection do patients with MEN-1 require? JOP 2012;13:402-408. Available at: <u>https://www.ncbi.nlm.nih.gov/pubmed/22797396</u>.

399. Montenegro FL, Lourenco DM, Jr., Tavares MR, et al. Total parathyroidectomy in a large cohort of cases with hyperparathyroidism associated with multiple endocrine neoplasia type 1: experience from a single academic center. Clinics (Sao Paulo) 2012;67 Suppl 1:131-139. Available at: <u>https://www.ncbi.nlm.nih.gov/pubmed/22584718</u>.

400. Faggiano A, Modica R, Lo Calzo F, et al. Lanreotide Therapy vs Active Surveillance in MEN1-Related Pancreatic Neuroendocrine Tumors < 2 Centimeters. J Clin Endocrinol Metab 2020;105. Available at: <u>https://www.ncbi.nlm.nih.gov/pubmed/31586182</u>.

401. Eng C, Smith DP, Mulligan LM, et al. A novel point mutation in the tyrosine kinase domain of the RET proto-oncogene in sporadic medullary thyroid carcinoma and in a family with FMTC. Oncogene 1995;10:509-513. Available at: https://www.ncbi.nlm.nih.gov/pubmed/7845675.

402. American Thyroid Association Guidelines Task F, Kloos RT, Eng C, et al. Medullary thyroid cancer: management guidelines of the American Thyroid Association. Thyroid 2009;19:565-612. Available at: https://www.ncbi.nlm.nih.gov/pubmed/19469690.

403. Marquard J, Eng C. Multiple Endocrine Neoplasia Type 2. 1999 Sep 27 [Updated 2015 Jun 25]. In: Adam MP, Ardinger HH, Pagon RA, et al., editors. GeneReviews® [Internet]. Seattle (WA): University of Washington, Seattle; 1993-2018. Available at:

http://www.ncbi.nlm.nih.gov/books/NBK1257/. Accessed March 19, 2018.

404. Wells SA, Jr., Asa SL, Dralle H, et al. Revised American Thyroid Association guidelines for the management of medullary thyroid carcinoma. Thyroid 2015;25:567-610. Available at: https://www.ncbi.nlm.nih.gov/pubmed/25810047.

405. Machens A, Niccoli-Sire P, Hoegel J, et al. Early malignant progression of hereditary medullary thyroid cancer. N Engl J Med 2003;349:1517-1525. Available at:

https://www.ncbi.nlm.nih.gov/pubmed/14561794.

406. Shepet K, Alhefdhi A, Lai N, et al. Hereditary medullary thyroid cancer: age-appropriate thyroidectomy improves disease-free survival.

National Comprehensive NCCN Guidelines Version 2.2022 Cancer Network[®] Neuroendocrine and Adrenal Tumors

Ann Surg Oncol 2013;20:1451-1455. Available at: https://www.ncbi.nlm.nih.gov/pubmed/23188542.

NCCN

407. Skinner MA, Moley JA, Dilley WG, et al. Prophylactic thyroidectomy in multiple endocrine neoplasia type 2A. N Engl J Med 2005;353:1105-1113. Available at: https://www.ncbi.nlm.nih.gov/pubmed/16162881.

408. Castinetti F, Qi XP, Walz MK, et al. Outcomes of adrenal-sparing surgery or total adrenalectomy in phaeochromocytoma associated with multiple endocrine neoplasia type 2: an international retrospective population-based study. Lancet Oncol 2014;15:648-655. Available at: <u>https://www.ncbi.nlm.nih.gov/pubmed/24745698</u>.

409. Kulke MH, Siu LL, Tepper JE, et al. Future directions in the treatment of neuroendocrine tumors: consensus report of the National Cancer Institute Neuroendocrine Tumor clinical trials planning meeting. J Clin Oncol 2011;29:934-943. Available at: https://www.ncbi.nlm.nih.gov/pubmed/21263089.

progress